Proton Density MRI Scan

2/27/87



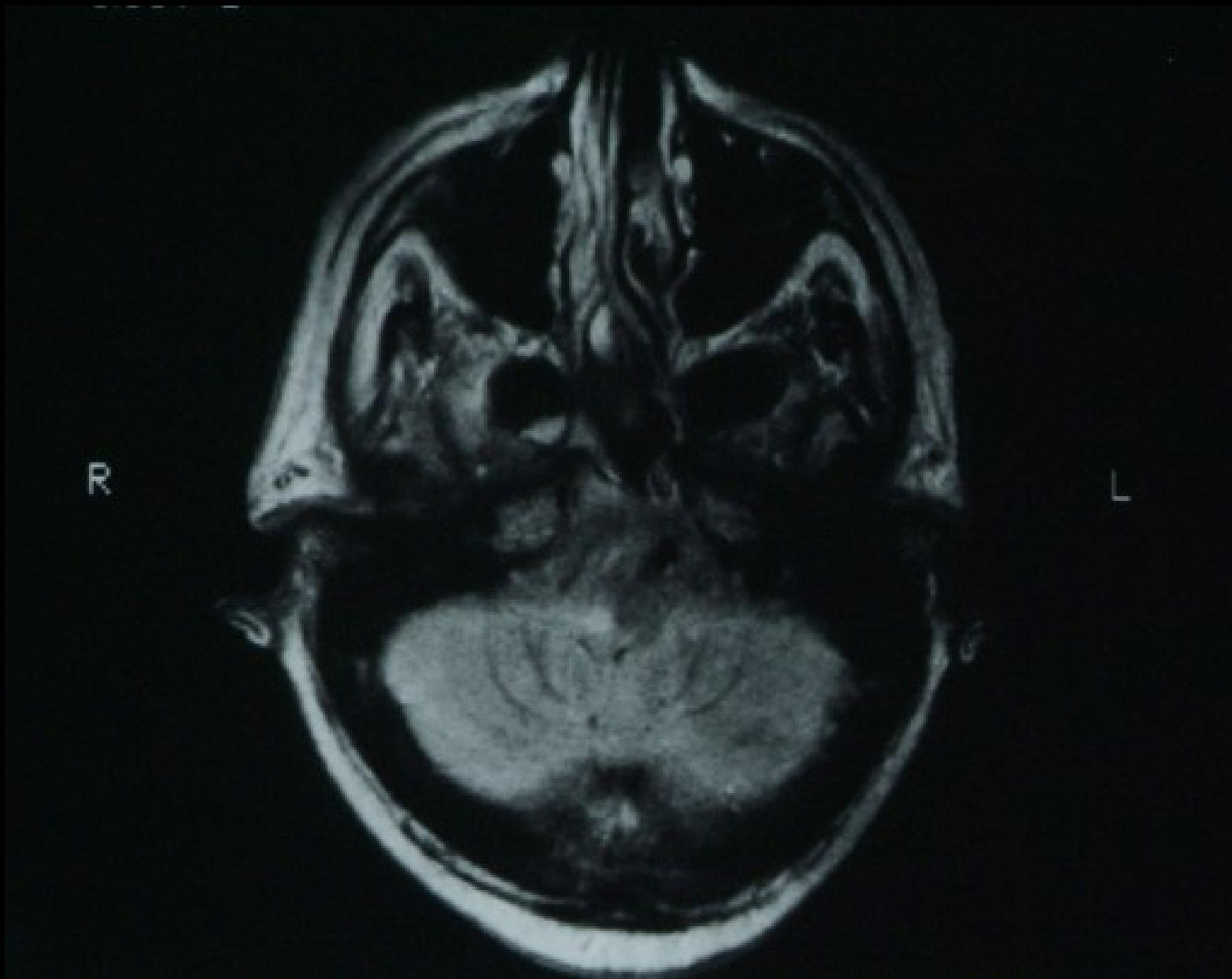

T2W MRI Scan

2/27/87

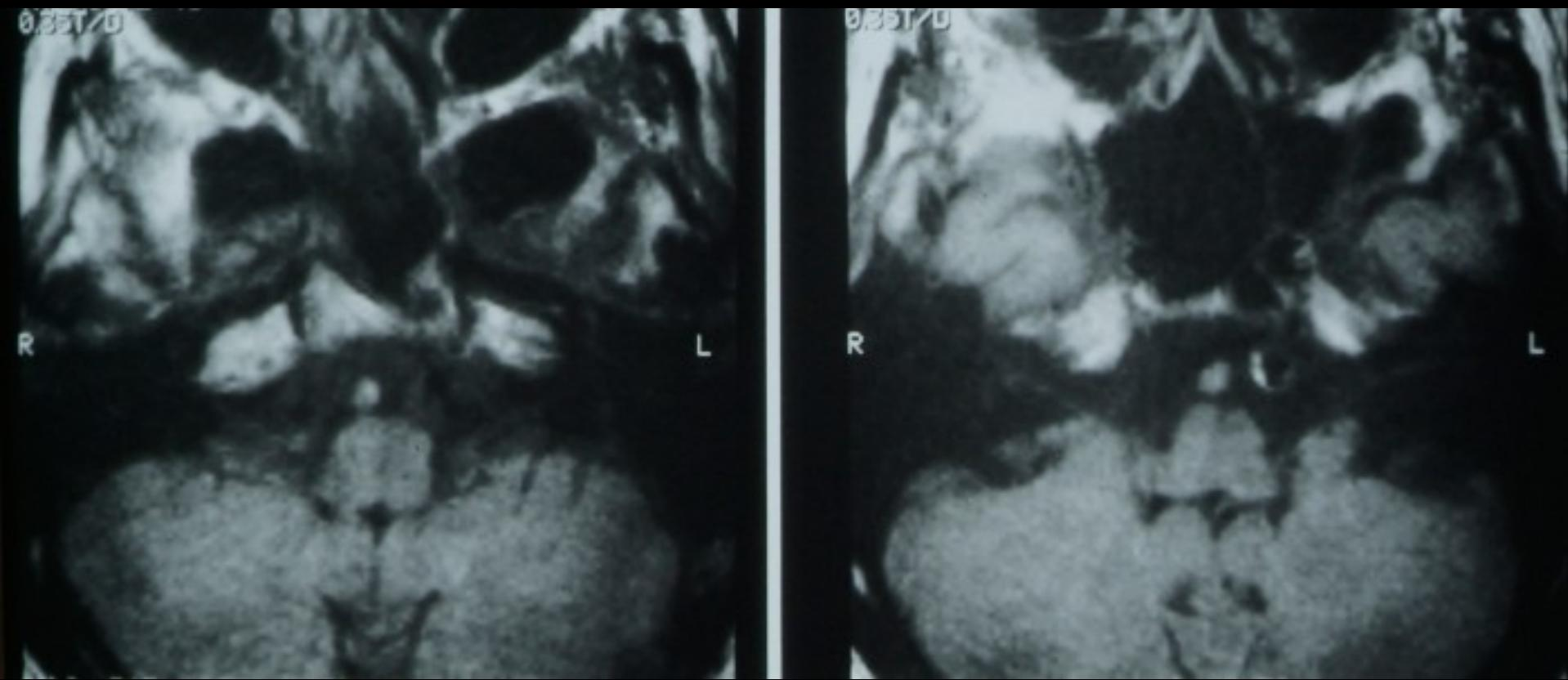

T1W MRI Scan

2/27/87



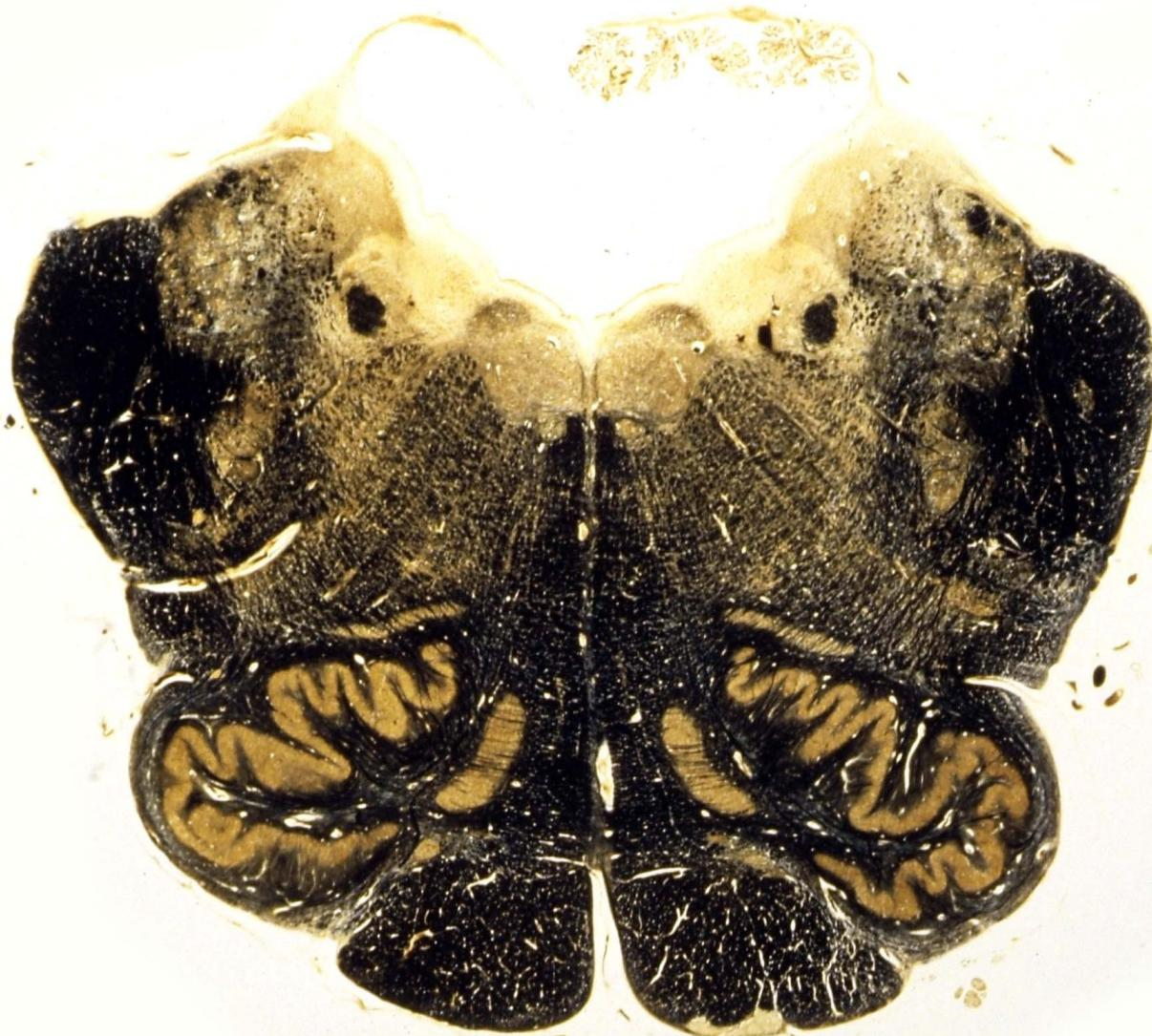

200







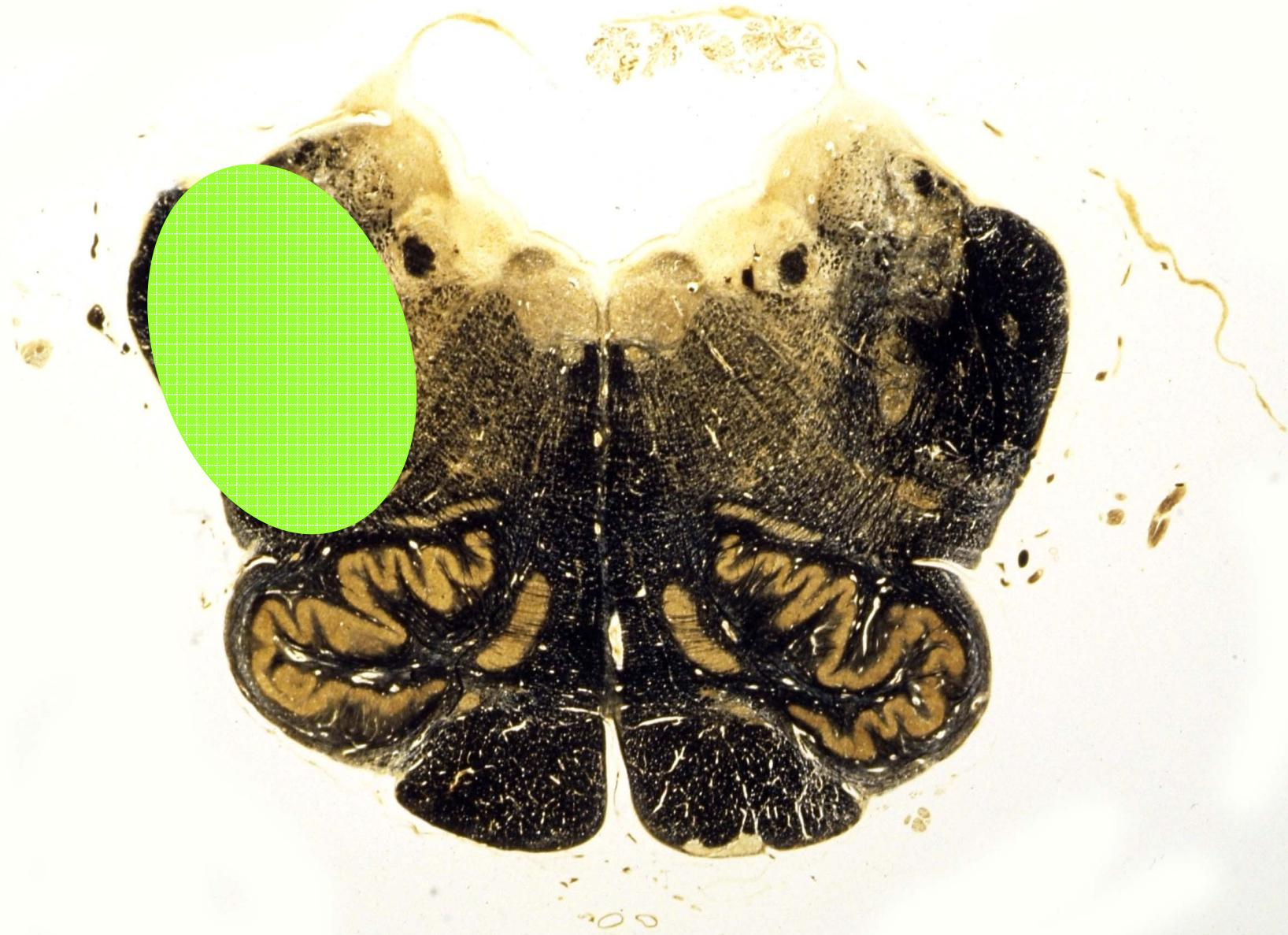

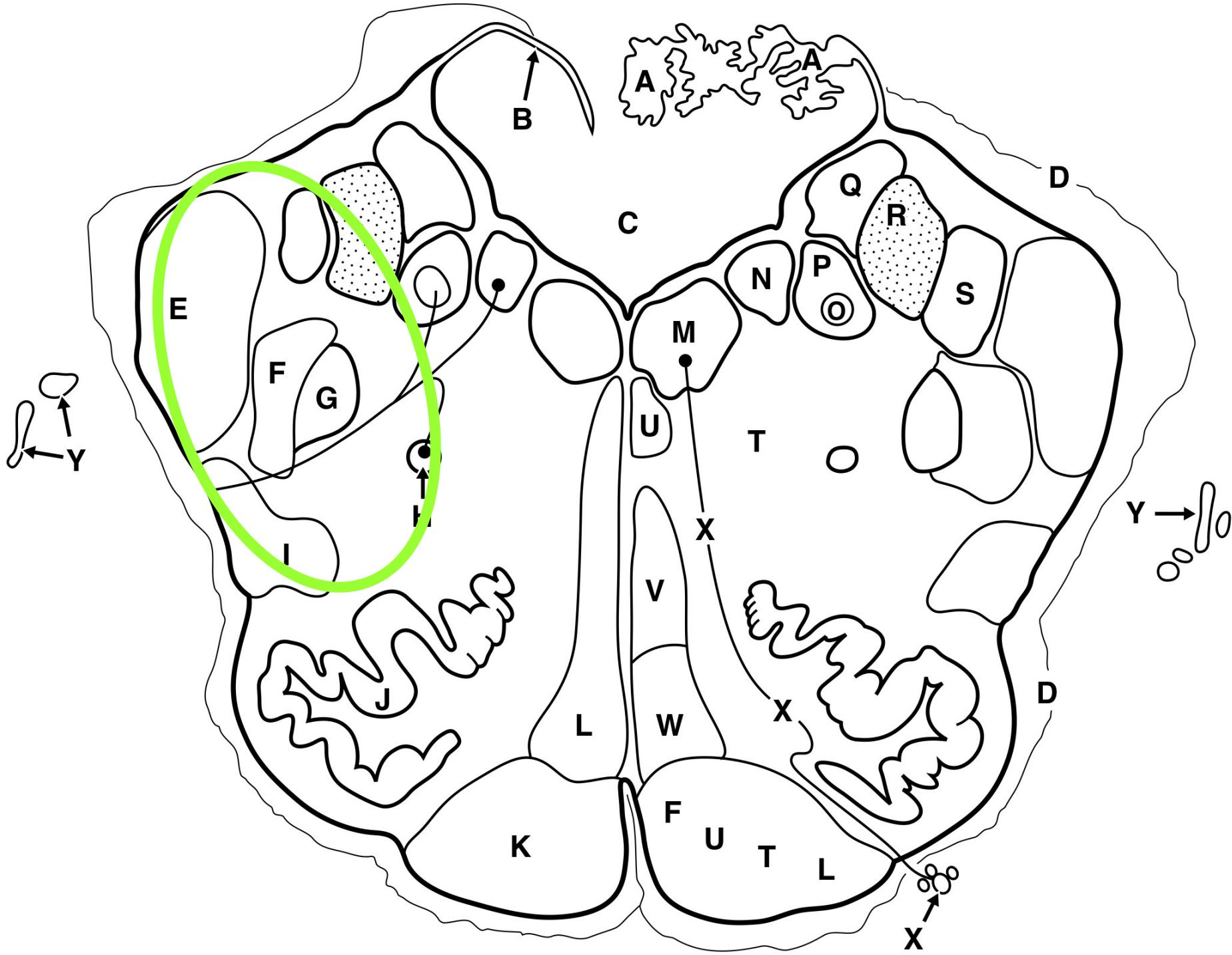

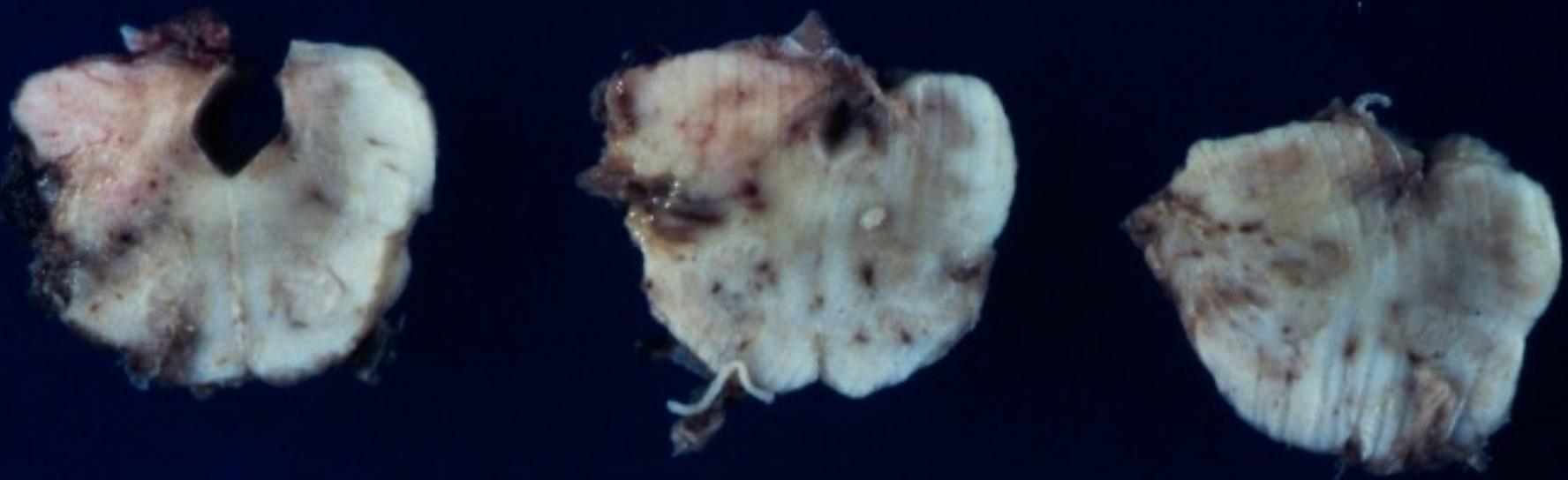

cm

1

2

3

4

5

6

SPECIMEN

DATE

Acute Lateral Medullary Syndrome Infarct



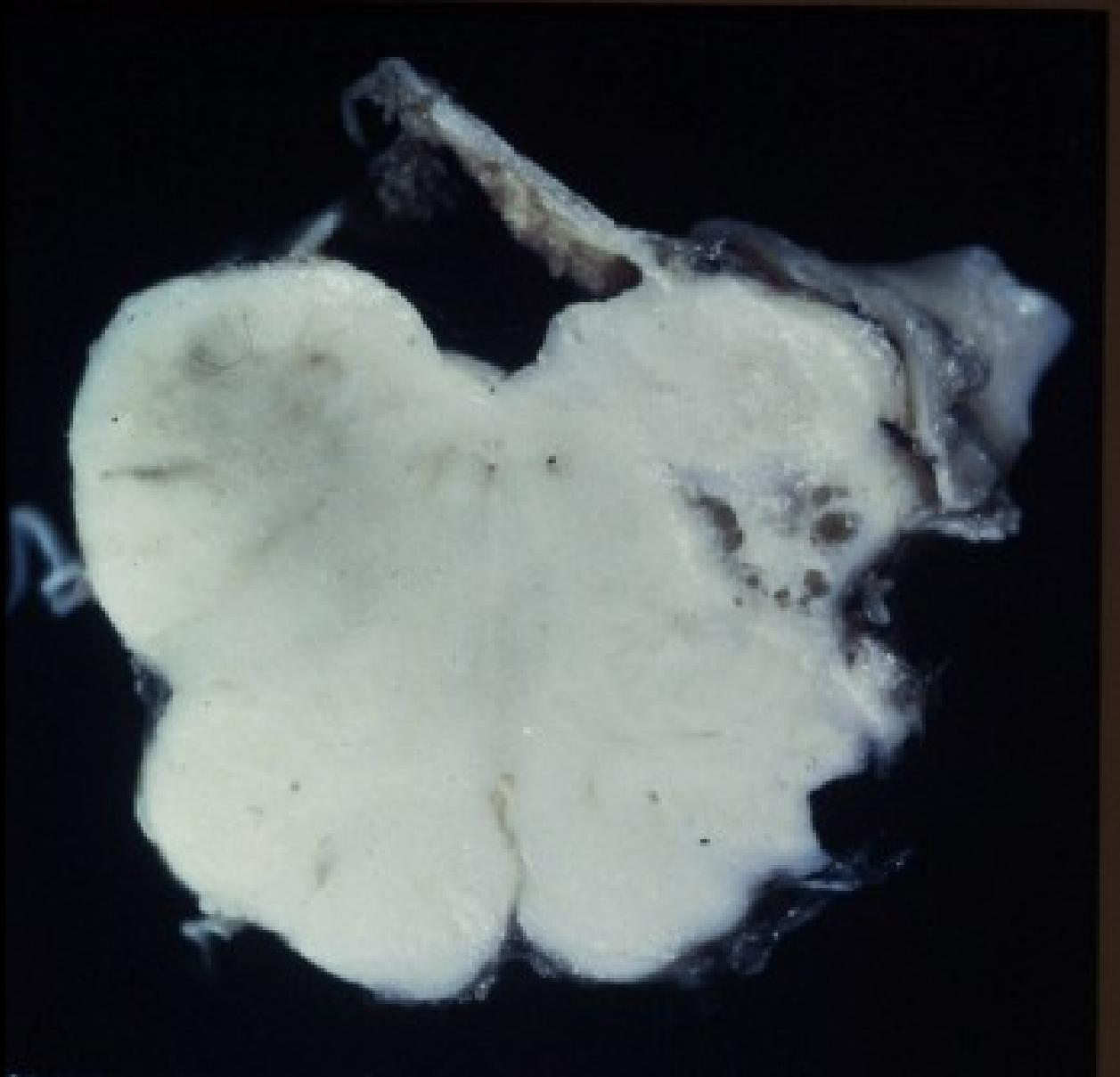

Old Lateral Medullary Syndrome Infarct