

# Lesion Localization in Neurologic Disease

## Neurological Exam

### Motor and Sensory Exams

Mental Status Exam

Cranial Nerve and Cerebellar Exams

Reflexes



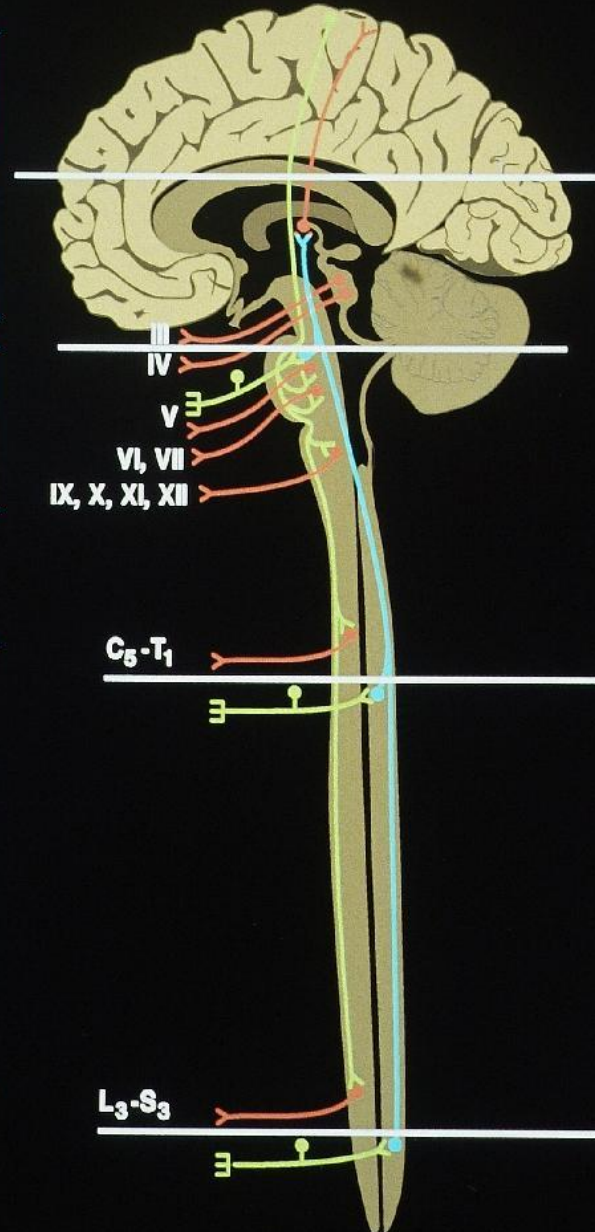

16  
517



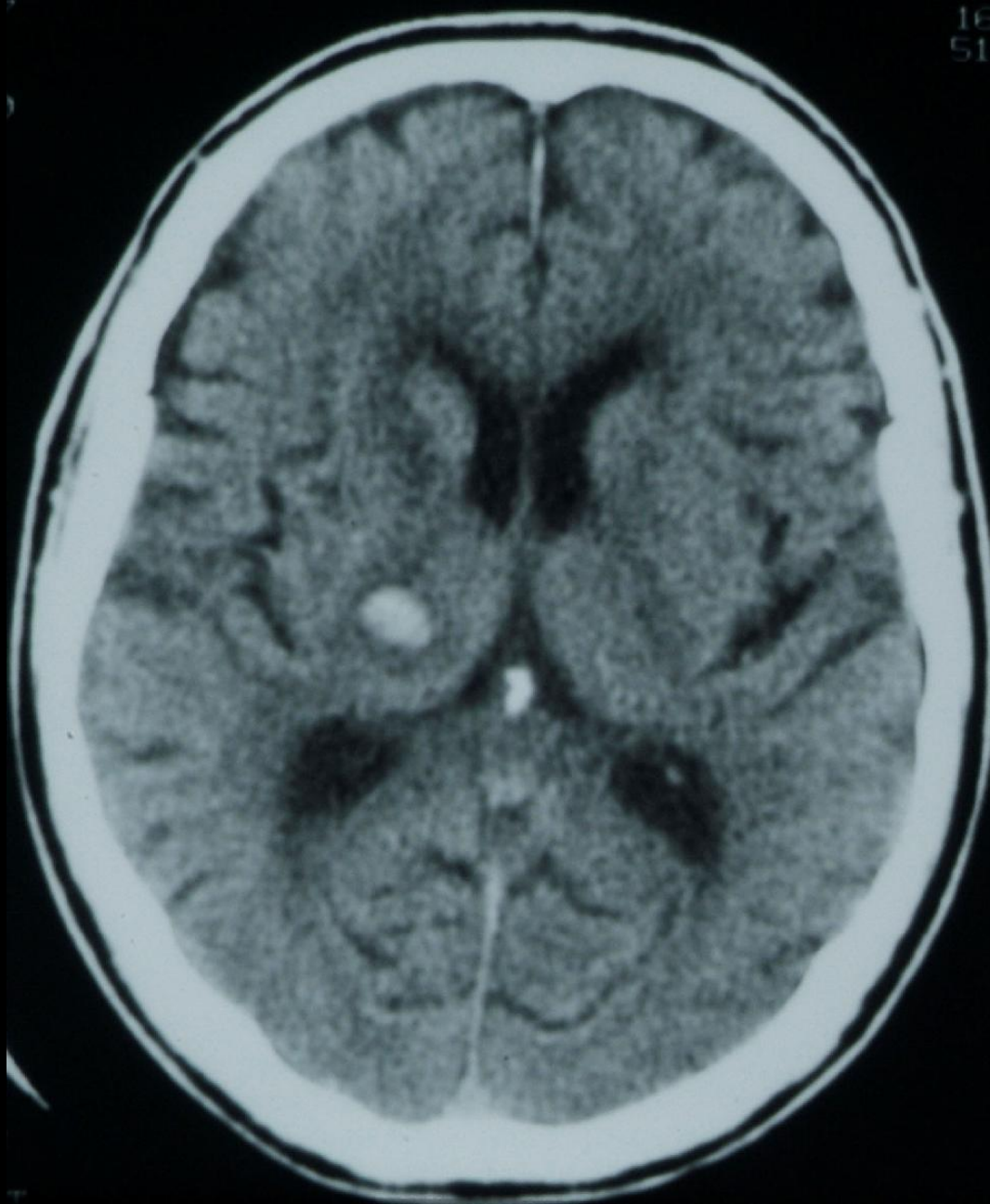

Right

Left

Horizontal CT Scan without Contrast

12/15/88

