





OS

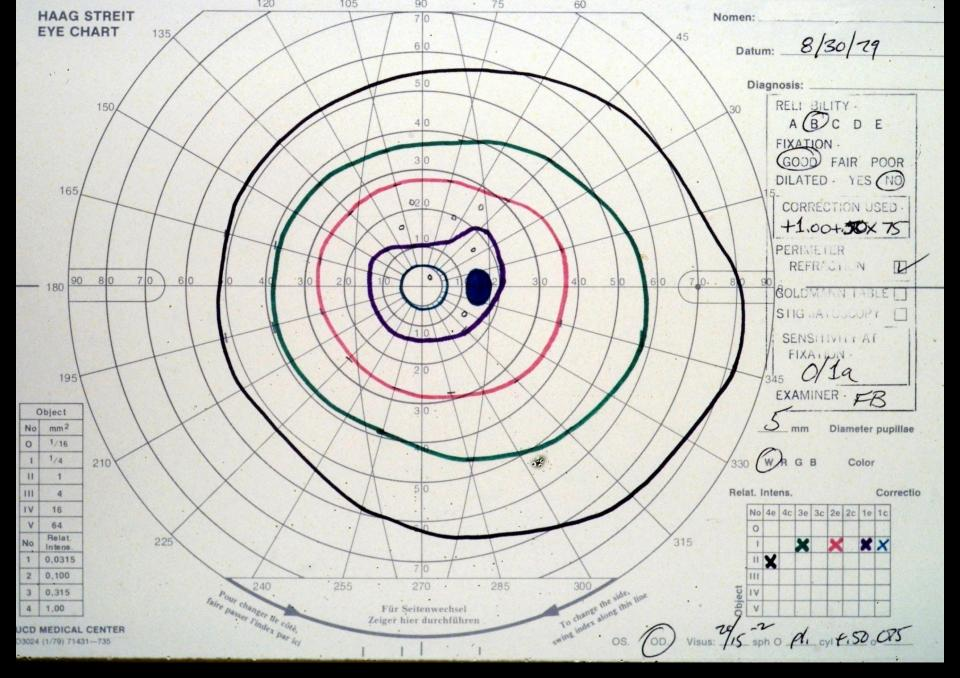

Goldmann Visual Fields: OD

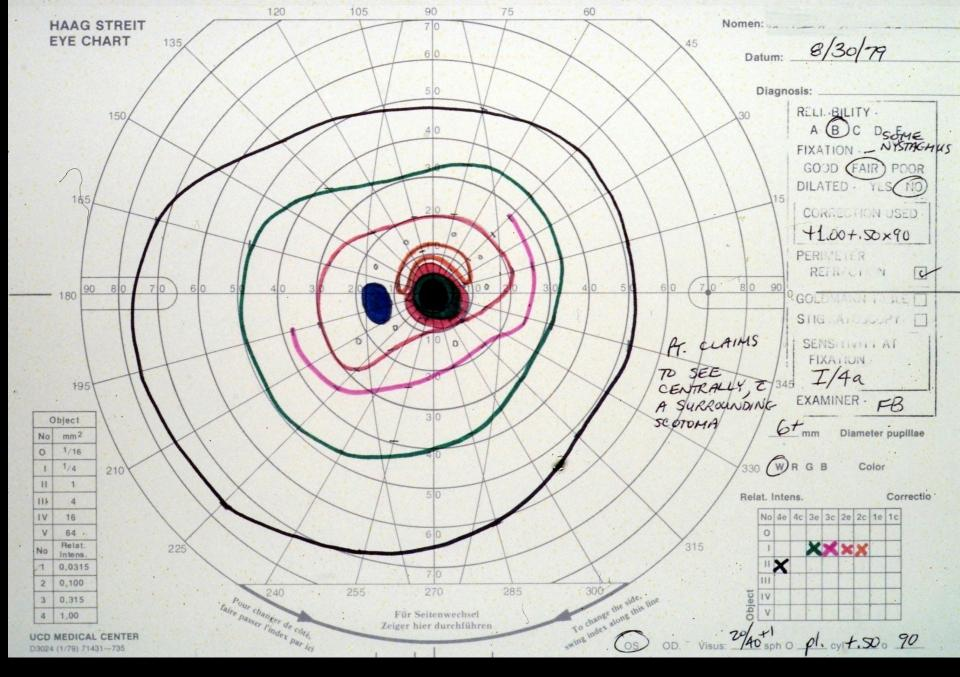

Goldmann Visual Fields: OS

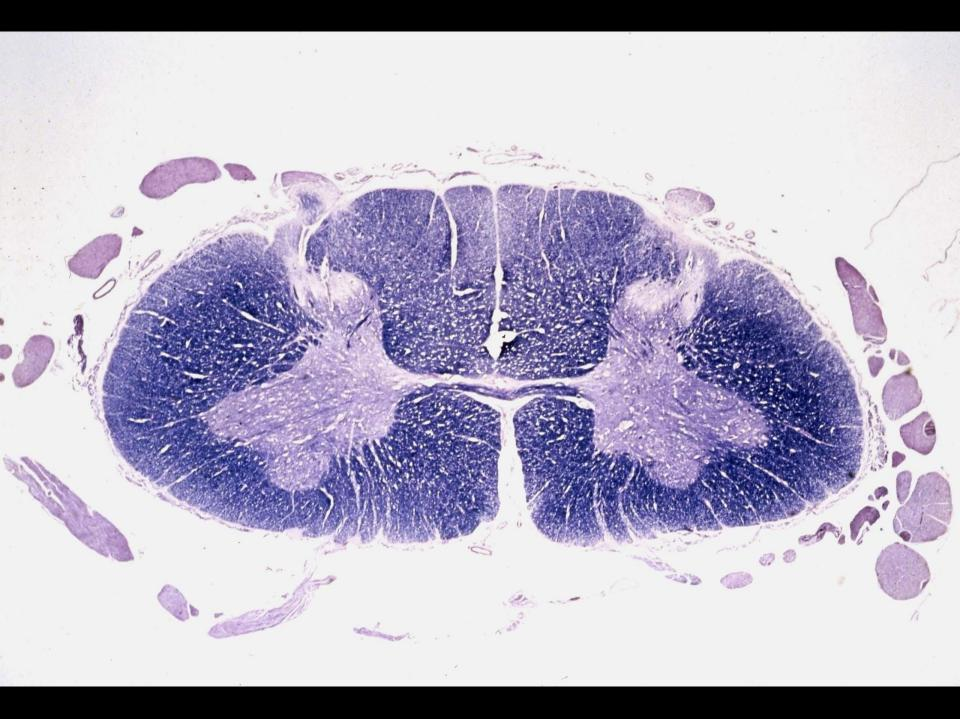

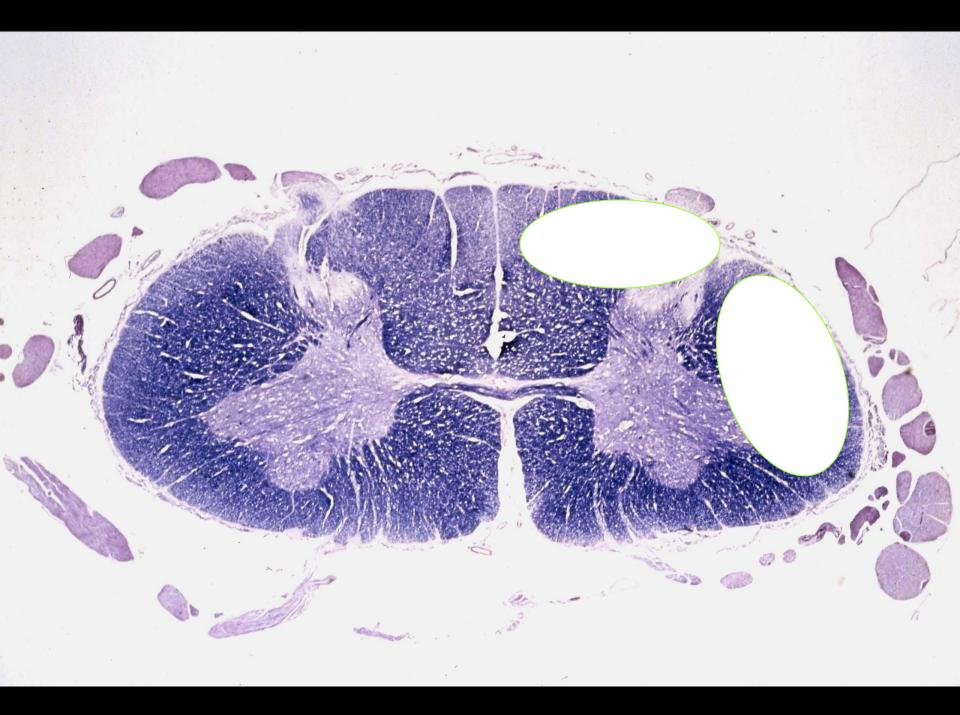

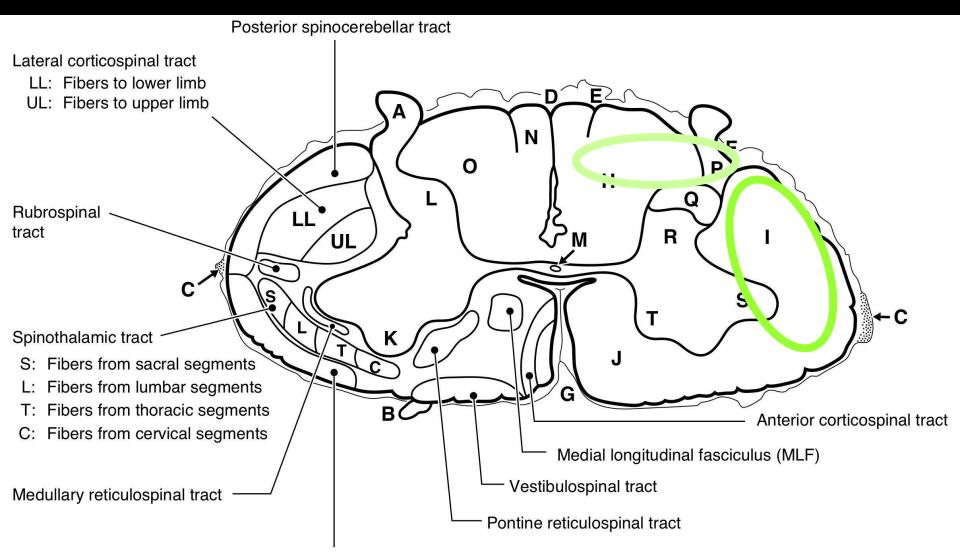

Anterior spinocerebellar tract