# Evaluation of the Injured Wrist

James C. Puffer, M.D. Professor Emeritus of Clinical Family Medicine David Geffen School of Medicine at UCLA

#### The Case of the Sprained Wrist

A nineteen-year-old male gymnast landed on his dorsiflexed wrist after falling from the horizontal bar during practice. The athletic trainer suspects that he has sprained his wrist and immediately ices it. He advises the athlete to continue icing that evening and use over the counter NSAIDs if needed for pain. The next morning, he is referred to your your sports medicine clinic after re-evaluation in the training room. He presents with a painful, swollen wrist which he is unable to move without significant discomfort.

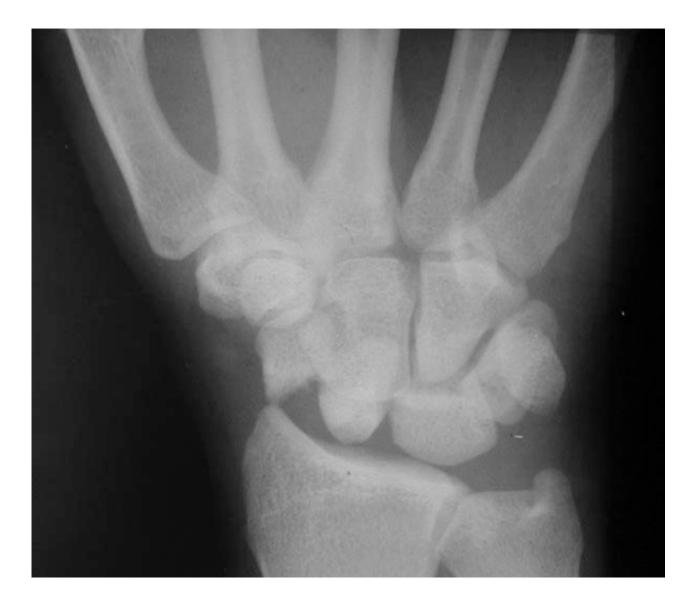

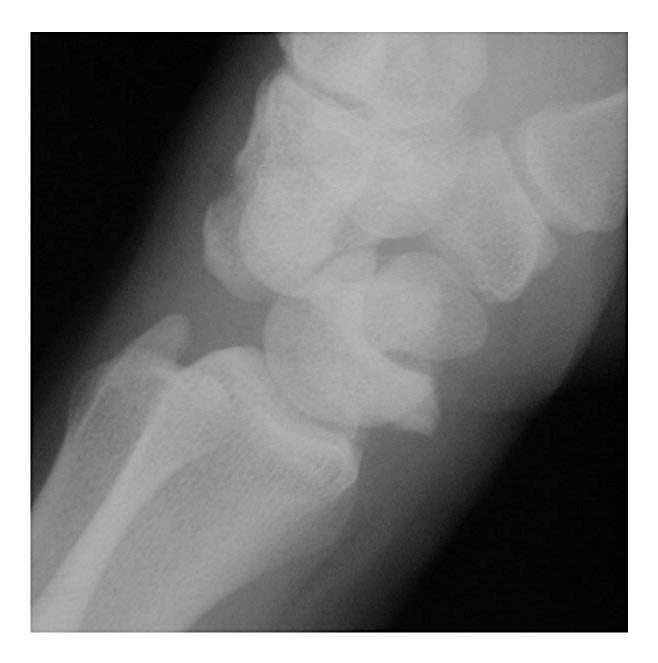

#### THE FALL ON AN OUTSTETCHED HAND

FOOSH INJURIES Path of progressive perilunate instability

Scaphoid fractured

Carpal ligaments torn

Transverse carpal ligaments

Radius

Uln

### Fall On an Outstretched Hand (FOOSH) Mechanism of Injury

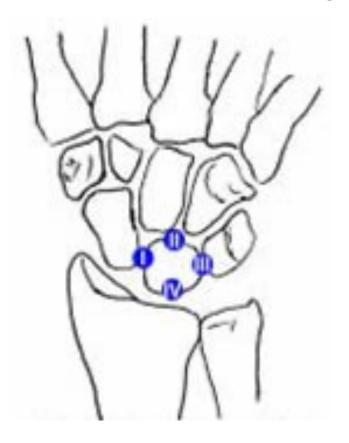

# **Mayfield Classification of Injury**

- Stage I Scapholunate dislocation resulting from a tear in the scapholunate interosseous ligament and radiolunate ligament
- Stage II Lunate-capitate subluxation resulting from injury to the capitolunate joint
- Stage III Lunate-triquetral dislocation resulting from injury to the triquetrolunate interosseous ligament
- Stage IV Lunate dislocation resulting from dorsal radiolunate ligament injury

Mayfield JK et al. *J Hand Surg Am* 1980;5(3):226-41.

# FOOSH Injury Patterns

- Scaphoid fracture
- Scapholunate dissociation
- Trans-scaphoid perilunate dislocation
  - Perilunate dislocation
- Lunate dislocation
  - Isolated lunotriquetral

injury (radial deviation)

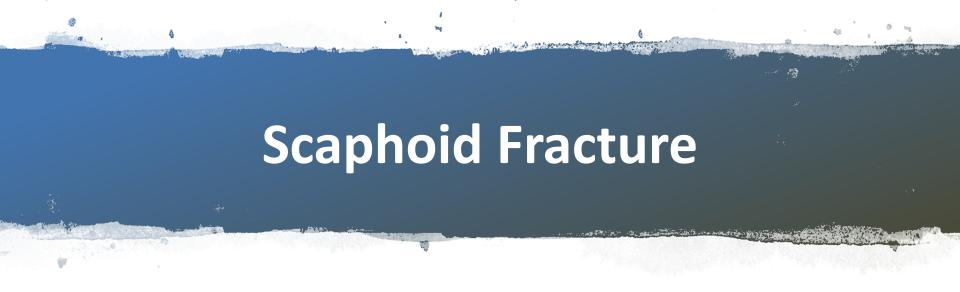

- Most common carpal fracture (60%)
- 65% of fractures occur at the waist; 25% proximal third; 10% distal third
- Transverse fracture patterns more stable than vertical or oblique patterns
- Blood supply retrograde from distal to proximal pole
- Incidence of avascular necrosis (AVN) 100% for proximal fifth and 33% for proximal third fractures

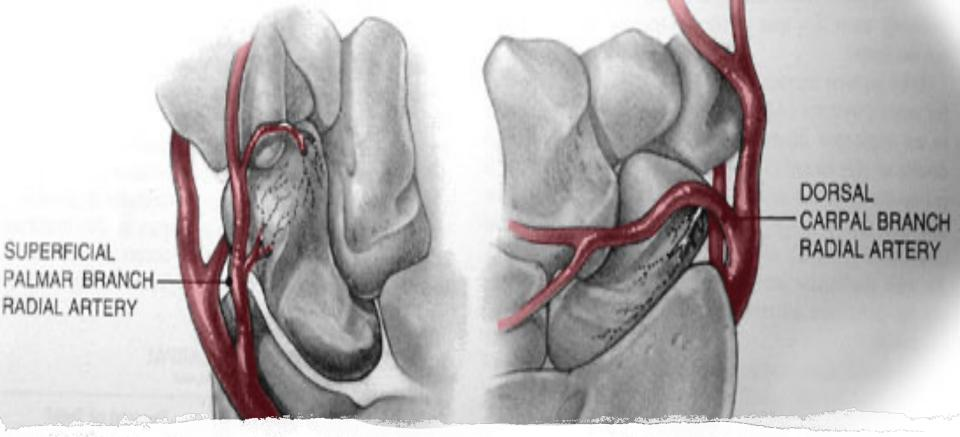

#### Scaphoid Fracture Vascular Supply

- Primary: Dorsal carpal branch of the radial artery
- Secondary: superficial palmar branch of volar radial artery

#### **Scaphoid Fracture** Physical Examination

- Wrist swelling
- Ecchymosis, hematoma or gross deformity seen rarely
- Pain with resisted pronation
- Anatomic snuff box tenderness dorsally
- Scaphoid tubercle tenderness volarly
- Axial loading through thumb MC produces pain (Scaphoid Compression Test)

#### **Scaphoid Fracture Physical Examination**

#### **Anatomic Snuff Box**

#### **Scaphoid Tubercle**

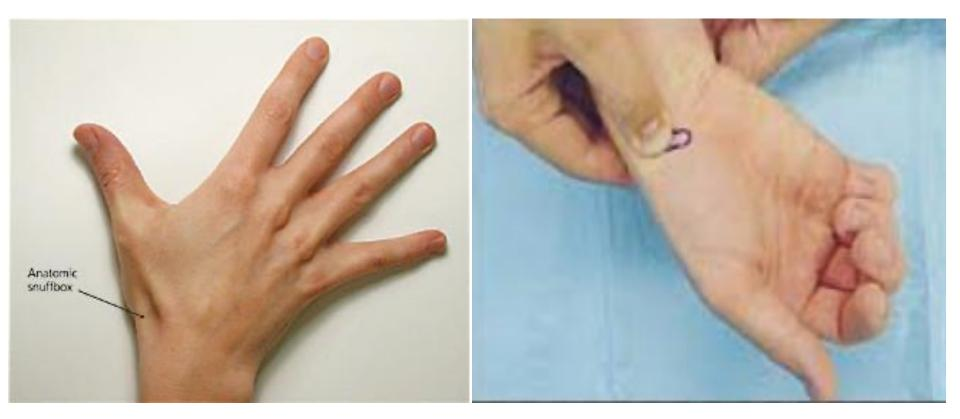

#### Scaphoid Fracture Imaging

- Standard wrist radiographs with scaphoid view (wrist in 30<sup>o</sup> extension and 20<sup>o</sup> of ulnar deviation)
- MRI useful if initial radiographs are negative in the athlete allowing early return to play if no fracture identified
- CT scan best modality to evaluate fracture location, angulation, displacement, fragment size, and progression of nonunion or union after surgery

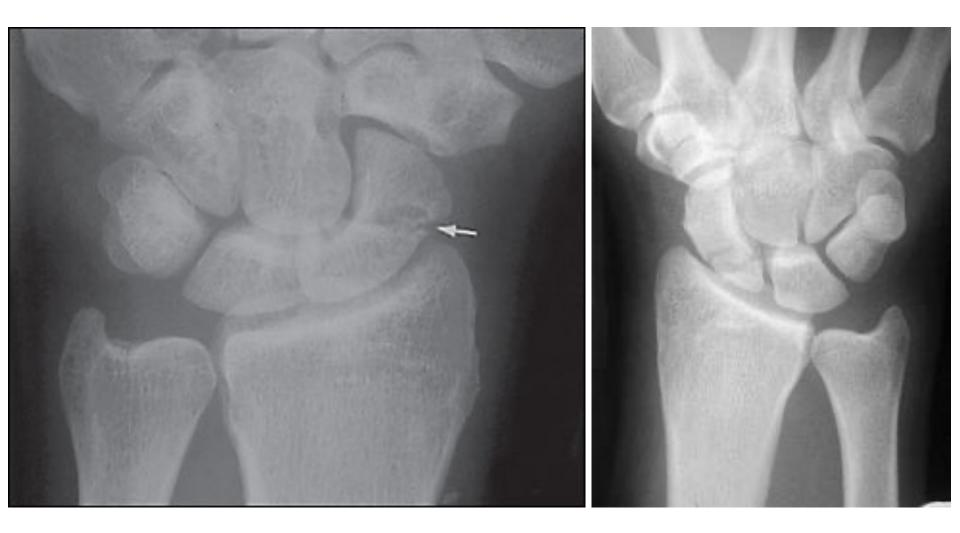

#### Scaphoid Fracture Advanced Imaging

MRI: sensitivity and specificity approach 100% for occult fractures

CT: 62% sensitivity and 87% specificity for determining stability and fracture

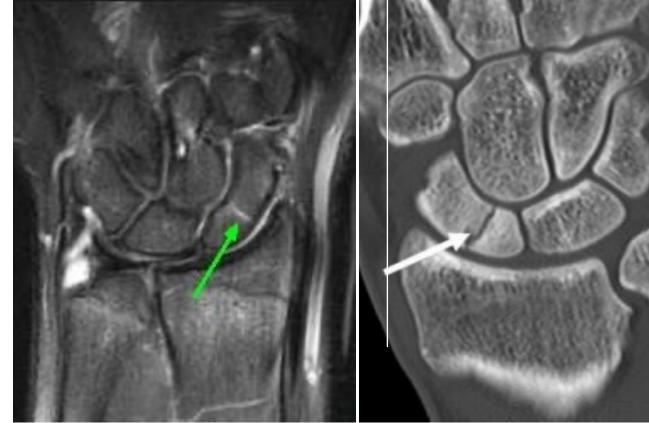

#### Scaphoid Fracture Nonoperative Treatment

- Stable non-displaced fractures
- Union rate of 90-95% with less than 1mm displacement
- Minimal motion at fracture site with short arm cast (McAdams TR et al. *Clin Ortho Rel Res* 2003; 411:255-259)
- Randomized controlled trial (Clay NR et al. J Bone Joint Surg [Br] 1991;73:828-32) and systematic review (Tait MA et al. JBJS 2016; 4[9]) demonstrate no difference in healing rates for SAC vs. short arm thumb spica cast

#### Scaphoid Fracture Nonoperative – Short Arm Cast

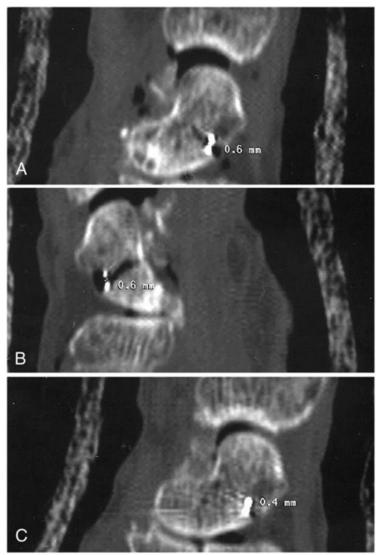

Neutral

Pronation

#### **Supination**

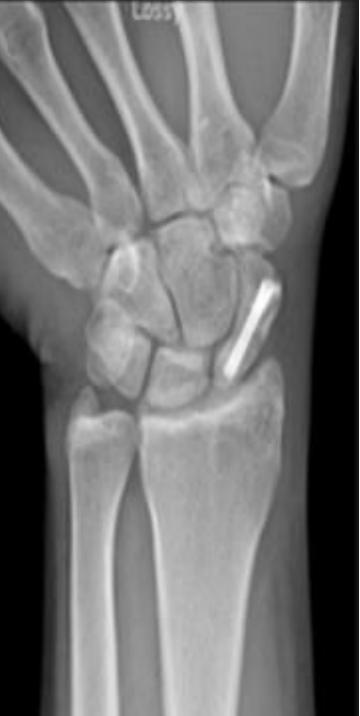

#### Scaphoid Fracture Percutaneous Screw Fixation

- Proximal pole fractures
- Displaced fractures without significant angulation or deformity
- Nondisplaced waist fractures when faster return to work or sports is desired
- Union rates 90-95%

Scaphoid Fracture Open Reduction Internal **Fixation** 

- Significantly displaced fracture patterns
- 15° scaphoid humpback deformity
- Radiolunate angle > 15° (DISI)
- Intrascaphoid angle of > 35°
- Scaphoid fractures associated with perilunate dislocation
- Comminuted fractures
- Unstable vertical or oblique fractures

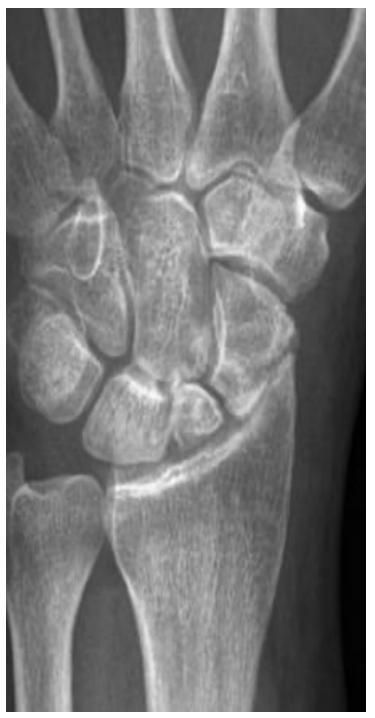

#### Scaphoid Nonunion Advanced Collapse (SNAC Wrist)

- Advanced collapse and progressive arthritis of the wrist associated with scaphoid nonunio
- Begins at the radioscaphoid articulation and advances to midcarpal/pancarpal arthritis
- Patients with > 5 years of scaphoid nonunion or proximal pole AVN have worse outcomes

# Scapholunate Dissociation

- Scapholunate interosseous ligament critical for carpal stability
  - c-shaped structure connecting the dorsal, proximal and volar surfaces of the scaphoid and lunate
  - dorsal component provides the greatest constraint to scapholunate translation
  - proximal fibers have minimal mechanical strength
- SLIL tearing will position the scaphoid in flexion and lunate in extension

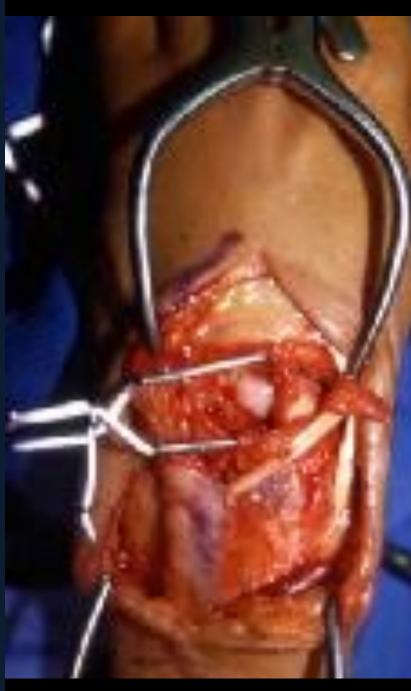

#### Scapholunate Dissociation Physical Examination

- Pain in the anatomical snuff box and/or over dorsal scapholunate interval
- Pain increases with the wrist moved into exaggerated extension and radial deviation
- Watson Test

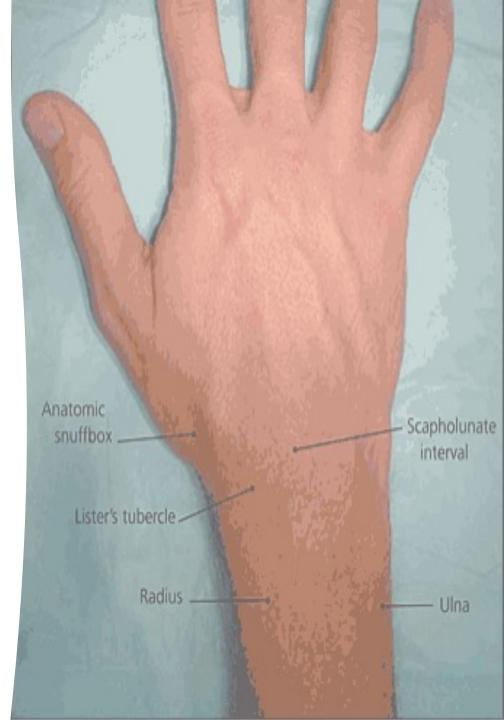

#### Scapholunate Dissociation Watson Test

- Pressure applied over the scaphoid tubercle while wrist is moved from ulnar to radial deviation
- Positive test "clunk" as the proximal pole of the scaphoid subluxes dorsally over the radius
- Specific, but not a sensitive, test

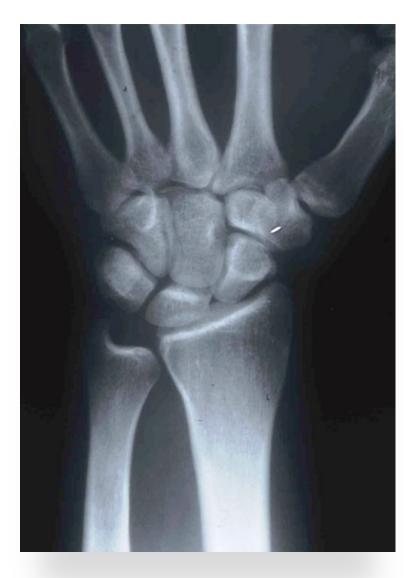

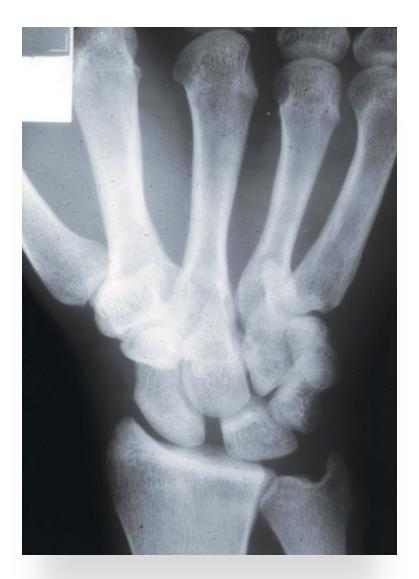

Scapholunate Dissociation AP Radiographs

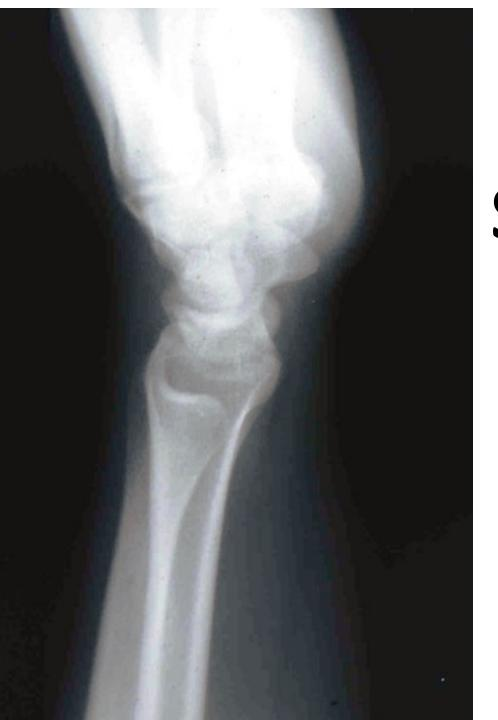

# Scapholunate Dissociation Lateral Radiograph

### Scapholunate Angle

- Normal = 30-60<sup>o</sup>
- (Average = 47°)
- Dorsal Intercalated Segment Instability (DISI) = >70°
- Volar Intercalated
  Segment Instability
  (VISI) = <30°</li>

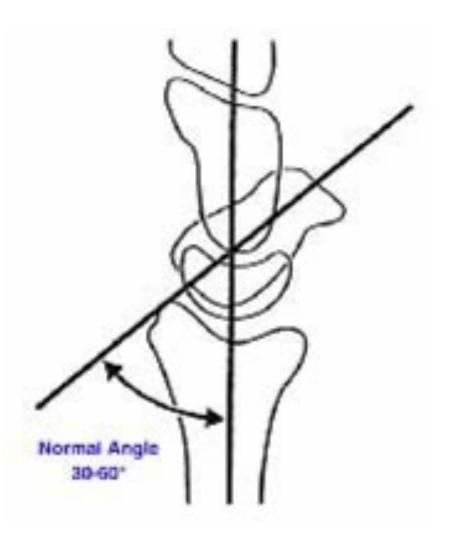

#### **The Intercalated Segment**

• "The term and concept 'intercalated segment' appears widely in the medical literature. In the context of wrist mechanics, this concept emphasizes how little direct control is exerted over the proximal carpal row. Rather, the motion of these bones is governed by a host of extraneous factors including the geometry of the articular surfaces, the forces applied, and the integrity of the constraining soft tissues."

• Gold HP et al. J Hand Surg 2015; 40:2471-72

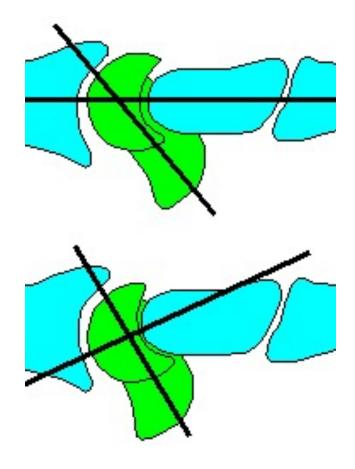

••••

Scapholunate Dissociation

DISI Deformity Lateral Radiograph

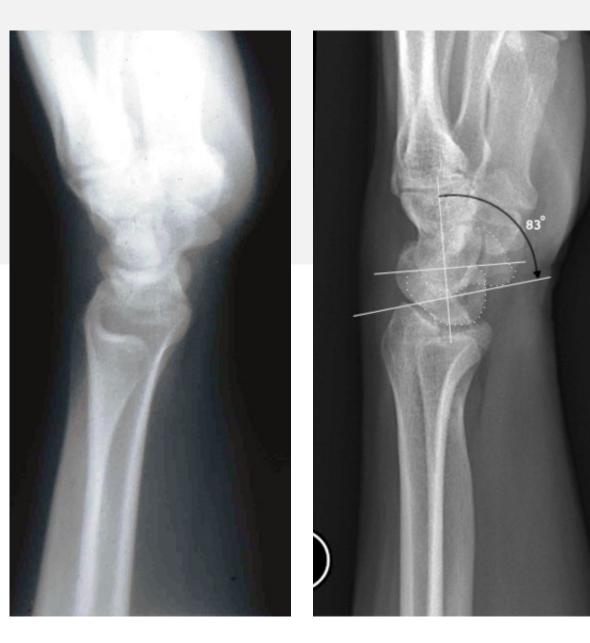

#### Scapholunate Dissociation Treatment

- Cast immobilization
- Scapholunate Interosseous Ligament Repair
- Scapholumate Interosseous Ligament Reconstruction

#### Scapholunate Advanced Collapse

#### Stage One

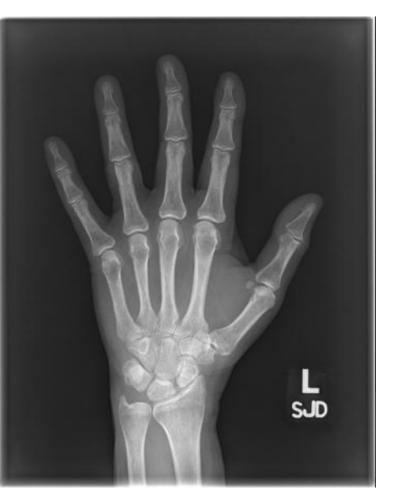

#### Watson Stages

- Stage One: Arthritis between scaphoid and radial styloid
- Stage Two: Arthritis between scaphoid and entire scaphoid facet of the radius
- Stage Three: Arthritis between capitate and lunate

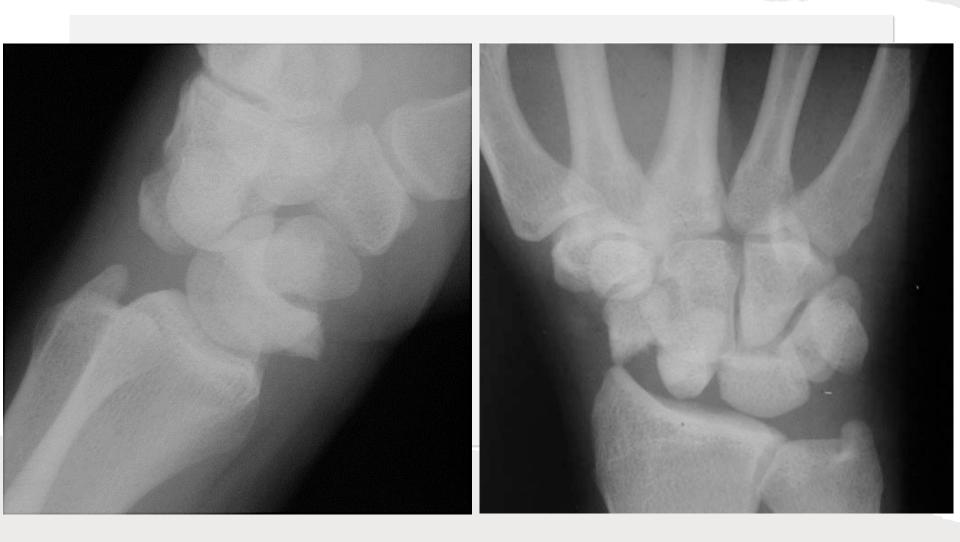

#### **Perilunate Dislocation**

#### PERILUNATE DISLOCATION Physical Examination

- Perilunate dislocation can appear with considerable swelling.
- A miniature dinner-fork deformity often is present.
- The edge of the capitate may be palpable if the swelling is not profound.
- Snuff box tenderness may be present if the scaphoid was fractured.

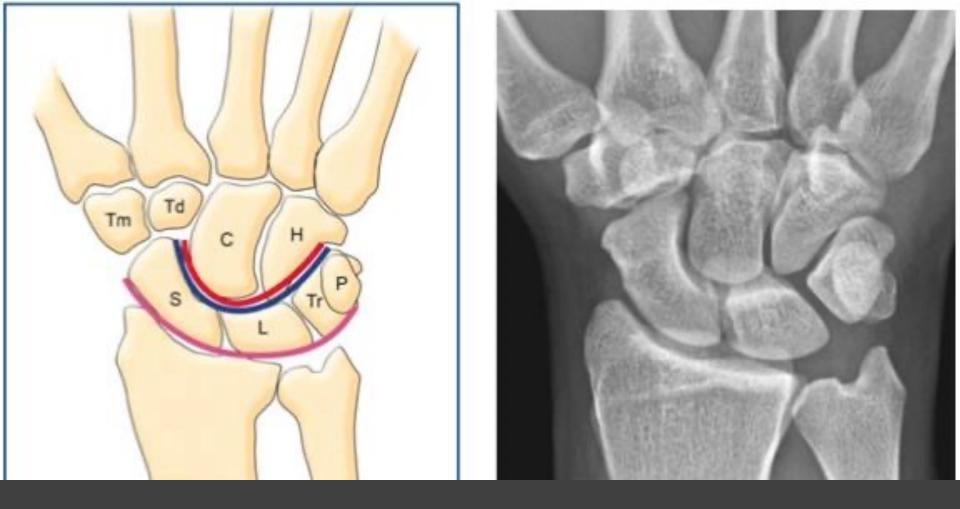

#### Interpreting Wrist Radiographs Gilula's Arc

#### The Four C's



#### **Lunate versus Perilunate Dislocation**

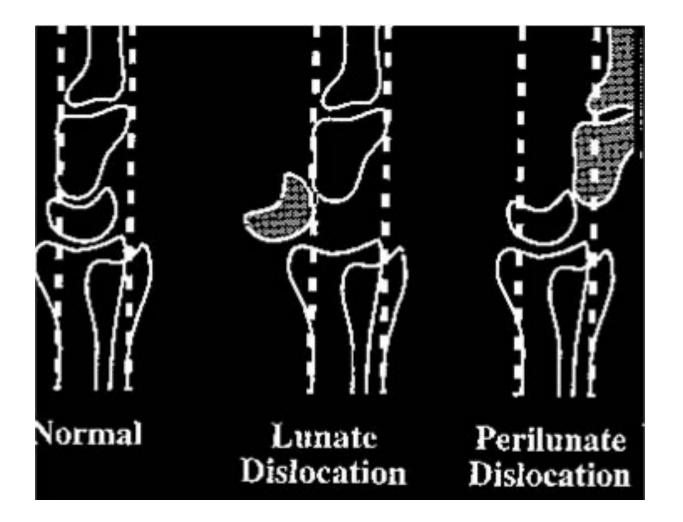

#### **Perilunate Dislocation**

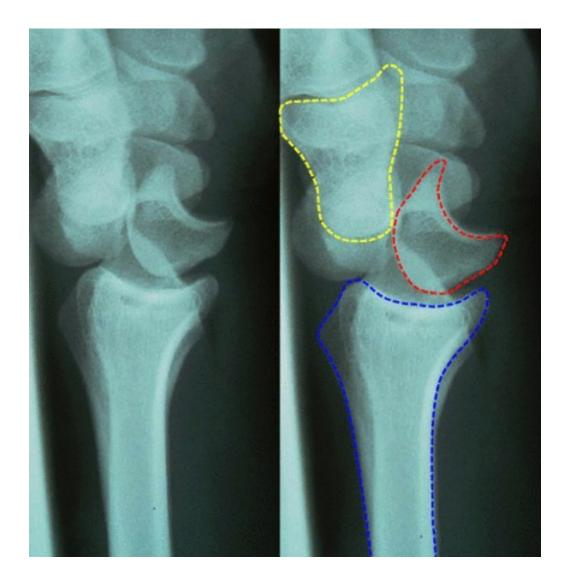

#### **Perilunate Dislocation**

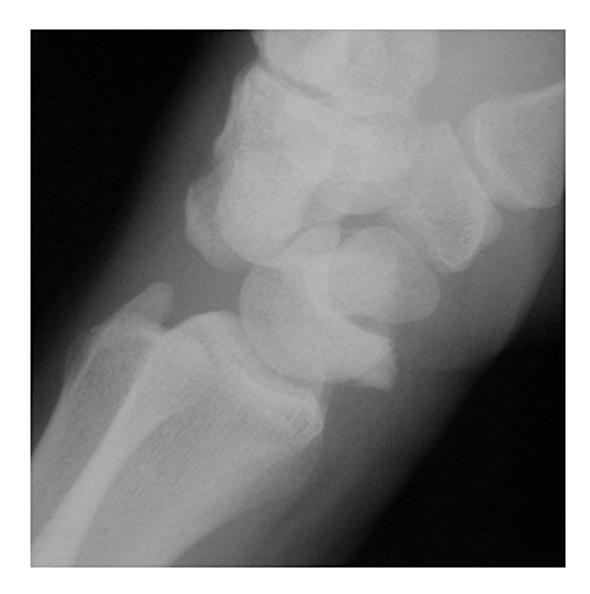

#### **Lunate Dislocation**

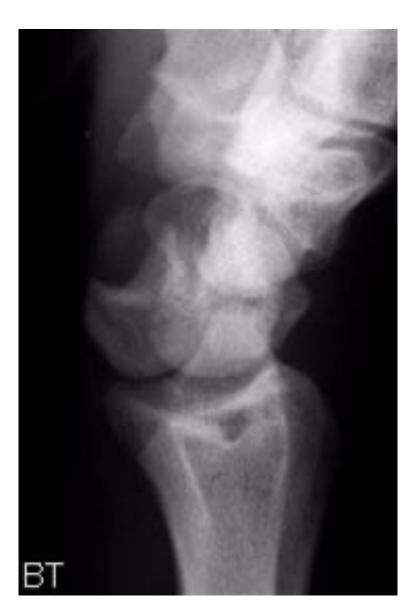

#### **Lunate Dislocation**

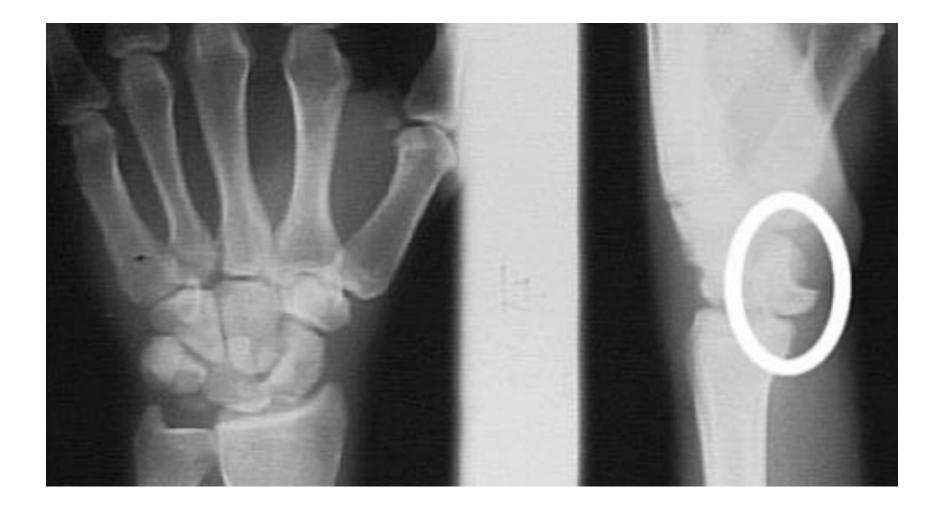

#### **Transcaphoid Perilunate Dislocation**

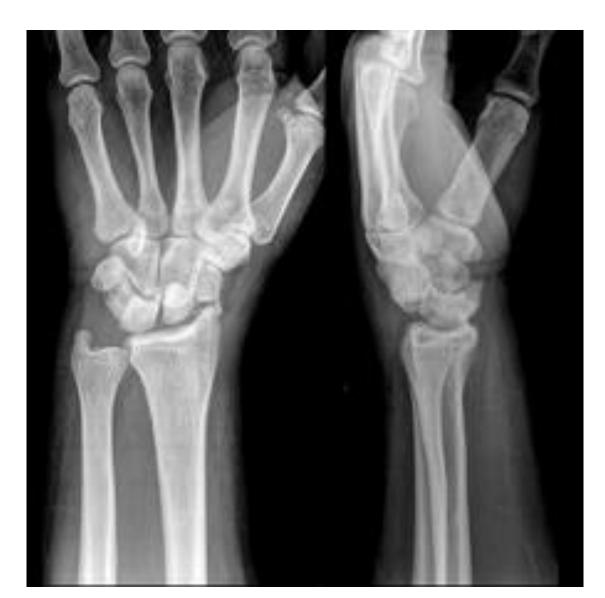

## CARPAL DISLOCATION Treatment

- To achieve optimal results, all perilunate dislocations and all perilunate fracture dislocations require accurate open reduction and internal fixation as soon after injury as possible.
- The dislocation should be reduced as soon as possible.
- This may be performed in the emergency department, with delay of the definitive surgical procedure.

## CARPAL DISLOCATION Treatment

- Closed reduction may be attempted after a complete neurovascular examination is performed and proper radiographs are obtained.
- Adequate anesthesia guaranteed with an axillary block or general anesthesia.
- Closed reduction may be difficult if not impossible; the patient should be advised that open reduction may be needed.

# **CARPAL DISLOCATION** Reduction Techniques

- Perilunate dislocation: initial dorsiflexion, followed by gradual volar flexion. Pronation is then used to reduce the capitate back into the lunate.
- Lunate dislocation: the steps of perilunate reduction are followed by the operators stabilizing the lunate with their thumb as the capitate is brought into palmar flexion.
- With a scapholunate dislocation, the wrist is dorsiflexed and radially deviated.

#### Perilunate Dislocation Post Reduction

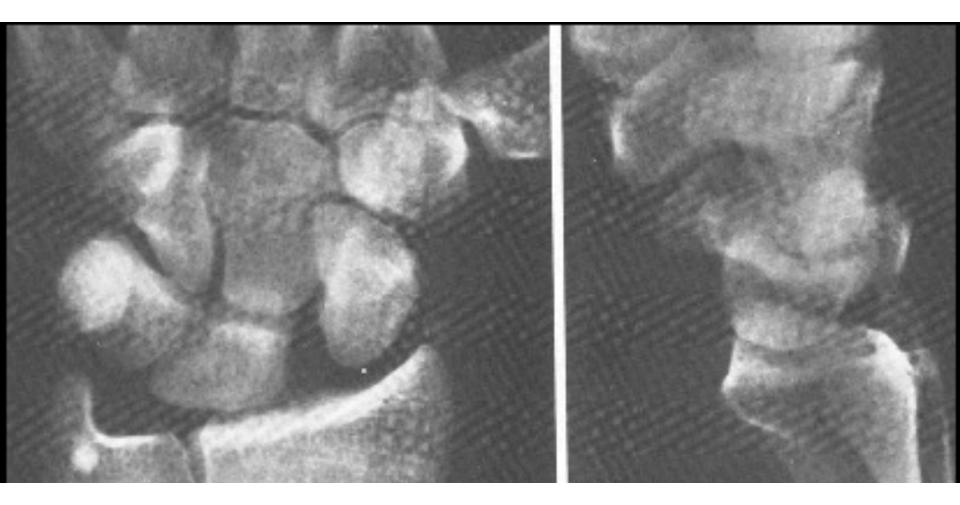

## CARPAL DISLOCATION Treatment

- Once closed reduction is attempted, PA and lateral images are obtained to confirm adequate reduction.
- Once reduced, the extremity is elevated and iced until the definitive procedure is performed.
- If closed reduction cannot be obtained in the emergency department, the patient must be promptly taken to the operating room for open reduction.
- Median nerve palsy is the most common complication following delay in the reduction of perilunate dislocation and perilunate fracture dislocations.

#### Lunotriquetral Ligament Injuries

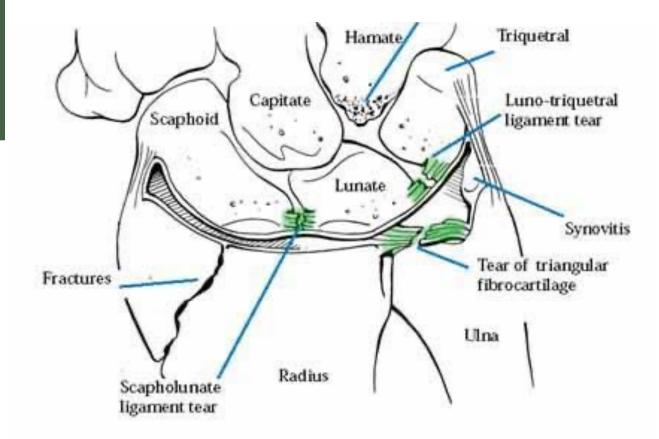

# Lunotriquetral Ligament Injuries

- Second most common intercarpal ligament injury
- Only one sixth as common as scapholunate ligament injury
- May occur with a FOOSH or twisting injury
- Wrist in hyperextension or extension with radial deviation
- Presents with ulnar sided wrist pain
- Pain worse with pronation and ulnar deviation power grip
- A click on loading of the wrist may be noted

#### Lunotriquetral Ligament Injuries Differential Diagnosis

- Triquetral Fracture
- Distal Ulna Fracture
- Triangular Fibrocartilage Complex (TFCC) Injury
- Pisotriquetral Sprain
- Extensor Carpi Ulnaris Tendonitis

#### Lunotriquetral Ligament Injuries Physical Examination

Palpable pain at lunate-triquetral joint dorsally

Positive ballotment or Lunotriquetral shuck test

- grasp the lunate between the thumb and index finger of one hand while applying alternative dorsal and palmar loads across the triquetrum with the thumb and index finger of th other hand
- positive test elicits pain, crepitus or increased laxity, suggesting lunotriquetral interosseous injury

#### Lunotriquetral Ligament Injuries Radiographs

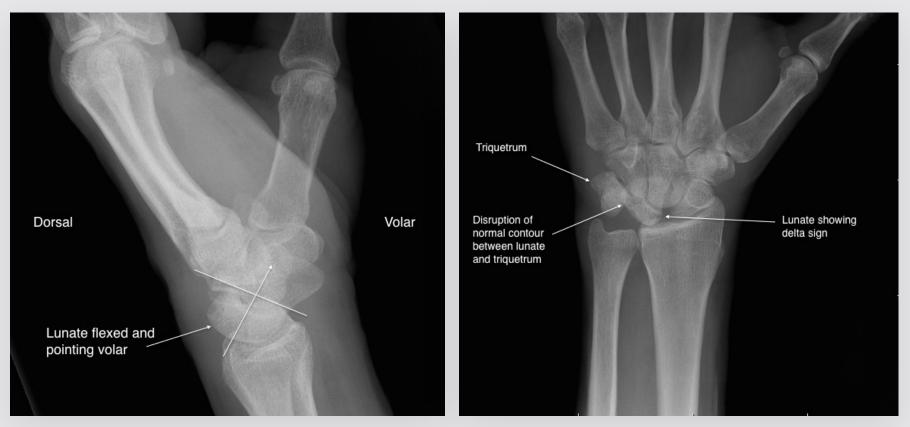

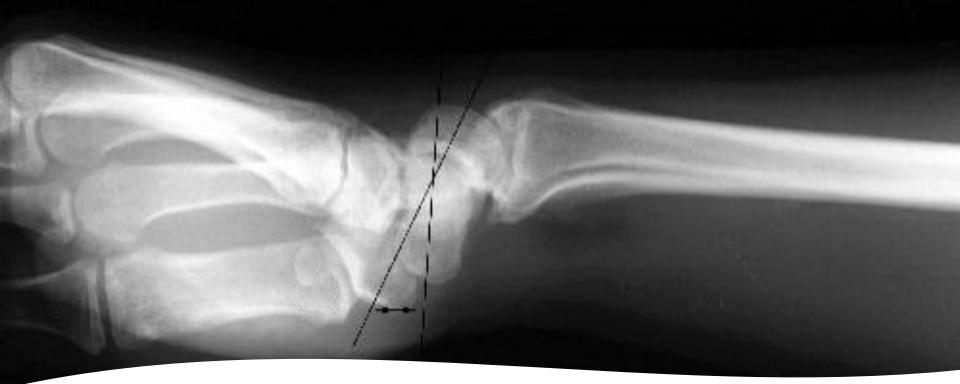

Lunotriquetral Ligament Injuries VISI Deformity

- Disruption of the dorsal radiocarpal and volar radiolunate ligaments
- Unopposed pull of the scaphoid brings the lunate into flexion
- Scapholunate angle < 30 degrees

Lunotriquetral Ligament Injuries Treatment Eighty percent of injuries without a VISI deformity will heal with conservative treatment – cast immobilization for 6 weeks

Acute instability treated surgically – ligament repair with k-wire fixation

Chronic instability – lunotriquetral fusion