The Role of Neuroimaging in Translational Cognitive Neuroscience

Roland Zahn, MD, PhD

Abstract: Despite the current enthusiasm for neuroimaging as a key method in translational neuroscience, there is a lack of debate about the nosological framework within which neuroimaging measures should be related to diagnostic categories. Here, the aim was to stimulate a debate about the role of cognitive neuroscience and neuroimaging in mediating between molecular/ genetic, clinical diagnostic, and symptom-based descriptions of neuropsychiatric disorders. The diagnostic role of neuroimaging in translational neuroscience is stressed, namely, to be combined with cognitive measures to define cognitive-anatomical syndromes as an intermediate diagnostic category that mediates between clinical diagnoses and psychoreactive as well as neurobiological etiologic factors. This multilevel approach will be illustrated by reviewing recent insights into the cognitive-anatomical basis of inappropriate social behavior and social knowledge in frontotemporal dementia and by discussing its implications for the study of neuropsychiatric disorders such as major depressive disorder in which neuroanatomical abnormalities are more subtle.

Key Words: translational medicine, nosology, psychiatry, neurology, major depression, frontotemporal dementia, social cognition, social knowledge, moral emotions, moral sentiments, guilt

(Top Magn Reson Imaging 2009;20: 279-289)

ranslational neuroscience is an emerging discipline and is part of the recently launched field of translational medicine, defined as the effort to use basic research advances (ie, studies of biological processes) to develop new therapies or medical procedures.¹ Here, I argue that the success of translational neuroscience will depend on linking basic insights from cognitive neuroscience, which often relies on neuroimaging in healthy populations with clinical neuropsychiatric disorders. The methodological challenges of translating "basic" cognitive neuroscience into clinical neuropsychiatry are significant, and therefore, I propose a methodological framework labeled as "translational cognitive neuroscience" to highlight its bridging function between "translational molecular neuroscience" and clinical neuropsychiatry. For a definition of the aims of basic cognitive neuroscience, translational cognitive neuroscience, and clinical neuropsychiatry, see Figure 1.

The translational cognitive neuroscience approach proposed here aims to identify the cognitive-anatomical components that are disrupted in neuropsychiatric disorders. Cognitive-anatomical components refer to cognitive (including emotional) components linked with particular neuroanatomical substrates. The term neuropsychiatric disorders is used here to refer to all central nervous system disorders irrespective of their cause, whether due to marked macroanatomical abnormalities or other neurobiological factors and irrespective of the degree to which they require additional reaction to psychological (including culturally shaped) experiences and are thus modulated by learning. The proposed focus on the identification of cognitiveanatomical underpinnings of neuropsychiatric disorders is a subtle but important difference from translational neuroscience in its currently practiced form, which uses cognitive neuroscience methods such as neuropsychological test examination or functional magnetic resonance imaging (MRI) mainly to replace or refine clinical diagnoses when making correlations with molecular or genetic factors of etiology.

As Kendler pointed out,² there is still a divide within psychiatric nosology (ie, the science of defining and classifying psychiatric illnesses) between "hard reductionism (all psychiatric illness is best explained solely in terms of molecular neuroscience) and hard emergentism (all psychiatric illness is best explained solely in terms of specified mental or social mechanisms and cannot be deduced from biology)." Kendler's suggestion is to find a middle ground between these extremes by using a multilevel approach that aims to decompose first the simple subsystems at different levels (eg, molecular, psychological) and then to study their complex interactions, but without aiming to find one-to-one correspondences between units at different levels.² Here, I suggest a methodological framework for implementing such a multilevel approach to understand the relationship of neurobiological and psychoreactive pathogenetic factors with symptoms of neuropsychiatric disorders and highlight the critical role of neuroimaging.

Translational cognitive neuroscience is related to the "cognitive neuropsychiatry" approach proposed by Halligan & David³ defined as aiming to establish "the functional organization of psychiatric disorders within a framework of cognitive neuropsychology and linking this framework to relevant brain structures and their pathology." Cognitive neuropsychology is a branch of cognitive neuroscience emphasizing the importance of single-case analyses and establishing the separation of cognitive components by demonstrating their dissociation in patients with neurological disorders.⁴ The cognitive neuropsychological method has led to a wealth of valuable data and to refined models of higher cognitive functions. The classic models of cognitive neuropsychology, however, did not primarily aim to identify the anatomical localization of cognitive components, which was partly due to the difficulty of establishing simple lesion localization-cognitive function associations in case series, especially when relying on low-spatial-resolution imaging methods such as computed tomography (CT) and single photon emission CT (SPECT) in the early days of cognitive neuropsychology.

From the University of Manchester, School of Psychological Sciences, Neuroscience and Aphasia Research Unit, Manchester, UK.

Reprints: Roland Zahn, MD, PhD, The University of Manchester, School of Psychological Sciences, Neuroscience and Aphasia Research Unit, Manchester, M13 9PL, UK (e-mail: roland.zahn@manchester.ac.uk).

The author was supported by a Stepping Stones Fellowship from the Faculty of Medical and Human Sciences and Institute of Health Sciences,

University of Manchester, Manchester, UK.

Copyright © 2010 by Lippincott Williams & Wilkins

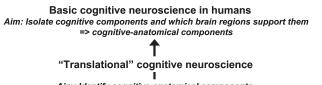

Aim: Identify cognitive-anatomical components underlying the symptoms of neuropsychiatric disorders

Clinical Neuropsychiatry Aim: Detect neuropsychiatric disorders, identify and treat their causes

FIGURE 1. The aims of basic, translational cognitive neuroscience and clinical neuropsychiatry are depicted.

Modern structural MRI, positron emission tomography (PET), MR spectroscopy, MR diffusion-weighted imaging, and perfusion MRI, together with larger numbers of cases, have improved our ability to link specific cognitive functions with localization of lesions. Perfusion MRI in acute stroke patients, for example, has been recently used to associate specific cognitive components of language abilities with hypoperfusion in particular brain regions.⁵ With the advent of functional MRI (fMRI) in the 1990s, a novel way of establishing associations between anatomical brain regions and their cognitive functions became available. This has contributed to the emergence of "cognitive neuroscience" as a field that integrates insights from the basic neurosciences in animals with the study of higher cognition in humans using either neuroimaging (including neurophysiological brain mapping such as electroencephalography) in healthy people or neuropsychological test examination in patients with neuropsychiatric disorders.

Although neuroimaging and neuropsychological measures are widely used within the context of translational neuroscience, the arising theoretical and methodological questions of how to meaningfully do so are elusive. Here, the following core questions are discussed:

- 1. What are the best clinical measures for translational neuroscience research: clinical diagnoses as defined by international classification systems, clinical symptoms, syndromes, or surrogate imaging biomarkers?
- 2. What are the necessary levels of modeling the pathogenesis of neuropsychiatric disorders: psychosocial, cognitive, cognitive-anatomical, or molecular?
- 3. How many levels of description should successful models of neuropsychiatric disorders have?
- 4. How should different levels of description be related with each other in translational neuroscience research?
- 5. What is the role of neuroimaging for etiopathogenetic models of neuropsychiatric disorders?

To address these questions, this article starts with briefly describing current approaches and controversies regarding clinical measures and surrogates in translational research and will then summarize different approaches to etiopathogenetic models of neuropsychiatric disorders in general. The translational cognitive neuroscience approach will be illustrated by applying it to the understanding of the pathogenesis of inappropriate social behavior in frontotemporal dementia (FTD) syndromes. Furthermore, I will propose how these methodological principles could be applied to understand neuropsychiatric disorders such as major depression that do not exhibit the same degree of macroanatomical abnormalities as can be found in dementias or cognitive disorders due to injury, inflammation, stroke, or brain tumors. The final section summarizes the main arguments and gives future perspectives for translational cognitive neuroscience research.

Clinical Measures in Translational Neuroscience Research

One of the keys to successful translational neuroscience are appropriate measures of the clinical disorder, which is the object of etiopathogenetic understanding or the target of therapeutic intervention. Neuropsychiatric symptoms are abnormal experiences or behaviors that cause significant suffering of either the patient or people whom the patient interacts with. It is this latter component of symptoms that makes a consideration of the sociocultural and personal norms that underlie definitions of abnormality and suffering inevitable in any nosology of neuropsychiatric disorders. Transcultural studies are therefore indispensible to establish transculturally stable associations between abnormalities of experiences or behavior and suffering. But even for disorders such as Alzheimer's dementia or major depressive disorder (MDD) that have been established to be associated with a set of core symptoms across cultures, there remains the uncertainty of different diagnostic thresholds depending on cultural and personal variation in subjective experience, communication, and assessments of the symptom as well as different cultural and personal perceptions of thresholds of tolerable suffering. For example, the diagnosis of dementia according to International Classification of Disorders, 10th Edition⁷ criteria requires a significant reduction in daily life functioning. This threshold is known to be influenced by the demands on cognitive functioning for the person with dementia in daily life, and cultural differences will largely influence when patients and carers think of the problem as significant.

One suggested solution to this threshold problem has been to abolish diagnostic thresholds and think of symptom dimensions to increase sensitivity of correlations between neurobiological markers and clinical measures.8 One danger of abolishing diagnostic thresholds for symptoms and their combinations into clinical syndromes is that they may lose diagnostic specificity. For example, if clinicians were to call any type of low mood, "depressive mood", irrespective of whether it causes significant suffering or is present persistently most of the day and more days than not, we would inevitably lose some of the core defining features of depressive or dysthymic mood as opposed to low mood occurring in everyday life and not associated with high degrees of psychosocial impairment. Subthreshold neuropsychiatric symptoms, irrespective of their pathological value (ie, how much they cause suffering taking the literal meaning of the Greek word *pathos*), may be more sensitive indicators of disorders and may be more transculturally stable, but may lack specificity and therefore be disadvantageous for translational cognitive neuroscience.

Measures of neuropsychiatric symptoms rely on self-rating scales or structured, semistructured, or free interviews of clinicians with patients and carers. The best symptom descriptions are phenomenological in that they are as free as possible of prior assumptions and interpretations and try to depict the patient's subjective experience as accurately as possible.⁹ Although phenomenological qualities of symptoms can be assessed with good interrater reliability,¹⁰ the reliable use of semistructured interviews that aim at clinical diagnoses rather than refined symptom description can probably be learned more easily (eg, Structured Clinical Diagnostic Interview for American Psychiatric Association *Diagnostic Statistical Manual of Mental Disorders, Fourth Edition* [*DSM-IV*]¹¹). Abnormal behavior rather than experience can be measured with high interrater reliability using structured interviews with carers of

280 www.topicsinmri.com

© 2010 Lippincott Williams & Wilkins

patients (eg, see Cummings et al¹²). Despite the high interrater reliability of many neuropsychiatric diagnoses, the problem of the validity of many of our diagnoses remains as elusive as at the beginning of modern neuropsychiatry in the 19th century.

The difficulty of validity is the difficulty of defining a criterion standard against which to validate clinical diagnoses. Clinical diagnoses mostly consist of a combination of symptoms (ie, a clinical syndrome) with some etiologic constraints, for example, the exclusion of mood changes due to substance abuse or organic brain damage in *DSM-IV* when making a diagnosis of MDD. Neuropsychiatric disorders with gross macroanatomical abnormalities such as dementias seem to deal better with the problem of validity at first sight. As our discussion below on current controversies of subclassification of dementias shows, however, the principal problem remains the same.

The problem of validity of clinical diagnoses has led to the widely held notion that translational neuroscience will benefit from advances in molecular neuroscience and genetics, allowing us to replace clinical diagnoses with biomarkers of the neurobiological change. Kendler¹³ has pointed out, however, that the presence of a neurobiological variation in itself, even when heritable, does not point to its validity as a pathological entity.¹³ Variations in height, hair color, and nose size, for example, are heritable¹³ and could co-occur in families, one could also define a statistical threshold of abnormality from a norm population, but this would not inform us about the pathological value of this syndrome. The aim here is to implement a multilevel approach, as has been suggested by Kendler,² to relating symptoms with clinical diagnoses and neurobiological factors of etiology as detailed below.

Multilevel Versus Dual-Level Etiopathogenetic Models of Neuropsychiatric Disorders

A widely practiced approach to translational neuroscience is to focus primarily on 2 levels of description, one measuring the phenotype or expression of the illness and another measuring the molecular or genetic cause (etiopathogenetic factor).

Functional MRI measures have been suggested as "intermediate phenotypes" for correlations with individual variations on gene polymorphisms in psychiatric disorders.¹⁴ The intermediate phenotype approach seeks to replace clinical syndromes with more neurobiologically valid measures such as fMRI to attain closer correlations between genetic variations and their phenotypic expression in humans. Imaging measures such as fMRI or structural MRI have also been suggested as "surrogate markers" for clinical manifestations of neuropsychiatric disorders¹⁵ or for predicting response to drug treatment.^{16,17} The purpose of volumetric MRI surrogate markers in neurodegenerative diseases, ¹⁵ for example, is to give a more sensitive index of disease progression for clinical trials than clinical symptoms or neuropsychological tests could deliver.

Some of the intermediate phenotype and surrogate biomarker approaches may suggest a reductionist model for the use of neuroimaging in translational neuroscience (Fig. 2A). The role of neuroimaging according to a reductionist view would be to deliver a quantitative measure that can replace the clinical diagnosis.¹⁵ These neuroimaging biomarkers could be of great benefit to drug development^{16,17}; however, up to now there is no available neuroimaging biomarker that has proven to be predictive of clinical outcome.¹⁷ The clinical diagnosis/ biomarker could be reiteratively refined to correspond as unambiguously as possible to a molecular cause of the disorder. A recent example of successes with this reductionist approach was that different clinical dementia syndromes associated with different distributions of frontal and/or temporal focal abnor-

malities as identified on MRI had a relatively high predictive value for specific neuropathologic changes on microscopy after death, which could further be related to certain molecular pathogenetic pathways.¹⁸

The reductionist model of translational neuroscience has the advantage of being easier to use and convey to clinicians. The disadvantage of redefining clinical diagnostic categories by neuropathologic or molecular correlations is that clinical classifications may become quite unstable and that diagnostic categories may become increasingly fragmented, the more different molecular pathogenetic causes we will be able to detect. Another more fundamental problem of reductionist approaches is that different molecular causes can lead to the same regional distribution of pathology disrupting the same cognitive-anatomical components and lead to identical clinical symptoms. For example, progressive behavioral changes due to ventral frontal atrophy can arise by Alzheimer disease (AD)-typical microscopic changes (neurofibrillary plaques and tangles) with an atypical regional distribution of pathology in the frontal rather than the medial temporal lobe.¹⁹ A reductionist approach to translational neuroscience would aim to define the diagnosis of FTD in a way to exclude patients with AD-typical microscopic changes with the argument that the molecular pathogenesis resembles more typical AD than other forms of FTD. This argument is well understandable when considering pharmacological treatments aimed at the molecular cause of a disease. However, regarding neuroimaging, neuropsychology, symptoms, management, and prognosis, the patient with ADtypical microscopic changes affecting frontal and anterior temporal lobes may be more comparable with other FTD patients despite their differences in molecular pathology.

A multilevel approach to the nosology of neuropsychiatric disorders, as depicted in Figure 2B, allows for complex and ambiguous relationships between molecular causes, regional macroanatomical distribution of abnormalities, and clinical symptoms. Instead of aiming to replace clinical diagnoses with neuroimaging or neuropsychological markers, this approach aims at separating (1) clinical syndromes as a combination of clinical symptoms defined by a clinician's interview and (2) clinical diagnoses as a combination of clinical syndromes with certain etiologic constraints, from (3) "cognitive-anatomical" syndromes at an intermediate level, which allow correlation with regional distribution of neuropathology. The regional distribution of neuropathology is then related to molecular and genetic causes. Cognitive-anatomical syndromes are the result of translational cognitive neuroscience research and consist of a combination of intact, impaired, and potentially compensatorily enhanced cognitive-anatomical components. Neuroimaging and neuropsychological test examinations in healthy people and in people with different types of disorders are used to identify dissociable cognitive-anatomical components. These are then used to build models that explain changes in subjective experiences and abilities in a personal and cultural context based on disruption of particular cognitive-anatomical components with a particular time frame and type of damage.

To illustrate the classic (reductionist) and the proposed translational cognitive neuroscience approach, take for example clinical syndromes characterized by slowly progressive cognitive impairments acquired in adulthood. When defining a clinical syndrome, one takes the time course of development of symptoms into account and the relevance to daily life functioning, but also the exact combination of symptoms and lead symptoms.²⁰ There are different lead symptoms that can be used to distinguish different clinical syndromes. For example, if a patient shows slowly progressive changes in social behavior in

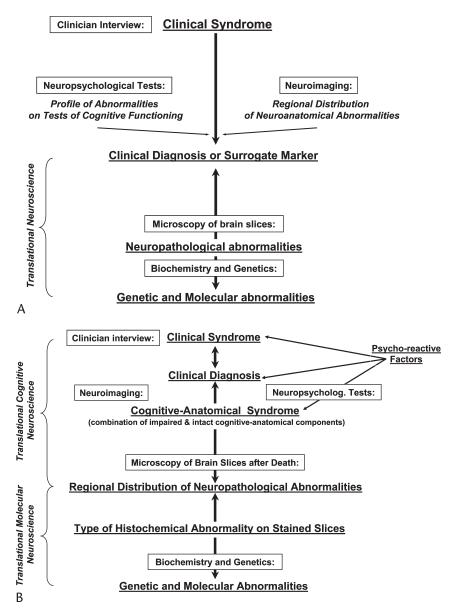

FIGURE 2. Panels A and B illustrate the different approaches of dual-level translational neuroscience models (A) and the proposed multilevel translational cognitive neuroscience models (B). The relationship between clinical syndrome, clinical diagnosis, and cognitive-anatomical syndrome is influenced not only by the underlying neurobiological causes, but also by the sociocultural and diagnostic norms that define abnormal psychosocial functioning as well as the patient's and carer's experience of symptoms and degree of suffering. Cognitive-anatomical variation captures not only neurobiologically induced changes (eg, intrauterine infections, genetic or hormonal factors), but also changes induced by learning and psychoreactive factors such as psychotraumata that change the neurobiological and cognitive architecture through learning. Cognitive-anatomical variation, but could also relate to differences in microstructural and connectivity variations. Extensions of the cognitive-anatomical approach can also include electrophysiological and neurochemical variations in particular brain networks.

a way thought of as inappropriate by their carers and departing from the patient's previous social conduct, but the patient is initially well able to remember daily life events and has no problems with spatial orientation, one will classify this patient as showing a slowly progressive behavioral syndrome. Many clinicians will directly come to a clinical diagnosis that is based on the clinical syndrome, but entails a number of etiologic constraints. For example, one may diagnose a behavioral variant of FTD according to the Lund-Manchester consensus criteria²¹ (I will use the term *frontotemporal dementia* or *FTD* instead of the original "frontotemporal lobar degeneration" throughout the text as the superordinate label for the clinical diagnoses of behavioral-variant FTD, semantic dementia, and progressive nonfluent aphasia). But this requires exclusion of nonneurode-generative etiologies, such as brain tumors or inflammatory causes, for example. In most clinical settings, this is achieved by standard neuroimaging techniques such as a noncontrast CT and blood tests. Recent evidence-based clinical guidelines state that visual inspection of regional distribution of abnormalities on SPECT/18-fluorodeoxyglucose (18-FDG) PET or MRI is

282 www.topicsinmri.com

© 2010 Lippincott Williams & Wilkins

recommended to improve differential diagnosis.²² Standard neuroimaging may show abnormalities in ventral frontal cortex. The role of standard neuroimaging is thus to help to consolidate the clinical diagnosis.

The role of neuroimaging in a surrogate biomarker approach¹⁵ here would be to replace the clinical diagnosis by, for example, a measure of atrophy in the ventral frontal lobe. In contrast, a multilevel translational cognitive neuroscience approach would use neuroimaging techniques and neuropsychological test examination to identify the intact and impaired cognitive-anatomical components in patients with a given clinical diagnosis such as the behavioral variant of FTD. The combination of intact and impaired cognitive components can then be used to define a cognitive-anatomical syndrome that explains the clinical syndrome on the basis of the regional distribution of pathology in the brain and the type of lesion. For example, a slowly progressive neurodegenerative lesion to the ventral frontal lobe will lead to different cognitive symptoms than a rapid-onset inflammatory lesion,²³ even if the anatomical distribution of the lesion is similar. This is because of the difference in the ability of the remaining brain tissue to reorganize its functions to compensate for lesioned tissue. The main advantage of introducing a new intermediate level of cognitive-anatomical syndromes is that the same clinical diagnosis can be related with different cognitive-anatomical syndromes, and the same cognitive-anatomical syndrome can be associated with different clinical diagnoses. This allows different etiologically and symptomatically similar, but cognitive-anatomically different syndromes to be recognized.

For example, the clinical diagnosis of the behavioral variant of FTD is associated with variable degrees of ventral frontal and anterior temporal lobe lesions, and, as I will further describe in the next section, the same lead symptom of the associated clinical syndrome, namely, inappropriate social behavior, can be associated with disruption of different cognitive-anatomical components.

Different cognitive-anatomical variants of the same clinical diagnosis could be related with postmortem neuropathology and regional distribution of microscopically or histochemically detected changes. But there could be also identical histochemistry between different cognitive-anatomical variants.

The reductionist approach to translational neuroscience would be to redefine the clinical diagnosis to map more closely onto the histochemical changes. This redefinition of clinical diagnoses could lead to higher prediction rates of histochemical changes for the clinician, but it will inevitably fail to recognize cases in which the histochemical changes are equally distributed anatomically, but are of a different kind. For example, it has been shown that almost 50% of cases with progressive non-fluent language impairments show AD-typical histochemical and microscopic changes.¹⁹ Furthermore, it has been demonstrated that the regional distribution of pathology is determined by the clinical syndrome rather than the type of histochemical changes.²⁴

Clinical diagnoses are always partially etiologically defined, but are often etiologically heterogenous to allow grouping of similar clinical presentations. This mixture of symptom-based and etiologic definition of clinical diagnoses emphasizes classification of disorders according to prognosis, symptomatic management, and treatment. For example, a patient with progressive nonfluent speech problems due to left perisylvian and insular cortical degeneration, but intact spatial orientation and memory, will profit from the diagnosis of progressive nonfluent aphasia by knowing that this disorder has a different course than classic Alzheimer dementia and that he/she will need different management and treatment. For example, swallowing problems with aspiration pneumonia are a common problem that needs attention by speech and language therapists. Depending on pragmatic/clinical considerations, one could redefine the clinical diagnosis based on different cognitive-anatomical variants, but only if the different cognitive-anatomical variants are significantly different in management and prognosis.

In the next section, I will illustrate the use of a translational cognitive neuroscience approach to core symptoms of the behavioral variant of FTD.

Role of Neuroimaging in Modeling the Pathogenesis of Inappropriate Social Behavior in FTD Syndromes

To illustrate the translational cognitive neuroscience approach, its application to the understanding of the cognitiveanatomical basis of inappropriate social behavior is described here. Slowly progressive inappropriate social behavior, slowly starting in later adult life, is an early, prominent, and distinctive symptom of the behavioral variant of FTD.²¹ In contrast, inappropriate social behavior does not occur in early forms of typical Alzheimer's dementia, which is characterized by early prominence of impaired recent memory, which is intact in early behavioral-variant FTD as is spatial orientation.

A translational cognitive neuroscience approach to inappropriate social behavior in behavioral-variant FTD is depicted in Figure 3.

The clinical syndrome consists of the lead deficit symptom (ie, an early, prominent, and distinctive symptom of the syndrome) together with other important intact abilities and the time course and onset of the symptom. The same symptom can occur in different clinical syndromes varying in associated symptoms, relative prominence, or time course. For example, inappropriate social behavior may occur as part of a manic syndrome in late-onset bipolar disorders; one of the most important differences when compared with FTD would be the phasic versus slowly progressive time course of the syndrome. Inappropriate social behavior can also co-occur with prominent word finding, naming, and comprehension problems, but with the naming problems preceding the social behavioral impairment, this would be characteristic for patients diagnosed with another form of FTD, namely, semantic dementia.²⁵ The right hemispheric variant of semantic dementia was observed to show impairments of face and object recognition together with behavioral changes.²⁶ Here I focus on the syndrome of slowly progressive inappropriate social behavior without prominent early impairments of either comprehension or object recognition occurring in later life.

The clinical syndrome itself is not a clinical diagnosis, because the syndrome makes no etiologic assumptions, although clinical syndromes are always influenced by clinical diagnostic classifications in practice. The clinical diagnosis according to the Lund-Manchester consensus criteria²¹ can be made only when a neurodegenerative cause of the syndrome can be assumed. The exact type of clinical history, additional laboratory tests, and clinical neuroimaging required to rule out nonneurodegenerative causes, such as tumors, for example, varies with time and clinical setting. But the step from a clinical syndrome to a clinical diagnosis is always one that requires additional etiologic considerations. Both clinical syndrome and clinical diagnosis are influenced by psychoreactive factors (ie, partially caused by a reaction to psychological experiences including the sociocultural environment and emerging from an interaction with the sociocultural environment). Appropriate social behavior, for example, is culture-specific, and the tolerance level and

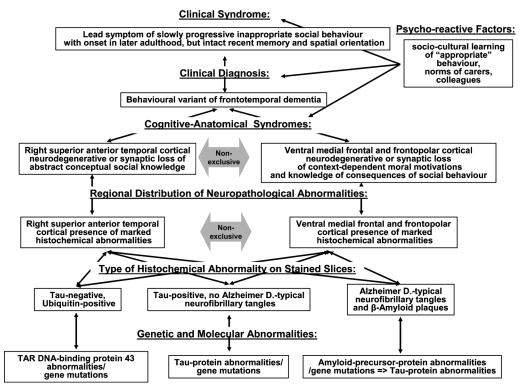

FIGURE 3. A translational cognitive neuroscience approach to inappropriate social behavior in the behavioral variant of FTD is illustrated. Examples for each level are given: clinical syndrome, clinical diagnosis, cognitive-anatomical syndrome, regional distribution of neuropathologic abnormalities, type of histochemical abnormalities, and genetic and molecular abnormalities. Standard neuroimaging (eg, CT and MRI) plays an important role for establishing the clinical diagnosis by ruling out nonneurodegenerative causes of the disease. Advanced neuroimaging quantitative analysis of high-resolution 3-dimensional T1-weighted images (eg, see Zahn et al⁵⁹), diffusion tensor imaging (eg, see Bozzali and Cherubini⁶⁰), arterial spin labeling (eg, see Du et al⁶¹), perfusion MRI (eg, see DeLeon et al⁵), MR spectroscopy (eg, see Zahn et al⁵⁹), or 18-FDG PET (eg, see Salmon et al⁶²) and neuropsychological test examination (here the social conceptual discrimination task,²⁷ together with standard tests) can be used to identify the pattern of intact and impaired cognitive components and of intact and abnormal metabolism and structure of gray matter and white matter. Please note that the depicted histochemical and molecular associations have not been directly tested with the described cognitive-anatomical syndromes and are only for illustrative purposes.

reaction of carers and work colleagues will largely affect how psychosocial functioning of a patient is perceived and when carers or work colleagues will decide that psychosocial functioning is abnormal.

The same clinical syndrome within a certain clinical diagnosis can nevertheless be due to different cognitive-anatomical syndromes as we have recently demonstrated for inappropriate social behavior in patients with FTD.²⁷ We were able to show that inappropriate social behavior was associated with loss of abstract conceptual knowledge of social behavior (eg, what it means to behave "politely" or "generously"). Furthermore, this loss of abstract social knowledge was associated with hypometabolism (measured with 18-FDG PET) within the right superior anterior temporal lobe. Many patients with selective impairments on abstract conceptual knowledge of social behavior, but intact other conceptual knowledge (eg, knowledge of animal behavior and properties: eg, "nutritious," "trainable"), had the clinical diagnosis of behavioral-variant FTD. This means that word-finding problems and general comprehension had not been the lead symptom of their disease, and thus, they had not been classified as semantic dementia, which is a clinical diagnosis associated with bilateral, especially inferior/middle anterior temporal lobe atrophy.

It is known, however, that ventral medial frontal lobe atrophy is associated with inappropriate social behavior in patients with FTD as well.²⁸ The exact cognitive function of the ventral medial frontal lobes is currently debated, but there is evidence from fMRI in healthy human subjects that frontopolar sectors of the ventral medial frontal cortex may be representing complex (con-)sequences of behavior²⁹ and that subgenual sectors of the ventral medial frontal cortex (extending into the septal area³⁰) may be representing affiliative rewards and punishments enabling altruistic motivations.^{31,32} The inability to foresee future consequences of one's behavior or lack of altruistic concern may lead to inappropriate social behavior as does lack of conceptual social knowledge, and current behavioral interviews are unable to distinguish the resulting behavior. Based on our cognitiveanatomical model of social and moral behavior,33 we would therefore propose 3 dissociable cognitive-anatomical components that can lead to similar behavioral symptoms and can combine with different weightings within different cognitive-anatomical syndromes (eg, impairment of right anterior temporal cortical abstract conceptual social knowledge, impairment of [septal]subgenual cortical affiliative reward/punishment values of social behavior, impairment of frontopolar cortical representations of complex [con-]sequences of social behavior) associated with the same clinical diagnosis of behavioral variant of FTD (see Fig. 4 for cognitive-anatomical correlations). In most patients with the behavioral variant of FTD, the latter 2 components may be associated, and therefore, I have grouped them into one

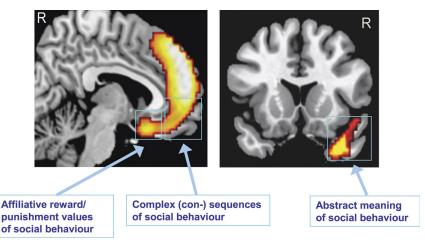

FIGURE 4. The left panel shows consistent hypometabolism in the medial prefrontal cortex (including the subgenual region, the ventral medial frontopolar, and dorsal medial prefrontal cortex) in a group of patients with FTD compared with aged healthy controls and a group of patients with corticobasal syndrome on FDG PET. The right panel shows hypometabolism associated with selective impairments on social conceptual knowledge when compared with knowledge of less socially relevant concepts (reprinted with permission from Brain²⁷). Hypothesized cognitive-anatomical components damaged by synaptic or neuronal dysfunction that contribute to inappropriate social behavior/actions, necessary for altruistic concern^{30–32,48}; (2) frontopolar cortical representation of complex (con-)sequences of social behavior^{29,33,56}; and (3) right anterior temporal representation of abstract conceptual meaning of social behavior.^{27,33,48,63} Orbitofrontal and ventral parts of the cingulate cortex have been implicated in representations of reward and punishment values more generally,⁶⁴ and the bilateral anterior temporal lobes have been associated with amodal conceptual knowledge representations⁶⁵ and conceptual differentiation and generalization⁶⁶ for any type of concept. The cognitive-anatomical model proposed here is adapted from *Annals of the New York Academy of Sciences*³² and *Nature Reviews Neuroscience*³³ and assumes topographic distribution of representations according to the similarity of represented contents within the ventral cingulate and anterior temporal and frontopolar cortex. This topographic distribution is able to explain why subregions can be specialized for representing certain types of reward/punishment associations, conceptual dustribution is not action (con-)sequences. Figure 4 can be viewed online in color at www.topicsinmri.com.

cognitive-anatomical syndrome. To further complicate the picture, there will be different degrees of overlap between the cognitiveanatomical syndromes, because patients with right superior anterior temporal lobe hypometabolism often have lesions to the ventral frontal cortex as well.^{27,34}

On the next level of description, in vivo brain imaging results are correlated with postmortem inspection of the regional distribution of abnormalities including atrophy and histochemical changes on stained slices. In a postmortem study, Snowden et al,²⁶ for example, showed that there was combined frontal and anterior temporal atrophy in 30 of 39 cases with behavioral-variant FTD, but the remaining 9 cases showed either predominant frontal or temporal changes. This demonstrates that the same clinical diagnosis can be associated with differences in regional distribution of neuropathologic changes.

At a separate level of description, the histochemical type of abnormality can be further characterized. In this study, for example, there were about half of the behavioral-variant FTD patients showing tau-positive abnormalities and the other half showing tau-negative, ubiquitin-positive changes. None of the patients showed AD-typical neurofibrillary tangles and beta-amyloid plaques. I have included AD-typical histochemical abnormalities here, however, because Alladi and colleagues¹⁹ found 2 such cases in a behavioral-variant FTD group of 28. New developments in molecular imaging using either PET ligands such as ligands for beta-amyloid³⁵ will allow direct in vivo assessment of histochemical and molecular abnormalities and will allow to study correlations between different regional distributions of pathology and the type of histochemical change.

At the lowest level of etiopathogenetic description, some of the genetic and molecular changes associated with certain histochemical abnormalities are illustrated. In the study by Snowden et al,²⁶ for example, 10 of 39 patients with the behavioral variant of FTD exhibited tau gene mutations and abnormalities in the tau protein. These tau abnormalities may also occur with normal genes because of changes of the translated protein and cause taupositive histochemical changes in a subset of FTD cases and in AD.³⁶ Ubiquitin-positive, tau-negative cases have been linked with abnormalities in the TAR DNA-binding protein 43, and a subset of those cases show mutations in the progranulin gene.¹ The aim of translational molecular neuroscience according to this scheme is to identify the molecular pathogenesis and link molecular changes to the regional distribution of neuropathology; this can be achieved by molecular neuroimaging. Translational cognitive neuroscience would then aim to link regional distribution of neuropathologic changes with cognitive-anatomical syndromes, clinical diagnoses, and ultimately the clinical syndrome and symptoms. Nonmolecular advanced quantitative neuroimaging techniques together with neuropsychological tests specifically allowing to dissociate cognitive components with anatomical specificity are necessary to achieve this translation.

Role of Neuroimaging in Modeling the Pathogenesis of Disorders Without Gross Macroanatomical Abnormalities

The previous section has described the use of structural and metabolic resting state imaging to identify cognitive-anatomical components underlying neuropsychiatric symptoms associated with marked and consistent macroanatomical abnormalities. Although functional activation imaging such as fMRI can be used in patients with brain lesions, it should be reserved for studying the neuroanatomy of retained or recovered functions rather than impaired abilities.³⁷ This is because imaging during a task that a patient cannot perform does not tell us whether

abnormal activation is due to inability to do the task or dysfunction of particular brain regions. $^{\rm 38}$

Many neuropsychiatric disorders, such as MDD, are not associated with consistent and marked macroanatomical abnormalities such that on visual inspection structural MRIs appear within the expected normal variability. Functional MRI methods are therefore of particular interest for the study of such disorders. Resting state metabolism or perfusion can be informative, but findings are often inconsistent. One reason for inconsistencies may be the heterogeneity of diagnostic groups. For example, MDD patients with a family history of MDD may show more consistent abnormalities in the subgenual cingulate region than mixed groups of nonfamilial and familial MDD.³⁹ But there are core symptoms of MDD occurring in all subtypes, and the first step in building cognitive-anatomical models of psychiatric disorders is to choose a suitable symptom complex (ie, clinical syndrome) within the broader range of symptoms for modeling. Such an approach has been recently taken to postulate a cognitive-anatomical model of obsessive-compulsive disorder.40

As Karl Jaspers,^{9(p582)} the founder of phenomenological psychopathology at the beginning of the 20th century, noted on the analyses of symptom complexes, there are different aspects of the relation of symptoms within a symptom complex: (1) frequency of symptom co-occurrence, (2) coherence of symptoms by being related to a common aspect or function, and (3) primary symptoms caused by the etiopathogenetic process and secondary symptoms emerging from these in an understandable way.

The second aspect, that of symptom coherence, has been emphasized by Carl Schneider (as reviewed by Karl Jaspers) arguing about symptoms: "Their connectedness must be due to a normal complex of psychic function, which complex has been affected by the illness." At the time of this theory, a lack of knowledge about neurobiologically valid models of many higher cognitive functions hampered the success of this approach. In my view, it is worth trying to go this way again, now that we have a more advanced knowledge of what cognitive functions behind symptoms to look for. To do that, however, we need to start by isolating symptom complexes that are likely to be associated with a restricted set of cognitive-anatomical syndromes.

The core symptoms of major depression when assessed in a large World Health Organization multicenter study using semistructured interviews and international consensus criteria across different cultures and languages were sadness, joylessness, anxiety and tension, lack of energy, loss of interests, experience of loss of the ability to concentrate, and ideas of insufficiency, inadequacy, and worthlessness.⁴¹ These core symptoms were present for endogenous (now operationalized as the "melancholic" subtype in DSM-IV) and nonendogenous forms of major depression, a distinction which is hotly debated.42 Although sad/low mood is one of the most sensitive symptoms, it is questionable whether this is the primary symptom of MDD; this is because sad mood occurs in normal life, and grief as well. Depressive sadness, however, has a distinct quality in patients with severe forms of acute MDD when compared with healthy sadness due to loss, and sadness in depressive episodes is present independently of evoking situations constantly. Persistent ideas/feelings of worthlessness, as distinct from low selfesteem, do not occur outside depressive episodes and could explain persistently low mood. Therefore, the experience of worthlessness is a plausible candidate for a primary symptom of MDD.

One cognitive model of MDD, the learned helplessness model, explains vulnerability to major depressive episodes by internal, global, and stable attributions for failure.⁴³ This means that people with a vulnerability to MDD tend to overgeneralize failure in one aspect or situation to their person as a whole across all future situations and aspects and take full responsibility for all failures instead of partly blaming them on external circumstances, which can explain feelings of worthlessness and hopelessness. Cognitive therapy, proven to be effective in randomized controlled clinical trials, aims at changing the cognitive style of people with MDD that is characterized by automatic overgeneral negative attitudes toward oneself.⁴⁴

Intuitive causal attributions of blame result in moral feelings such as guilt, shame, or self-contempt (self-blame) and indignation/anger or contempt/disgust toward others (otherblame). Berrios et al⁴⁵ have used a sensitive self-report scale to demonstrate that guilt and shame are significantly increased in people with different forms of major depression. O'Connor et al⁴⁶ pointed to the link of increased interpersonal guilt and altruistic concern in major depression and developed a novel self-report questionnaire (Interpersonal Guilt Questionnaire⁴⁶). Inappropriate guilt, when strictly defined, occurs only in a subset of patients with acute MDD.41 Feelings of worthlessness, however, could be another expression of self-blame when applied to failure to achieve personal goals or live up to important values that do not necessarily cause interpersonal harm. This is true of some instances of shame or self-contempt that do not require interpersonal harm or moral value violation as is usually the ingredient of guilt-evoking stimuli.47,48

Recent studies point to the selective importance of the subgenual cingulate cortex for self-blame when controlling for other-blame and unpleasantness.48 Furthermore, the frontopolar cortex has been shown to be more strongly activated for prosocial moral feelings (embarrassment, compassion, guilt) when compared with other-blaming feelings (indignation/anger toward others).⁴⁷ In addition, there is evidence that individuals differ with respect to their degree of subgenual cingulate activation in response to guilt-evoking imagined moral violations⁴⁸ and that individuals with higher altruistic concern show stronger activations while feeling guilty within this area.³¹ Other-blaming feelings such as indignation/anger or contemptdisgust toward others were associated with dorsal anterior cingulate, lateral orbitofrontal, anterior insular, and dorsolateral prefrontal activations.^{47,48} This potential functional subdivision within the frontal cortex for self-blaming and other-blaming feelings could explain the dissociations between self-blaming and other-blaming negative feelings observed in MDD.

Interestingly, the subgenual cingulate cortex is one area of reproducible abnormality in people with MDD. Resting state functional imaging (FDG PET, SPECT) shows increased metabolism/perfusion in this area when correcting for partial volume effects due to reductions in gray matter persisting through asymptomatic and symptomatic phases of the illness.³⁹ Moreover, deep brain stimulation within the subgenual cingulate cortex was shown to be effective in therapy-resistant depression and leading to a normalization of FDG PET metabolism.⁴⁹ Postmortem neuropathologic studies revealed reductions in glial cells with intact neurons explaining the subgenual cingulate gray-matter reduction.³⁹

Although it would be tempting to postulate a cognitiveanatomical model of MDD based on the above data in which one would explain increased tendencies for self-blame by dysfunction within the subgenual cingulate cortex, there is additional evidence that needs to be integrated. First, gray-matter reductions within the subgenual cingulate cortex are not specific for MDD, but can be found in patients with bipolar disorder as well³⁹; this means that the abnormalities within this region could explain vulnerability for inappropriate self-blame in the depressive phases occurring in both disorders, but the emergence of depressive phases can clearly not solely be explained on the basis of abnormality in a single brain region. Second, abnormalities in several other frontal, anterior temporal, and subcortical regions emerge from a meta-analysis of resting state FDG PET, SPECT, or fMRI using positive and negative emotional stimuli in MDD.⁵⁰

One promising approach to understand the multitude of brain regions showing subtle metabolic/perfusion abnormalities in MDD has been the model of disrupted interaction between brain regions in a frontolimbic network.⁵¹ Using structural equation modeling, Seminowicz et al⁵¹ were able to confirm the importance of effective connectivity within a network of regions of interest on FDG PET. This network included the right hippocampus, right anterior thalamus, medial orbitofrontal (BA11), ventral medial frontopolar cortex (BA10), left dorsolateral prefrontal cortex (BA9), pregenual anterior cingulate cortex (BA24), and posterior subgenual cingulate cortex (BA25). Disruption of functional integration within a network of areas connected with the subgenual cingulate cortex has also been demonstrated using resting-state blood oxygen level–dependent imaging.⁵²

A suitable cognitive-anatomical model of MDD will therefore need to account for the involvement of above network of brain regions (and potentially others as well) in phases of MDD and how vulnerability for MDD leads to phases of depression disrupting this network. The model needs to explain how inappropriate overgeneralizations of self-blame, but not blame of others, can occur in the depressive phase. The model further needs to explain which part of the brain network is linked to this symptom and whether overgeneralized self-blame can indeed serve as a primary cause of other symptoms of depression, or whether, for example, somatic symptoms such as loss of vitality, early awakening, and appetite loss need to be explained by a separate mechanism. Furthermore, the influence of learning, such as through early childhood experiences, and the influence of neurochemical mechanisms, such as the known abnormalities within, for example, the serotonergic system,⁵³ need to be integrated to explain disruption of functional integration within the network.

In contrast with translational cognitive neuroscience models of dementia, the molecular and genetic level of description may not be easily related with postmortem neuropathologic changes. Instead, molecular neuroimaging using PET ligands,¹⁷ pharmaco-MRI,⁵⁴ and genetic investigations¹⁴ are more promising as tools to link the cognitive-anatomical syndrome level with molecular pathogenetic factors.

Despite the exciting advances in neurochemical and genetic methods, translational applications of these techniques cannot avoid the challenge of formulating and testing comprehensive cognitive-anatomical models that are able to account for primary symptoms of MDD. Current cognitive-anatomical models of increased negative emotions due to lack of prefrontal suppression of limbic emotion⁵⁵ cannot account for the clinical observation that people with acute MDD feel badly about themselves, but do not typically show an overall increase in negative feelings toward others (ie, anger toward others).

Summary and Future Perspectives

Here, a multilevel approach to translational neuroscience, referred to as translational cognitive neuroscience, has been described that stresses the importance of cognitive-anatomical syndromes as an intermediate level of etiopathogenetic inference in the understanding of neuropsychiatric disorders. This approach builds on previous frameworks on how to integrate cognitive neuroscience methods into clinical and translational neuropsychiatry.^{3,14} The introduction of two main claims that are in contrast with previous approaches aimed at stimulating a nosologically driven debate about suitable frameworks for translational neuroscience.

The first claim is that rather than seeking a purely cognitive description of impaired and intact functions, we should use advanced neuroimaging to derive cognitive components that are associated with functionally specialized brain regions and successively replace cognitive models with elusive anatomical specificity. The prediction is that these functionally specialized brain regions will not be specific to any given task, but integration of information across networks of regions with different specializations is required for any given task that can account for partial redundancy for a given task within the network.³ Therefore, to decompose functional specializations within a network, the suggestion is to go beyond describing the input and output of a brain region and to identify the type of representation in a given area (for a review of representational versus processing models of, for example, the prefrontal cortex, see Wood and Grafman⁵⁶).

The second main claim is that translational neuroscience should not aim at reducing the number of levels of etiopathogenetic inference and should allow for one-to-many or many-toone relationships between categories within adjacent levels. By nature of the etiopathogenetic process, it will be more likely to find high associations between one category at one level with another category at an adjacent level (molecular and histopathologic) rather than finding associations between lowest and highest levels of description (eg, molecular and symptom). According to the proposed approach here, this problem cannot, however, be solved by eliminating the syndrome and diagnosis level of description and by focusing only on neuroanatomical and molecular categorization, because clinical symptoms or syndromes will not map onto neurobiological changes in a predictable one-to-one way. I have further argued that the phenomenological symptom level of understanding neuropsychiatric disorders is irreplaceable, because only symptoms and the partly subjective or culturally shaped thresholds entailed in symptoms can indicate the pathological value (ie, degree of suffering caused) of a neuroanatomical or cognitive abnormality.

To fully understand the relationship between symptoms and cognitive or anatomical abnormalities, one needs to study a control population that has not been selected on the basis of the presence of symptoms, but was selected on the basis of the cognitive or anatomical abnormality instead, a methodological limitation of most clinical studies. Neuroanatomical and cognitive abnormalities can occur in populations free of symptoms and may point to important individual variations in the cognitive-anatomical architecture of a given system or to important personal psychoreactive or sociocultural variations in the learning history of people that are likely to have a large influence on the cognitive-anatomical architecture. Teuber² reviews one of the largest studies avoiding selection bias by symptoms and using only lesion criteria for patient selection, carried out by Feuchtwanger in 1923, who conducted a systematic prospective assessment of 200 frontal and 200 nonfrontal gunshot wounds during World War I. Interestingly, he found 13 of 200 frontal lesion cases with no symptoms at all. Modern neuroimaging would have been able to give us a more accurate measure of the size and location of lesions in these 13 patients, but even when using in vivo neuroimaging, the variability of symptoms in response to the same type and size of lesion is remarkable and puzzling.58 These observations of variability in the associations of symptoms, cognitive impairments, and neuroanatomical changes point to the irreducibility of multilevel approaches in translational neuroscience.

An exciting future of translational cognitive and molecular neuroscience research lies ahead of us, in which we will be able to combine detailed phenomenological assessments of symptoms with experimental neuropsychological paradigms, highresolution multimodal neuroimaging, and molecular and genetic methods to unravel the complex mechanisms that cause neuropsychiatric disorders. This will allow translational neuroscience to find new mechanisms for pharmacological, cognitive, and behavioral treatment and new ways of early diagnosis and prevention to improve the lives of patients and carers.

ACKNOWLEDGMENT

The author thanks Jorge Moll for helpful comments on the manuscript.

REFERENCES

- Science Translational Medicine. Available at: http://www.sciencemag.org/ marketing/stm/definition.dtl. Accessed May 23, 2009.
- Kendler KS. Explanatory models for psychiatric illness. Am J Psychiatry. 2008;165:695–702.
- Halligan PW, David AS. Cognitive neuropsychiatry: towards a scientific psychopathology. *Nat Rev Neurosci.* 2001;2:209–215.
- Shallice T. From Neuropsychology to Mental Structure. Cambridge: Cambridge University Press; 1990.
- DeLeon J, Gottesman RF, Kleinman JT, et al. Neural regions essential for distinct cognitive processes underlying picture naming. *Brain*. 2007;130:1408–1422.
- Gazzaniga MS. *The Cognitive Neurosciences*. 3rd ed. Boston, MA: MIT Press; 2004.
- WHO. Chapter V. Mental and behavioural disorders. *International Classification of Disorders*. Available at: http://apps.who.int/classifications/apps/icd/icd10online/. Accessed May 23, 2009.
- Widiger TA, Samuel DB. Diagnostic categories or dimensions? A question for the diagnostic and statistical manual of mental disorders-fifth edition. *J Abnorm Psychol.* 2005;114:494–504.
- Jaspers K. General Psychopathology. 7th ed. Chicago, IL: Chicago University Press; 1963/1959.
- Busch H, Cranach MV, Gulbinat W, et al. Reliability of the Amdp-System—a preliminary report on a multicenter exercise on the reliability of psychopathological assessment. *Acta Psychiatr Scand*. 1980;62:382–391.
- First MB, Gibbon M, Spitzer RL, et al. SCID-I, Structured Clinical Interview for DSM-IV-TR Axis I Disorders. New York: Biometrics Research; 2002.
- Cummings JL, Mega M, Gray K, et al. The Neuropsychiatric Inventory—comprehensive assessment of psychopathology in dementia. *Neurology*. 1994;44:2308–2314.
- Kendler KS. Reflections on the relationship between psychiatric genetics and psychiatric nosology. *Am J Psychiatry*. 2006;163:1138–1146.
- Meyer-Lindenberg A, Weinberger DR. Intermediate phenotypes and genetic mechanisms of psychiatric disorders. *Nat Rev Neurosci*. 2006;7:818–827.
- Small GW. Diagnostic issues in dementia: neuroimaging as a surrogate marker of disease. J Geriatr Psychiatry Neurol. 2006;19:180–185.
- Matthews PM, Honey GD, Bullmore ET. Applications of fMRI in translational medicine and clinical practice. *Nat Rev Neurosci*. 2006;7:732–744.
- Wong DF, Tauscher J, Grunder G. The role of imaging in proof of concept for CNS drug discovery and development. *Neuropsychopharmacology*. 2009;34:187–203.
- Josephs KA. Frontotemporal dementia and related disorders: deciphering the enigma. Ann Neurol. 2008;64:4–14.

- Alladi S, Xuereb J, Bak T, et al. Focal cortical presentations of Alzheimer's disease. *Brain*. 2007;130:2636–2645.
- Zahn R, Burns A. Dementia disorders: an overview. In: Waldemar G, Burns A, eds. *Alzheimer's Disease*. Oxford: Oxford University Press; 2009.
- Neary D, Snowden JS, Gustafson L, et al. Frontotemporal lobar degeneration: a consensus on clinical diagnostic criteria. *Neurology*. 1998;51:1546–1554.
- Waldemar G, Dubois B, Emre M, et al. Recommendations for the diagnosis and management of Alzheimer's disease and other disorders associated with dementia: EFNS guideline. *Eur J Neu*. 2007;14:e1–e26.
- Ralph MAL, Lowe C, Rogers TT. Neural basis of category-specific semantic deficits for living things: evidence from semantic dementia, HSVE and a neural network model. *Brain*. 2007;130:1127–1137.
- Pereira JMS, Williams GB, Acosta-Cabronero J, et al. Atrophy patterns in histologic vs clinical groupings of frontotemporal lobar degeneration. *Neurology*. 2009;72:1653–1660.
- Bozeat S, Gregory CA, Ralph MAL, et al. Which neuropsychiatric and behavioural features distinguish frontal and temporal variants of frontotemporal dementia from Alzheimer's disease? *J Neurol Neurosurg Psychiatry*. 2000;69:178–186.
- Snowden J, Neary D, Mann D. Frontotemporal lobar degeneration: clinical and pathological relationships. *Acta Neuropathol*. 2007;114: 31–38.
- Zahn R, Moll J, Iyengar V, et al. Social conceptual impairments in frontotemporal lobar degeneration with right anterior temporal hypometabolism. *Brain*. 2009;132:604–616.
- Liu W, Miller BL, Kramer JH, et al. Behavioral disorders in the frontal and temporal variants of frontotemporal dementia. *Neurology*. 2004;62:742–748.
- Krueger F, Moll J, Zahn R, et al. Event frequency modulates the processing of daily life activities in human medial prefrontal cortex. *Cereb Cortex*. 2007;17:2346–2353.
- Moll J, Krueger F, Zahn R, et al. Human fronto-mesolimbic networks guide decisions about charitable donation. *Proc Natl Acad Sci U S A*. 2006;103:15623–15628.
- Zahn R, de Oliveira-Souza R, Bramati I, et al. Subgenual cingulate activity reflects individual differences in empathic concern. *Neurosci Lett.* 2009;457:107–110.
- Moll J, De Oliveira-Souza R, Zahn R. The neural basis of moral cognition: sentiments, concepts, and values. *Ann N Y Acad Sci.* 2008;1124:161–180.
- 33. Moll J, Zahn R, de Oliveira-Souza R, et al. Opinion: the neural basis of human moral cognition. *Nat Rev Neurosci.* 2005;6:799–809.
- Snowden JS, Bathgate D, Varma A, et al. Distinct behavioural profiles in frontotemporal dementia and semantic dementia. *J Neurol Neurosurg Psychiatry*. 2001;70:323–332.
- Herholz K, Carter SF, Jones M. Positron emission tomography imaging in dementia. *Br J Radiol.* 2007;80:S160–S167.
- Hernandez F, Avila J. Tauopathies. Cell Mol Life Sci. 2007;64: 2219–2233.
- Zahn R, Schwarz M, Huber W. Functional activation studies of word processing in the recovery from aphasia. *J Physiol Paris*. 2006;99: 370–385.
- Price CJ, Mummery CJ, Moore CJ, et al. Delineating necessary and sufficient neural systems with functional imaging studies of neuropsychological patients. J Cogn Neurosci. 1999;11:371–382.
- Drevets WC, Savitz J. The subgenual anterior cingulate cortex in mood disorders. CNS Spectr. 2008;13:663–681.
- Huey ED, Zahn R, Krueger F, et al. A psychological and neuroanatomical model of obsessive-compulsive disorder. *J Neuropsychiatry Clin Neurosci*. 2008;20:390–408.
- Sartorius N, Jablensky A, Gulbinat W, et al. WHO collaborative study: assessment of depressive disorders. *Psychol Med.* 1980;10:743–749.
- 42. Parker G. Beyond major depression. Psychol Med. 2005;35:467-474.
- 43. Abramson LY, Seligman ME, Teasdale JD. Learned helplessness

288 | www.topicsinmri.com

© 2010 Lippincott Williams & Wilkins

in humans: critique and reformulation. *J Abnorm Psychol*. 1978;87:49–74.

- 44. Beck AT, Rush AJ, Shaw BF, et al. *Cognitive Therapy of Depression*. New York: Guilford Press; 1979.
- Berrios GE, Bulbena A, Bakshi N, et al. Feelings of guilt in major depression—conceptual and psychometric aspects. *Br J Psychiatry*. 1992;160:781–787.
- O'Connor LE, Berry JW, Weiss J, et al. Interpersonal guilt: the development of a new measure. J Clin Psychol. 1997;53:73–89.
- Moll J, de Oliveira-Souza R, Garrido GJ, et al. The self as a moral agent: linking the neural bases of social agency and moral sensitivity. *Soc Neurosci*. 2007;2:336–352.
- Zahn R, Moll J, Paiva M, et al. The neural basis of human social values: evidence from functional MRI. *Cereb Cortex*. 2009;19:276–283.
- Mayberg HS, Lozano AM, Voon V, et al. Deep brain stimulation for treatment-resistant depression. *Neuron*. 2005;45:651–660.
- Fitzgerald PB, Laird AR, Maller J, et al. A meta-analytic study of changes in brain activation in depression. *Hum Brain Mapp.* 2008;29:683–695.
- Seminowicz DA, Mayberg HS, McIntosh AR, et al. Limbic-frontal circuitry in major depression: a path modeling metanalysis. *Neuroimage*. 2004;22:409–418.
- Greicius MD, Flores BH, Menon V, et al. Resting-state functional connectivity in major depression: abnormally increased contributions from subgenual cingulate cortex and thalamus. *Biol Psychiatry*. 2007;62:429–437.
- Deakin JFW. Depression and antisocial personality disorder: two contrasting disorders of 5HT function. *J Neural Transm Suppl.* 2003;64:79–93.
- McKie S, Del-Ben C, Elliott R, et al. Neuronal effects of acute citalopram detected by pharmacoMRI. *Psychopharmacology (Berl)*. 2005;180:680–686.
- 55. Ochsner KN, Bunge SA, Gross JJ, et al. Rethinking feelings: an fMRI

study of the cognitive regulation of emotion. *J Cogn Neurosci*. 2002;14:1215–1229.

- Wood JN, Grafman J. Human prefrontal cortex: processing and representational perspectives. *Nat Rev Neurosci.* 2003;4:139–147.
- Teuber HL. The riddle of frontal lobe function in man (reprinted from *The Frontal Granular Cortex and Behavior*, 1964:410). *Neuropsychol Rev.* 2009;19:25–46.
- Willmes K, Poeck K. To what extent can aphasic syndromes be localized. *Brain*. 1993;116:1527–1540.
- Zahn R, Buechert M, Overmans J, et al. Mapping of temporal and parietal cortex in progressive nonfluent aphasia and Alzheimer's disease using chemical shift imaging, voxel-based morphometry and positron emission tomography. *Psychiatry Res Neuroimaging*. 2005;140: 115–131.
- Bozzali M, Cherubini A. Diffusion tensor MRI to investigate dementias: a brief review. Magn Reson Imaging. 2007;25:969–977.
- Du AT, Jahng GH, Hayasaka S, et al. Hypoperfusion in frontotemporal dementia and Alzheimer disease by arterial spin labeling MRI. *Neurology*. 2006;67:1215–1220.
- Salmon E, Kerrouche N, Herholz K, et al. Decomposition of metabolic brain clusters in the frontal variant of frontotemporal dementia. *Neuroimage*. 2006;30:871–878.
- Zahn R, Moll J, Krueger F, et al. Social concepts are represented in the superior anterior temporal cortex. *Proc Natl Acad Sci U S A*. 2007;104:6430–6435.
- Rolls ET, Grabenhorst F. The orbitofrontal cortex and beyond: from affect to decision-making. *Prog Neurobiol*. 2008;86:216–244.
- Patterson K, Nestor PJ, Rogers TT. Where do you know what you know? The representation of semantic knowledge in the human brain. *Nat Rev Neurosci.* 2007;8:976–987.
- Ralph MAL, Patterson K. Generalization and differentiation in semantic memory - Insights from semantic dementia. *Ann N Y Acad Sci.* 2008;1124:61–76.