

PennHIP Report

Referring Veterinarian: Dr Ryan Carpenter	Clinic Name: Family Friends Veterinary Hospital
Email: staff@familyfriendsvet.com	Clinic Address: 6555 28th St. SE Grand Rapids, MI 49546
	Phone: (616) 575-6520
	Fax: (616) 575-5800

Patient Information

Client: Lamse, Jourdan	Tattoo Num:
Patient Name: Dasker	Patient ID: 49985
Reg. Name: Keeper of the Wilds of Lake Country	Registration Num: SS21329003
PennHIP Num: 147876	Microchip Num: 991001898051622
Species: Canine	Breed: GOLDEN RETRIEVER
Date of Birth: 20 Jul 2019	Age: 15 months
Sex: Male	Weight: 63 lbs/28.6 kgs
Date of Study: 01 Oct 2020	Date Submitted: 10 Oct 2020
Date of Report: 11 Oct 2020	

Findings

Distraction Index (DI): Right DI = 0.34, Left DI = 0.45.
Osteoarthritis (OA): No radiographic evidence of OA for either hip.
Cavitation/Other Findings: No cavitation present.

Interpretation

Distraction Index (DI): The laxity ranking is based on the hip with the greater laxity (larger DI). In this case the DI used is 0.45.

OA Risk Category: The DI is between 0.31 and 0.49. This patient is at mild risk for hip OA.

Distraction Index Chart:



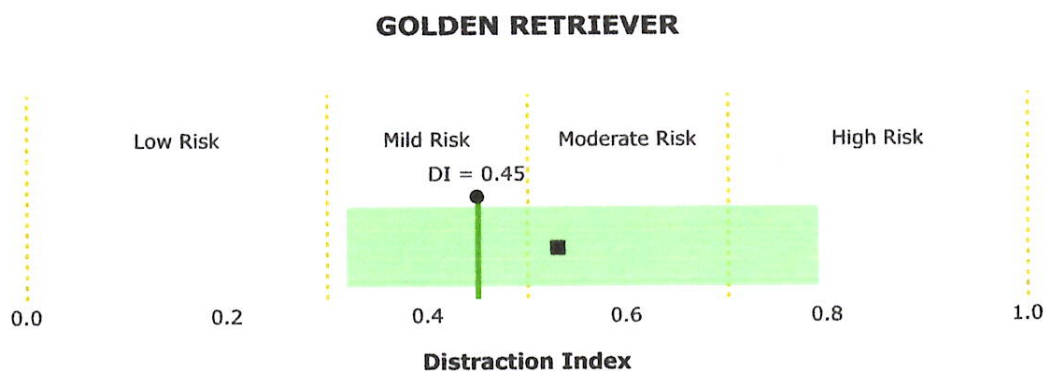

BREED STATISTICS: This interpretation is based on a cross-section of 23790 canine patients of the GOLDEN RETRIEVER breed in the AIS PennHIP database. The gray strip represents the central 90% range of DIs (0.32 - 0.79) for the breed. The breed average DI is 0.53 (solid square). The patient DI is the solid circle (0.45).