









Bear Track Hyperpigmentation
Possible Gardner Syndrome
Referred to pedi gastro at Childrens Hospital
Endoscopy and colonoscopy negative
Follow up in 10 yrs

AG – 15 yo female

- FVE 12/18/2015
- C/O loss of place/skipping words/lines reading, HA worse with reading/computer, eyes feel pulling behind them, sensitive to motion and head movement, blur at near, reversals of b/d, spelling problems
- Symptoms began after knee surgery May 2015 (but always found spelling difficult)
- Was speed reader before surgery
- Meds: Sudafed, Astelin, Flonase, Palgic, Zatidor prn
- Used to take nortriptyline for pair

AG – 15 yo female

- DVA sc 20/20 OD, OS, OU
- NVA 20/15 OD, OS, OU
- Ret +0.50 sph
- +0.75 sph
- #7a Plano OU
- CT ortho OVE
- Stereo 60 sec Randot circles
- MEM +1.00 OU
- Stress point = +0.75 sph OU

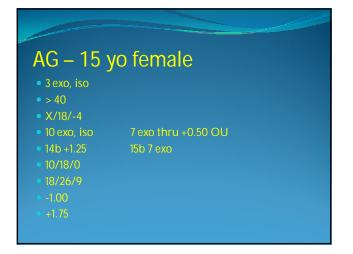

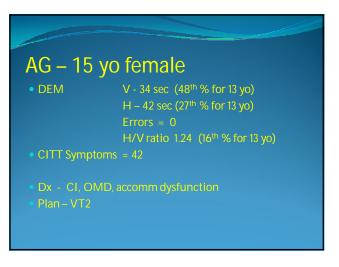

AG – 15 yo female • Began VT 01/13/16 • 13 visits by 05/02/16 many cancellations poor compliance still symptomatic CITT score still 42 • 5 additional visits by 06/20/16 • Still motion sensitive • Tracking better • Still gets blurry and HAs

AG – 15 yo female • PE 6/20/16 • Stereo 30 sec Random Dot • NPC 3" with Red lens OD 4"/5" • 3 exo • X/21/7 • X/12/6 • 8 exo +0.50 = 12 exo • +1.25 8 exo • X/25/12 • X/26/11 • -2.25/+2.00

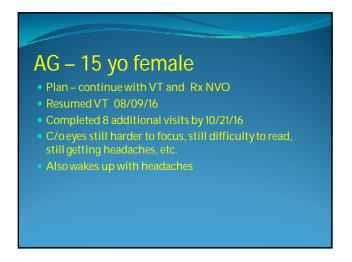

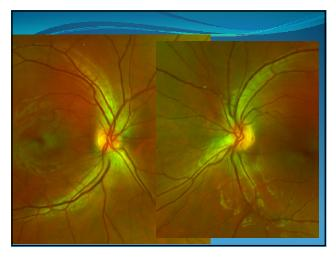

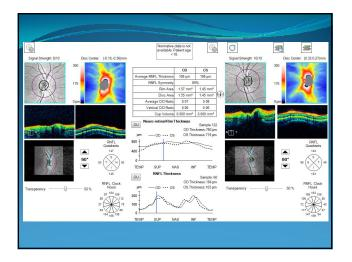

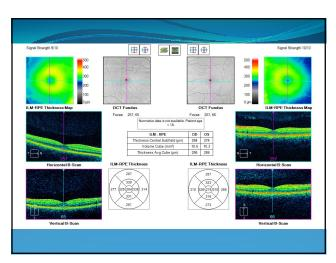

BE - 36 yr male 03/21/16

- In for eval for VT post strab surgery
- Longstanding ET, surgery as a young child
- Did some patching as well (? OD) Dominant R eye
- C/O eye fatigue with use of eyes, like they are not working together and fighting each other, skips words and struggles with reading, HA, slow reader, and L eye seems brighter than R eye
- CITT score = 25
- LEE 2 mo ago, new glasses, symptoms persist

BE - 36 yr male

- cc VA 20/20 OD, OS, OU at D and N
- Rfx OD +1.00 -0.75 X 135 OS +0.75 -0.75 X 030
- Dist CT 8 10 Alt ET (85% LET)w/DVD
- Near CT 8 alt ET (mostly LET) w/DVD
- No stereo

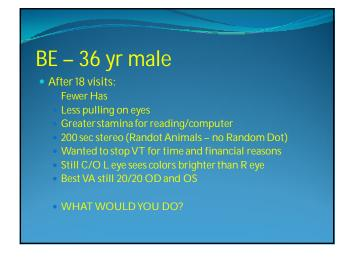

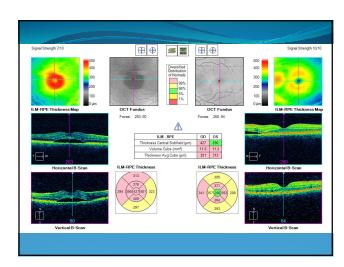

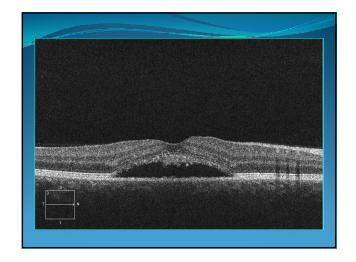

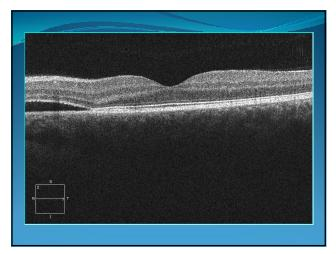

MB – 15 yo female 12/15/15

- In for annual exam
- I FF 04/04/2014
- C/O frontal HA's during school day, recent onset, skips words and lines when reading, was on an IEP for reading, good speller
- Uses readers sometimes for school work +0.50 sph OU which help some
- sc VA 20/20 OD/OS/OU distance & near
- Rfx plano OU 20/20
- CT ortho, 4 6 XF

MB – 15 yo female 12/15/15

- NPC 1"/3" (5"/8" with red lens OD)
- Stereo 25 sec Randot circles
- Von Graeffe 6 exo @ D and N
- MEM +0.75 sph OD/OS
- Stress point +0.75 sph
- +1.50/-200
- Fundus

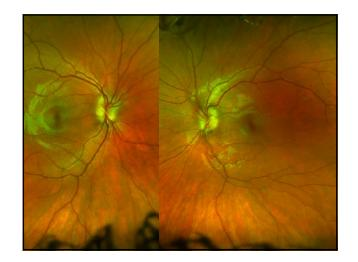

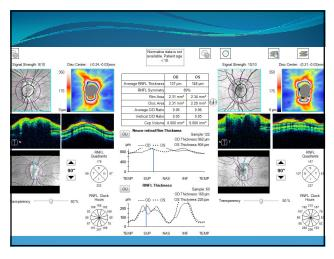

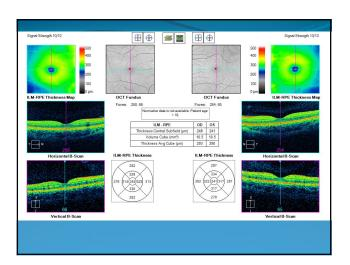

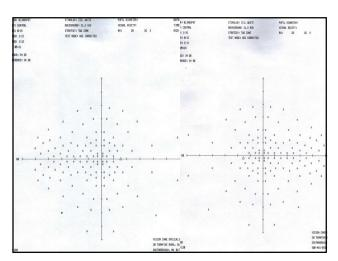

Peter M - 13 yr old - 9/20/12

- In for 2nd opinion RE: LXT
- Previously Dx with amblyopia OS
- H/O atropine drops and patching OD X 2 yrs with minimal improvement
- LEE 2 mo prior by OMD 'nothing more we can do'
- Does not wear glasses
- Large cups noted with normal pressures

Peter M - 13 yr old - 9/20/12

- sc DVA 20/25- OD sc NVA 20/20- OD 20/300 OS 20/50-/+ OS
- 10 CLXT @ D, 14 CLXT @ N
- Rfx OD plano 0.75 X 015 20/20-OS -2.25 – 1.50 X 140 20/60
- No stereo, strong suppression
- W4Dot = suppression OS at Dist_fusion at N
- Stress Point Ret +0.50 sph OLL
- Discussed option of VT

Peter M – 13 yr old

- PE 10 weeks
 - VA improved to 20/50-
 - Nostered
 - ? Complaince
 - Recommend additional VT stressing compliance
- PE 28 weeks
 - No stereo
 - Seem to be stuck

Peter M - 13 yr old

- Rfx OD plano -0.50 X 025 20/20-OS -2.25 – 1.25 X 150 20/40-/+
- No change in LXT
- Why is VA OD still not 20/20??

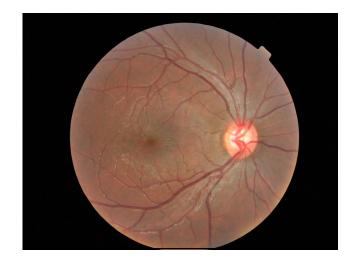

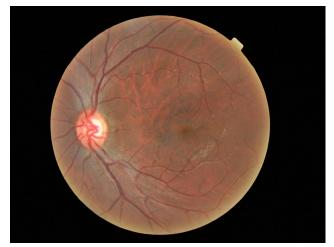

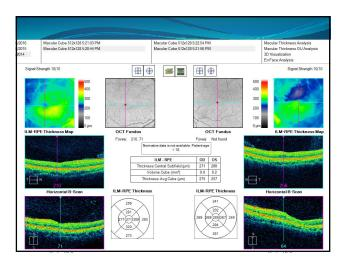

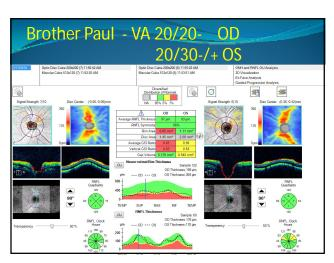

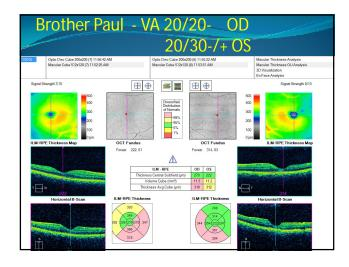

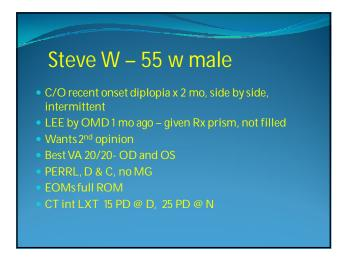

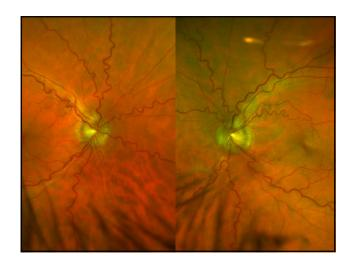

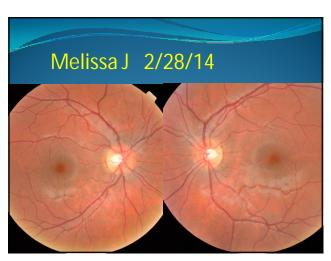

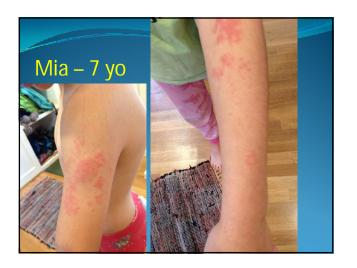

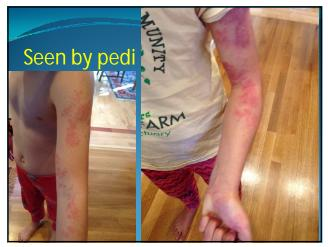

Conclusion

- Do not let what others have told you about a patient influence how you think about the case (do NOT come to closure based on others diagnosis)
- Fach case has to make sense to YOU
- No one is in a better position to diagnose your PT other than YOU!!!
- Even OMDs miss disease
- When in doubt, order additional testing or refer