Exhibit 512

Cardiovascular Assessment up to One Year After COVID-19 Vaccine-Associated Myocarditis

To our knowledge, this is the longest follow-up study to date with comprehensive cardiac evaluation and imaging of adolescent patients diagnosed with COVID-19 vaccine—associated myocarditis. Global systolic ventricular function appears to be preserved. However, impairment of LV and RV myocardial deformation and persistence of LGE in a significant subset of patients with up to 1 year of followup was observed. Growing evidence suggests worse prognosisin the presence of altered myocardial deformation and LGE in patients with myocarditis.3 A

https://pubmed.ncbi.nlm.nih.gov/37523760/]

RESEARCH LETTER

Cardiovascular Assessment up to One Year After COVID-19 Vaccine-Associated Myocarditis

Clement Kwong-man Yu, MBBS; Sabrina Tsao, MBBS; Carol Wing-kei Ng, MBBS; Gilbert T. Chua, MBBS; Kwok-lap Chan, MBChB; Julia Shi, MBBS; Yumi Yuk-ting Chan, MSc; Patrick Ip, MBBS; Mike Yat-wah Kwan, MBBS, MSc (Applied Epidemiology); Yiu-fai Cheung, MD

yocarditis has been recognized as a complication of COVID-19 mRNA vaccinations, particularly in adolescent and young adult male patients.1 Cardiovascular sequelae after an acute episode of myocarditis, regardless of pathogenesis, remain as issues of concern. Although the reported short-term clinical trajectory after COVID-19 vaccine-associated myocarditis appears reassuring, with resolution of cardiac symptoms and normalization of left ventricular ejection fraction (LVEF) in most of the adolescent patients,² the long-term cardiovascular outcomes remain unclear.

We evaluated the cardiovascular outcomes at up to 1 year in adolescent patients diagnosed with COVID-19 vaccine-associated myocarditis. Their electrocardiographic, echocardiographic, and cardiac magnetic resonance (CMR) findings at diagnosis were reviewed. At latest follow-up, clinical assessment, ECG, echocardiogram (Vivid E9, GE Medical System, Horten, Norway), and CMR (Siemens Magnetom Aera 1.5 T MRI system, Germany) were performed. The study was approved by the Institutional Review Board and the parents of subjects gave informed consent. Data that support our findings are available from the corresponding authors on reasonable request.

Forty patients (33 male) 15.1±1.6 (range, 12.7–17.9) years of age and followed up for 10.0±1.3 (range, 5.6-12.3) months, representing all cases identified in Hong Kong during the period of study, were included. Twentynine (73%) patients were asymptomatic, whereas 7 (18%) reported noncardiac chest pain, 3 (8%) reported palpitations, and 1 (3%) reported fatigue during followup, with none having cardiac arrhythmias, angina, or heart failure. The ECG results were abnormal, with STsegment or T-wave abnormalities in 31 (78%) patients at presentation and normalized in all at latest follow-up.

Echocardiographic assessment at presentation showed normal LVEF in all patients, mild increased echogenicity of the pericardium or left ventricular (LV) lateral wall in 6 (15%), and minimal (<2 mm) pericardial effusion in 2(5%). At latest follow-up, 38 (95%) patients had normal LVEF, 2 (5%) had borderline LVEF of 51.1% and 53.6%, and all had normal right ventricular (RV) fractional area change. Analyses of RV and LV 4-chamber longitudinal strain were feasible, when ≥5 segments in each plane could be analyzed, in 36 patients and LV global longitudinal and circumferential strain in 35. The LV 4-chamber longitudinal, global longitudinal, and circumferential systolic strain was impaired (Z score <-2) in 8 (22%), 7 (20%), and 4 (11%) patients, respectively. The RV longitudinal systolic strain and early- and late-diastolic strain rates were impaired in 2 (6%), 3 (8%), and 10 (28%) patients, respectively. Mean Z scores of diastolic functional indices of both ventricles were significantly lower than zero (all P<0.002; Figure A). No patients had coronary abnormalities.

Thirty-nine patients had CMR at presentation, 26 of whom had abnormal findings. These included features of myocarditis in 22 (56%), abnormal T1 values in 21 (54%), abnormal T2 values in 24 (62%), late gadolinium enhancement (LGE) in 19 (49%), and reduced LVEF in 7 (18%). The CMR-derived LVEF at initial assessment correlated with LV 4-chamber longitudinal (r=0.36, P=0.04), global longitudinal (r=0.41, P=0.02), and circumferential (r=0.38, P=0.03) absolute systolic strain at follow-

Key Words: adolescent ■ COVID-19 vaccines ■ echocardiography ■ magnetic resonance imaging ■ myocarditis treatment outcome

Correspondence to: Yiu-fai Cheung, MD, Cardiology Centre, Hong Kong Children's Hospital, Department of Paediatrics and Adolescent Medicine, School of Clinical Medicine, LKS Faculty of Medicine, The University of Hong Kong, 1, Shing Cheong Rd, Ngau Tau Kok, Hong Kong, China, E-mail xfcheung@hku.hk; or Mike Yat-wah Kwan, MBBS, MSc (Applied Epidemiology), Department of Paediatrics and Adolescent Medicine, Princess Margaret Hospital, 2-10 Princess Margaret Hospital Rd, Lai Chi Kok, Kowloon, Hong Kong, China, Email kwanyw1@ha.org.hk

For Sources of Funding and Disclosures, see page 438.

© 2023 American Heart Association, Inc.

Circulation is available at www.ahajournals.org/journal/circ

Nonstandard Abbreviations and Acronyms

CMR cardiac magnetic resonance

LGE late gadolinium enhancement

LV left ventricular

LVEF left ventricular ejection fraction

RV right ventricular

up echocardiography. Follow-up CMR performed in 26 patients with initial abnormal CMR findings revealed mild residual LGE in 15 (58%; Figure B), borderline LVEF in 2 (8%), and normal findings in 11 (42%) patients. None of these patients had abnormal T1 (pregadolinium 1013 \pm 28 ms and postgadolinium 473 \pm 43 ms) or T2 (48 \pm 2 ms) values or features of myocarditis. For the patient without initial assessment, follow-up CMR showed mild LGE with normal LVEF. Distribution of LGE in the 16 patients shows predilection of involvement of lateral segments (Figure C). The presence of previous LGE correlated with LGE on follow-up (ϕ -coefficient=0.71, P<0.001).

Patients with (n=16) and those without (n=11) LGE on follow-up CMR had similar demographic and echocardiographic parameters (all *P*>0.05).

To our knowledge, this is the longest follow-up study to date with comprehensive cardiac evaluation and imaging of adolescent patients diagnosed with COVID-19 vaccineassociated myocarditis. Global systolic ventricular function appears to be preserved. However, impairment of LV and RV myocardial deformation and persistence of LGE in a significant subset of patients with up to 1 year of followup was observed. Growing evidence suggests worse prognosis in the presence of altered myocardial deformation and LGE in patients with myocarditis.3 A short-term study reported abnormal CMR-derived LV longitudinal strain and LGE in 70% to 75% of adolescent patients with COVID-19 vaccine-associated myocarditis followed up for 3 to 8 months.4 Similar CMR findings were found in young adults studied at 3 to 6 months after the initial diagnosis.⁵ The implications of impaired systolic and diastolic myocardial deformation and LGE in our patient subset remain unclear. Nonetheless, given that impaired myocardial deformation and LGE are indicators of subclinical myocardial dysfunc-

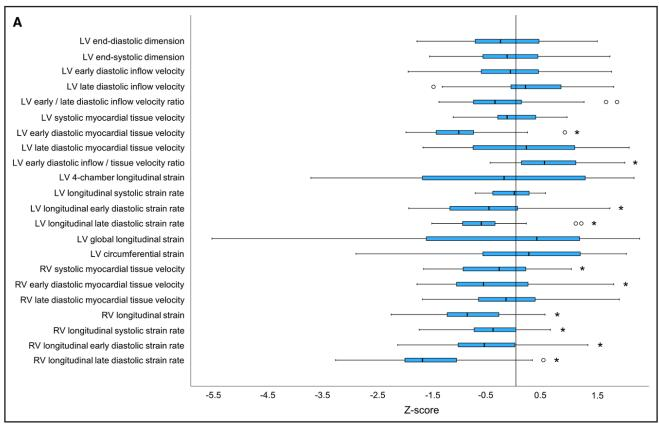

Figure. Echocardiographic indices and cardiac magnetic resonance late gadolinium enhancement in adolescents at up to 1-year after COVID-19 vaccine-associated myocarditis.

A, Boxplots showing the distribution of *Z* scores, which indicate the number of standard deviations in relation to the mean, of echocardiographic parameters (*significantly different from zero after Bonferroni adjustment for multiple comparisons). The plots illustrate the median (horizontal line), the interquartile range (IQR; box) differences in *Z* score between the study population and a healthy reference population, and outliers (circles) that are less than first quartile minus 1.5*IQR or greater than third quartile plus 1.5*IQR. **B**, Cardiac magnetic resonance images showing persistence of late gadolinium enhancement, which was assessed qualitatively using the single-shot short axis, single-shot 4-chamber stack, segmented short-axis stack, and 3-dimensional inversion recovery sequence, in the basal inferolateral segment (arrows). **C**, Distribution of cardiac magnetic resonance late gadolinium enhancement based on the 17-segment model. LV indicates left ventricular; and RV, right ventricular. (*Continued*)

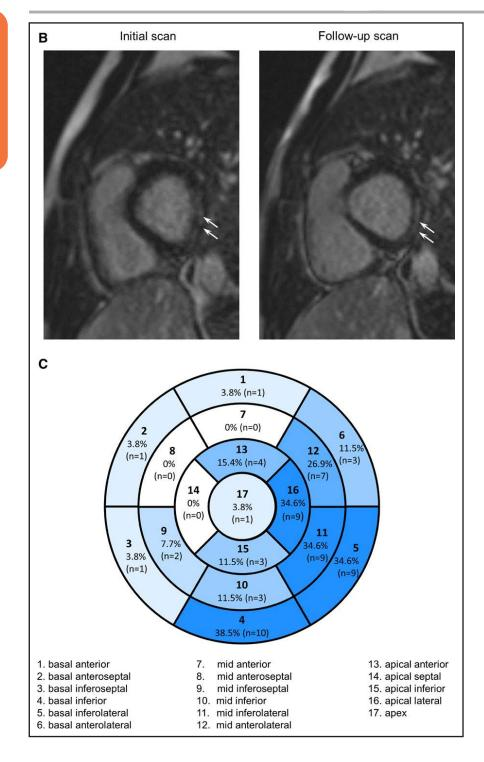

Figure Continued.

tion and fibrosis, there exists a potential long-term effect on exercise capacity and cardiac functional reserve during stress.

Limitations of our study include a relatively small patient cohort, the lack of a trajectory that depicts changes in myocardial deformation over time, and performance of CMR only in patients with initial abnormal CMR findings. Further long-term studies to define the clinical and functional implications of these subclinical abnormalities in a larger cohort are undoubtedly warranted.

ARTICLE INFORMATION

Affiliations

Department of Paediatrics and Adolescent Medicine (C.K.-m.Y., S.T., K.-l.C., J.S., Y.-f.C.), Department of Radiology (C.W.-k.), Hong Kong Children's Hospital. Department of Paediatrics and Adolescent Medicine, School of Clinical Medicine, The University of Hong Kong. (S.T., G.T.C., Y.Y.-t.C., P.I. Y.-f.C.). Department of Paediatrics and Adolescent Medicine, Princess Margaret Hospital, Hong Kong (M.Y.-w.K.).

Sources of Funding

None.

Disclosures

None.

REFERENCES

- Mevorach D, Anis E, Cedar N, Bromberg M, Haas EJ, Nadir E, Olsha-Castell S, Arad D, Hasin T, Levi N, et al. Myocarditis after BNT162b2 mRNA vaccine against Covid-19 in Israel. N Engl J Med. 2021;385:2140–2149. doi: 10.1056/NEJMoa2109730
- Kracalik I, Oster ME, Broder KR, Cortese MM, Glover M, Shields K, Creech CB, Romanson B, Novosad S, Soslow J, et al; Myocarditis Outcomes After mRNA COVID-19 Vaccination Investigators and the CDC COVID-19 Response Team. Outcomes at least 90 days since onset of myocarditis after mRNA COVID-19 vaccination in adolescents and young adults in the USA:

- a follow-up surveillance study. Lancet Child Adolesc Health. 2022;6:788-798. doi: 10.1016/S2352-4642(22)00244-9
- Eichhorn C, Greulich S, Bucciarelli-Ducci C, Sznitman R, Kwong RY, Grän C. Multiparametric cardiovascular magnetic resonance approach in diagnosing, monitoring, and prognostication of myocarditis. *JACC Cardiovasc Imaging*. 2022;15:1325–1338. doi: 10.1016/j.jcmg.2021.11.017
- Schauer J, Buddhe S, Gulhane A, Sagiv E, Studer M, Colyer J, Chikkabyrappa SM, Law Y, Postman MA. Persistent cardiac magnetic resonance imaging findings in a cohort of adolescents with post-coronavirus disease 2019 mRNA vaccine myopericarditis. *J Pediatr.* 2022;245:233–237. doi: 10.1016/j.jpeds.2022.03.032
- Patel YR, Shah NR, Lombardi K, Agarwal S, Salber G, Patel R, Poppas A, Atalay MK. Follow-up cardiovascular magnetic resonance findings in patients with COVID-19 vaccination-associated acute myocarditis. *JACC Car*diovasc Imaging. 2022;15:2007–2010. doi: 10.1016/j.jcmg.2022.06.009