

Anaesthesia for Tracheal Surgery

Stephen Shepherd

Consultant in Anaesthesia & Intensive Care Medicine Honorary Clinical Senior Lecturer QMUL

sj.shepherd@nhs.net

Overview

- Tracheal problems you might meet
- Pre-operative assessment
- Specific procedures



So let's start with a case...

- 57 year old gentleman
 - Called LAS due to breathlessness, sore throat, hoarse voice and sharp left sided chest pain
 - PMH
 - Hypertension
 - COPD
 - Depression
 - Recent admission elsewhere for LRTI
 - On LAS arrival SpO₂ 90% and BP 203/131
 - ECG ? Anterior ST elevation
 - Given aspirin/GTN/morphine and transferred to SBH as PPCI

In HAC Room

- Seen by cardiology SpR and SHO
- SpO₂ 90% on air and wheezy throughout but not overtly in failure
- Noted to poorly tolerate lying flat
- ECG: STE which resolved with GTN to show deep anterior TWI
- TTE: Moderate LV dysfunction with hypokinetic anterior wall
- Imp:
 - Infective exacerbation of COPD
 - Possible anterior STEMI with spontaneous reperfusion
 - ? Lung malignancy due to hoarse voice
- Plan:
 - Medical management of MI
 - Steroids and antiobiotics



Admission CXR

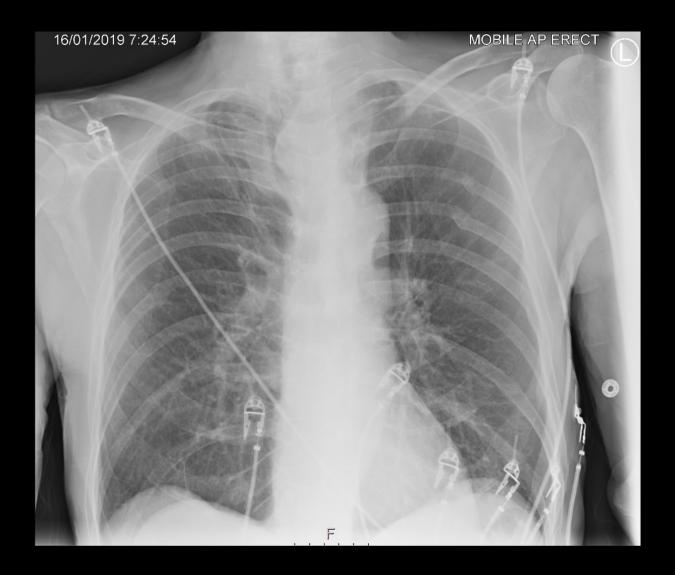



Next day

- Consultant WR
 - Noted RUZ mass and ECG changes
 - Planned for angio? Proceed
 - CT Neck and Chest
 - Respiratory Medicine referral
- Angio:
 - Proximal LAD lesion 75-90%
 - Single drug-eluting stent
 - Aspirin and ticagrelor administered

CT Neck and Chest

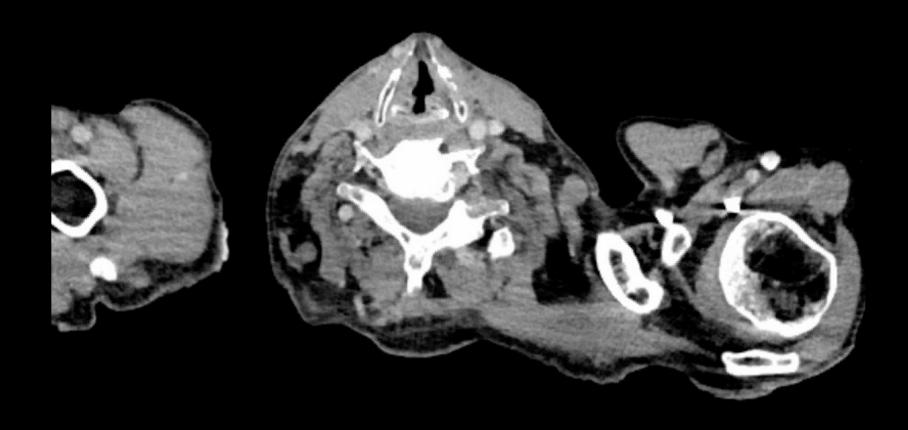



Post-CT

- CT:
 - Critical crescentic airway extrinsic compression at sternal notch to upper mediastinum with separate oesophageal lesion
- ENT
 - FNE: left vocal cord palsy
 - Became stridulous on passage beyond subglottis not seen
 - Planned decompression, thyroidectomy and panendoscopy
- Thoracic and ITU Team involved...



Aetiology

- Intrinsic lesion vs. extrinsic compression?
- Commonest causes
 - Lymphoma
 - Hodgkin's
 - Non-Hodgkin's lymphoma
 - Thymoma
 - Germ cell tumours
 - Granuloma
 - Bronchogenic carcinoma
 - Thyroid masses
 - Bronchogenic cyst
 - Cystic hygroma



Presentation

- Often non-specific
 - Dyspnoea
 - Chest pain/fullness
 - Cough
 - Hoarseness
 - Dysphagia
- Systemic features
- Local effects
 - SVC obstruction
 - Bronchial or carinal compression

Anaesthetic considerations

- Vary according to anatomy, pathology and proposed surgery
- Possible diagnostic/therapeutic surgical procedures include:
 - Bronchoscopy
 - Sternotomy
 - Thoracotomy
 - Cervical mediastinoscopy
 - VATS resection/biopsy
 - Biopsy of extra-thoracic mass
- Occasionally present for another indication such as TAAA or LSCS
- High morbidity as may have complete airway obstruction

- Usual anaesthesia chat plus
 - Standard upper airway exam
 - FNE by ENT or yourself if safe to do so
 - Look for systemic features and SCVO
 - Imaging
 - CXR
 - CT neck and chest
 - Flexible bronchoscopy if available

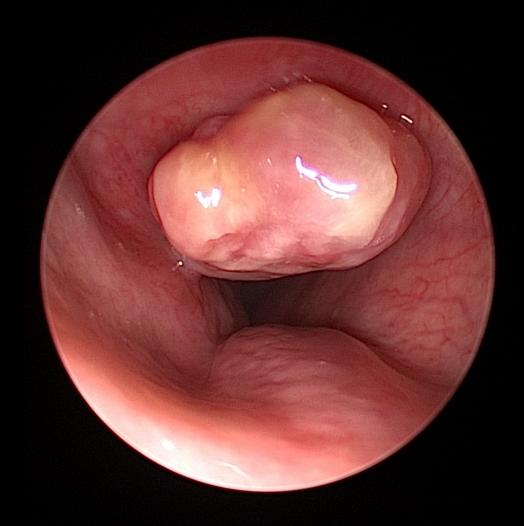



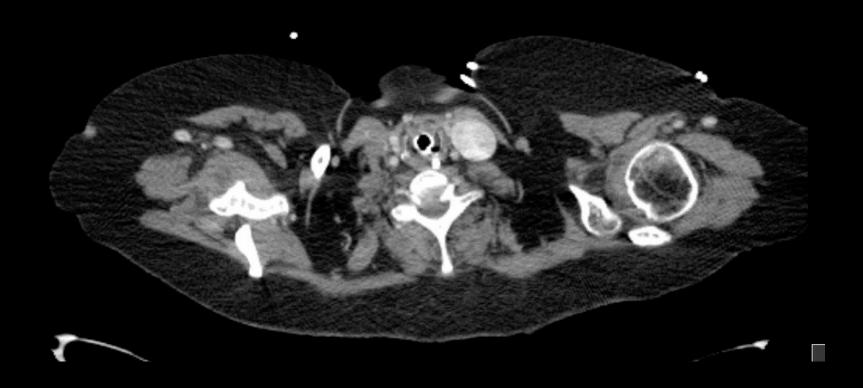



- Specific questions
 - What level is the obstruction?
 - How severe is it?
 - Narrowing
 - Length
 - Will lung isolation be needed?
 - What effects are there on the pulmonary vasculature?
 - What are the intrathoracic pressure effects?
 - How will you mitigate the haemodynamic effects of IPPV?
 - What operation are you gonna do…?

Airway Management

- Temporising measures
 - Nebulised adrenaline
 - Heliox
 - Steroids
 - (Endotracheal intubation)

How to induce?

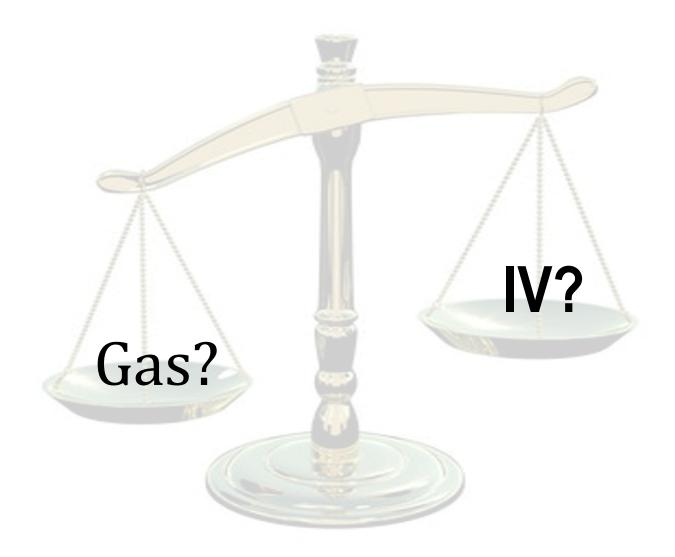

What about resection?

- Usually done to improve airway patency
 - Post-intubation stenoses
 - Post-traumatic
 - Connective tissue diseases (SLE/Wegner's)
 - Cancers
- Resection is not an acute procedure
 - Ballooning or stenting for compression or stenosis
 - Disobliteration for obstructing lesions
- Won't talk about what makes it resectable (Kelvin will cover this later...)

Stents

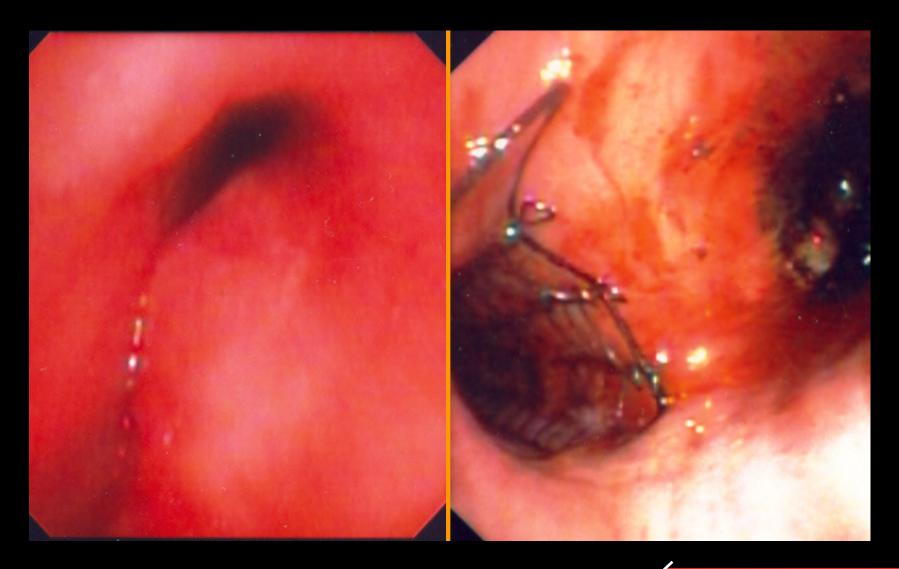

Stents

- Supine, standard monitoring
- IABP dictated by patient status rather than procedure per-se
- Conduct
 - TIVA or gas?
 - Sedation or GA?
 - Relaxant? Spray cords?
- If radiology
 - Special table
 - May not be real time fluoroscopic guidance
 - Prepare for bleeding!
 - C-arm so put things on the right hand side in general

Airway Choice

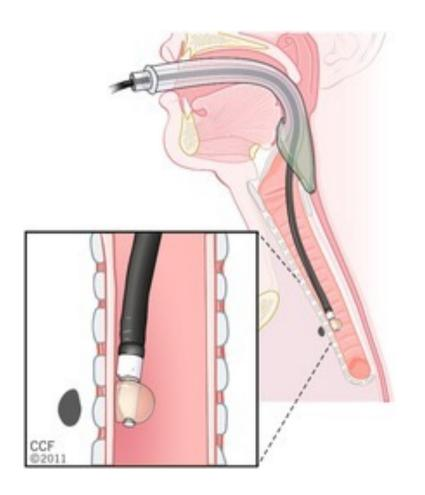

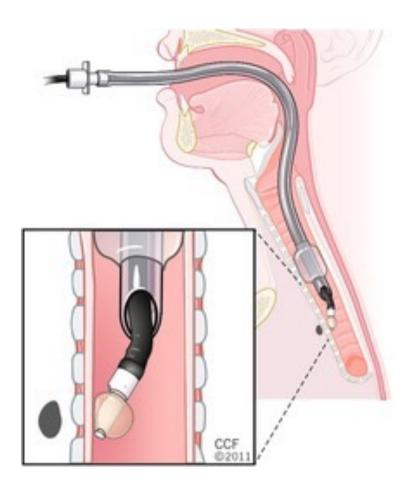

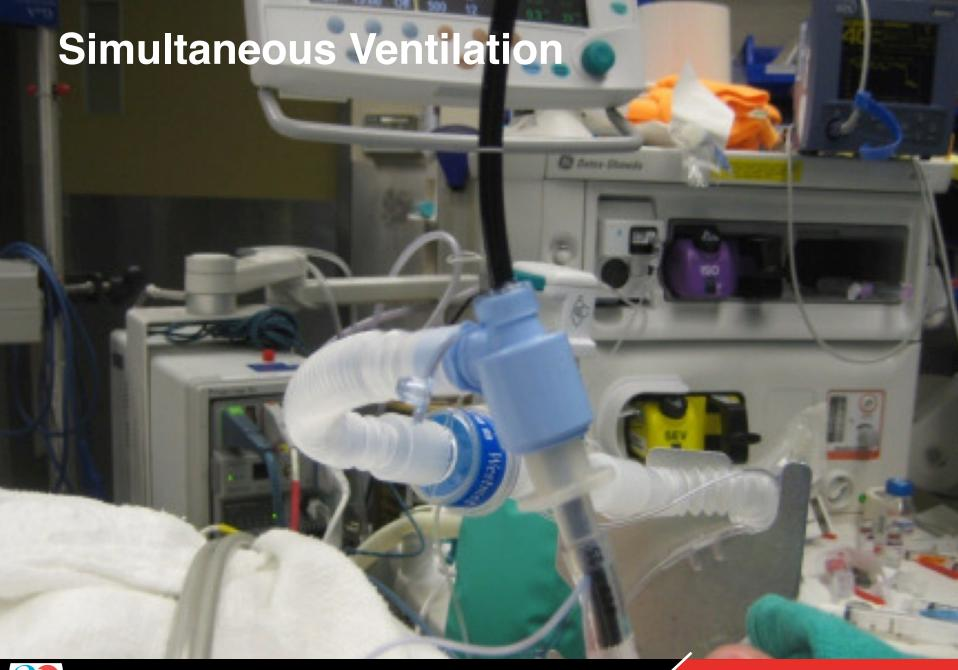

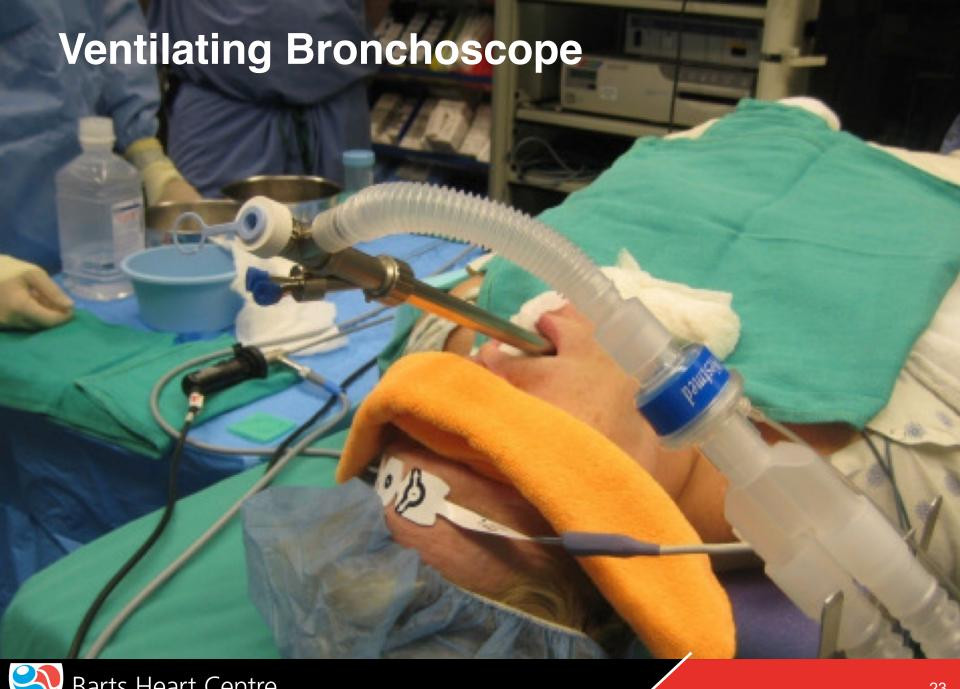

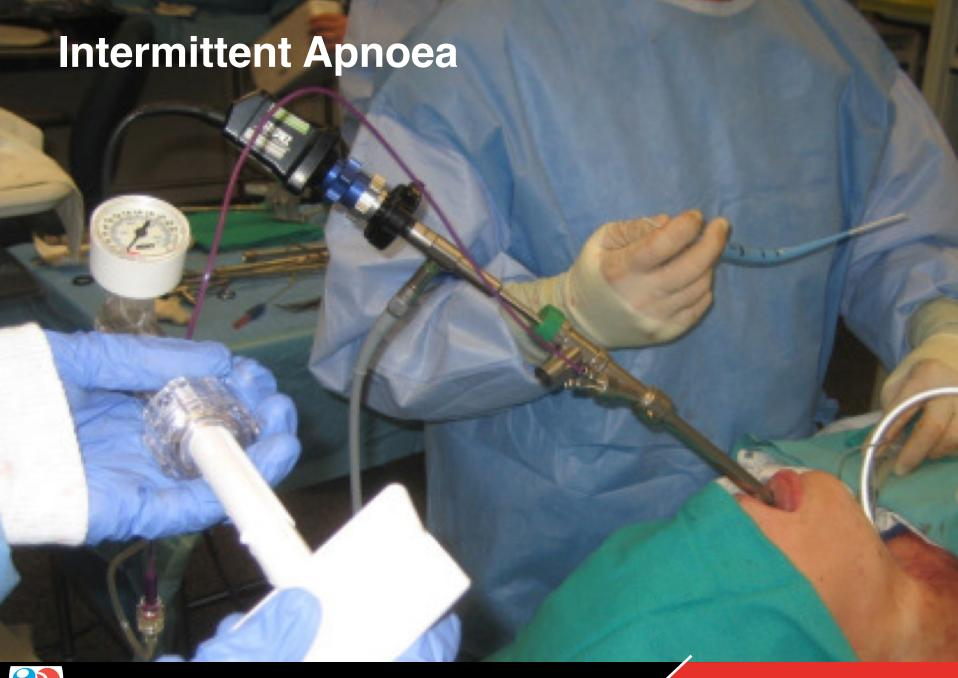



Disobliteration

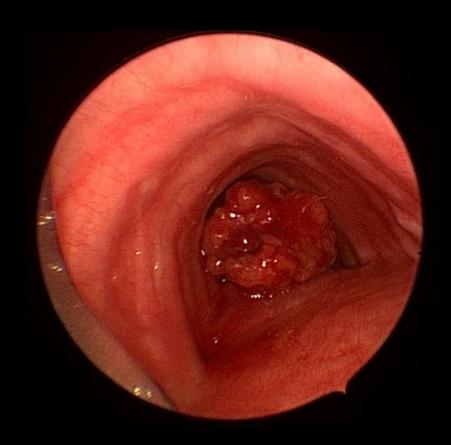



Disobliteration

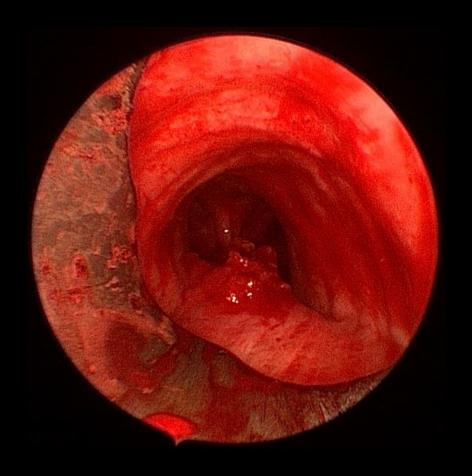



What about resection?

- Indications
 - Functionally very good
 - Competent glottis
 - Will extubate
- Contraindications
 - Severe pulmonary disease
 - Airway infection
 - Poorly cooperative with post-op physiotherapy
 - Previous XT
 - Steroid dependence
 - Invasive tumours
 - Long or complex lesions

Which approach?

- High and mid
 - Supine with neck extended
 - Collar incision ± sternotomy
- Low tracheal
 - Left lateral with neck flexed
 - Right posterolateral thoracotomy
- Carinal
 - Usually left lateral with neck flexed
 - Usually right posterolateral thoracotomy
 - Occasionally clamshell or left posterolateral thoracotomy

Approach

- Standard AAGBI monitoring
- Left radial arterial line
- Right internal jugular multi-lumen CVC
- Nasogastric tube and urinary catheter
- Epidural for thoracotomy
- Extra kit
 - Second anaesthesia machine or vent
 - Long, fleximetallic COETT
 - Jet ventilator and catheters
 - Fibreoptic scope
 - Sterile catheter mounts
 - Perfusionist...?

Which gadget?

- Depends on level of obstruction and intervention planned
 - Classical teaching a tube below the obstruction with IPPV or one above with spontaneous ventilation
 - The view may not be that difficult...
 - Spont breathing with LMA til thoracotomy
 - If disobliterated long armoured tube past obstruction to distal tracheal or left main bronchus
 - If not disoblierated tube above lesion while this done
- Whatever you do, you do it with the surgeon ready and the rigid bronchoscope open and a jet ventilator ready to go!

Cross table ventilation

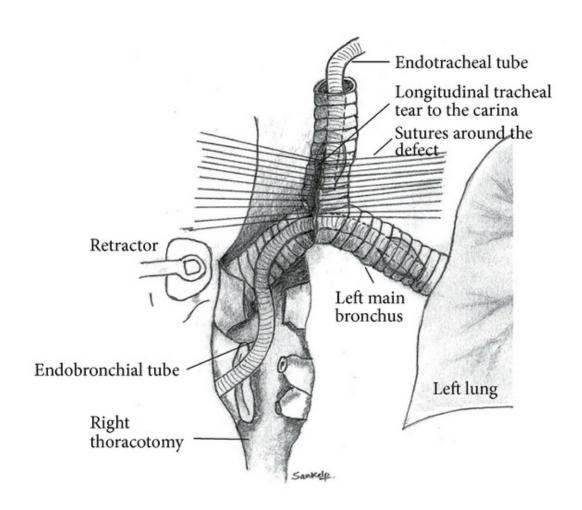

Cross table ventilation

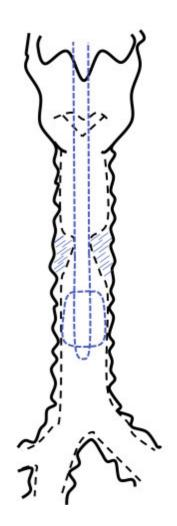

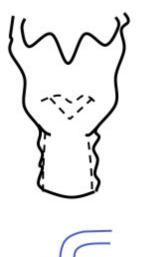

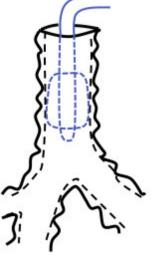

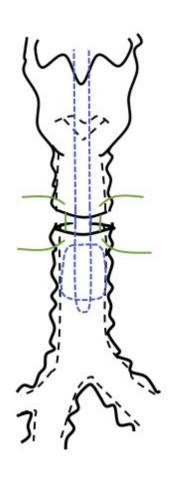

Extubation

- Potentially the most crucial period of the entire process
 - Post-operative mechanical ventilation is strongly associated with anastamotic breakdown
 - Reintubation might be difficult...
 - Risk of laryngeal nerve injury
 - Need adrenaline nebulisers etc available
- To reintubate
 - Small tube
 - Scope
 - Apnoea ideally until you are below the anatamosis!

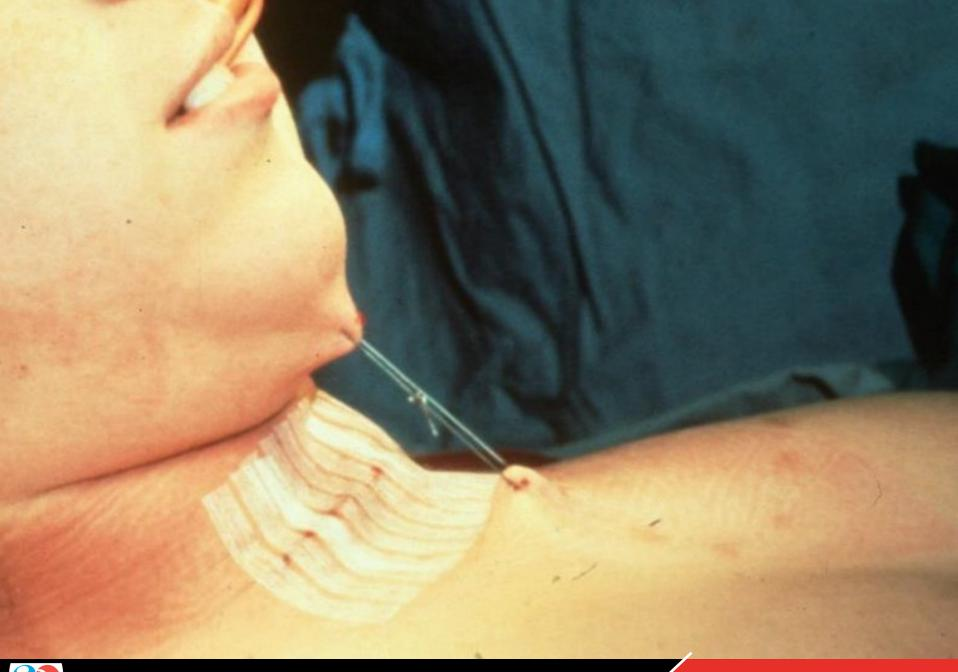

- Admitted to ICU
 - Clinically stable although required repeated doses adrenaline
 - Planned for surgery 48/24 after admission
 - Antiplatelet considerations
 - Equipment
 - Staffing
 - Secured arterial and venous access



- Day of surgery
 - Pre-oxygenated with PS via theatre vent and HFNC applied
 - Bolt upright, SpO₂ 80% on arrival to theatre when positioning
 - Fluid preloading whilst doing so
 - IV induction Fent / Prop / Roc
 - C-Mac with NIMI-3 ETT, good view with bougie used
 - Ambuscope available to ensure position relative to carina
 - ENT and thoracic surgeons sat in theatre with rigid bronchoscope and jet ventilator available
- Laryngeal nerve monitor required therefore suggamadex administered following loading with remifentanil
- Maintenance with O₂ / Air / Sevo 3%

- Significant gas trapping
 - IPPV PRVC, FiO2 0.6-1.0
 - Ppeak 35-40 cmH₂0 but Pmean only 11-12
 - PEEP 4 cmH₂0, I:E 1:6-1:8
 - Serial disconnections and manual deflation +++
- Filled and low dose pressor started targeting MAP around 70 mmHg
- Neck incision
 - Difficult anatomy
 - Large mass extending down into mediastinum
 - Arising from posterior area of neck rather than thyroid
 - Malignant in appearance

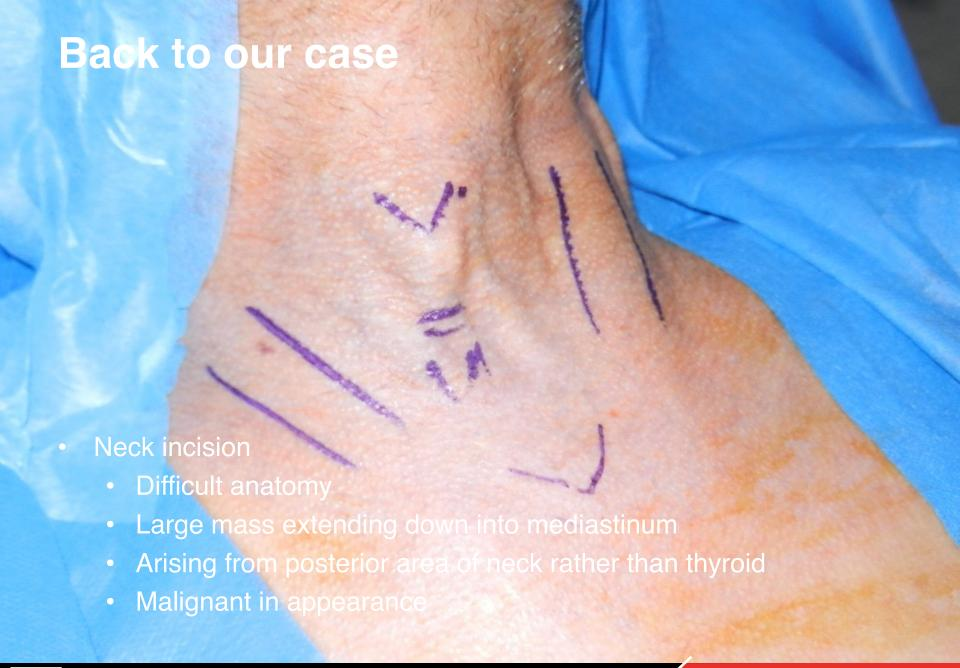

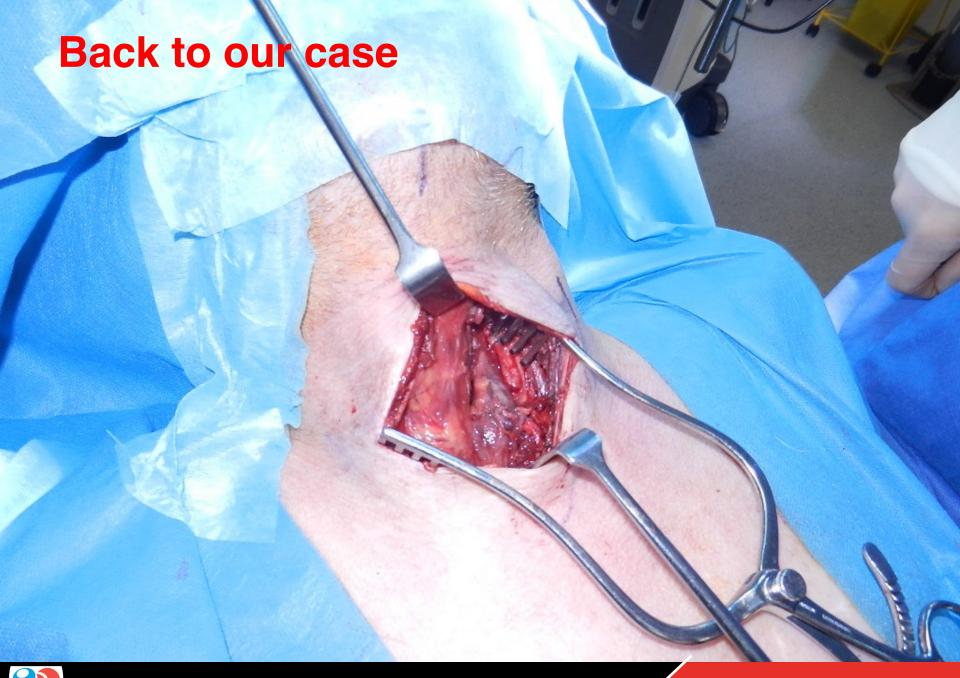

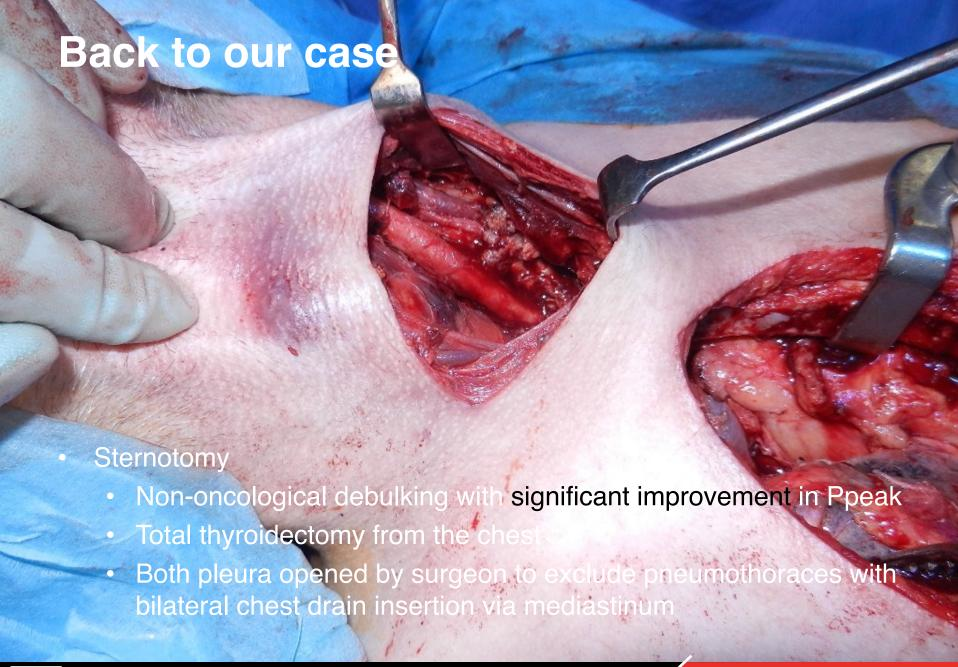

- Returned to ICU after ETT changed
- Extubated following day
- Histology confirmed oesophageal origin
- MDT: no chemotherapeutic options available and palliated



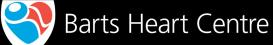

Summary

- Central airway obstruction can present indolently or in extremis
- Rigid bronchoscopy is your rescue technique in most situations
- Think about prolonged expiration and gas trapping
- Think about how to get below the obstruction (most of the time...)
- The view might not be the problem...

