



(877) 727-6800

www.antechimagingervices.com

Owner's Copy

PennHIP Report

Referring Veterinarian: Dr Federica Morandi

Email: fmorandi@utk.edu

Clinic Name: University of Tennessee College
of Veterinary Medicine

Clinic Address: 2407 River Drive Rm
C138Radiology

Knoxville, TN 37996

Phone:

Fax:

Patient Information

Client: LAWSON, JESSICA

Patient Name: NEYLAND JAMES LAWSON

Reg. Name: NEYLAND JAMES LAWSON

PennHIP Num: 201939

Species: Canine

Date of Birth: 28 Oct 2022

Sex: Male

Date of Study: 09 May 2024

Date of Report: 12 May 2024

Tattoo Num:

Patient ID: 343378

Registration Num: 5537436801

Microchip Num: 95600014165825

Breed: GOLDEN RETRIEVER

Age: 19 months

Weight: 84.2 lbs/38.2 kgs

Date Submitted: 09 May 2024

Findings

Distraction Index (DI): Right DI = 0.27, Left DI = 0.27.

Osteoarthritis (OA): No radiographic evidence of OA for either hip.

Cavitation/Other Findings: No cavitation present.

Interpretation

Distraction Index (DI): The laxity ranking is based on the hip with the greater laxity (larger DI). In this case the DI used is 0.27.

OA Risk Category: The DI is less than or equal to 0.30. This patient is at minimal risk for hip OA.

Distraction Index Chart:



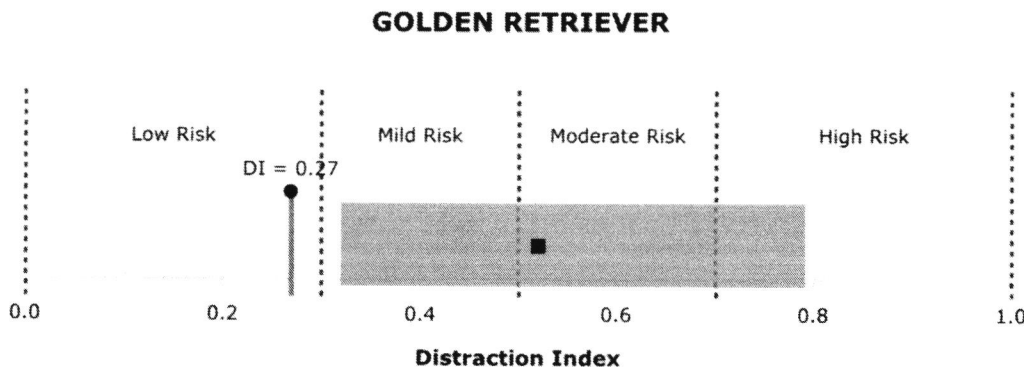

BREED STATISTICS: This interpretation is based on a cross-section of 27049 canine patients of the GOLDEN RETRIEVER breed in the AIS PennHIP database. The gray strip represents the central 90% range of DIs (0.32 - 0.79) for the breed. The breed average DI is 0.52 (solid square). The patient DI is the solid circle (0.27).



SUMMARY: The degree of laxity (DI = 0.27) ranks the hip within the tightest 5% of DIs for the breed. This amount of hip laxity places the hip at a minimal risk to develop hip OA. **No radiographic evidence of OA for either hip.**