## Patient with invasive lobular carcinoma of the breast had complete response MET PET Imaging

Before treatment

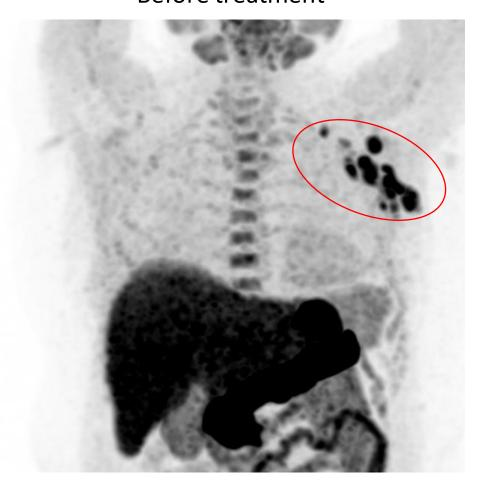

After oral methioninase and chemotherapy

