

Journal of the Neurological Sciences 252 (2007) 144-153

Neurological Sciences

www.elsevier.com/locate/jns

# Malignant progression in pleomorphic xanthoastrocytoma: Personal experience and review of the literature

Elisabetta Marton<sup>a,\*</sup>, Alberto Feletti<sup>a</sup>, Enrico Orvieto<sup>b</sup>, Pierluigi Longatti<sup>a</sup>

<sup>a</sup> Neurosurgery Department, Regional Hospital of Treviso-Padova University, Piazza Ospedale, 1; 31100 Treviso, Italy <sup>b</sup> Pathology Department, Regional Hospital of Treviso, Piazza Ospedale, 1; 31100 Treviso, Italy

Received 29 June 2006; received in revised form 27 August 2006; accepted 8 November 2006 Available online 26 December 2006

#### Abstract

Pleomorphic xanthoastrocytoma (PXA) is a rare primary low-grade astrocytic tumor, recently classified as a neuroglial tumor. It generally occurs in children and young adults and shows benign behaviour (WHO II), although an anaplastic variant and malignant potential have been described. Pleomorphic xanthoastrocytomas with malignant transformation have been reported in three out of eight patients operated on for this type of tumor in our department in the last 15 years. The three patients were two adult women and a child, the primary tumors were located in the cortex of the right temporal lobe, and treatment consisted of complete surgical resection. Histological examination revealed simple PXA in two patients and a PXA with anaplastic foci in the other. Mean recurrence time was 5.7 years, with the original xanthoastrocytoma evolving to glioblastoma in two cases and anaplastic astrocytoma in the third. All three patients underwent a second operation, followed by adjuvant therapies. Two died from tumor progression and one from brain edema after intracerebral haemorrhage.

A review of the available PXA literature dating back to 1979 revealed 16 cases of primary anaplastic astrocytoma and 21 cases of PXA with malignant transformation. Our experience adds three more cases of malignant transformations, outlining once again the potential malignancy of pleomorphic xanthoastrocytomas and the fact that prognosis in these cases is the same as for primary anaplastic astrocytoma and glioblastoma. Analysis of glioneuronal markers, Ki67 and p53 in all pleomorphic xanthoastrocytomas did not prove to be a discriminating factor to identify a subgroup of xanthoastrocytomas prone to malignancy. Accordingly, these tumors demand close long-term clinical and radiological follow-up.

© 2006 Elsevier B.V. All rights reserved.

Keywords: Xanthoastrocytoma; Low-grade glioma; Malignant transformation

### 1. Introduction

Pleomorphic xanthoastrocytoma (PXA) is a rare lowgrade glial tumor described for the first time in 1979 by Kepes [1]. This tumor is superficially located, involves the cortex and leptomeninges but not the dura, and generally occurs in children and young adults. The temporal lobe is the predominant site of location and seizures are the main manifestation. PXAs are generally supratentorial, but cerebellar lesions have also been described [2,3]. They tend to be cystic with a mural nodule. Histological features include marked cellular pleomorphism, variable lipidization, abundant reticulin and perivascular inflammatory cells, with no necrosis. PXA is classified as a low-grade astrocytic tumor (WHO II), but recent studies have demonstrated the presence of both neuronal and glial markers in the tumor cells, and the presence of neuroglial differentiation suggests that they may derive from multipotential precursor cells [4]. The tumor is generally associated with long survival after complete surgical excision and has a favourable prognosis. However, cases of PXA with primary anaplastic features and malignant potential are less uncommon than previously reported [3,5–33].

<sup>\*</sup> Corresponding author. Tel.: +39 0422 322576; fax: +39 0422 322523. *E-mail address:* emarton@ulss.tv.it (E. Marton).

<sup>0022-510</sup>X/\$ - see front matter  ${\ensuremath{\mathbb C}}$  2006 Elsevier B.V. All rights reserved. doi:10.1016/j.jns.2006.11.008

#### E. Marton et al. / Journal of the Neurological Sciences 252 (2007) 144-153

## 2. Materials and methods

Over the last 15 years, 8 cases of pleomorphic xanthoastrocytoma have been referred to our institution for surgery. Three of them evolved into malignant gliomas in a mean time of 5.7 years. The aim of this report is to describe these latter three cases, highlighting their clinical features, pathological findings and the therapeutic approaches adopted.

# 2.1. Case 1

A 40-year-old Caucasian female presented with a sudden episode of hypersomnia followed by a generalized epileptic seizure. During anamnestic interview, she reported occasional difficulty in remembering names or object definitions. Neurological examination at admission was normal.

Cerebral computerized tomography (CT-scan) and magnetic resonance imaging (MRI) showed the presence of a small solid lesion at the anterior pole of the right temporal lobe, without clear dural attachment, inhomogeneously

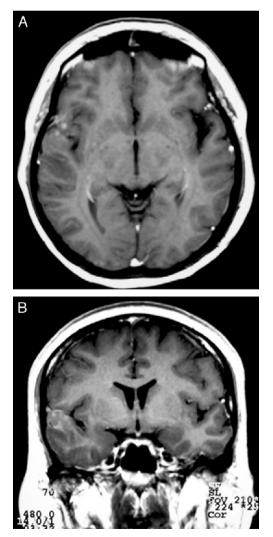

Fig. 1. Case 1: pleomorphic xanthoastrocytoma in the right temporal lobe.

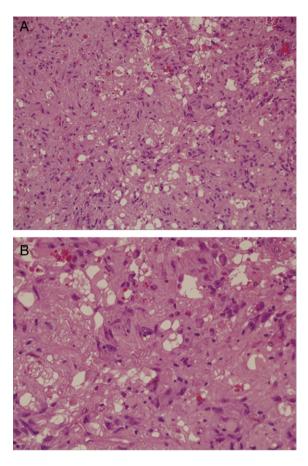

Fig. 2. Case 1: histological features of a pleomorphic xanthoastrocytoma include marked cellular pleomorphism, variable lipidization, abundant reticulin and perivascular inflammatory cells, without necrosis (A: EE, 200× and B: EE, 400×).

hyperdense/hyperintense, with irregular enhancement after contrast injection (Fig. 1).

The patient underwent craniotomy with macroscopically complete excision of the mass, which was focally attached to the dura mater. The post-operative course was free of complications.

Histological examination revealed a lesion with multinucleated giant cells, rare xanthic cells, nuclear inclusions and perivascular lymphocytes, without necrosis or endothelial proliferations. Mitoses were 6/10 high power fields (HPFs). Immunohistochemical analysis identified positivity for glial fibrillary acidic protein (GFAP), p53 (++) and S-100 protein; synaptophysin and neurofilaments were not represented. The Ki67 (MIB1) labelling index was 12% (Fig. 2). The diagnosis was pleomorphic xanthoastrocytoma, with anaplastic foci.

Two years later, the patient presented new symptoms, as headache, asthenia, memory impairment, followed by stuporous state. CT-scan and MRI revealed a relapse of the tumor, located in the right temporal lobe, which was irregular in shape, with a hypointense central core, an enhancing ring, and surrounding edema (Fig. 3). The patient underwent a second operation in order to remove the new lesion. Histology determined the new tumor to be a giant-cell glioblastoma

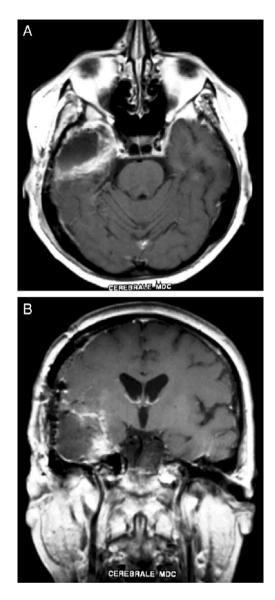

Fig. 3. Case 1: local recurrence of a necrotic lesion with ring enhancement 4 years after the first diagnosis. Pathological examination revealed a glioblastoma multiforme.

multiforme (Fig. 4), prompting radiotherapy and chemotherapy with temozolamide.

Three years later, a new recurrence was detected. The lesion appeared as a solid enhancing nodule in the hippocampus with a cystic portion in the temporal lobe (Fig. 5). A third operation was performed, and histological examination confirmed the presence of a high-grade fibrillary astrocytoma (grade IV, WHO). GFAP and S-100 protein expression was detected, synaptophysin was absent. The patient died from tumor progression 8 months after the third craniotomy.

## 2.2. Case 2

An 8-year-old Caucasian girl presented with a history of progressive headache and generalized fatigue. CT-scan and

MR imaging showed the presence of an expansive cystic lesion with an enhancing mural nodule in the right temporal lobe, with no dural attachment. At admission, neurological examination was negative. The neoplasm was surgically removed. Histological examination revealed the presence of multinucleated giant cells, with rare xanthic cells, granular bodies and calcifications. No necrosis, no endothelial proliferation and no perivascular lymphocytes were detected, with 3 mitoses per 10 HPFs. Immunohistochemistry yielded positivity for GFAP, Ki67 of 2% and negativity for synaptophysin and neurofilaments; S-100 and p53 were not analyzed. There was no necrosis and no mitosis. All these elements supported a diagnosis of pleomorphic xanthoastrocytoma.

Fourteen years later, the patient was hospitalized because of drowsiness, severe headache, complete impairment of the right 3rd cranial nerve, left hemiparesis, and diplegia. A new craniotomy was performed to remove a recurrence of the lesion, which heterogeneously enhanced on MRI with an important surrounding edema and midline shift. Histological examination revealed an anaplastic astrocytoma (WHO III) with clear signs of malignant progression, focal necrosis and mitosis, expressing GFAP and S-100 protein; neurofilaments and synaptophysin were absent. The Ki67 labelling index was expressed at 10% (Fig. 6). The patient died 10 days after

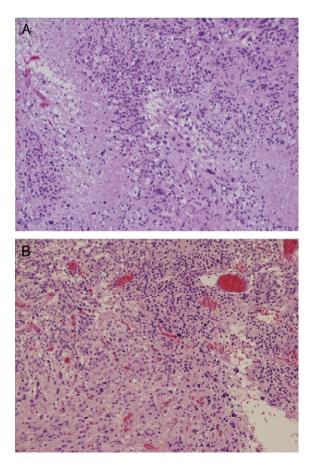

Fig. 4. Case 1: histological features of glioblastoma multiforme include necrosis and neovascularization (EE, 200×).

surgery from untreatable intracranial hypertension and hemispheric ischemia.

## 2.3. Case 3

A 56-year-old female presented with a 6-month history of worsening headache, defect of short-term memory and alteration of mood. CT-scan and MR imaging showed a cystic lesion in the right temporal lobe with a slight ring enhancement and no dural attachment (Fig. 7). The patient underwent surgical removal of the tumor, which was identified as a pleomorphic xanthoastrocytoma (grade II, WHO) on histological examination. The tumor was composed of multinucleated giant cells, xanthic cells, Rosenthal fibers, granular bodies and nuclear inclusions, perivascular lymphocytes and glomeruloid vessels. Necrosis and mitosis were absent, and the Ki67 labelling index was 1% (Fig. 8).

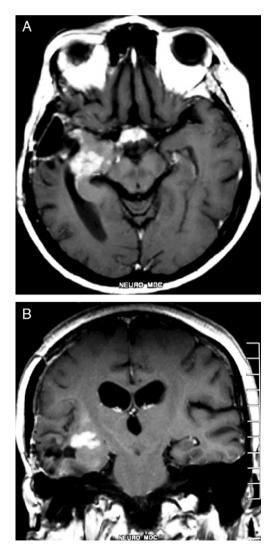

Fig. 5. Case 1: recurrence of glioblastoma multiforme 8 months after the second craniotomy and after radiotherapy and chemotherapy with temozolamide.

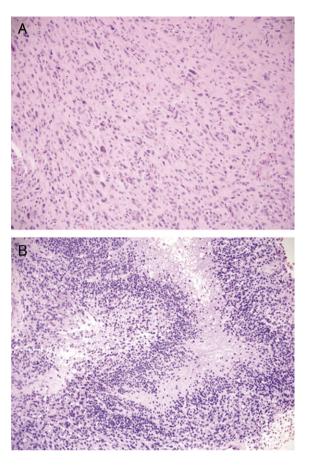

Fig. 6. Case 2: (A) Astrocytic tumor with pleomorphic and multinucleated cells (EE,  $200\times$ ). (B) The lesion evolved into a high-grade astrocytoma with necrosis (EE,  $200\times$ ).

Immunohistochemistry yielded positivity for GFAP, p53 and S-100 protein, but neurofilaments and synaptophysin were not expressed. The patient declined radiotherapy after surgery.

One year later, the patient was newly admitted to our hospital because of severe headache and progressive asthenia; MRI demonstrated a relapse of the lesion in the right temporal lobe, consisting of an enhancing nodule and a small satellite cyst (Fig. 9). A second craniotomy was performed and the tumor removed. In this case too, histological examination revealed a malignant progression of the neoplasm towards glioblastoma, with necrosis and mitosis  $5/10 (400\times)$ , expressing GFAP, p53 (10%) and S-100 protein; neurofilaments and synaptophysin were absent. The Ki67 labelling index was expressed at 15%, +CD138. The patient underwent radiotherapy and chemotherapy with temozolamide, and died 15 months after completing adjuvant therapies.

In summary, all three cases harboring pleomorphic xanthoastrocytomas with subsequent malignant progression were positive for GFAP and negative for neurofilaments and synaptophysin; S-100 and p53 were analyzed and found to be present in two; Ki67 ranged from 1% to 12%.

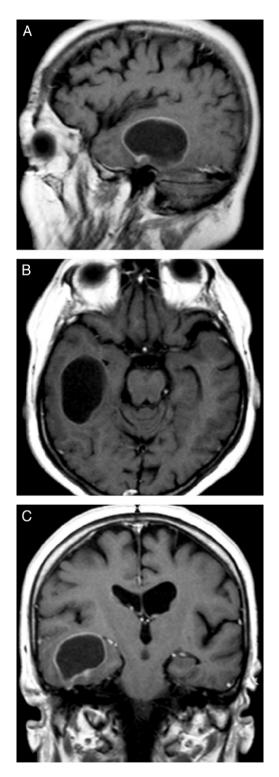

Fig. 7. Case 3: RMI image of a right temporal pleomorphic xanthoastrocytoma: local recurrence 3 years after the first craniotomy. The pathological examination revealed a glioblastoma multiforme.

For the purposes of comparison, we then reviewed all pathological samples of non-evolving PXA. All of them expressed multinucleated giant cells, xanthic cells, Rosenthal fibers, and granular bodies. Nuclear inclusions and perivascular lymphocytes were present in 3 out of 5 cases; necrosis, calcifications and endothelial proliferation were all absent. Mitosis ranged from 1 to 2 per 10 HPFs. All were positive for GFAP and S-100, synaptophysin and neurofilaments were absent, Ki67 ranged from 2% to 10%.

Substantially, neither histological elements nor immunohistochemistry constitute a distinctive factor to identify a potentially evolving PXA at onset (Table 1).

# 3. Discussion

#### 3.1. Histogenesis and behaviour

Pleomorphic xanthoastrocytoma is a rare, usually lowgrade, astrocytic tumor, with a generally good prognosis, although anaplastic features and potential malignant transformation have been described.

The histogenesis of PXA is less clear: recent studies have suggested that it might derive from bipotential precursor cells [29,34]. Previous analysis also proposed mesenchymal precursors [35] or a subclass of astrocytes origin [36]. The existence of complex PXA with components of neuronal differentiation has been described, as composite PXAganglioglioma or PXA-oligodendroglioma. One of our patients presented a mixed PXA-ganglioglioma.

Recurrence and malignant progression of PXA have been repeatedly reported, with progressions to high-grade PXA, malignant astrocytomas, or glioblastoma multiforme.

PXA was first described in 1979 [1], and in 1999 a total of 121 cases of PXA had been published [37]. In 2004, Tekkok [38] reported a total literature review of less than 200 cases, collected over a 25-year period. In particular he revealed the presence of 11 cases of primary anaplastic PXA and 16 cases of PXA with secondary malignant transformation.

After the review of Tekkok [38], we could collect a further 37 new cases of PXA in the literature. In particular, 26 typical PXAs [2,30,31,39–48], 2 typical PXAs with dissemination at diagnosis [49,50], 5 anaplastic PXAs [3,24–27] and 5 PXAs with subsequent malignant progression [28–31]. We have added two more cases of PXA with malignant transformation and one case of anaplastic PXA evolving to glioblastoma. Hence, the review of the entire PXA literature including our three cases has revealed a total of 17 anaplastic PXAs (Table 2) and 23 PXAs with malignant transformation (Table 3).

We describe our experience of one case of progression to anaplastic astrocytoma and two cases of progression rate of 37.5% and a mean recurrence time of 5.7 years. In particular the case of anaplastic PXA (case 1) recurred as a glioblastoma after 2 years. Our two cases of PXA with malignant progression recurred after 14 years (case 2) and 1 year (case 3), respectively.

In the literature the time required for such transformation varies from 7 months to 15 years, with a malignant transformation rate of 10-20% [5,28].

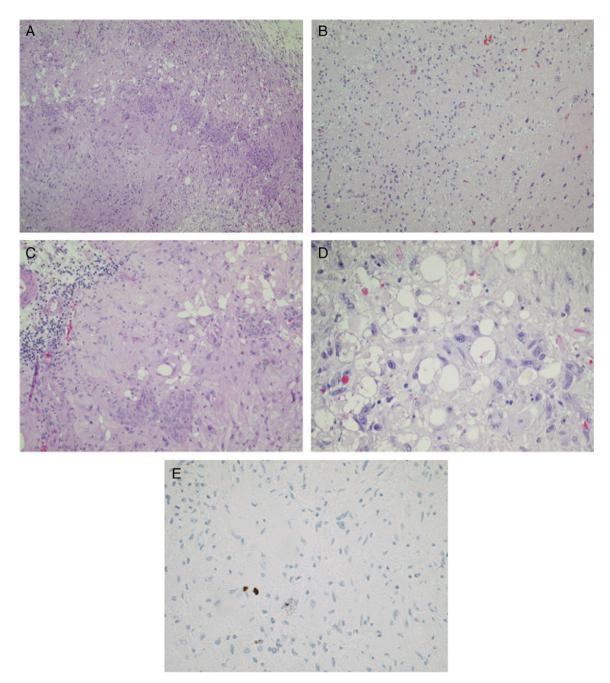

Fig. 8. Case 3: Pleomorphic xanthoastrocytoma with infiltrative aspect (A, B: EE,  $100\times$ ), where xantic cells, glomeruloid vessels and perivascular lymphocytes are visible (C: EE,  $200\times$ ). Particulars of xantic cells (D: EE,  $400\times$ ) and of MIB1 (E: antibodies Ki67,  $400\times$ ) which show a labelling index of 1%.

Malignancy recurrence time varies considerably. Mean malignancy progression time in the group of anaplastic PXAs (Table 2) is 12.8 months (1–36 months). The malignancy progression time for simple PXA varies from 1 month to 18 years [15].

# 3.2. Diagnosis

PXAs are characterized by the presence of spindle-shaped cells with elongated nuclei, arranged in bundles or in a

storiform pattern. They present bizarre giant cells that are multinucleated or have multilobulated nuclei, with intracytoplasmatic lipid-containing vacuoles (xanthic), and are generally organized in alveolar structures, with an abundant surrounding reticulin network and perivascular lymphoid infiltrates. Mitosis is usually absent or rare and there is no necrosis. Conversely, atypical PXAs show high mitotic activity with marked hypercellularity and necrosis: the differential diagnosis with glioblastoma is based on reticulin staining, the absence of endothelial proliferation, vascular hyperplasia and pseudopalisading.

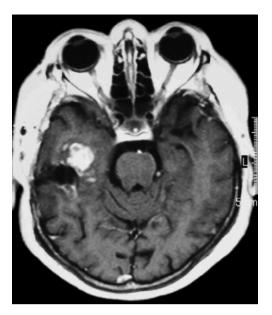

Fig. 9. Case 3: local recurrence 3 years after the first craniotomy (axial T1+ gadolinium image). The pathologic examination revealed a glioblastoma multiforme.

Recently, immunohistochemical and cytogenetic analyses have sought to avoid misleading diagnoses in the differential diagnosis of PXA with atypical or anaplastic features and to understand whether malignant transformations of previously

Table 1 Histologic and immunohistologic features in PXA specimens

normal PXA can be distinguished from primary high-grade gliomas.

Immunocytochemical patterns include the presence of GFAP, which may be faint or focal. Complete lack of GFAP has not been described [4,27]. While GFAP and S-100 are generally present, neuronal markers like synaptophysin, class III beta-tubulin and NF proteins have also been described [4,48,51], with different distribution rates. Ultra-structural analyses have demonstrated neuronal features as microtubules, dense core granules and clear vesicles [4]. PXA is usually reported for at least focal staining of individual tumor cells for most of the neuronal antigens tested [51]. The underlined double pattern of histological markers could be useful in differential diagnosis in difficult, anaplastic cases or in limited samples of PXA.

On the other hand, analysis showed the p53 mutation [51] to be negative or focally positive in PXA, and strongly represented in high-grade tumors. In 2001, Giannini and colleagues [52] concluded that the p53 mutation was an uncommon genetic event in PXA formation and did not seem to be involved in tumor progression.

In our three cases of malignant progression of pleomorphic xanthoastrocytoma, histochemical analysis exhibited GFAP positivity in 100% of cases. S-100 and p53 were clearly expressed in two out of three patients (67%), while synaptophysin and NF proteins were absent (0%). Ki67 (MIB1) was differently expressed (1%, 2%, 12%, respectively).

Patient	PXA with malignant progression			PXA				
	1	2	3	4	5	6	7	8
Multinucleated giant cells	Yes	Yes	Yes	Yes	Yes	Yes	Yes	Yes
Xantic cells	Rare	Rare	Yes	Yes	Yes	Yes, rare	Yes	Yes
Granular bodies	No	Rare	Yes	Yes	Yes	Yes	Yes	Yes
Rosenthal fibers	No	No	Yes	Yes	Yes	Yes	Yes	Yes
Nuclear inclusions	Yes	No	Yes	No	Yes	Yes	Yes	Yes
Reticulum	Rare	Rare	Rare	Yes	Rare	Yes	Rare	Rare
Perivascular lymphocytes	Yes	No	Yes	Yes	No	Yes	Yes	Yes
Calcifications	No	Yes	No	Yes	No	No	No	No
Mitosis×10 HPF	6	3	No	1	1	1	2	1
Endothelial proliferations	No	No	Glomeruloid vessels	No	No	No	No	No
Necrosis	No	No	No	No	No	No	No	No
MIB-1	12%	2%	1%	2%	4%	10%	7%	6%
GFAP	Yes	Yes	Yes	Yes	Yes	Yes	Yes	Yes
S-100	Yes	Not analyzed	Yes	Yes	Yes	Yes	Yes	Yes
NF	No	Not analyzed	Not analyzed	Not analyzed	Not analyzed	Not analyzed	Not analyzed	Not analyzed
Synaptophysin	Not analyzed	No	No	No	No	No	Yes in the gangliar component	No
p53	++	Not analyzed	+	Not analyzed	No	Not analyzed	+	Not analyzed
First diagnosis	PXA with anaplastic foci	PXA	PXA	PXA	PXA	PXA	PXA-ganglio- glioma	PXA
Second diagnosis	GBM	Anaplastic astrocytoma	GBM				-	

Patients 1-3 are the cases of PXA with malignant progression.

Table 2 Literature primary anaplastic PXA cases

Reference, year	Age/Sex	Location	Treatment	Recurrence interval	Total survival
Jones et al. [17]	14/F	Р	S+RT	15 months	24 months
Goldring et al. [18]	24/F	Т	S+CT	Fatal 12 months	
Grant and Gallagher [19]	17/f	Р	S		1 month
Iwaki et al. [23]	30/M	PO	$S(\times 2)+RT$	6 months	Alive/10 months
Gaskill et al. [6]	10/F	TP	?	?	?
Perry et al. [20]	18/M	Т	$S(\times 4)+RT+CT$	3 recurrences in 4 years	4 years
	82/M	F	S		?
Tonn et al. [12]	18/M	TO	$S(\times 2)+RT+CT$	8 months	Alive/2.5 years
Chakrabatry et al., 1999 [21]	49/M	TP	S+RT		Alive/3 months
	40/M	Т	S+RT		Alive?
Bucciero et al., 1999 [24]	65/M	Thalamic	S+RT	22 months	Died
Abdullah et al., 2003 [26]			?	?	?
Zhuang et al. [25]	53/F	F + F	S + RT + CT		Alive/24 months
Lubansu et al. [22]	7/F	Т	S+CT	4 weeks	Alive/26 months
Gelpi et al. [27]	43/F	0	S+RT	3 years	Alive/7 months
Chang et al. [3]	4/F	Cerebellar	S	12 years	Alive
Marton et al. [Present article]	40/F	Т	S	2 years/3 years	Died

The malignant tumors derived from PXA transformation showed characteristics similar to normal high-grade tumors, with greater mitosis and necrosis, with expression of GFAP, S-100 and p53 (++). The Ki67 index was 15% and 8% in the two glioblastomas and 10% in the anaplastic astrocytoma, respectively. It is interesting at this point to focus on these tumors: one PXA evolved in 14 years and one anaplastic PXA evolved in 2 years, confirming data in the literature. The case of PXA that degenerated in 1 year was analyzed several times in an attempt to identify a single distinguishing element that could explain this strange behaviour. The only distinct factors we found were the presence of glomeruloid vessels and an infiltrative aspect.

## 3.3. Treatment

Surgical excision seems to be the therapy of choice for PXA, since the survival rate in patients with complete resection is 85% at 5 years and 70% at 10 years [37]. In any event, PXA do not behave like other low-grade glial tumors (pilocystic astrocytoma and subependymal giant cell astrocytoma), as the recurrence rate after total removal is around

Table 3

Table 5	
Literature PXA with	malignant transformation

Reference, year	Age/Sex	Location	Interval recurrence	Histologic Progression	Total Survival
Weldon-Line et al. [5]	32/M	Т		MG	21 months
Gaskill et al. [6]	2/F	Т	3 months	GBM	5 months
Kepes et al. [7]	16/F	Р	7 years	MG	7 years
	16/F	0	15 years	MG	15 years
	7/F	TP	7 months	MG	7 months
Allegranza et al. [8]	13/F	FTP	8, 9, 11 years	AnPXA>GBM	??
Macaulay et al. [9]	7/M	FP	4 years	GBM	Alive/6 years
Van Roost et al. [10]	15/F	Т	9 months	AnPXA	Alive/17 months
Bayindir et al. [11]	9/F	Т	7, 17 months spinal 12 months	AnPXA>AnPXA	18 months
Tonn et al. [12]	3?	TPO	-	AnPXA>GBM	5 years
	19/F	ТО	2, 4 years	GBM>GBM	Alive/5.5 years
Charbel [13]	9F	TP	8 months	GBM	Alive/10 months
Leonard et al. [14]	11/F	TP	7 months	AnPXA	11 months
Prayson and Morris [15]	17/F	Т	18 years	AnPXA	??
	8/F	PO	1 month	AnPXA	Alive/7 months
De Tella et al. [16]	26/F	FT	5 months	AnPXA	??
Klein et al. [30]	18	Hypothalamus	1 year/8 years/11, 5 years	MG	12 years
	14	TP	1 month	MG	9 months
Tan et al. [31]	21/F	Р	3 years	AnPXA	Alive/6 months
Saikali et al. [29]	30/F	O+cerebellar	6 months/1 year/10 months	An Oligo	3 years
Nakajima et al. [28]	31/F	Т	13 months	GBM	Alive/36 months
	56/F	Т	1 year	GBM	30 months
Marton et al. [Present article]	8/F	Т	14 years	AnPXA	14 years

F=frontal, P=parietal, O=occipital, T=temporal, AnPXA=anaplastic PXA, An Oligo=anaplastic oligoastrocytoma, MG=malignant glioma, GBM=glioblastoma.

15–20%, with a mean delay of 6 years after total excision [22]. Surgery is also the therapy of choice in recurrences without malignant transformation. Radiotherapy and chemotherapy do not seem to have a significant role. Recurrences with malignant transformation (10-15%) of PXA) must be treated as primitive malignant gliomas.

# 3.4. Prognostic factors

Immunocytochemical analysis of a representative group of pleomorphic xanthoastrocytomas with malignant transformations has not previously been reported in the literature.

All analyzed cases of anaplastic features and malignancy are sporadically reported [3,5–33]. Analysis of neuronal and glial markers is performed on heterogeneous groups of "benign" and "malignant" xanthoastrocytomas (considering "malignant" to be the ones recurring with malignant transformation). In this heterogeneous population, neuronal markers are generally described as being positive, even focally in individual tumor cells.

No analysis is currently available on a significant number of "malignant" xanthoastrocytomas at first presentation or on the differential immunostaining of a population of benign xanthoastrocytomas or xanthoastrocytomas recurring with malignant transformation.

Immunohistochemically, there was no difference between the malignant transformations of PXA observed by us (complete lack of neuronal markers, p53 positivity and moderately high Ki67) and PXA without malignant transformation, suggesting that immunohistochemistry is unable to identify a subgroup of PXA that may evolve into a high-grade glioma.

### 4. Conclusions

PXA is classified as a low-grade astrocytic tumor (WHO II), but recent studies have demonstrated the presence of both neuronal and glial markers in the tumor cells, suggesting that they derive from multipotential precursor cells. The tumor is generally associated with long survival after complete surgical resection and has a favourable prognosis. The potential malignancy of pleomorphic xanthoastrocytomas must be considered, and the prognosis in these cases is the same as primary anaplastic astrocytomas and glioblastomas.

Analysis of the glioneuronal markers, of p53 and of the Ki67 labelling index in a heterogeneous group of xanthoastrocytomas, is not a discriminating factor by which to identify a subgroup of xanthoastrocytomas, for which close long-term clinical and radiological follow-up is mandatory.

## References

 Kepes JJ, Rubinstein LJ, Eng LF. Pleomorphic xanthoastrocytoma: a distinctive meningocerebral glioma of young subjects with relatively favourable prognosis. A study of 12 cases. Cancer 1979;44:1839–52.

- [2] Gil-Gouveia R, Cristino N, Farias JP, Trindade A, Ruivo NS, Pimentel J. Pleomorphic xanthoastrocytoma of the cerebellum: illustrated review. Acta Neurochir (Wien) 2004;146(11):1241–4.
- [3] Chang HT, Latorre JGS, Hohn S, Dubowy R, Shelper RL. Pediatric cerebellar pleomorphic xanthoastrocytoma with anaplastic features: a case of long-term survival after multimodality therapy. Childs Nerv Syst 2006;22:609–13.
- [4] Giannini C, Scheithauer BW, Lopes MB, Hirose T, Kros JM, VandenBerg SR. Immunophenotype of pleomorphic xanthoastrocytoma. Am J Surg Pathol 2002;26(4):479–85.
- [5] Weldon-Line CM, Victor TA, Groothius DR, Vick NA. Pleomorphic xanthoastrocytoma. Ultrastructural and immunohistochemical study of a case with a rapidly fatal outcome following surgery. Cancer 1983;52:2055–63.
- [6] Gaskill SJ, Marlin AE, Saldivar V. Glioblastoma multiforme masquerading as a pleomorphic xanthoastrocytoma. Childs Nerv Syst 1988;4:237–40.
- [7] Kepes JJ, Rubenstein LJ, Ansbacher L, Schreiber DJ. Histopathological features of recurrent pleomorphic xanthoastrocytoma: further corroboration of the glial nature of this neoplasm: a study of three cases. Acta Nauropathol (Berl) 1989;78:585–93.
- [8] Allegranza A, Ferraresi S, Bruzzone M, Giombini S. Cerebromeningeal pleomorphic xanthoastrocytoma. Report on four cases: clinical, radiological and pathologic features (including a case with malignant evolution). Neurosurg Rev 1991;14:43–9.
- [9] Macaulay RJB, Jay V, Hoffman HJ, Becker LE. Increased mitotic activity as a negative prognostic indicator in pleomorphic xanthoastrocytoma. Case Report. J Neurosurg 1993;79:761–8.
- [10] Van Roost D, Kristof R, Zentner J, Wolf HK, Schramm J. Clinical, radiological and therapeutic features of pleomorphic xanthoastrocytoma: report of three patients and review of the literature. J Neurol Neurosurg Psychiatry 1996;60:690–2.
- [11] Bayindir C, Balak N, Karasu A, Kasaroglu D. Anaplastic pleomorphic xanthoastrocytoma. Childs Nerv Syst 1997;13(1):50–6.
- [12] Tonn JC, Paulus W, Warmuth-Metz M, Schachemnayr W, Sorensen N, Roosen K. Pleomorphic xanthoastrocytoma: report of six cases with special considerations of diagnostic and therapeutic pitfalls. Surg Neurol 1997;47:162–9.
- [13] Charbel FT. Pleomorphic xanthoastrocytoma with malignant progression. Surg Neurol 1998;50:385–6.
- [14] Leonard N, Alcutt DA, Farrell MA. Fatal pleomorphic xanthoastrocytoma with meningeal gliomatosis. Histopathology 1998;32: 375–8.
- [15] Prayson RA, Morris III HH. Anaplastic pleomorphic xanthoastrocytoma. Arch Pathol Lab Med 1998;122(12):1082–6.
- [16] deTella Jr OI, Herculano MA, Prandini MN, Stavale JN, Aguiar PH. Malignant transformation of pleomorphic xanthoastrocytoma: case report. Arq Neuro-Psiquiatr 2003;61(1):104–6.
- [17] Jones MC, Drut R, Raglia G. Pleomorphic xanthoastrocytoma: a report of two cases. Pediatr Pathol 1983;1:459–67.
- [18] Goldring S, Rich KM, Picker S. Experience with gliomas in patients presenting with a chronic seizure disorder. Clin Neurosurg 1985;33: 15–42.
- [19] Grant JW, Ghallagher PJ. Pleomorphic xanthoastrocytoma. Immunohistochemical methods for differentiation from fibrous histiocytomas with similar morphology. Am J Surg Pathol 1986;10:336–41.
- [20] Perry A, Giannini C, Scheithauer BW, Rojiani AM, Yachnis AT, Seo IS, et al. Composite pleomorphic xanthoastrocytoma and ganglioglioma: report of four cases and review of the literature. Am Surg Pathol 1997;21:763–71.
- [21] Chakrabarty A, Mitchell P, Bridges LR, Franks AJ. Malignant transformation in pleomorphic xanthoastrocytoma: a report of two cases. Br J Neurosurg 1999;13(5):516–9.
- [22] Lubansu A, Rorive S, David P, Sariban E, Seligmann R, Brotchi J, et al. Cerebral anaplastic pleomorphic xanthoastrocytoma with meningeal dissemination at first presentation. Childs Nerv Syst 2004;20 (2):119–22.

- [23] Iwaki T, Fukui M, Kondo A, Matsushima T, Takeshita I. Epithelial properties of pleomorphic xanthoastrocytoma determined in ultrastructural and immunohistochemical studies. Acta Neuropathol (Berl) 1987;74:142–50.
- [24] Bucciero A, De Caro MI, Tedeschi E, De Stefano V, Bianco M, Soricelli A, et al. Atypical pleomorphic xanthoastrocytoma. J Neurosurg Sci 1998;42(3):153–7.
- [25] Zhuang Z, Lee YS, Zeng W, Furuta M, Valyi-Nagy T, Johnson MD, et al. Molecular genetic and proteomic analysis of synchronous malignant gliomas. Neurology 2004;62(12):2316–9.
- [26] Adbullah JM, Zainuddin N, Sulong S, Jaafar H, Isa MN. Molecular genetic analysis of phosphatase and tensin homolog and p16 tumor suppressor genes in patients with malignant glioma. Neurosurg Focus 2003;15:14(4):e6.
- [27] Gelpi E, Popovic M, Presseuer M, Budka H, Hainfellner J. Pleomorphic xanthoastrocytoma with anaplastic features presenting without GFAP immunoreactivity: implications for differential diagnosis. Neuropathology 2005;25(3):241–6.
- [28] Nakajima T, Kumabe T, Shamoto H, Watanabe M, Suzuki H, Tominaga T. Malignant transformation of pleomorphic xanthoastrocytoma. Acta Neurochirur (Wien) 2006;148(1):67–71.
- [29] Saikali S, Le Strat A, Heckly A, Stock N, Scarabin JM, Hamlat A. Multicentric pleomorphic xanthoastrocytoma in a patient with neurofibromatosis type 1. Case report and review of the literature. J Neurosurg 2005;102(2):376–81.
- [30] Klein O, Grignon Y, Pinelli C, Civit T, Auque J, Marchal JC. Pleomorphic xanthoastrocytoma. A review of five observations. Neurochirurgie 2004;50(5):515–20.
- [31] Tan TC, Ho LC, Yu CP, Cheung FC. Pleomorphic xanthoastrocytoma: report of two cases and review of the prognostic factors. J Clin Neurosci 2004;11(2):203–7.
- [32] Dickerman RD. Malignant transformation of a pleomorphic xanthoastrocytoma. Acta Neurochir (Wien) 2006;148(1):98.
- [33] Dickerman RD, Anderson A, Morgan J, Cohen AJ. Diffuse malignant transformation of pleomorphic xanthoastrocytoma 21 years later: a matter of time? Acta Neurochir (Wien) 2006;148(1):95–7.
- [34] Powell SZ, Yachnis AT, Rorke LB, Rojiani AM, ASkin TA. Divergent differentiation in pleomorphic xanthoastrocytoma. Evidence for a neuronal element and a possible relationship to ganglion cell tumours. Am J Surg Pathol 1996;20(1):80–5.
- [35] Gomez JG, Garcia JH, Colon LE. A variant of cerebral glioma called pleomorphic xanthoastrocytoma: case report. Neurosurgery 1985;16 (5):703–6.
- [36] Lach B, Duggal N, DaSilva VF, Benoit BG. Association of pleomorphic xanthoastrocytoma with cortical dysplasia and neuronal tumours. A report of three cases. Cancer 1996;78(12):2551–63.
- [37] Giannini C, Scheithauer BW, Burger PC, Brat DJ, Wollan PC, Lach B, et al. Pleomorphic xanthoastrocytoma. What do we really know about it? Cancer 1999;85:2033–45.

- [38] Tekkok IH, Sav A. Anaplastic pleomorphic xanthoastrocytomas. Review of the literature with references to malignant potential. Pediatr Neurosurg 2004;40(4):171–181.
- [39] Reyaz N, Tayyab M, Khan SA, Siddique T. Correlation of glial fibrillary acid protein (GFAP) with grading of the neuroglial tumours. J Coll Phys Surg Pak 2005;15(8):472–5.
- [40] Schulz R, Horstmann S, Jokeit H, Woermann FG, Ebner A. Epilepsy surgery in professional musicians: subjective and objective reports of three cases. Epilepsy Behav 2005;7(3):552–8.
- [41] Hall WA, Liu H, Truwit CL. Functional magnetic resonance imagingguided resection of low-grade gliomas. Surg Neurol 2005;64(1):20–7.
- [42] Kilickesmez O, Sanal HT, Haholu A, Kocamaz E. Coexistence of pleomorphic xanthoastrocytoma with Sturge–Weber Syndrome: MRI features. Pediatr Radiol 2005;35(9):910–3.
- [43] Brandt C, Brechtelsbauer D, Bien CG, Reiners K. Out-of-body experience as possible seizure symptom in a patient with a right parietal lesion. Nervenarzt 2005;76(10):1259–62.
- [44] Yoshida D, Kogiku M, Noha M, Takahashi H, Teramoto A. A case of pleomorphic xanthoastrocytoma presenting with massive tumoral hemorrhage. J Neuroncol 2005;71(2):169–71.
- [45] Krossnes BK, Mella O, Wester K, Mork SJ. Pigmented astrocytoma with suprasellar location: case report and literature review. Acta Neuropathol (Berl) 2004;108(5):461–6.
- [46] Naidich MJ, Walker MT, Gottardi-Littell NR, Han G, Chandler JP. Cerebellum pleomorphic xanthoastrocytoma in a patient with neurofibromatosis type 1. Neuroradiology 2004;46(10):825–9.
- [47] Matsumoto K, Suzuki SO, Fukui M, Iwaki T. Accumulation of MDM2 in pleomorphic xanthoastrocytomas. Pathol Int 2004;54(6):387–91.
- [48] Im SH, Chung CK, Kim SK, Cho BK, Kim MK, Chi JG. Pleomorphic xanthoastrocytoma: a developmental glioneuronal tumour with prominent glioproliferative changes. J Neuroncol 2004;66(1–2): 17–27.
- [49] Passone E, Pizzolitto S, D'Agostini S, Skrap M, Gardiman MP, Nocerino A, et al. Non-anaplastic pleomorphic xanthoastrocytoma with neuroradiological evidences of leptomeningeal dissemination. Childs Nerv Syst 2006;22(6):614–8.
- [50] McNatt SA, Gonzales-Gomez I, Nelson MD, McComb JG. Synchronous multicentric pleomorphic xanthoastrocytoma: case report. Neurosurgery 2005;57(1):E191.
- [51] Martinez-Diaz H, Kleinschmidt-DeMasters BK, Powell SZ, Yachnis AT. Giant cell glioblastoma and pleomorphic xanthoastrocytoma show different immunohistochemical profiles for neuronal antigens and p53 but share reactivity for class III beta-tubulin. Arch Pathol Lab Med 2003;127(9):1187–91.
- [52] Giannini C, Hebrink D, Scheithauer BW, Dei Tos AP, James CD. Analysis of p53 mutation and expression in pleomorphic xanthoastrocytoma. Neurogenetics 2001;3(3):159–62.