



Primary Gaze





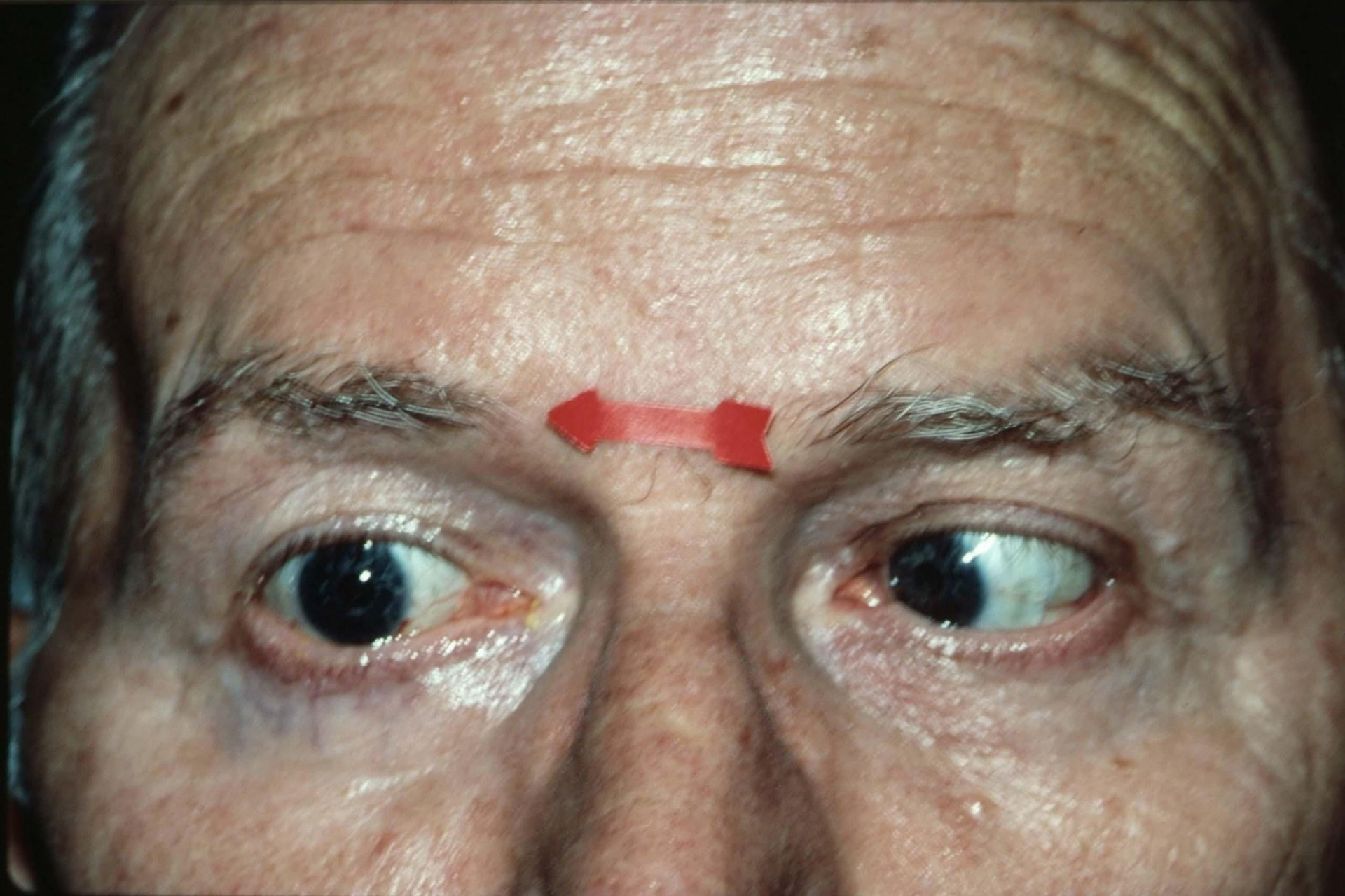

“Look to the Right”



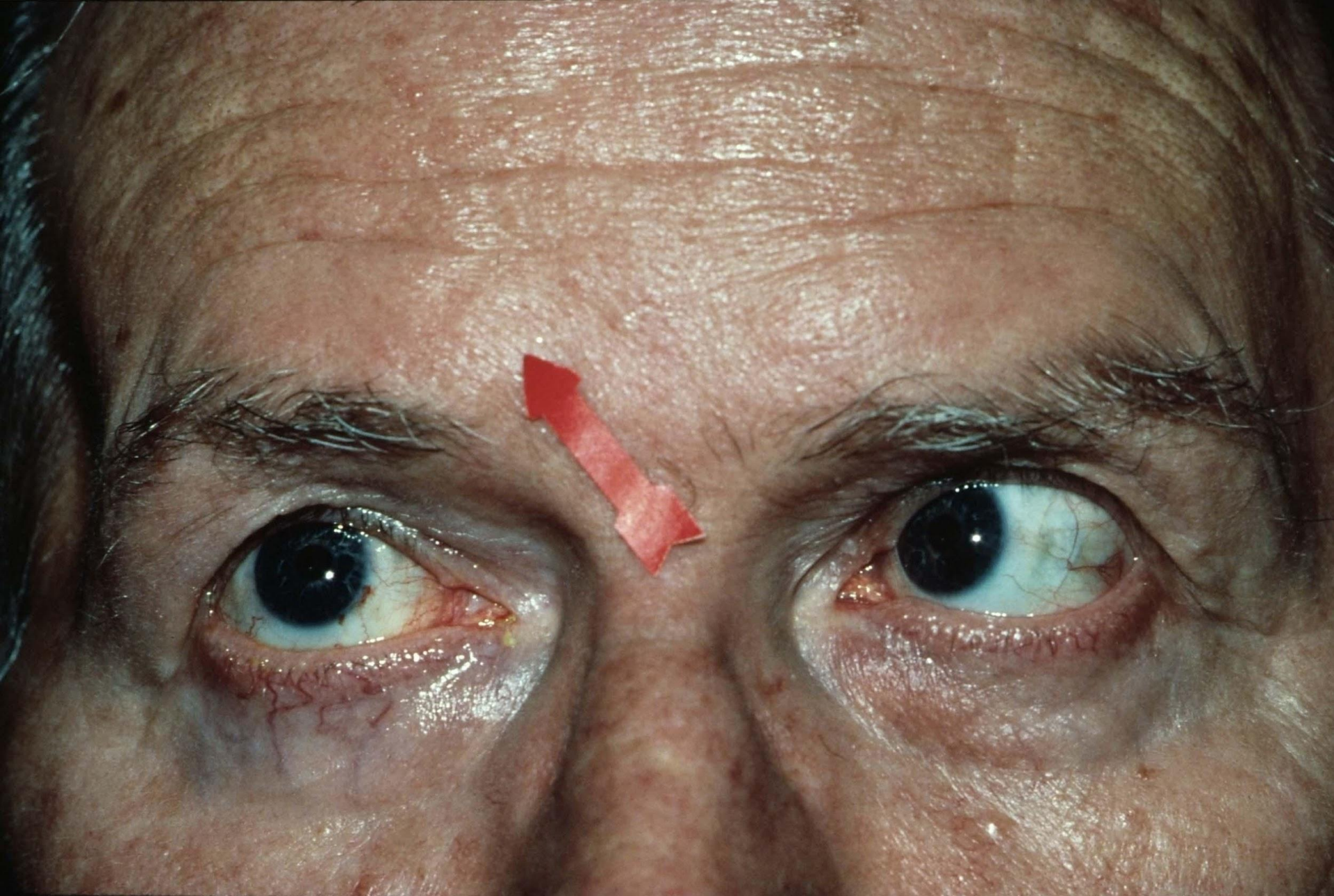

“Look Up and to the Right”

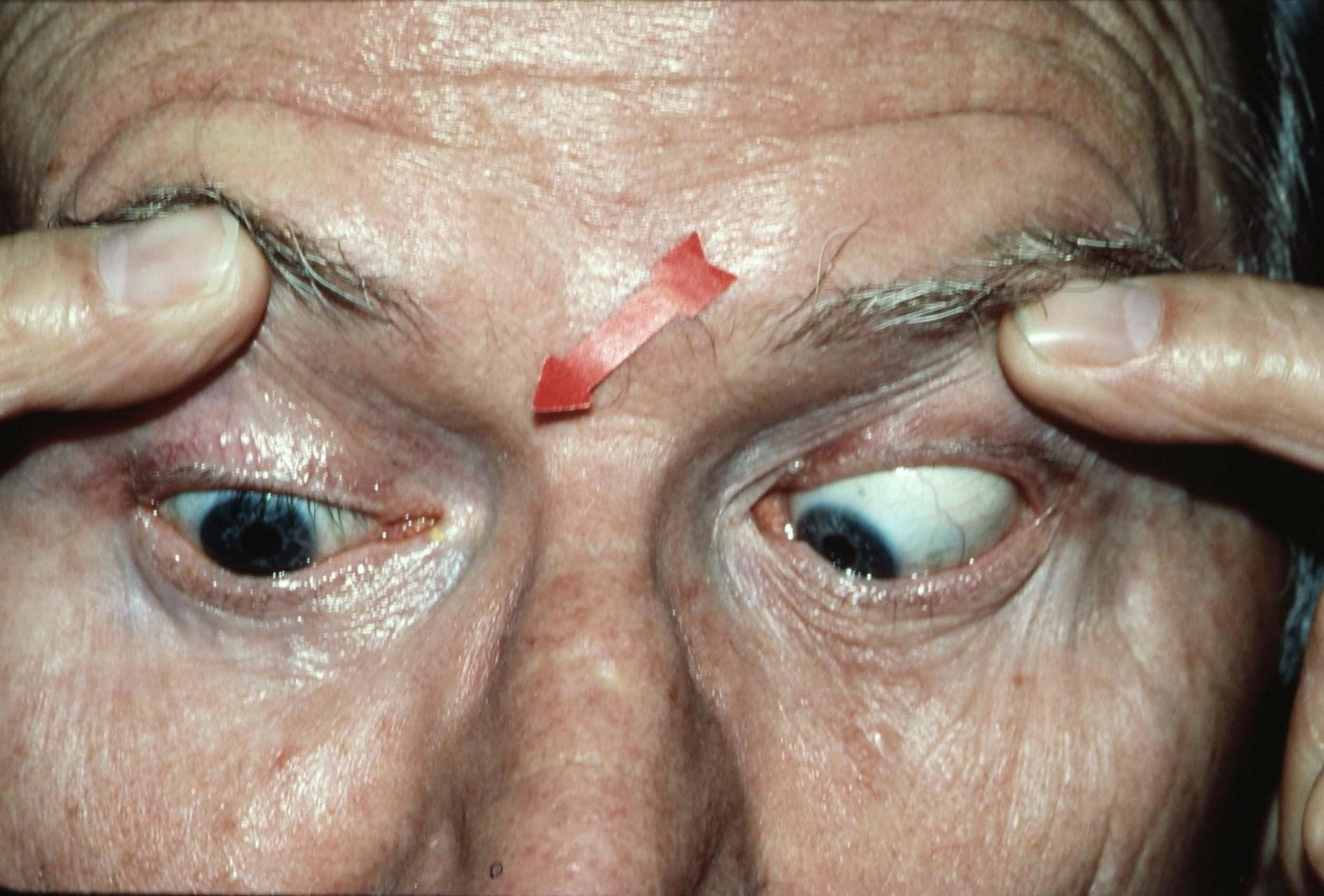

“Look Down and to the Right”



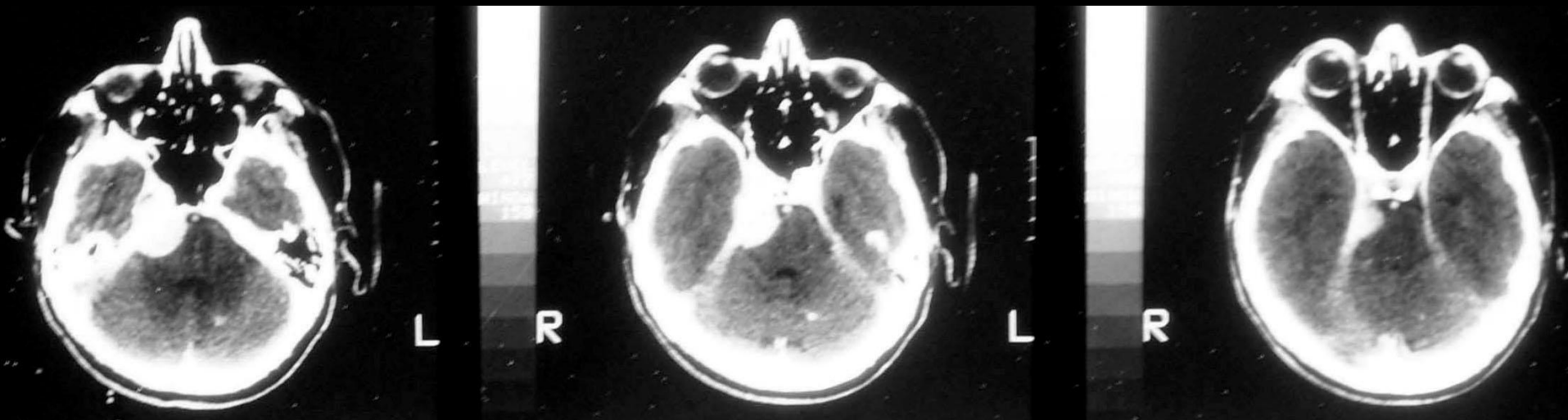

Horizontal CT Scan with Contrast



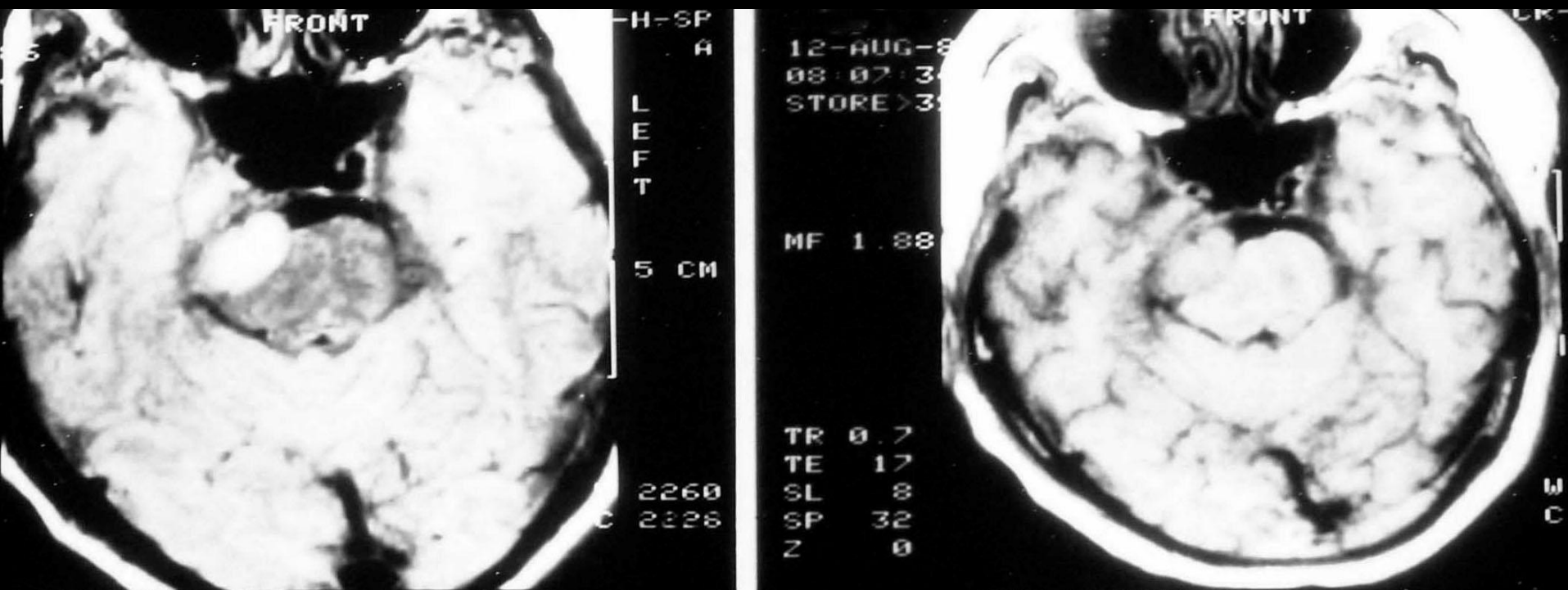

Horizontal T2W [Left] and T1W [Right] MRI Scans





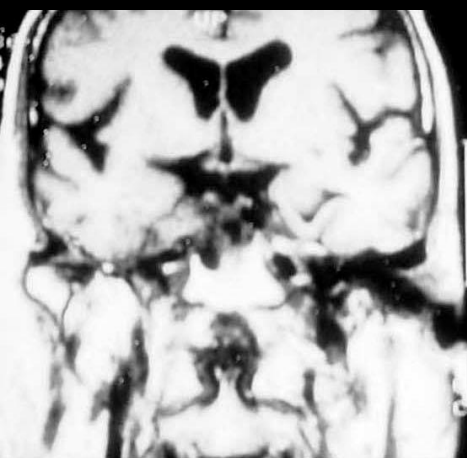

H-SP  
LEFT  
5 CM  
2036  
C 1268

12-AUG-86  
08:16:34  
STORE>45  
MF 1.88  
TR 0.7  
TE 17  
SL 5  
SP 45  
Y 0



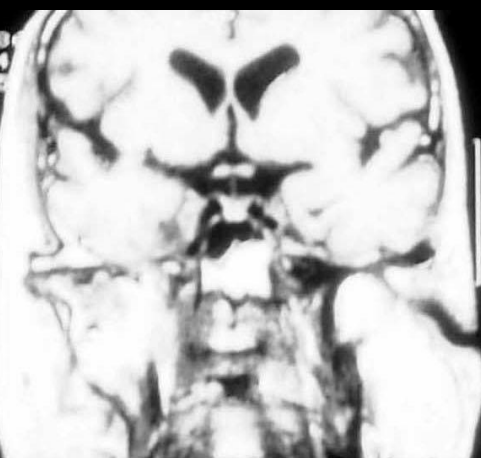

H-SP  
LEFT  
5 CM  
2036  
C 1268

12-AUG-86  
08:16:34  
STORE>51  
MF 1.88  
TR 0.7  
TE 17  
SL 5  
SP 50  
Y 0



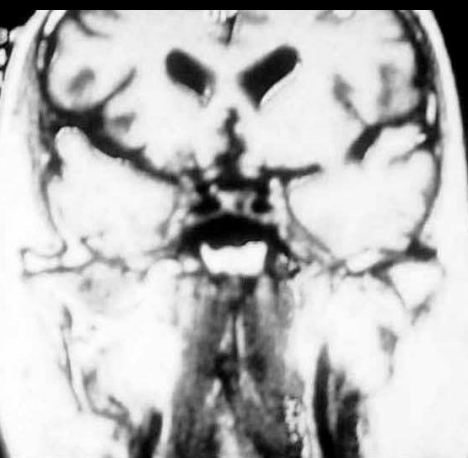

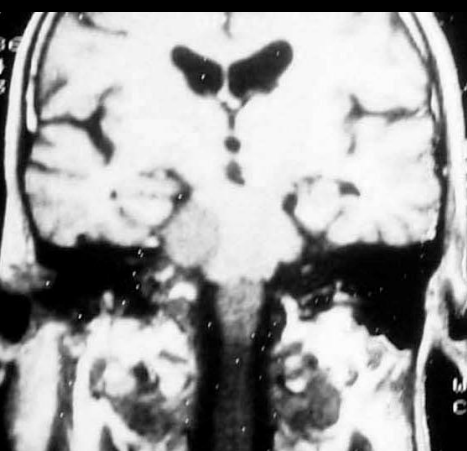

H-SP  
LEFT  
5 CM  
2036  
C 1264

12-AUG-86  
08:16:34  
STORE>49  
MF 1.88  
TR 0.7  
TE 17  
SL 5  
SP 30  
Y 0

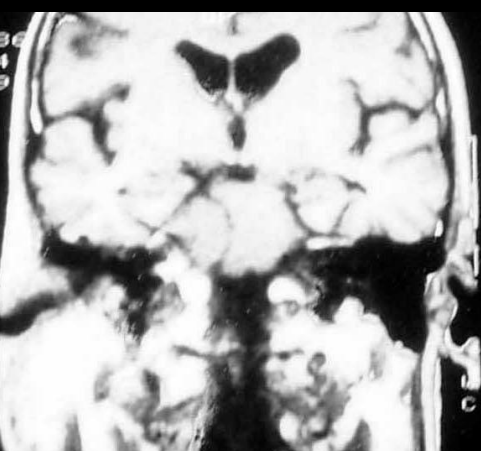

H-SP  
LEFT  
5 CM  
2036  
C 1264

12-AUG-86  
08:16:34  
STORE>44  
MF 1.88  
TR 0.7  
TE 17  
SL 5  
SP 35  
Y 0

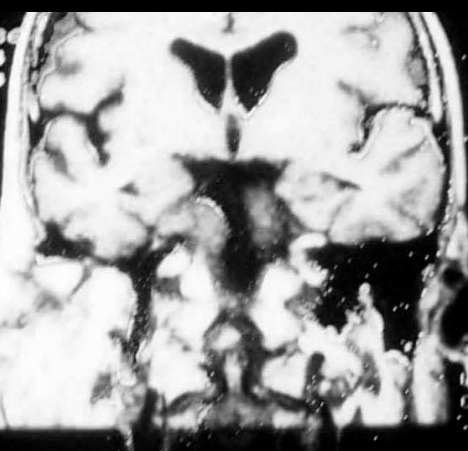

Coronal T1W MRI Scan without Gd



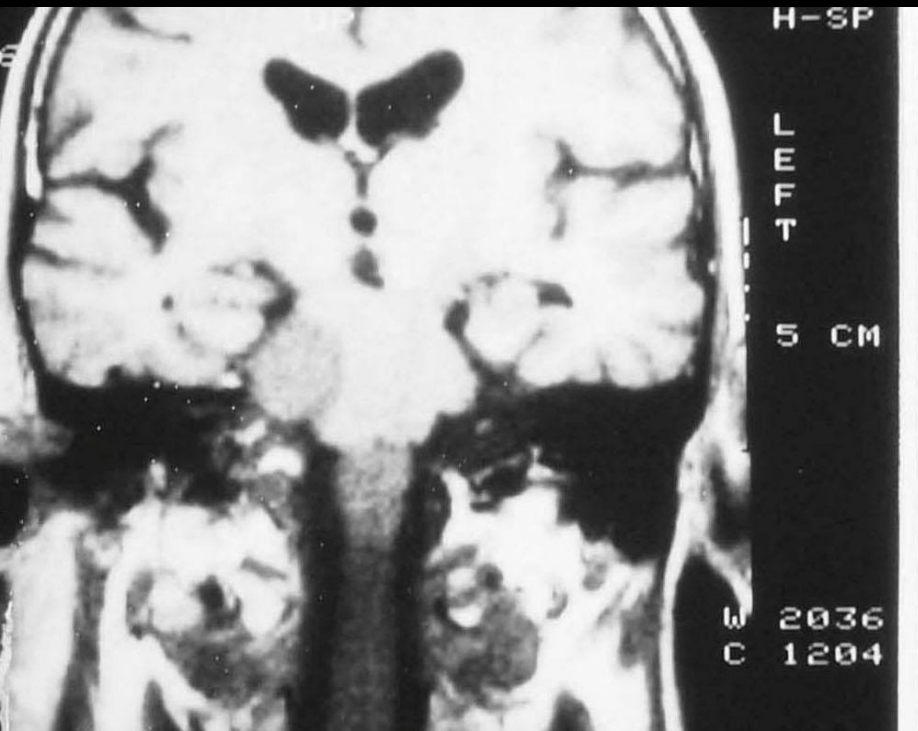

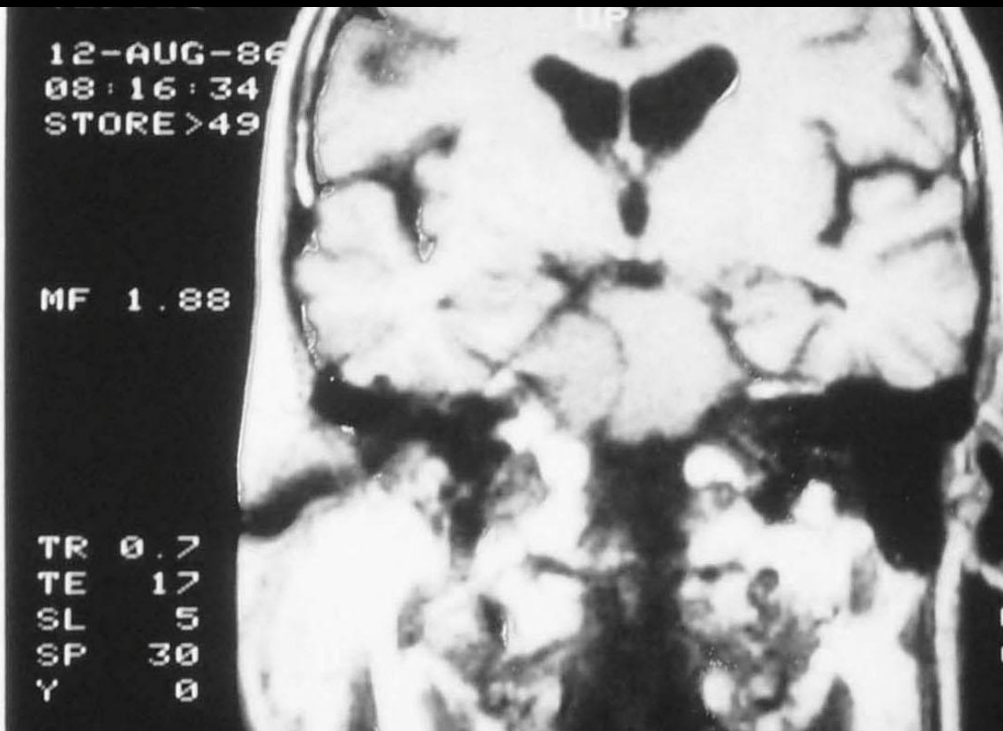

Coronal T1W MRI Scan without Gd



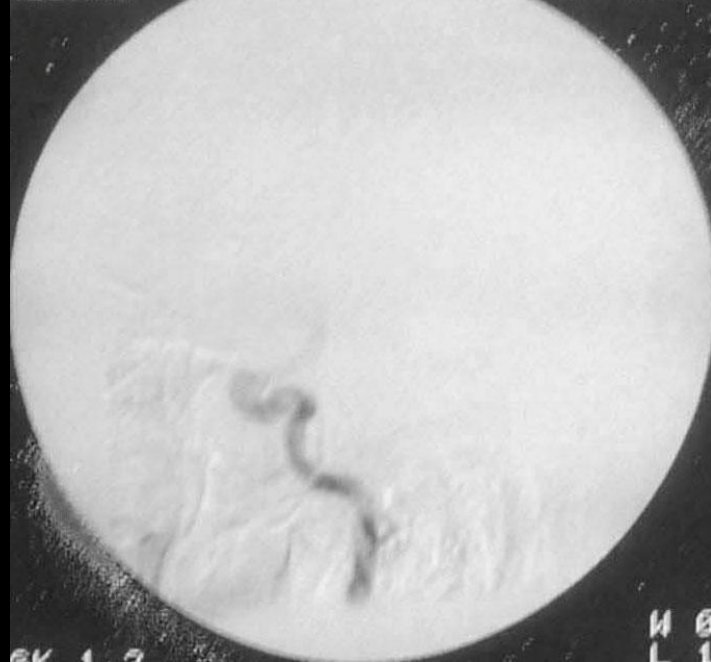

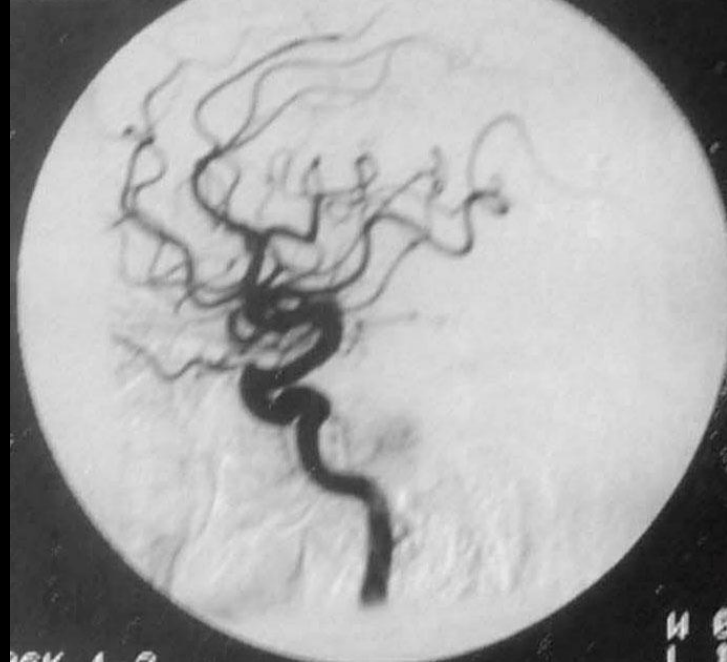

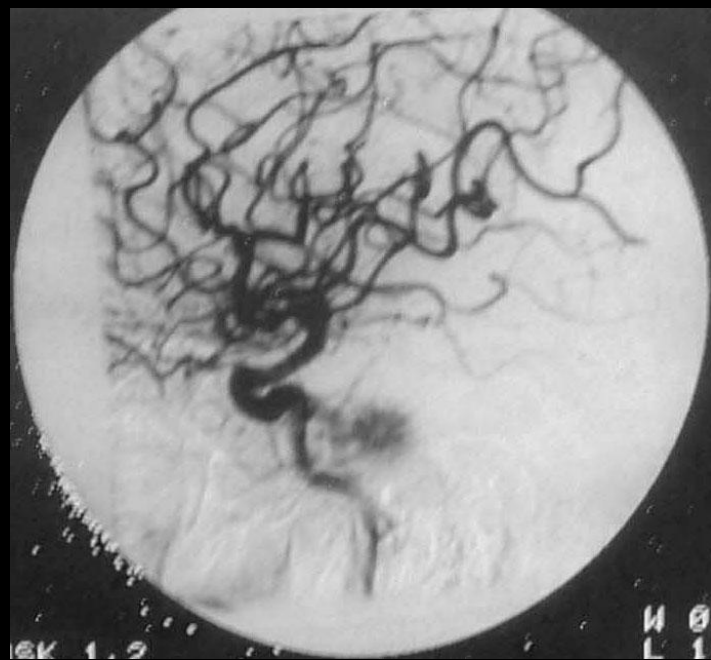

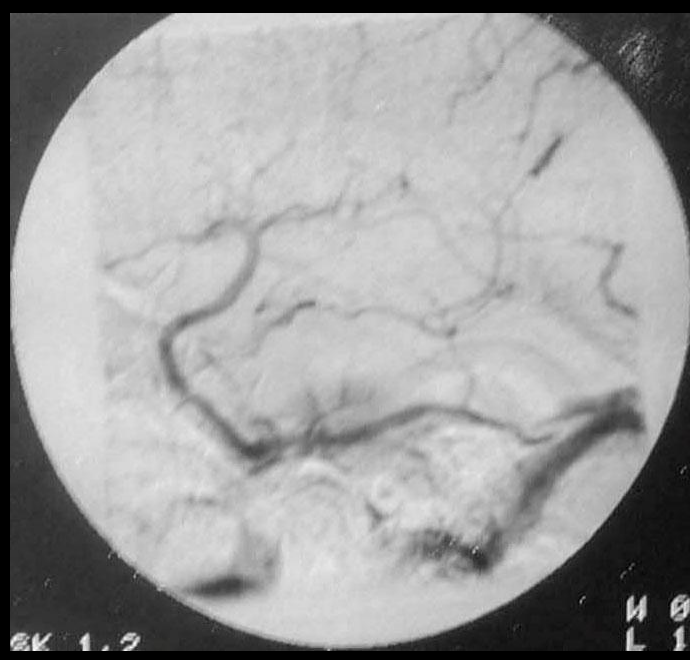

Right ICA Arteriogram (Lateral View)



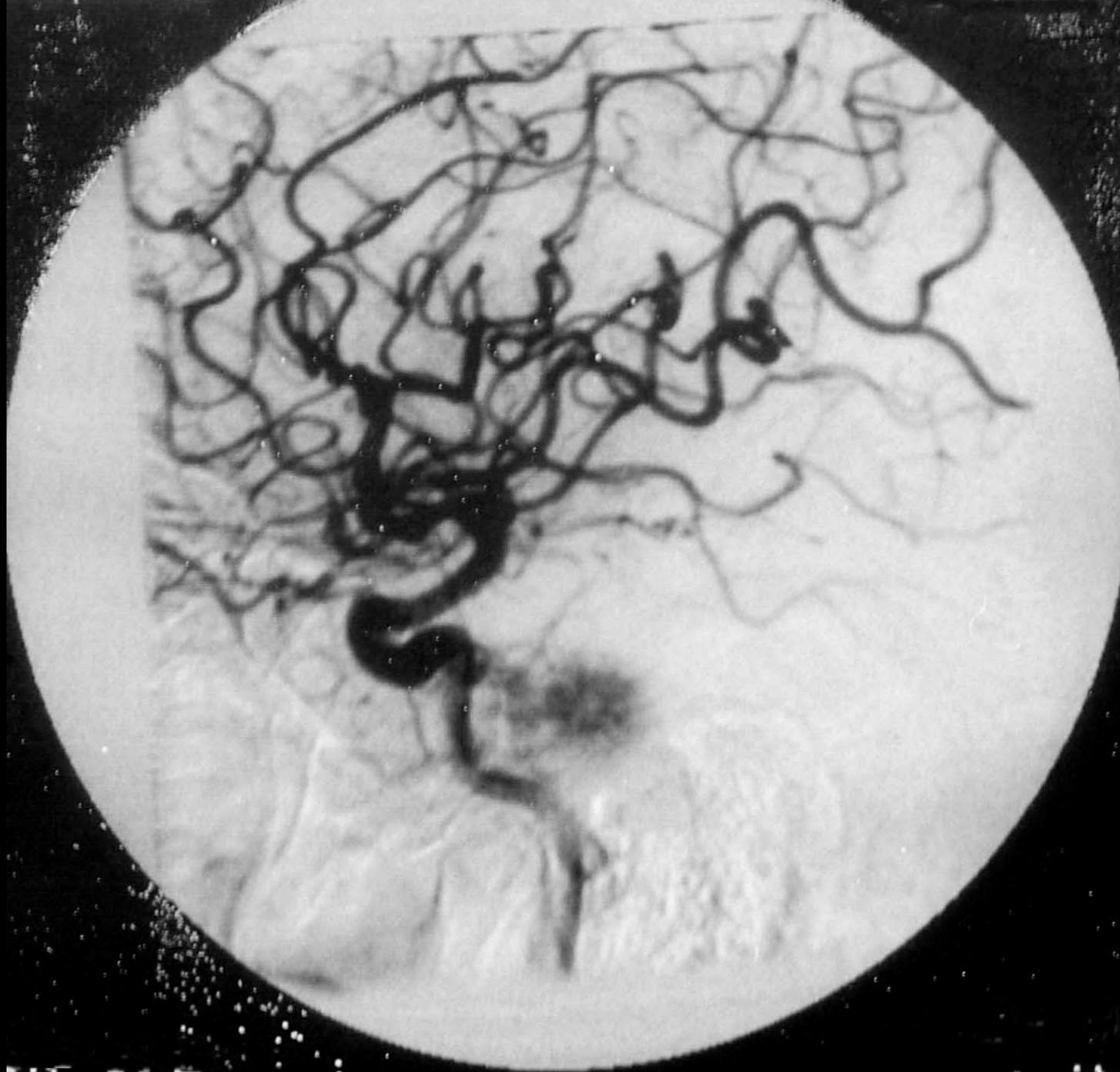

Right ICA Arteriogram (Lateral View)





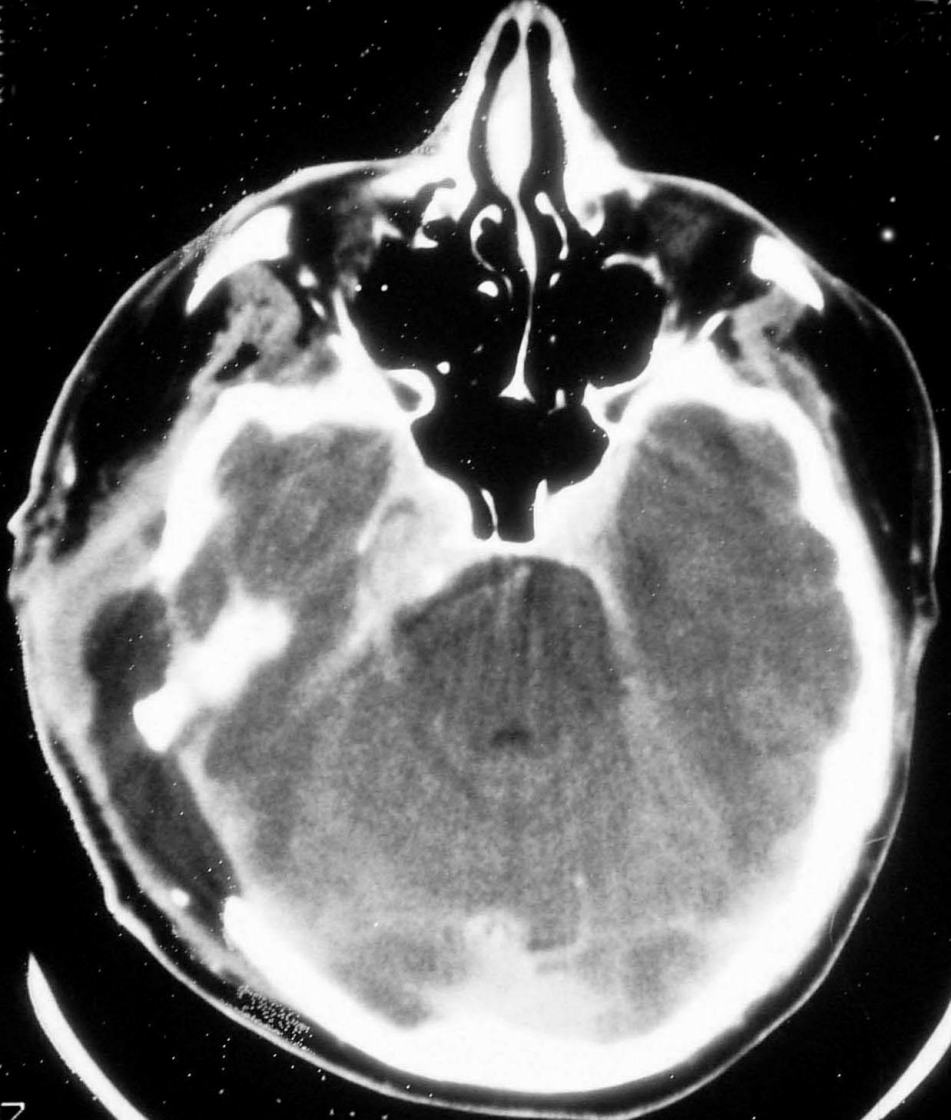

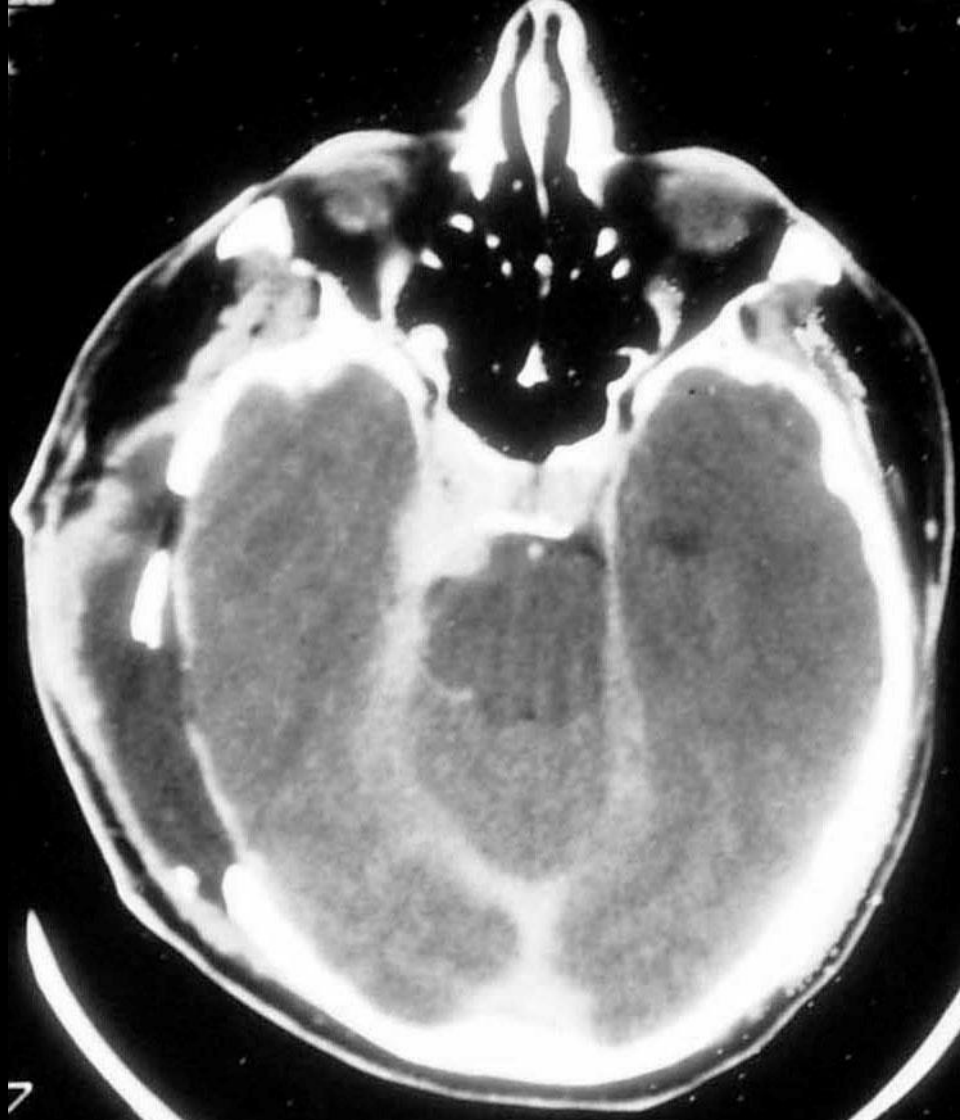

CT Scan with Contrast – Post-resection

