Horizontal CT Scan without Contrast



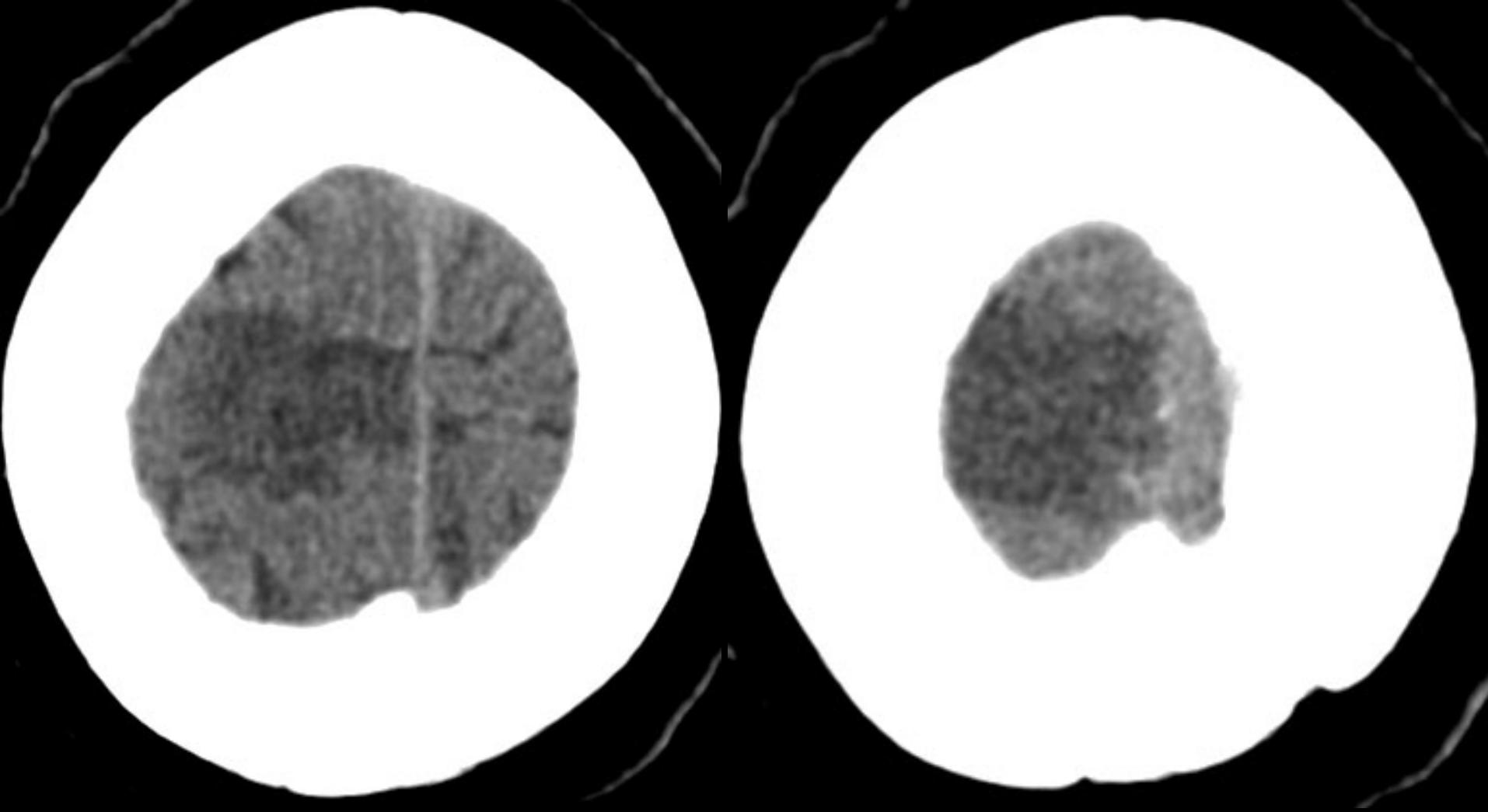

Horizontal CT Scan without Contrast



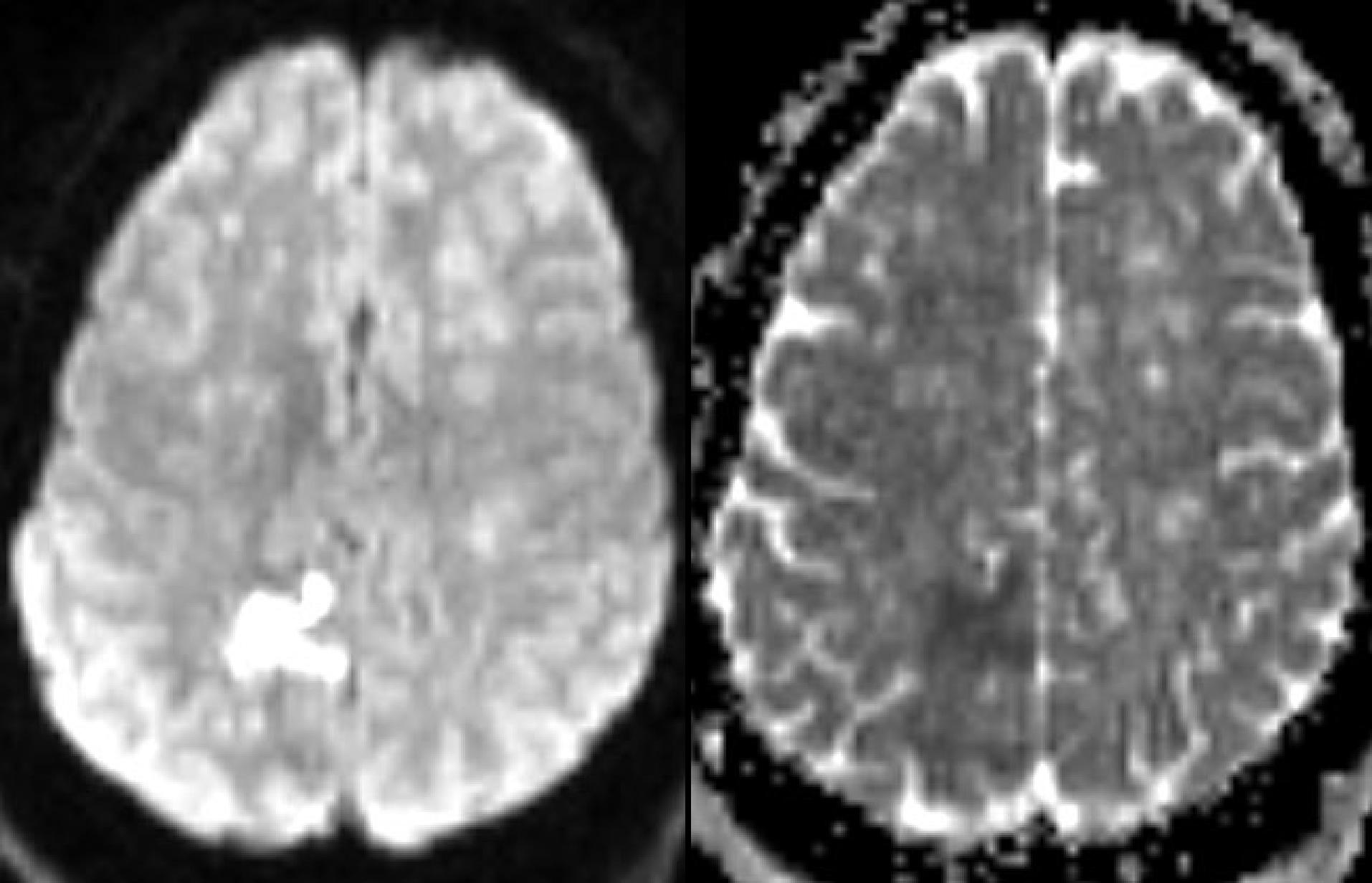

Horizontal DWI [left] & ADC [right] MRI Scan



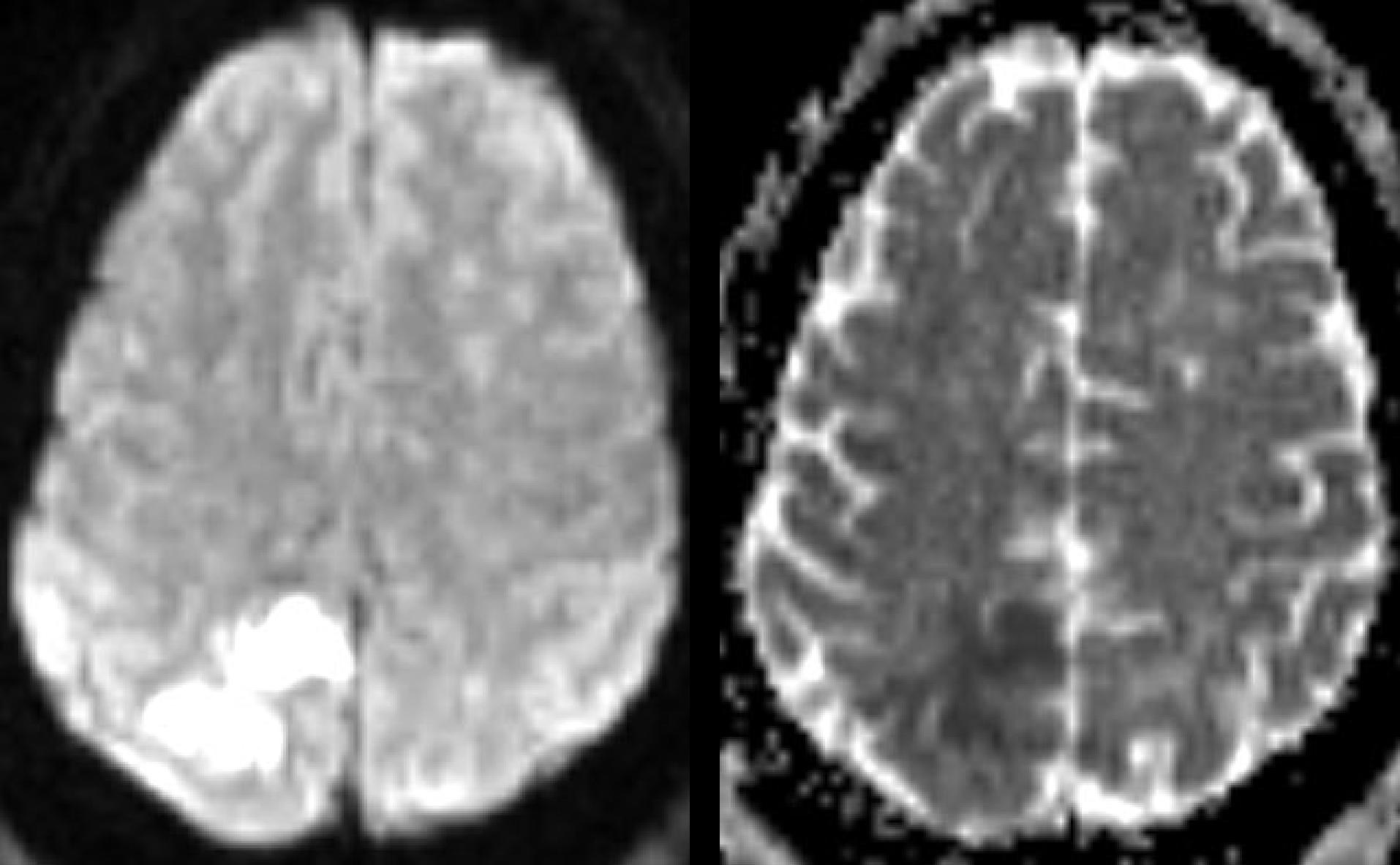

Horizontal DWI [left] & ADC [right] MRI Scan



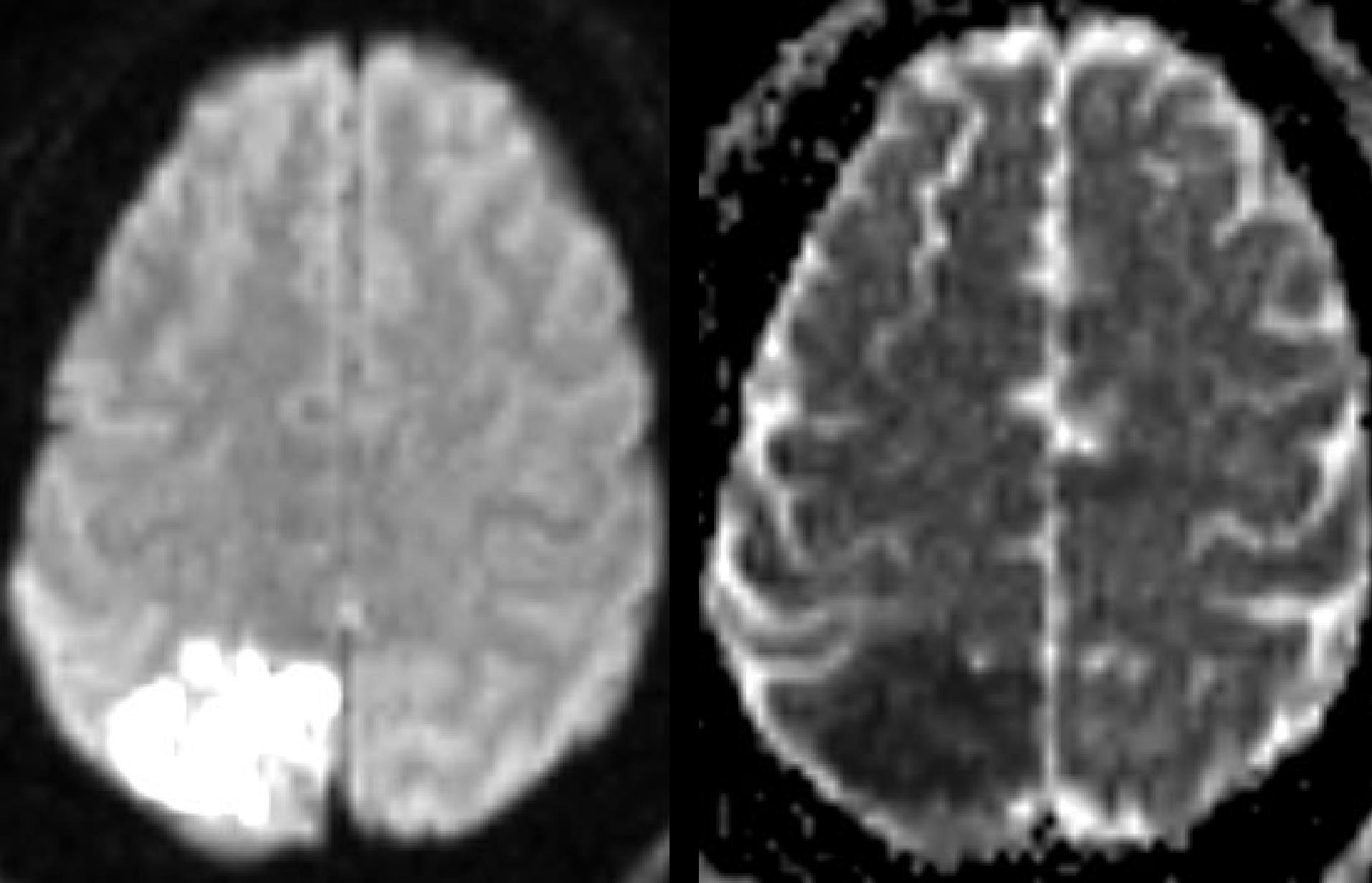

Horizontal DWI [left] & ADC [right] MRI Scan



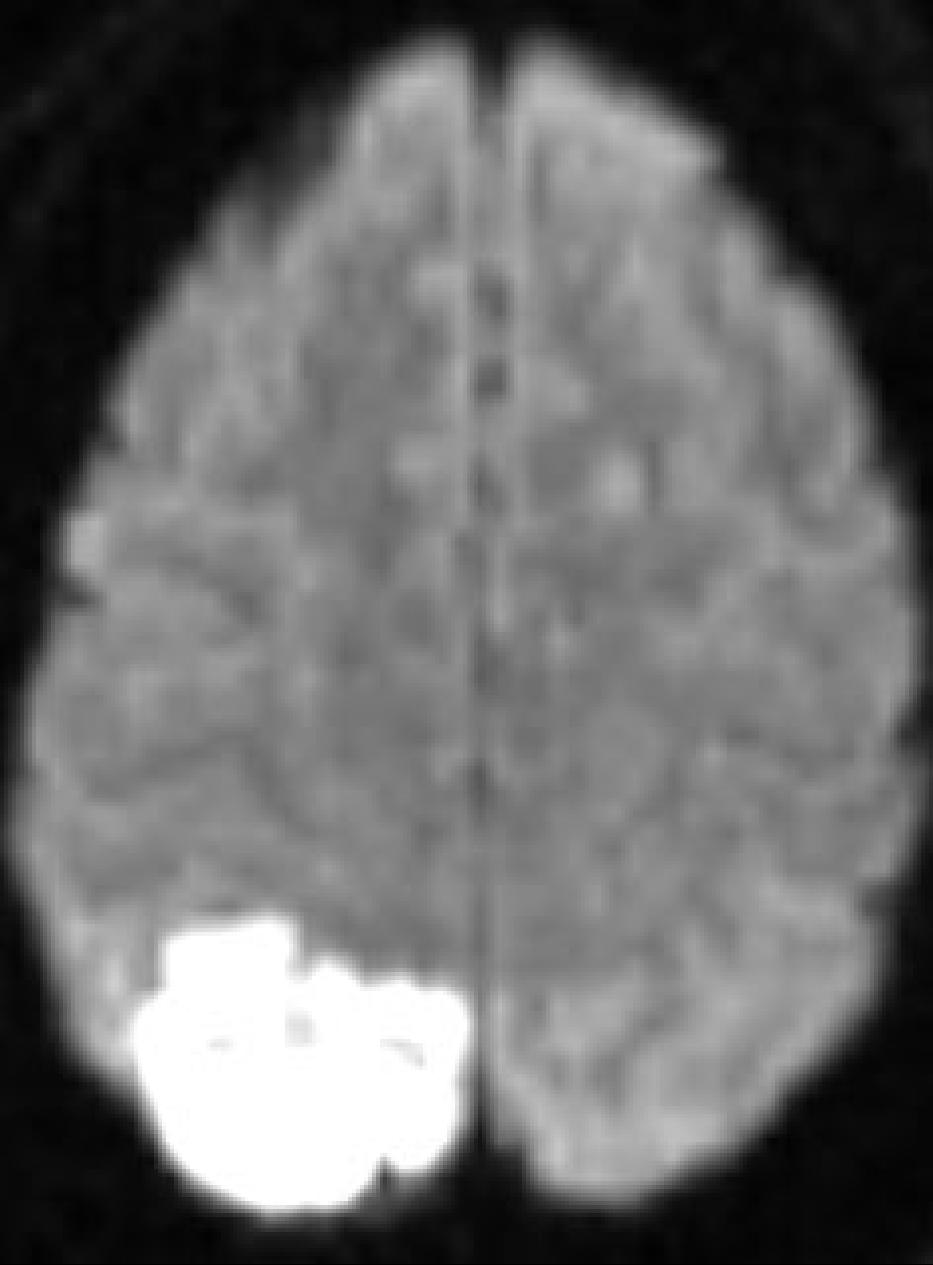

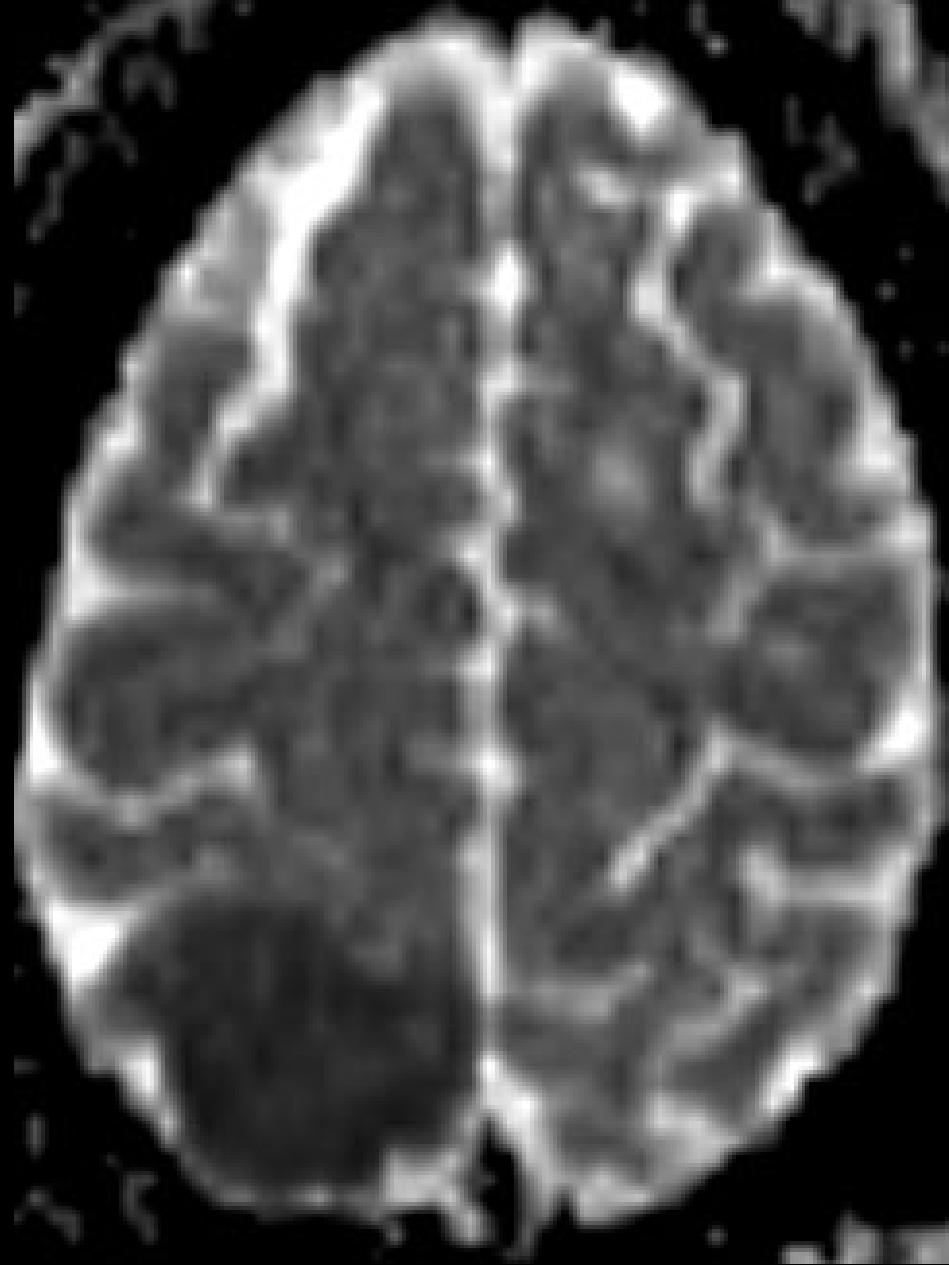

Horizontal DWI [left] & ADC [right] MRI Scan



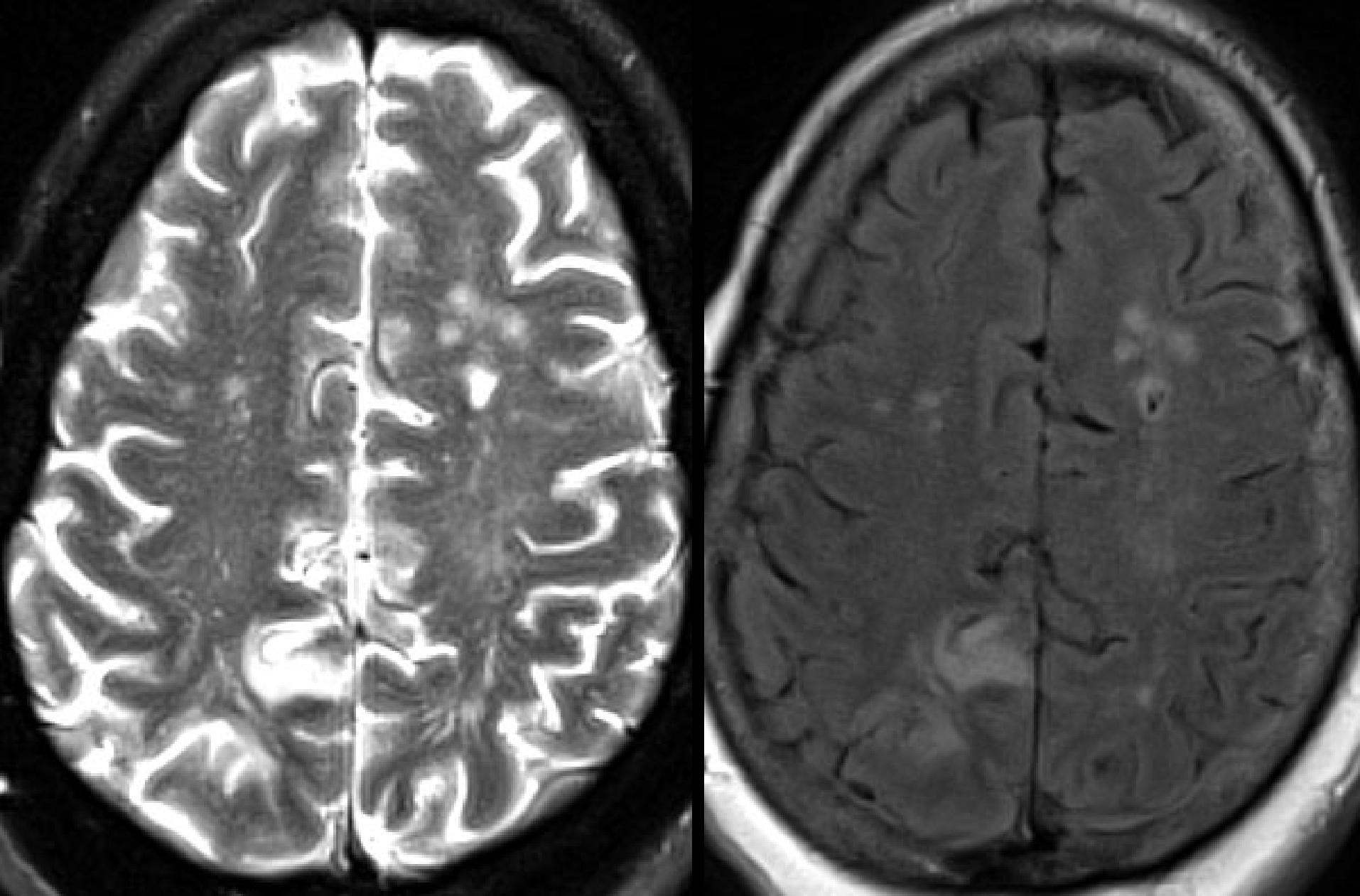

Horizontal T2W [left] & FLAIR [right] MRI Scan



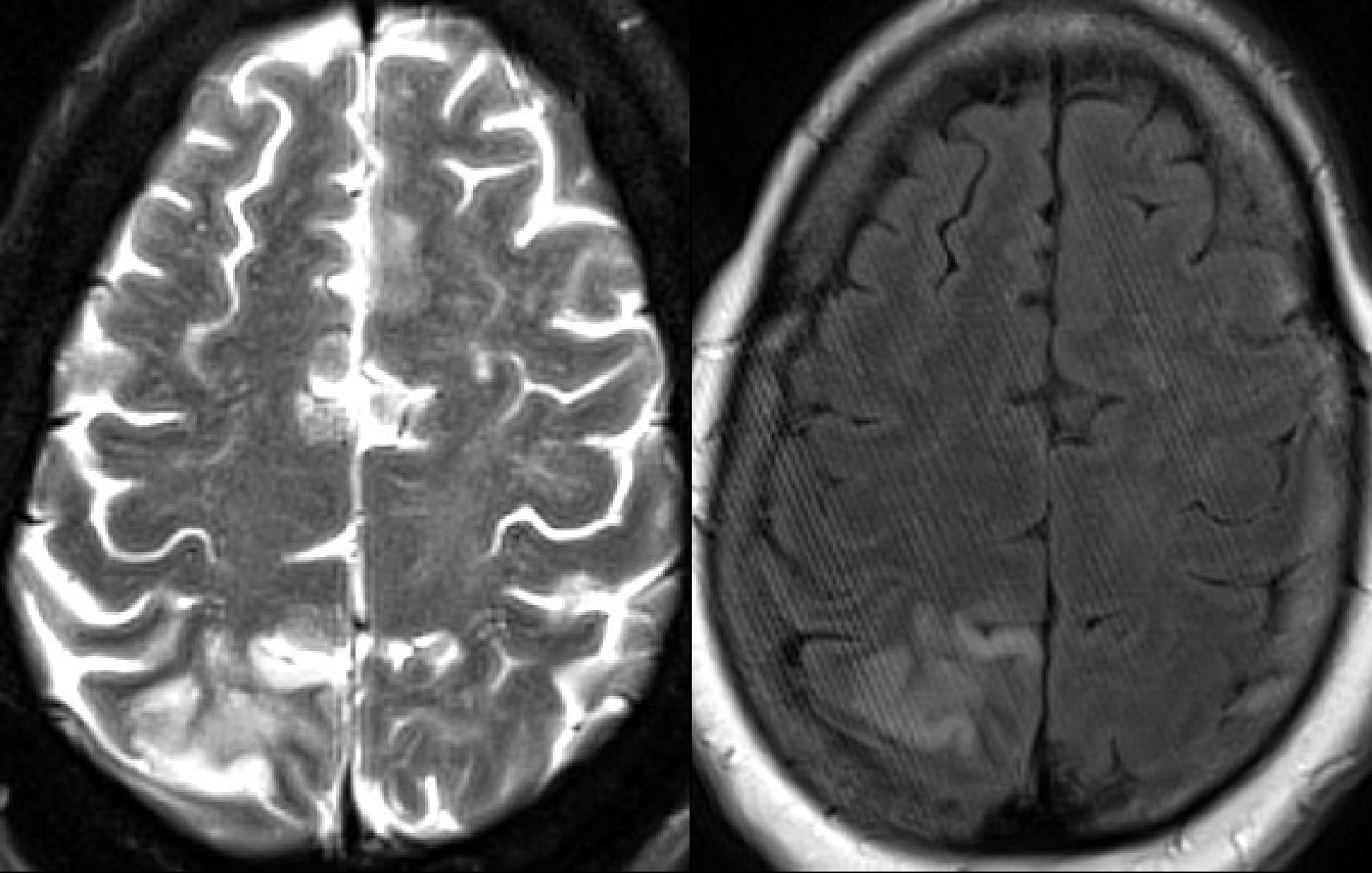

Horizontal T2W [left] & FLAIR [right] MRI Scan



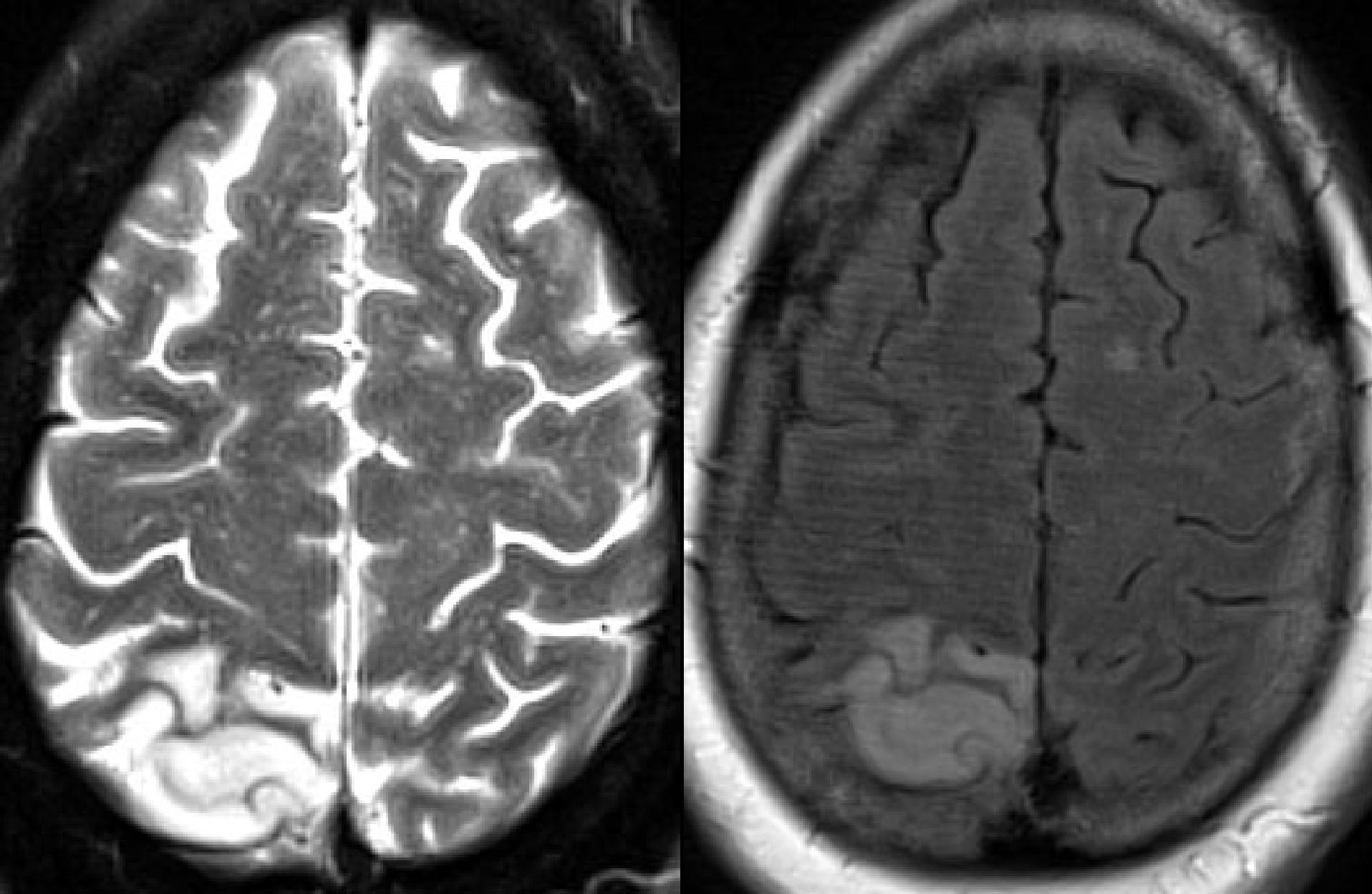

Horizontal T2W [left] & FLAIR [right] MRI Scan



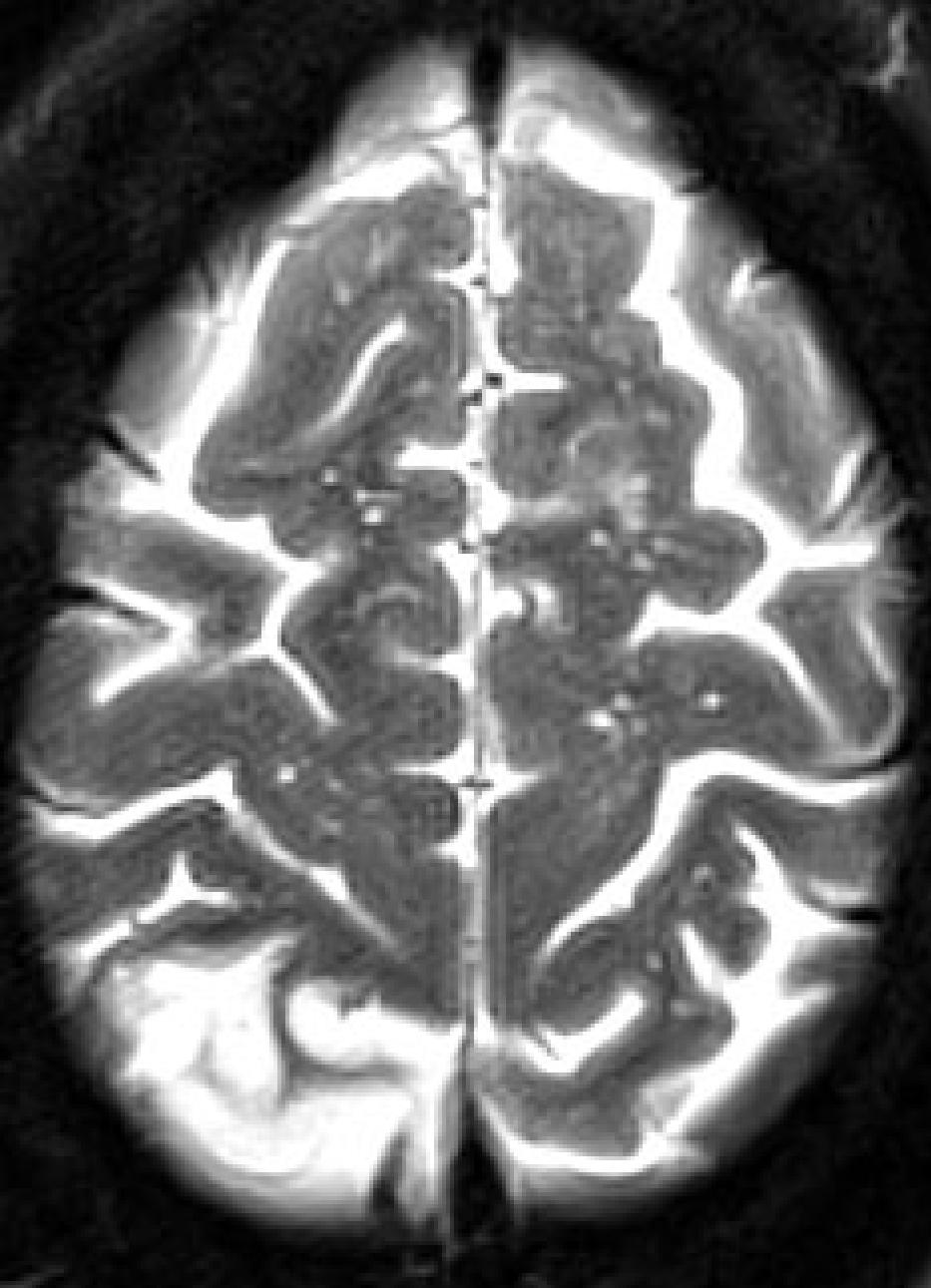

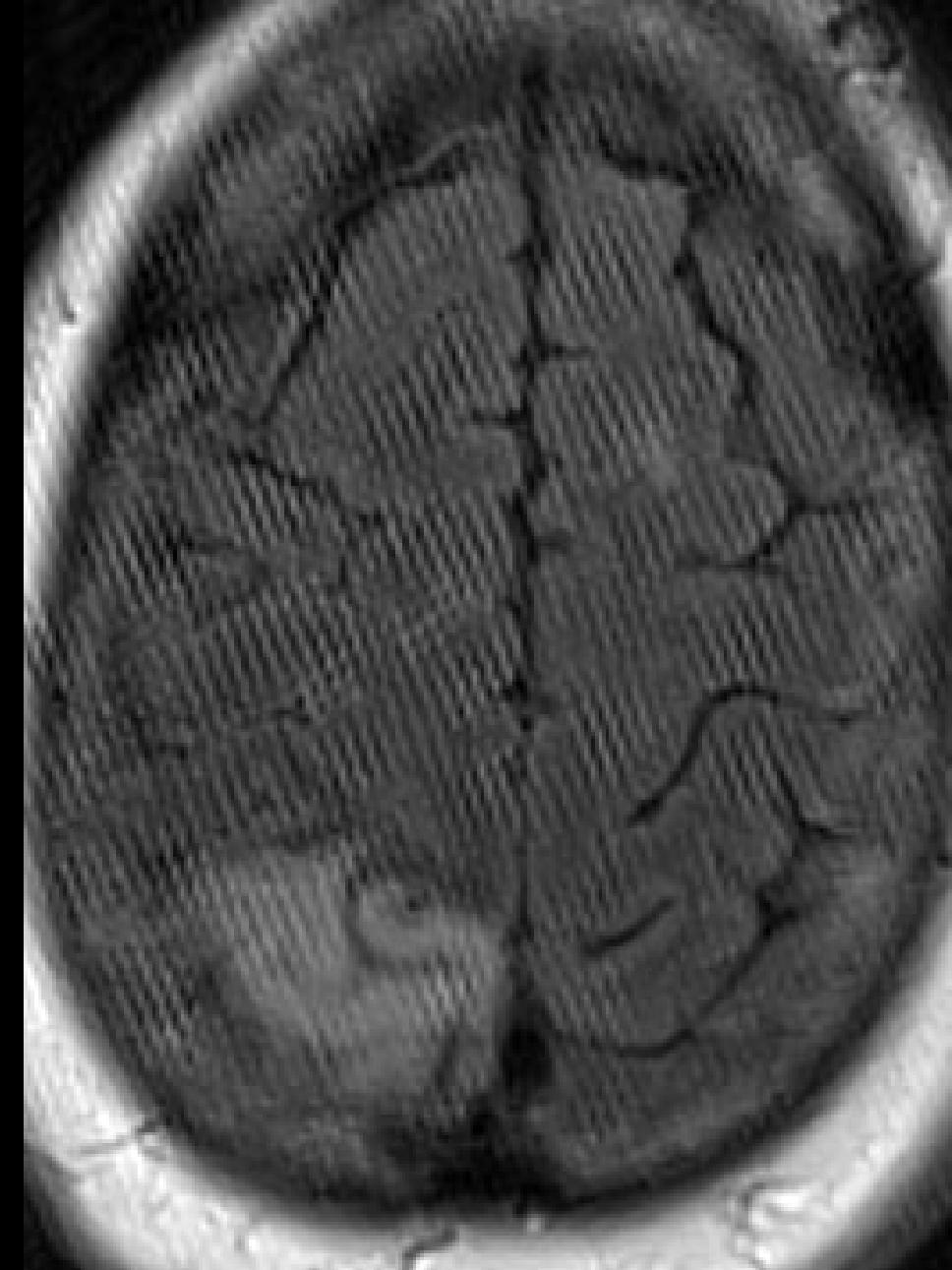

Horizontal T2W [left] & FLAIR [right] MRI Scan





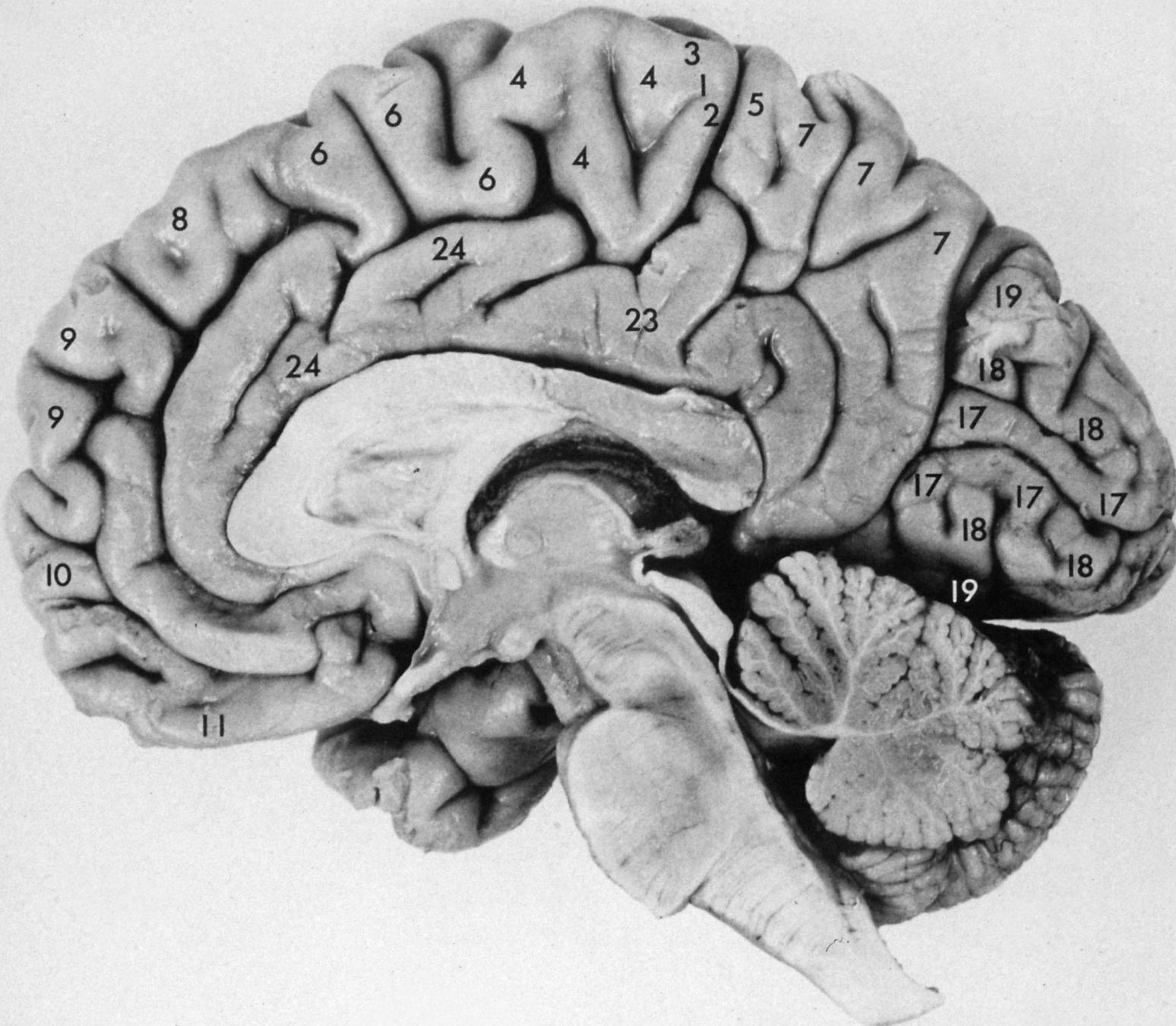

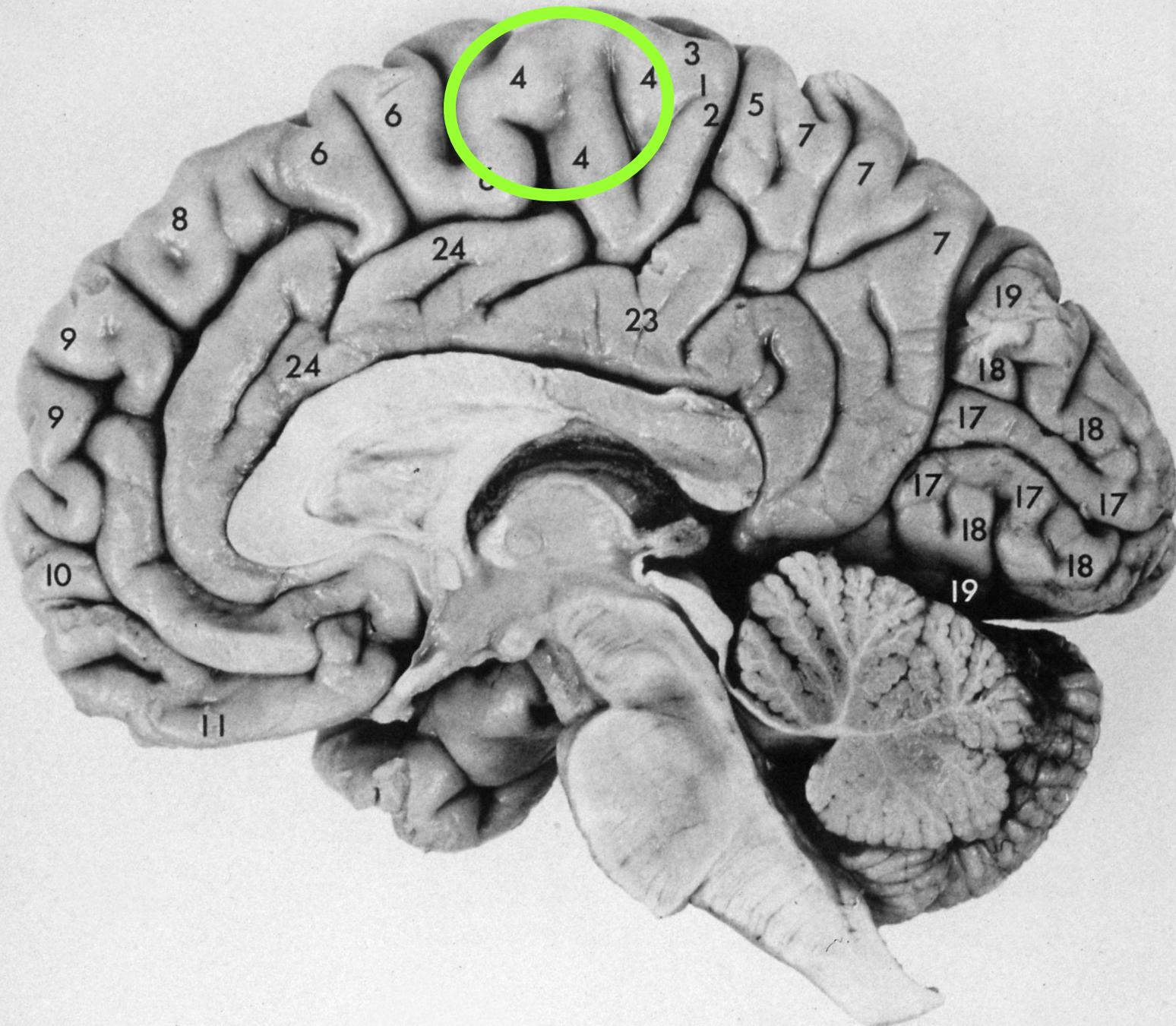

Motor Homunculus



(from Penfield and Rasmussen, 1950)