



Right Long Thoracic Neuropathy  
(Right “Scapular Winging”)



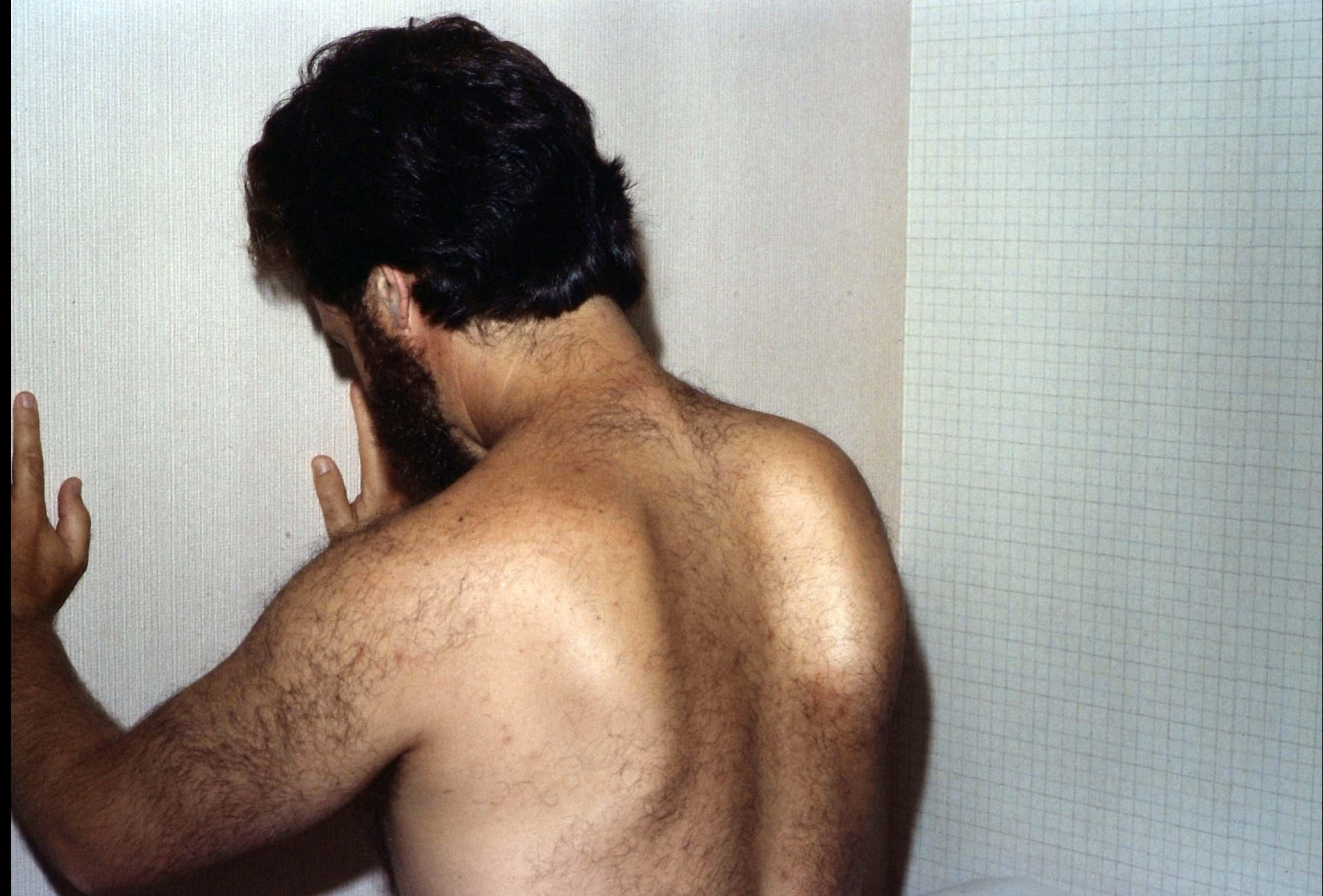

Right Long Thoracic Neuropathy  
(Right “Scapular Winging”)

# Laboratory and Imaging Evaluation

- Lyme disease antibodies were negative.
- Autoimmune studies (ESR, ANA, RA, C3, C4) were negative.
- CBC, chemistry panel, thyroid function studies, STS, vitamin B12, and folate were normal.
- MRI of the cervical and upper thoracic spinal cord, roots, and brachial plexus was normal, except for extensive adenopathy in the neck and axillae.

# Right Brachial Plexus: Common Arrangement

(from ventral rami of C5, C6, C7, C8 and T1 with contributions from C4 and T2)



