Sagittal T1W MRI Scan

6/21/12



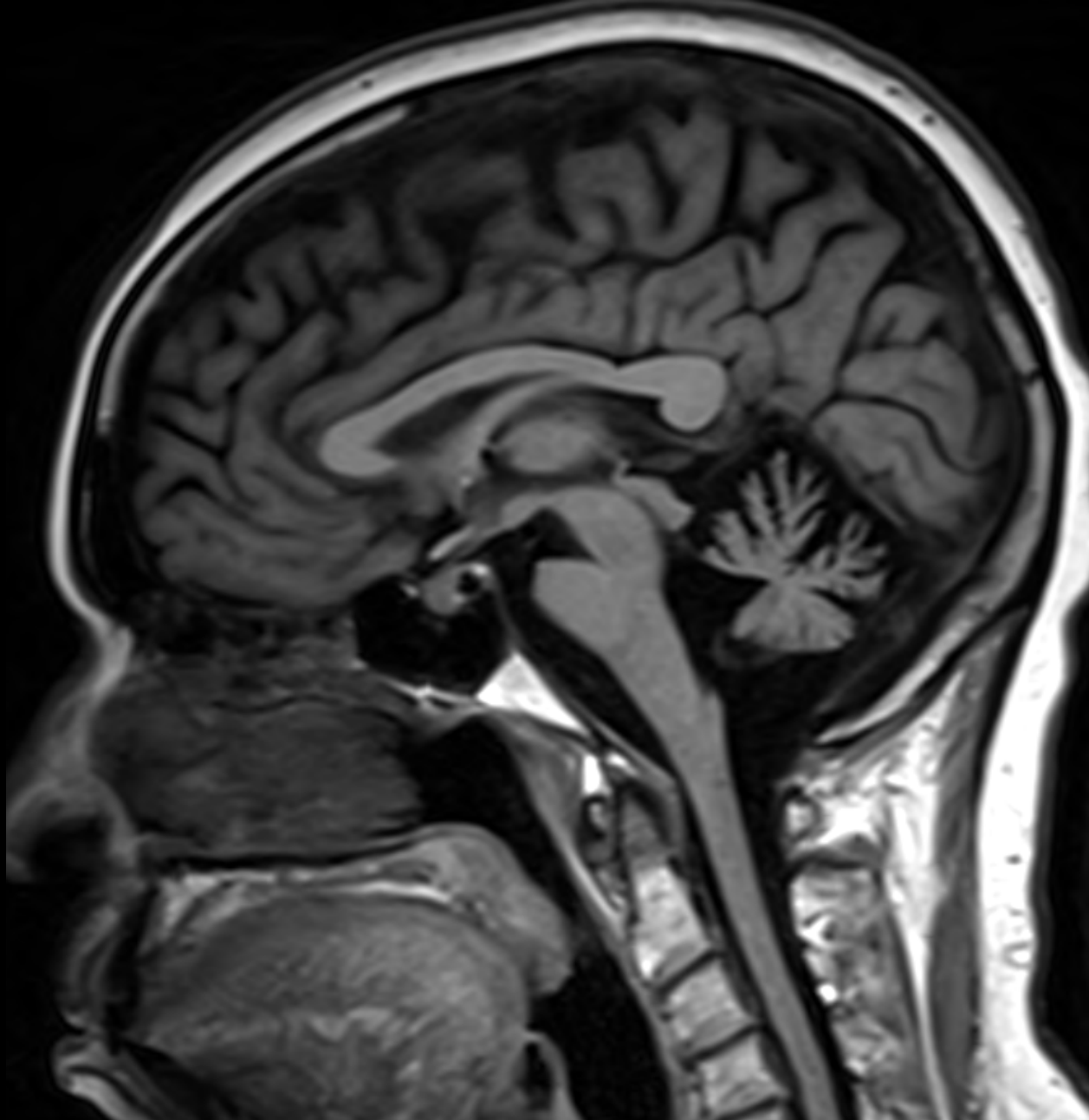

Sagittal T1W MRI Scan

6/21/12



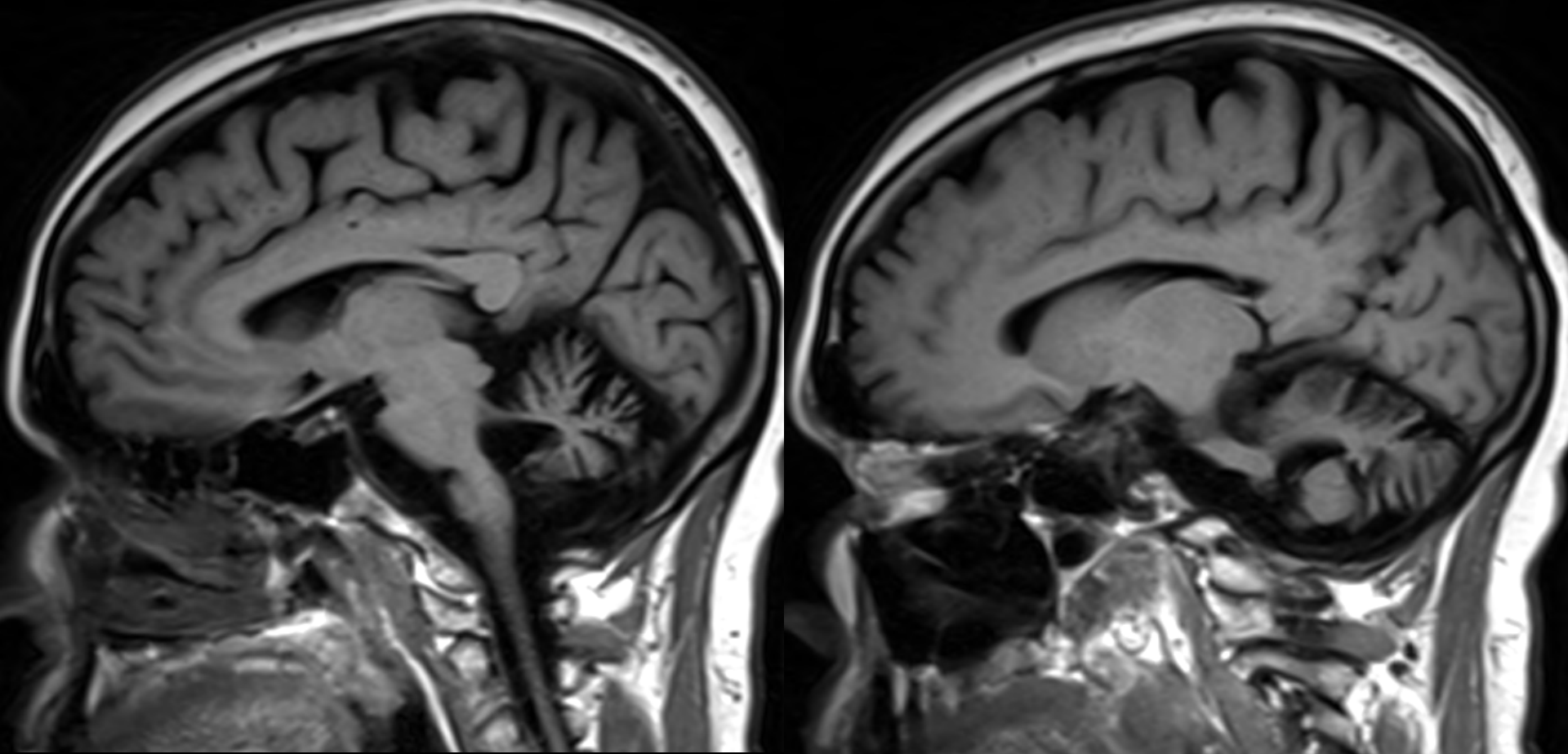

Sagittal T1W MRI Scan

6/21/12



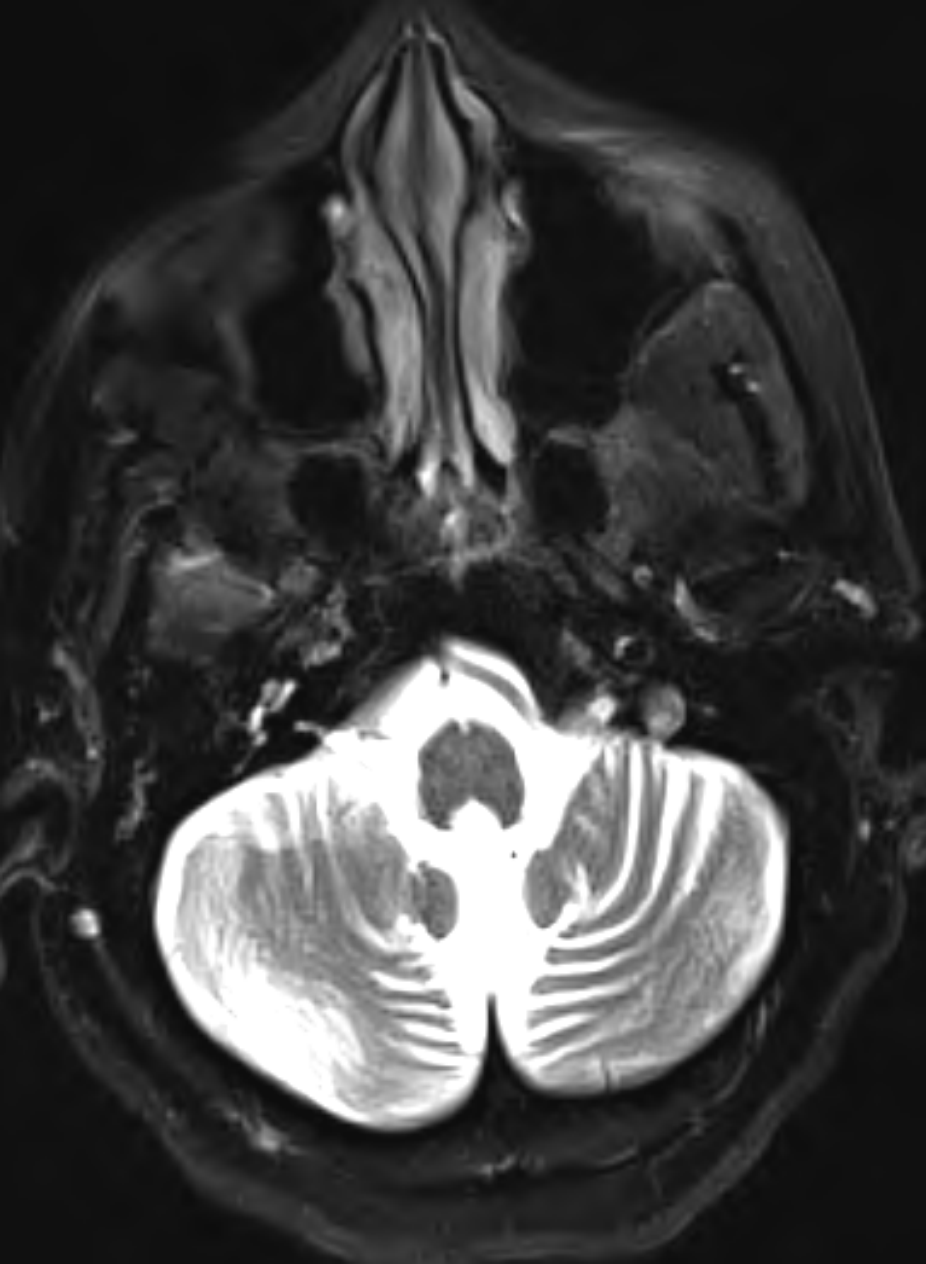

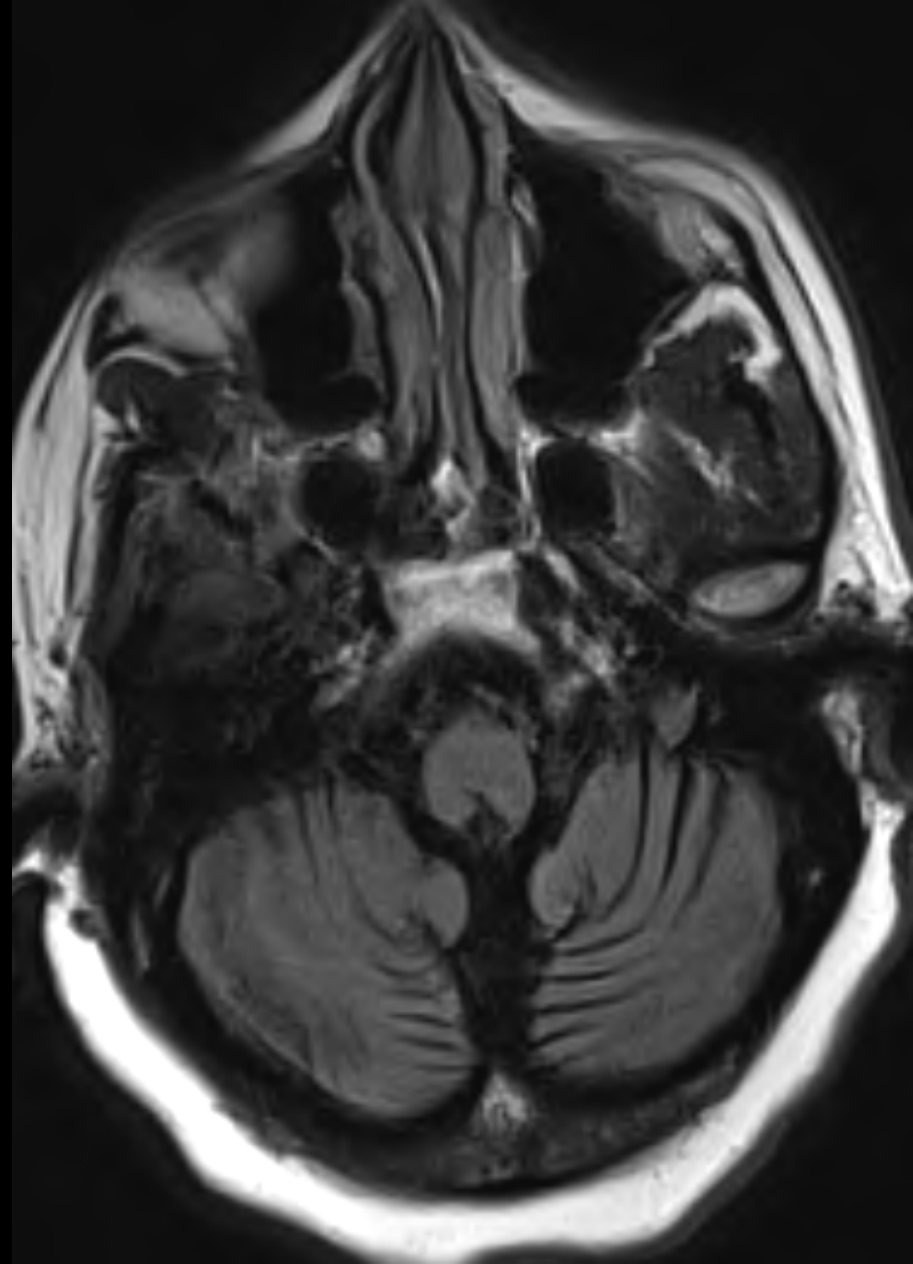

Horizontal T2W [left] & FLAIR [right] MRI Scan

6/21/12



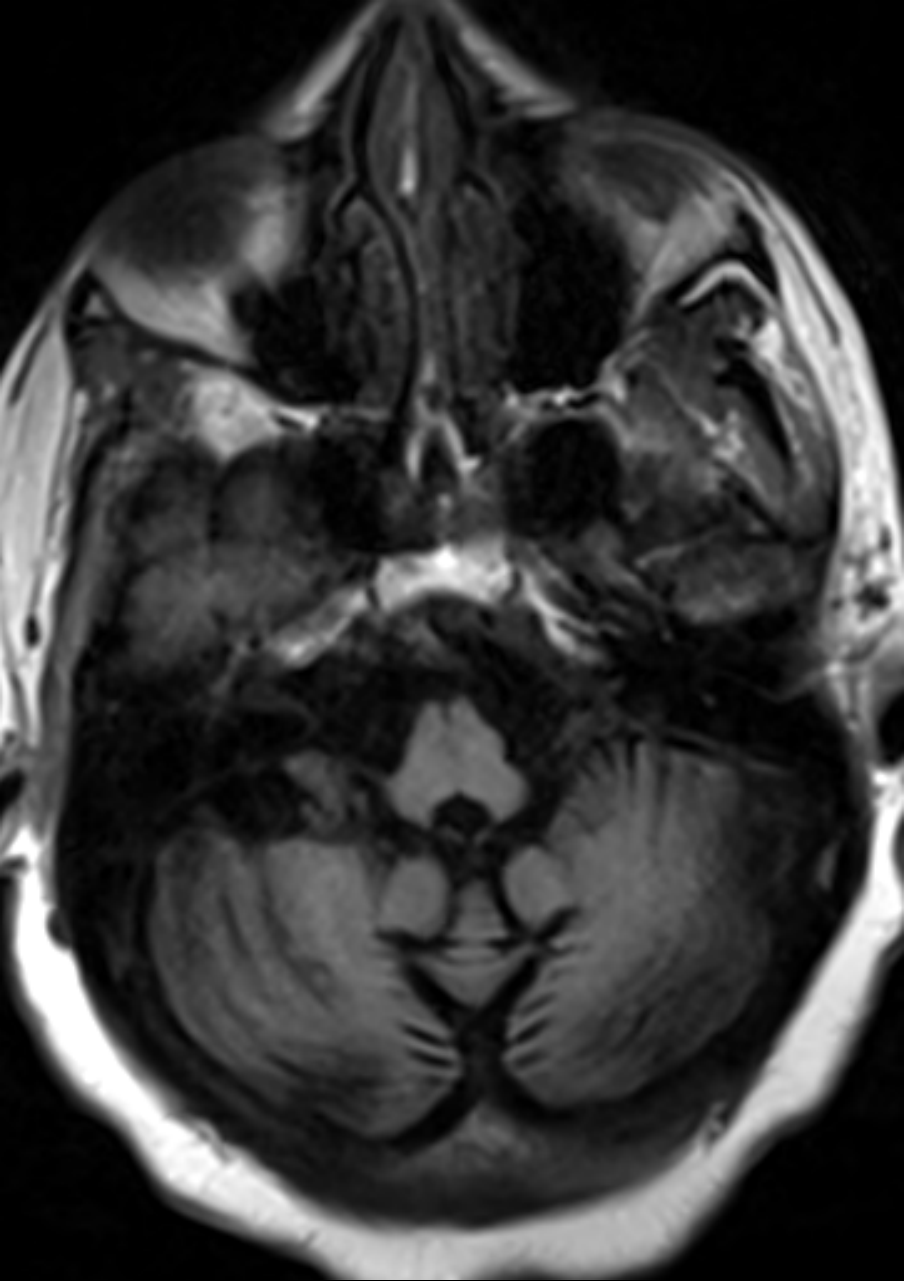

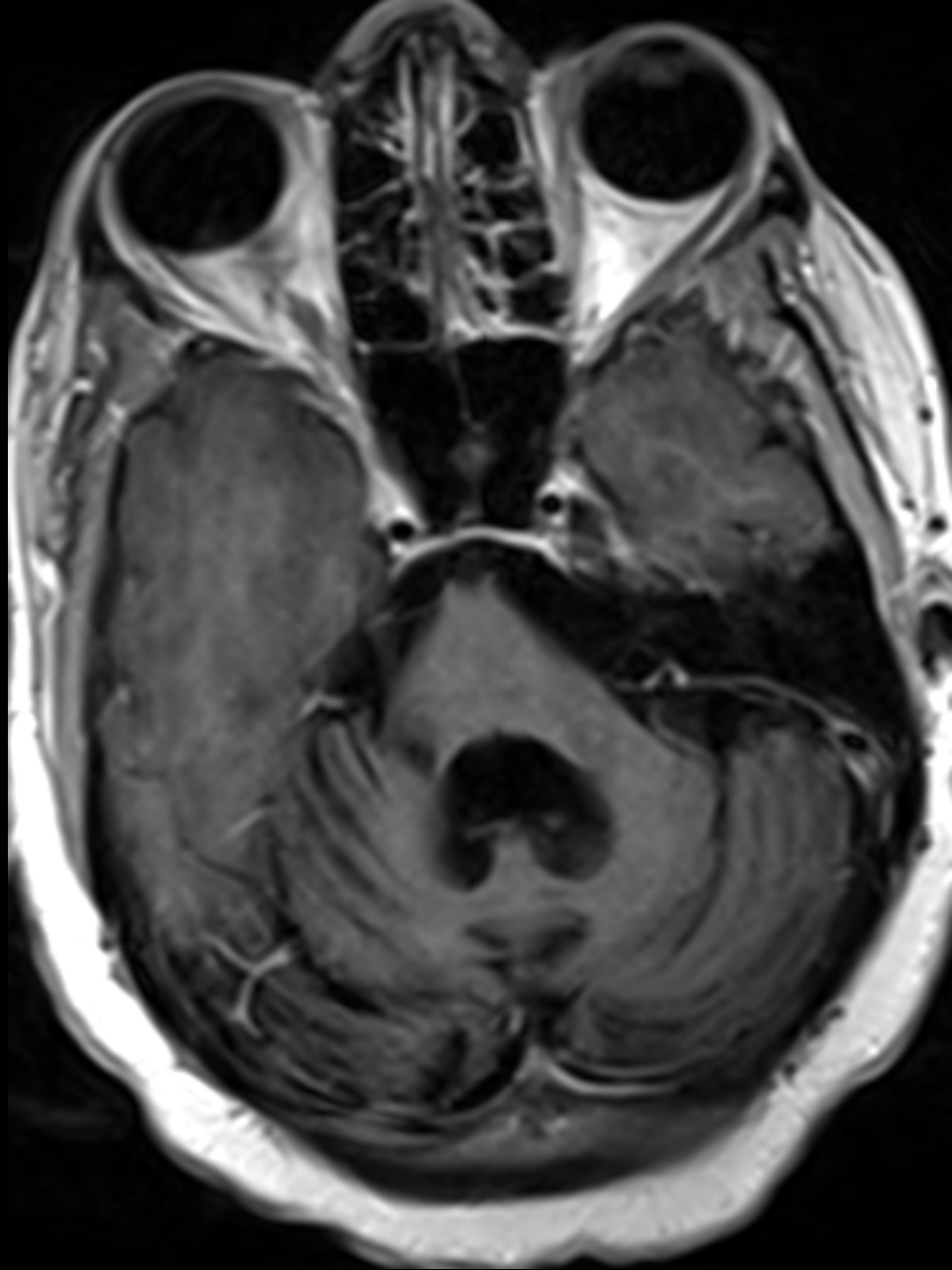

Horizontal T1W MRI Scan

6/21/12



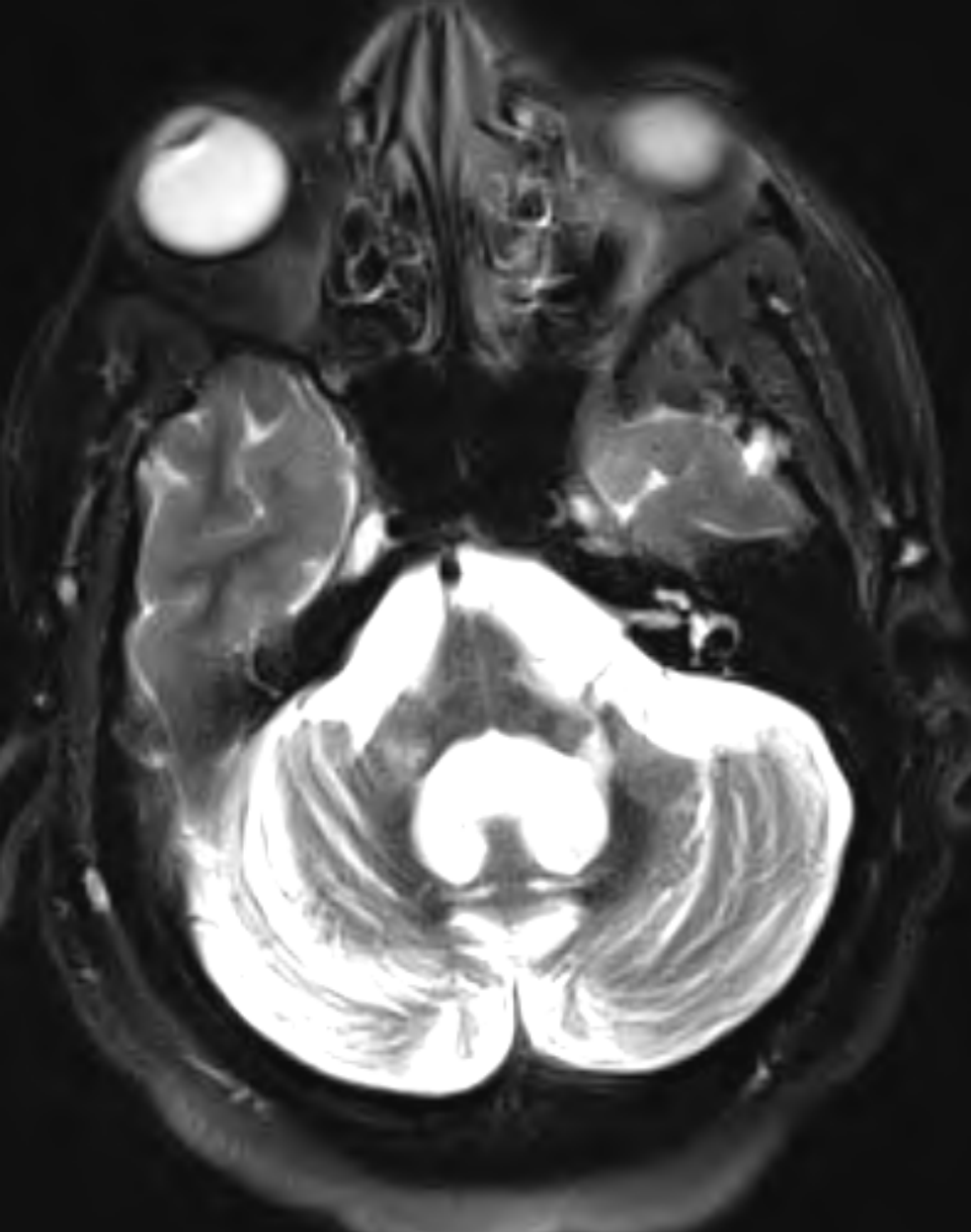

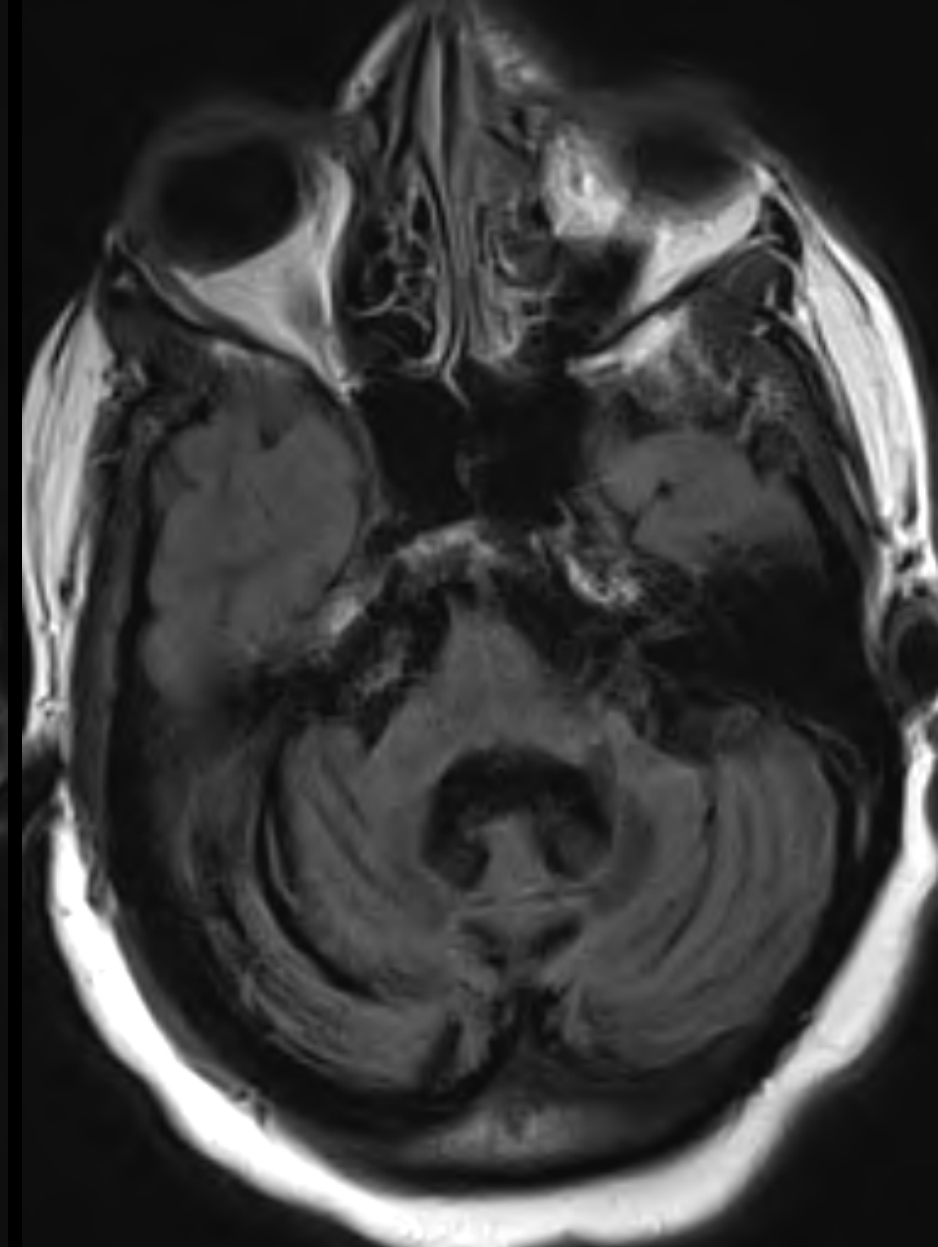

Horizontal T2W [left] & FLAIR [right] MRI Scan

6/21/12



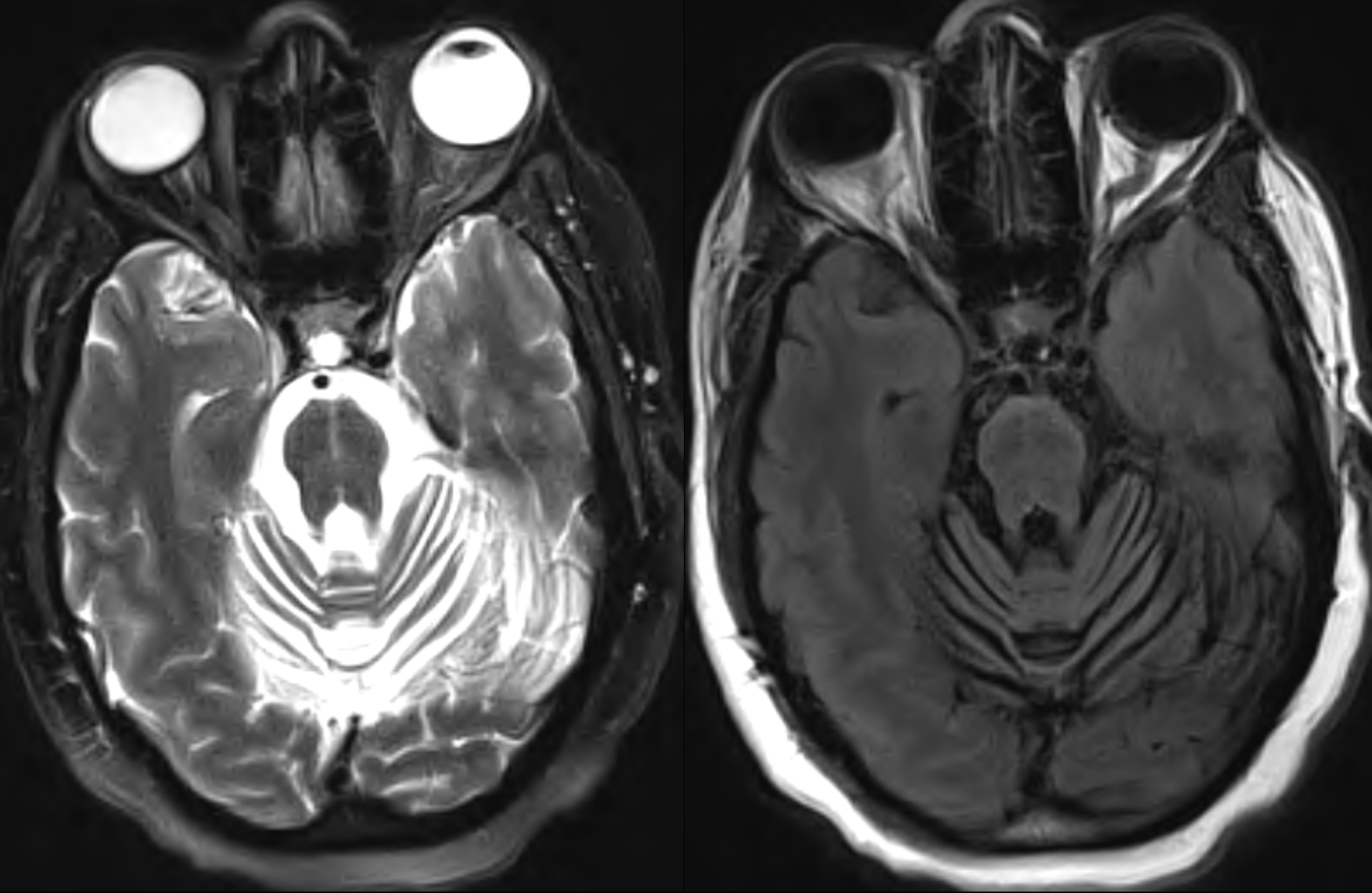

Horizontal T2W [left] & FLAIR [right] MRI Scan

6/21/12



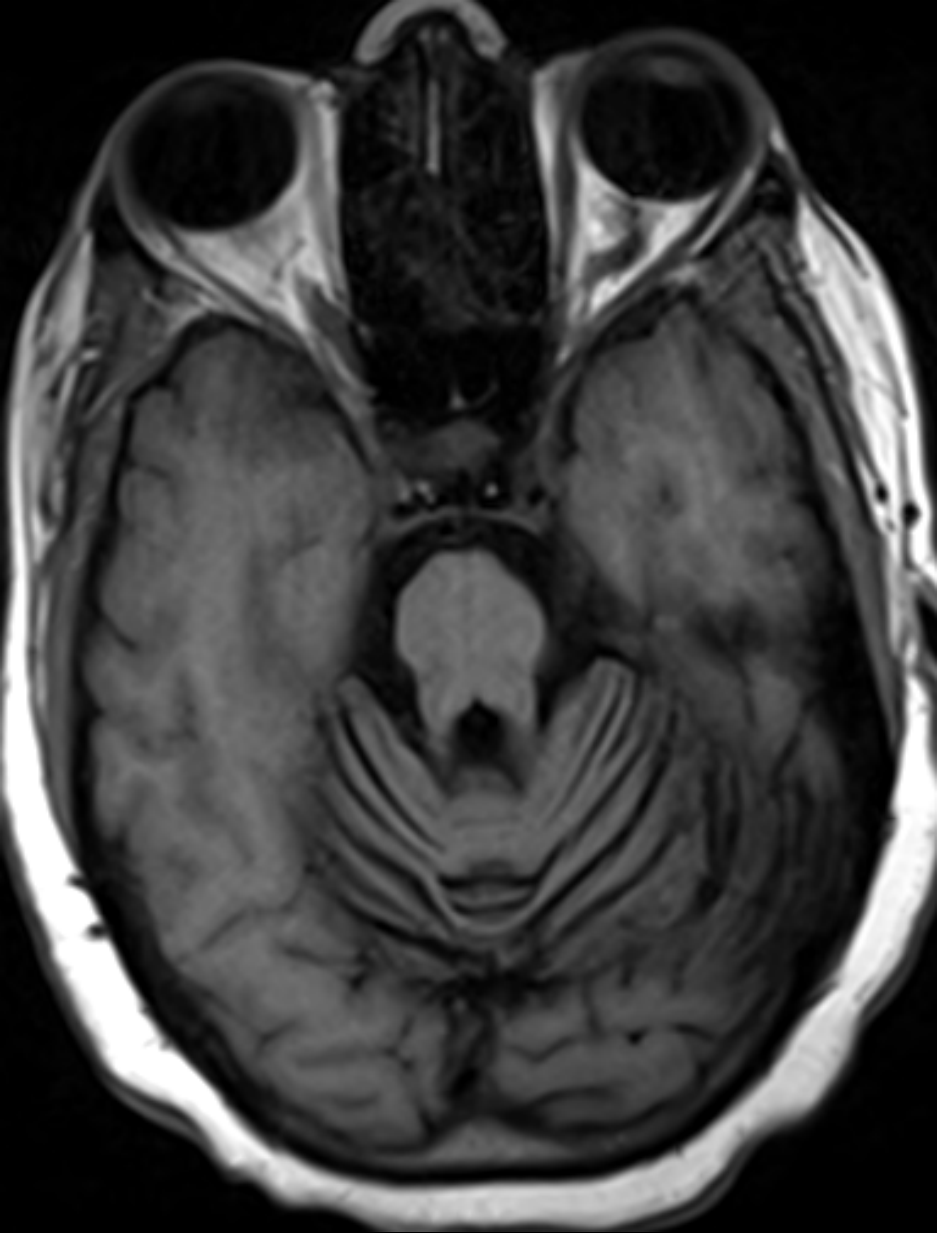

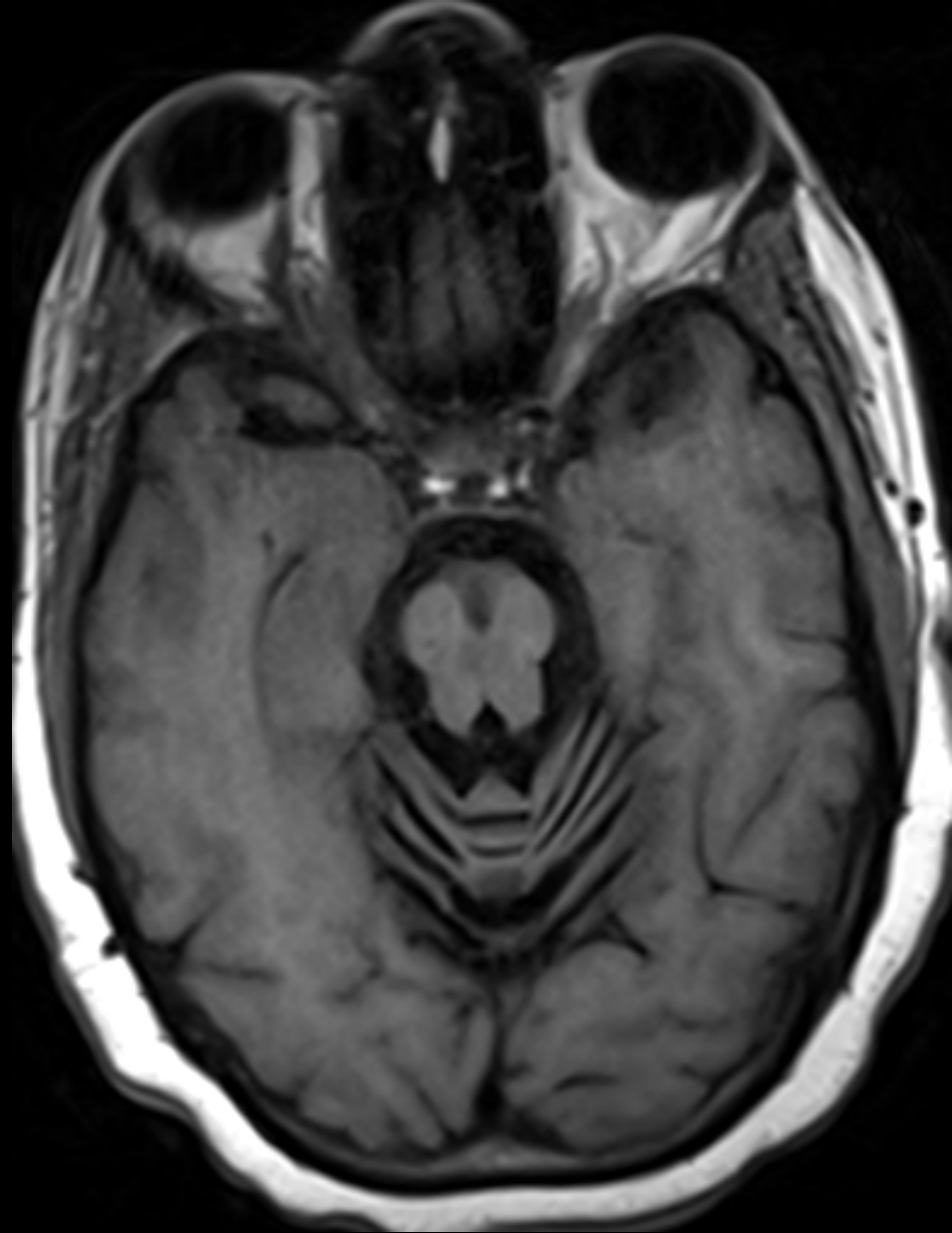

Horizontal T1W MRI Scan

6/21/12





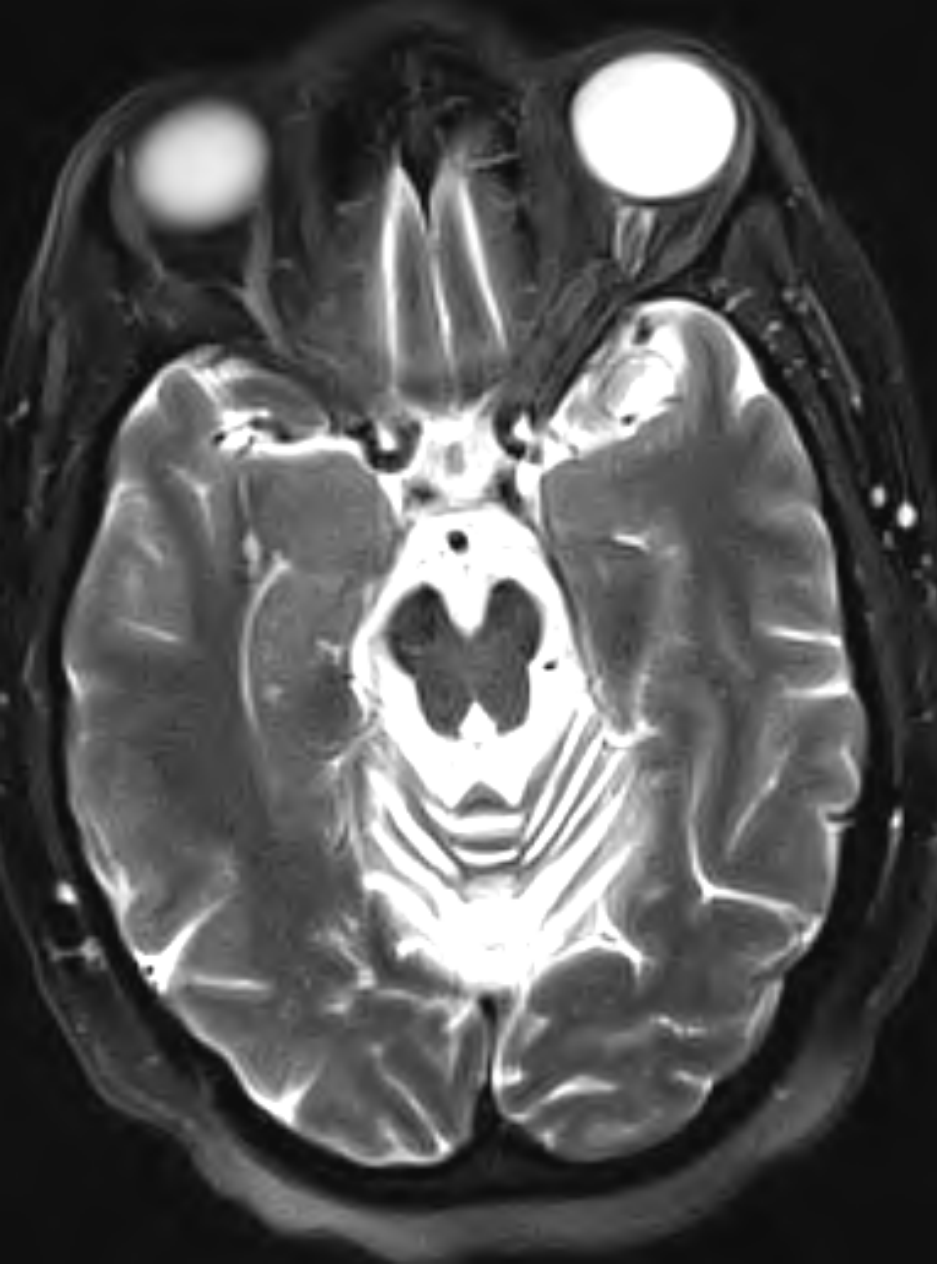

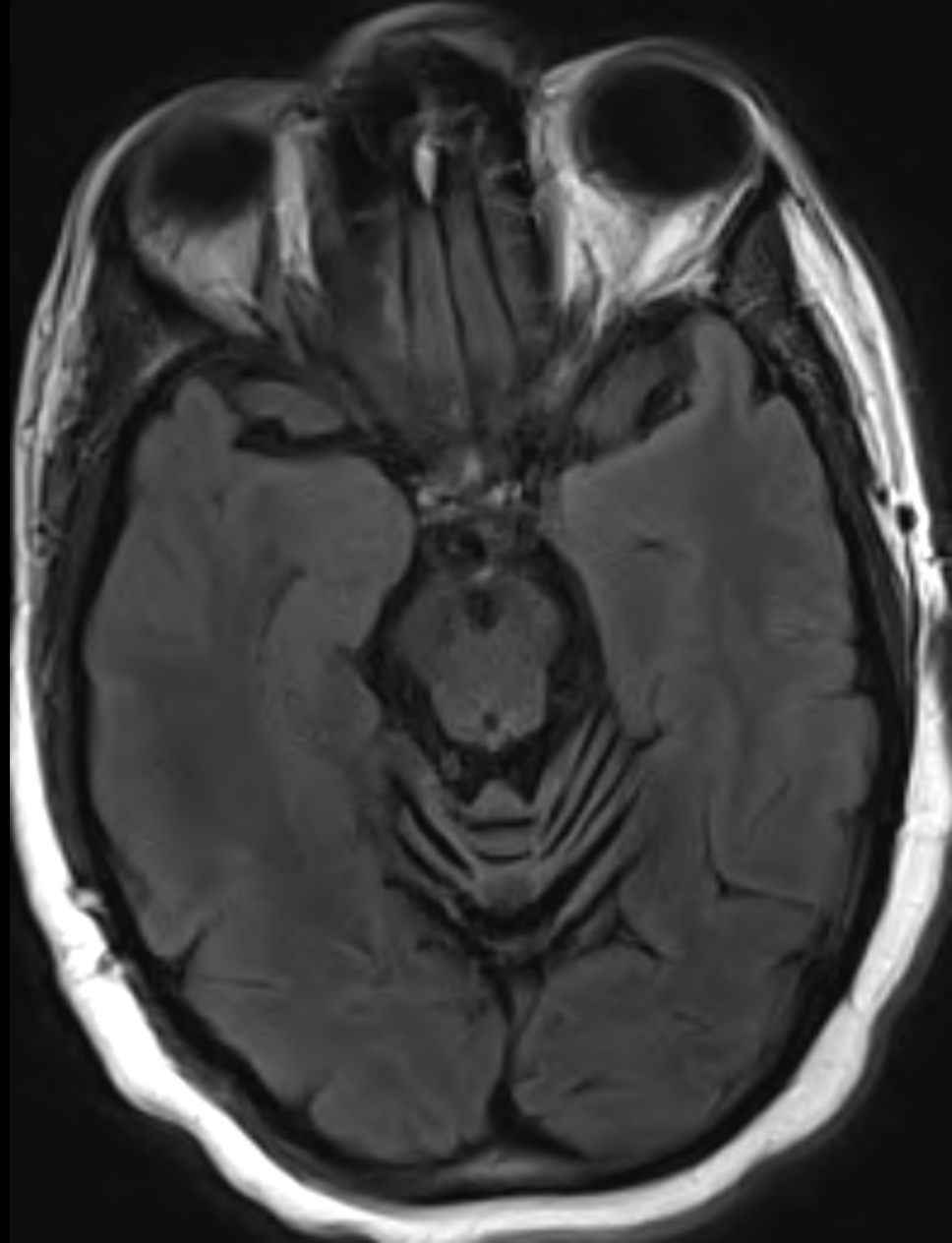

Horizontal T2W [left] & FLAIR [right] MRI Scan

6/21/12

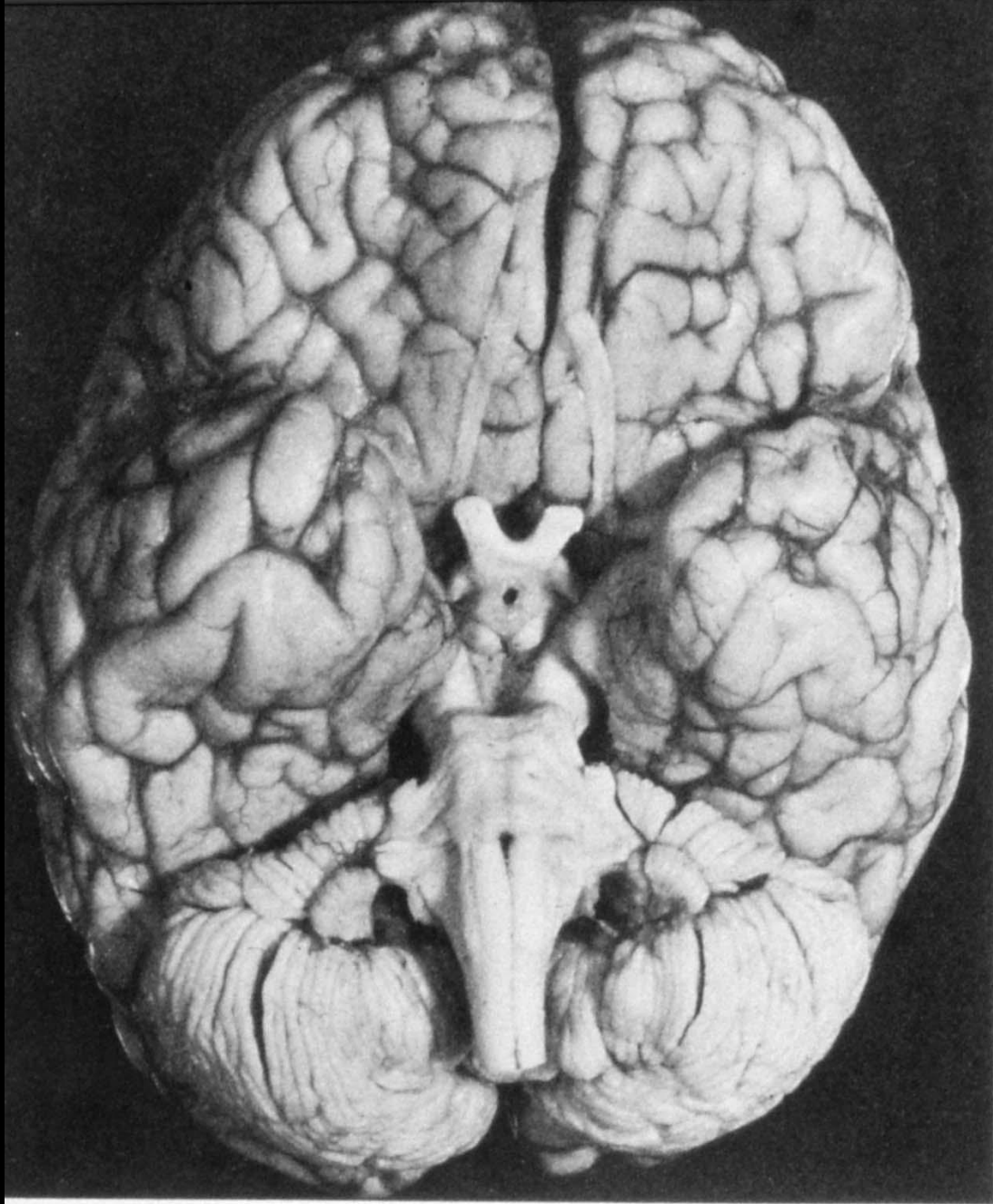

Fig. 173a. Olivopontocerebellar atrophy

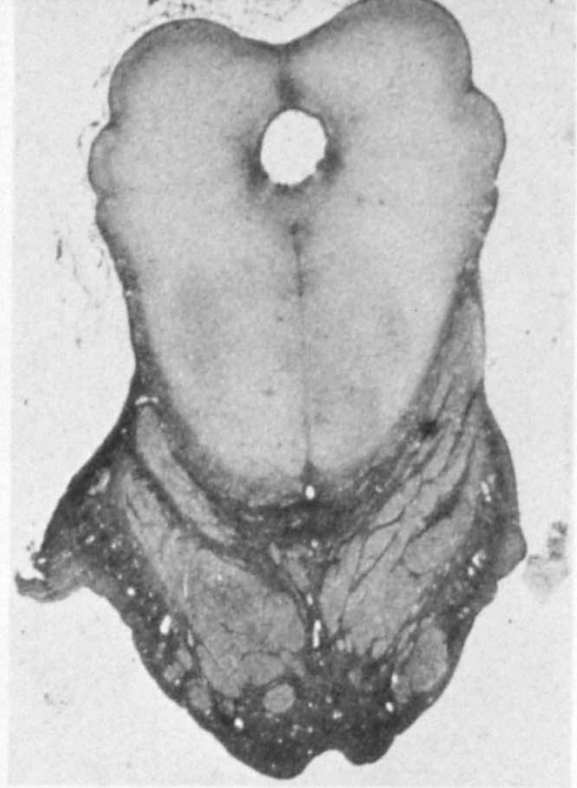

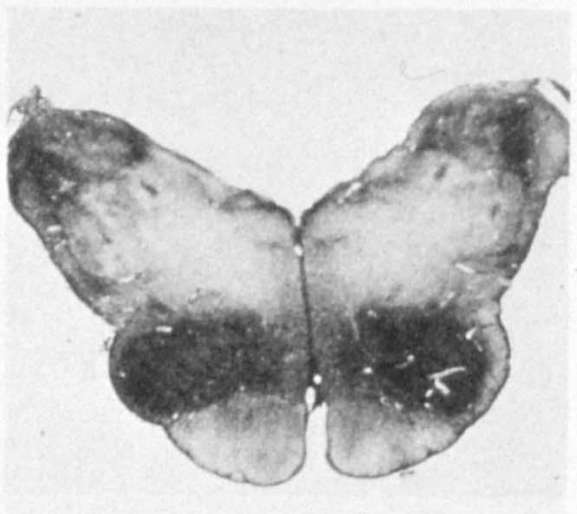

Fig. 173b. Holzer stain of pons (above)

Fig. 173c. Holzer stain of medulla



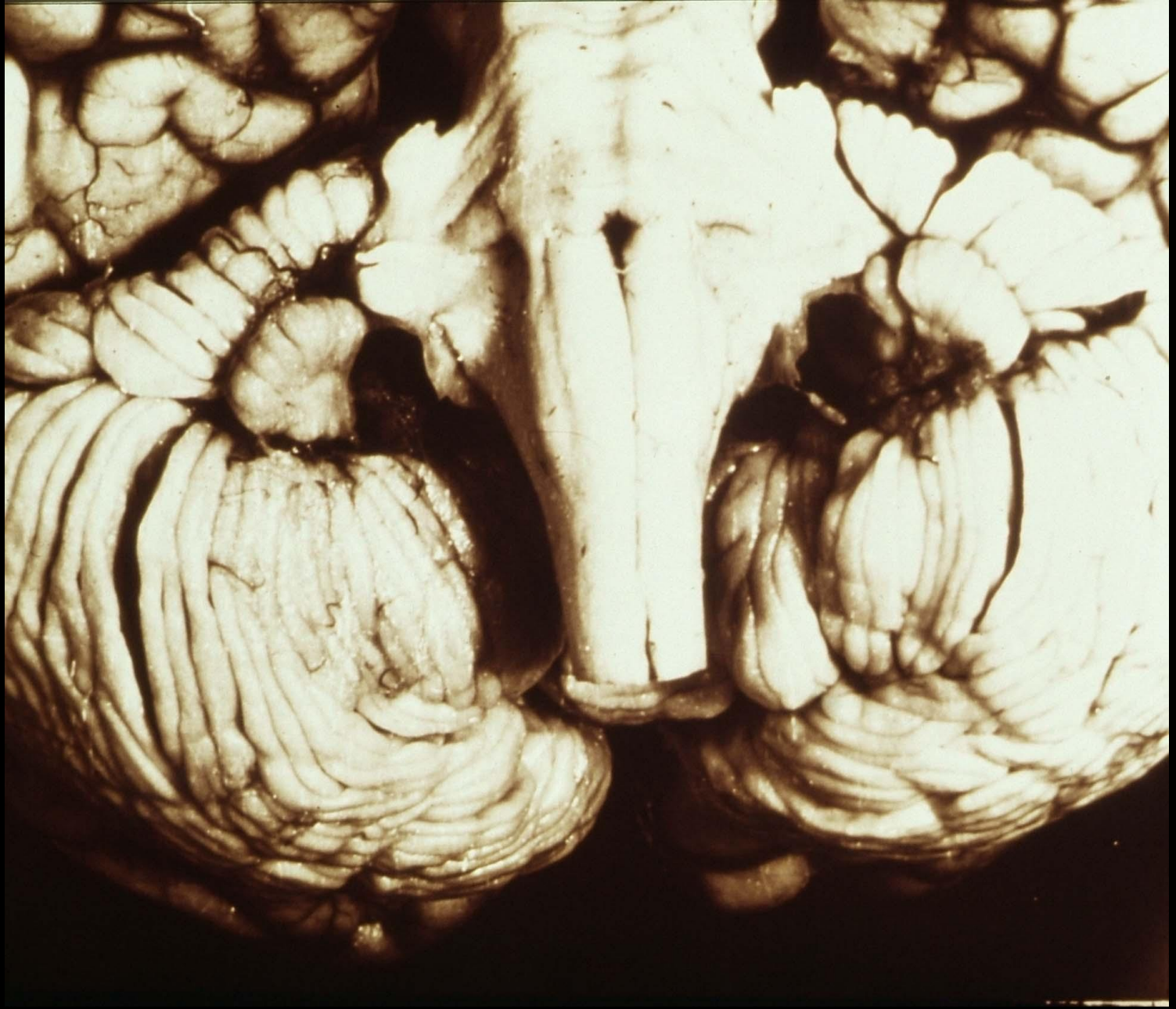

Olivopontocerebellar Atrophy (OPCA)  
(Gross Brain Stem and Cerebellum)