

Anatomy Basics

An introduction to the basics of Human Anatomy



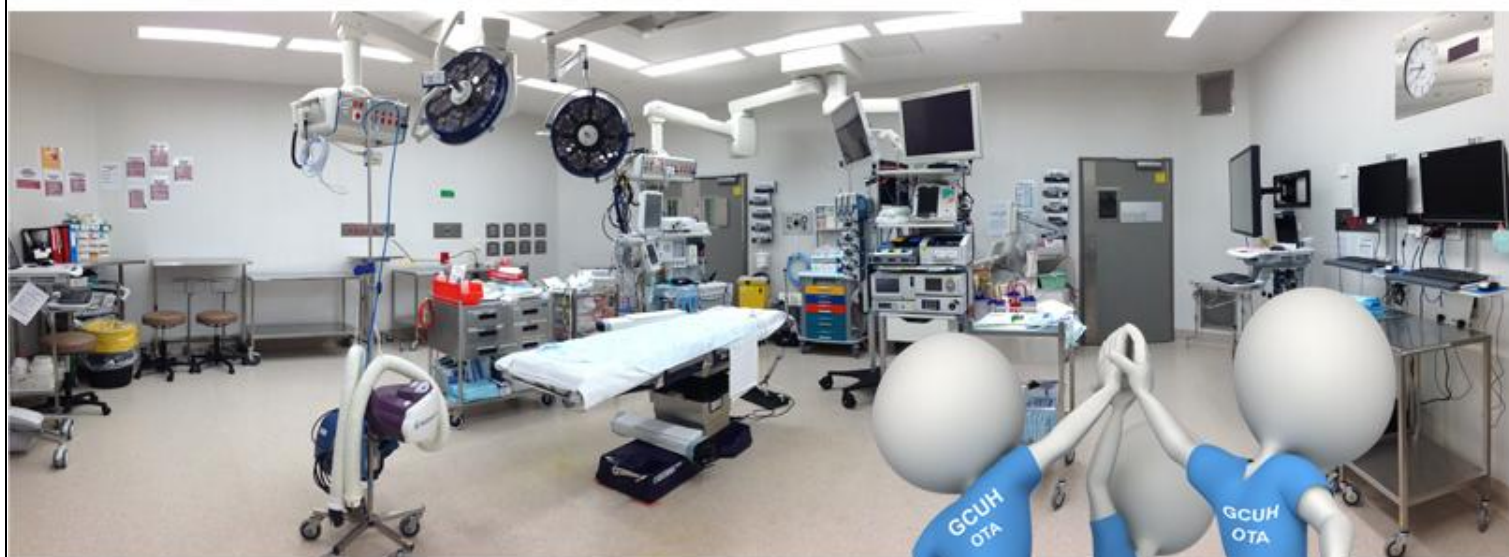

Contents

1. Basics - Muscles.....3

2. Basics - Inner Organs4

3. Basics - Skeletal System.....5

4. Basics - Spine.....6

1. Basics - Muscles



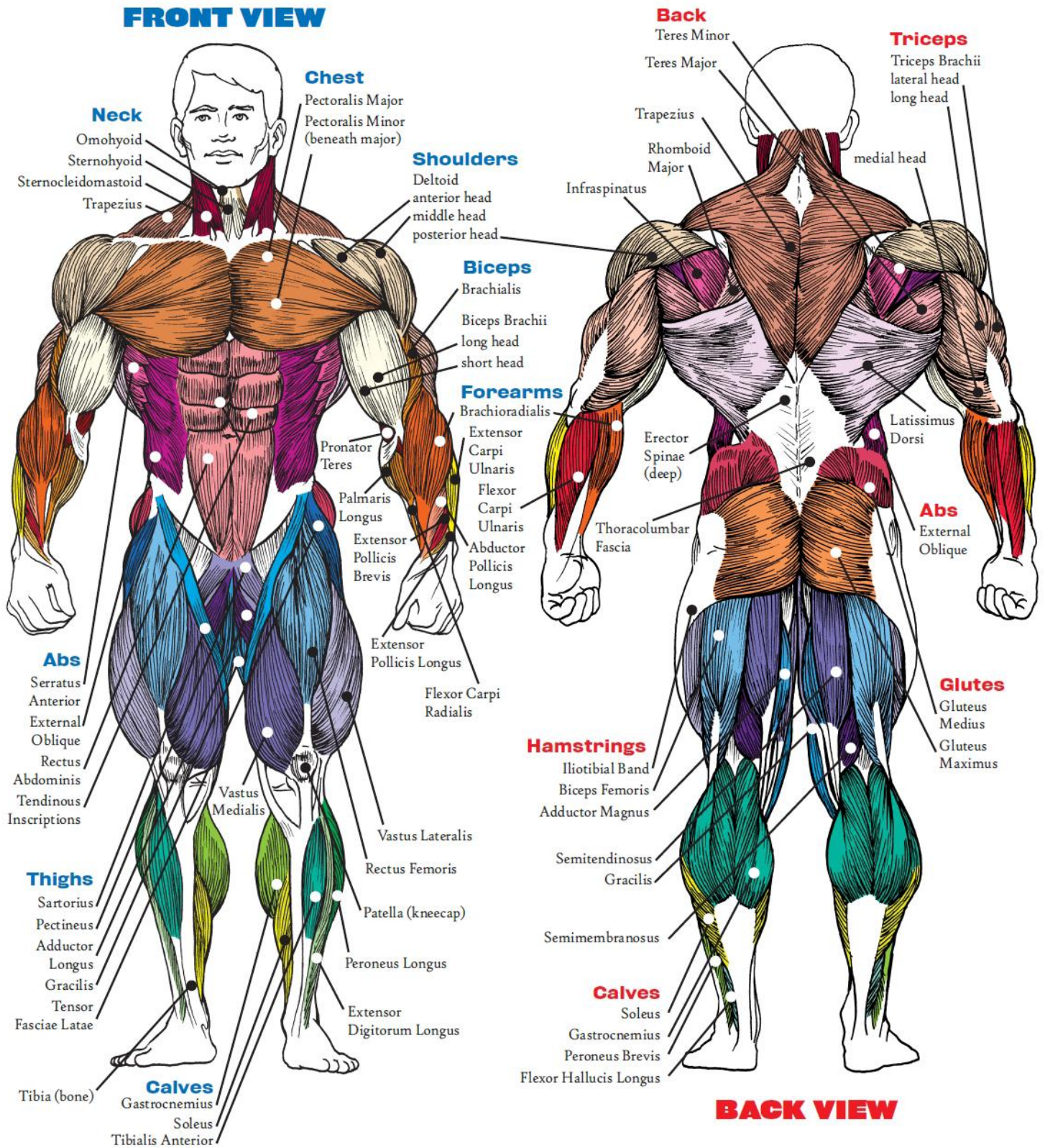

[HOME](#)

2. Basics - Inner Organs



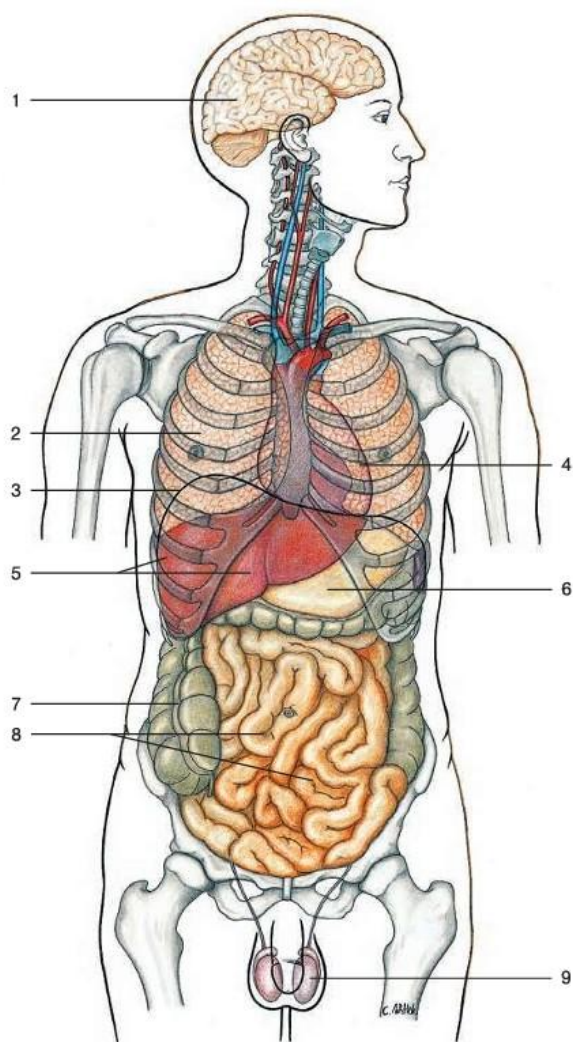

Position of the inner organs of the human body (anterior aspect).
The main cavities of the body and their contents.

inner Organs

- 1 Brain
- 2 Lungs
- 3 Diaphragm
- 4 Heart
- 5 Liver
- 6 Stomach
- 7 Colon
- 8 Small Intestine
- 9 Testis
- 10 Kidneys
- 11 Ureter
- 12 Anal Canal

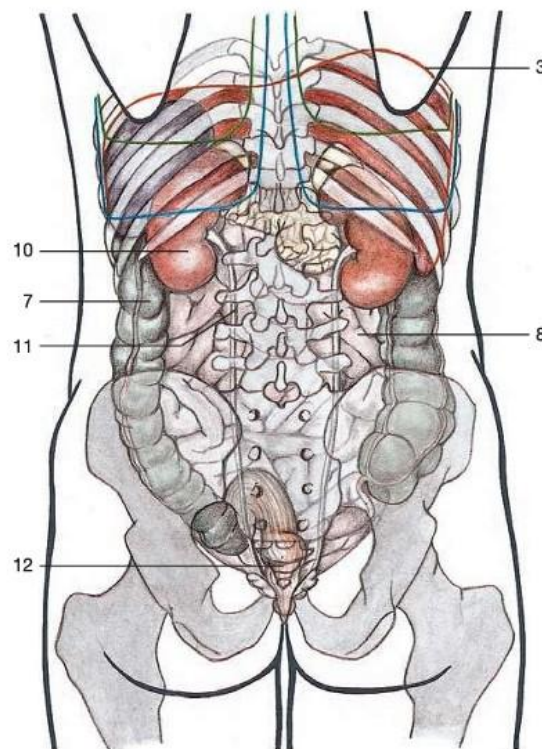

Position of the inner organs of the human body
(posterior aspect).

INTERNAL HUMAN ORGANS



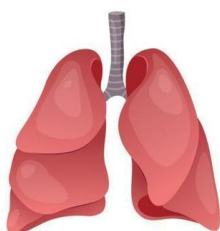

LUNGS



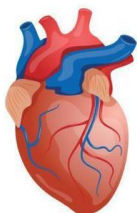

HEART



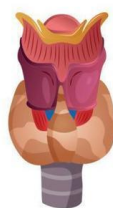

LARYNX & THYROID



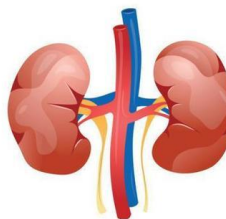

KIDNEYS



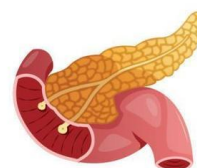

PANCREAS



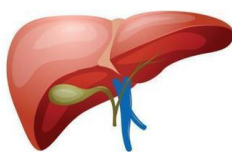

LIVER



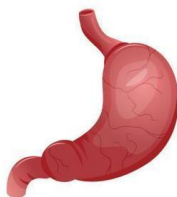

STOMACH



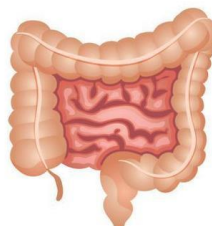

INTESTINES

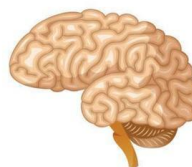

BRAIN



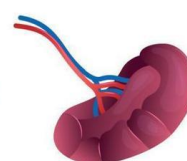

SPLEEN

3. Basics - Skeletal System



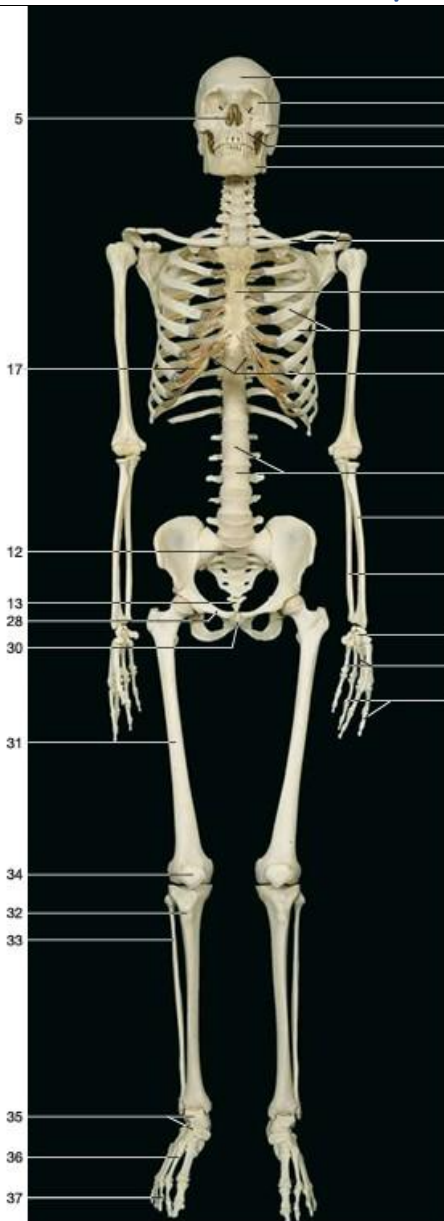

Skeleton of a female adult (anterior aspect).

Axial Skeleton

Head

- 1 Frontal Bone
- 2 Occipital Bone
- 3 Parietal Bone
- 4 Orbit
- 5 Nasal Cavity
- 6 Maxilla
- 7 Zygomatic Bone
- 8 Mandible

Trunk and Thorax

Vertebral Column

- 9 Cervical Vertebrae
- 10 Thoracic Vertebrae
- 11 Lumbar Vertebrae
- 12 Sacrum
- 13 Coccyx
- 14 Intervertebral Vertebrae

Thorax

- 15 Sternum
- 16 Ribs
- 17 Costal Cartilage
- 18 Infrasternal Angle

Appendicular Skeleton

Upper limb & shoulder girdle

- 19 Clavicle
- 20 Scapula
- 21 Humerus
- 22 Radius
- 23 Ulna
- 24 Carpal Bones
- 25 Metacarpal Bones
- 26 Phalanges of the Hand

Lower Limb and Pelvis

- 27 Ilium
- 28 Pubis
- 29 Ischium
- 30 Symphysis pubis
- 31 Femur
- 32 Tibia
- 33 Fibula
- 34 Patella
- 35 Tarsal Bones
- 36 Metatarsal Bones
- 37 Phalanges of the Foot
- 38 Calcaneus

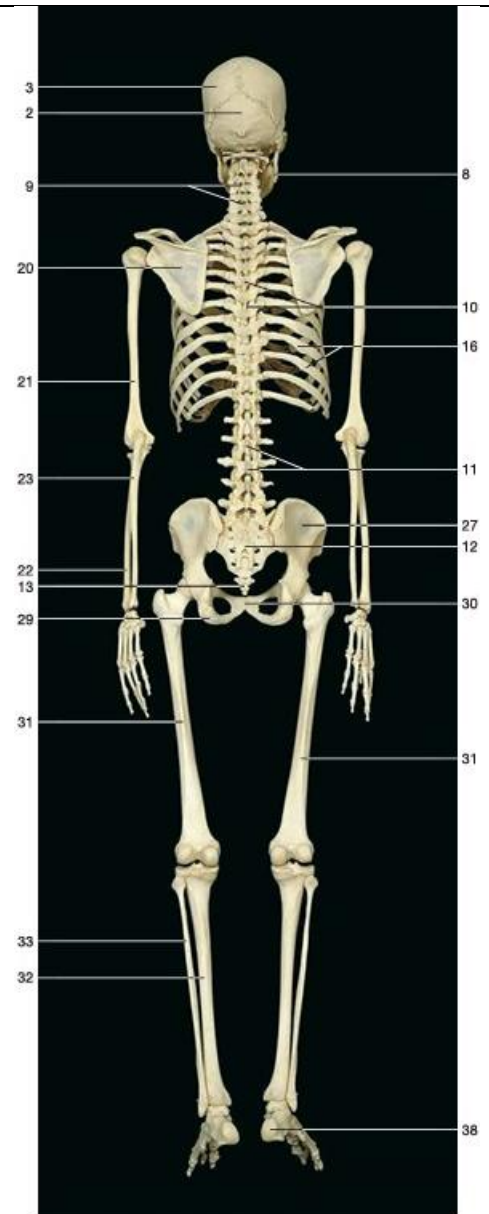

Skeleton of a female adult (posterior aspect).

Lateral view

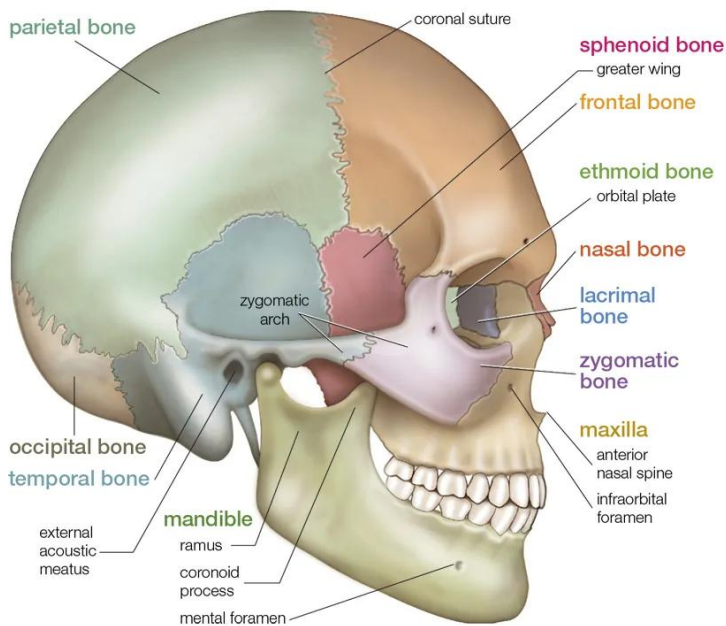

Frontal view



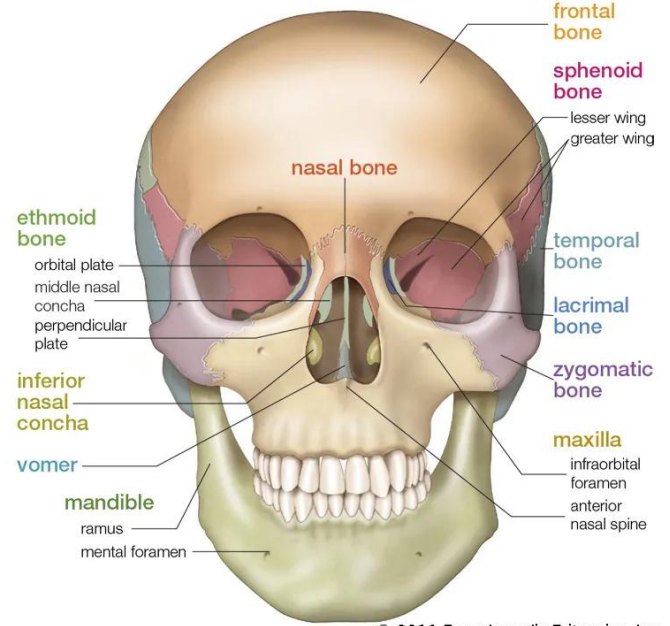

© 2011 Encyclopædia Britannica, Inc.

4. Basics - Spine



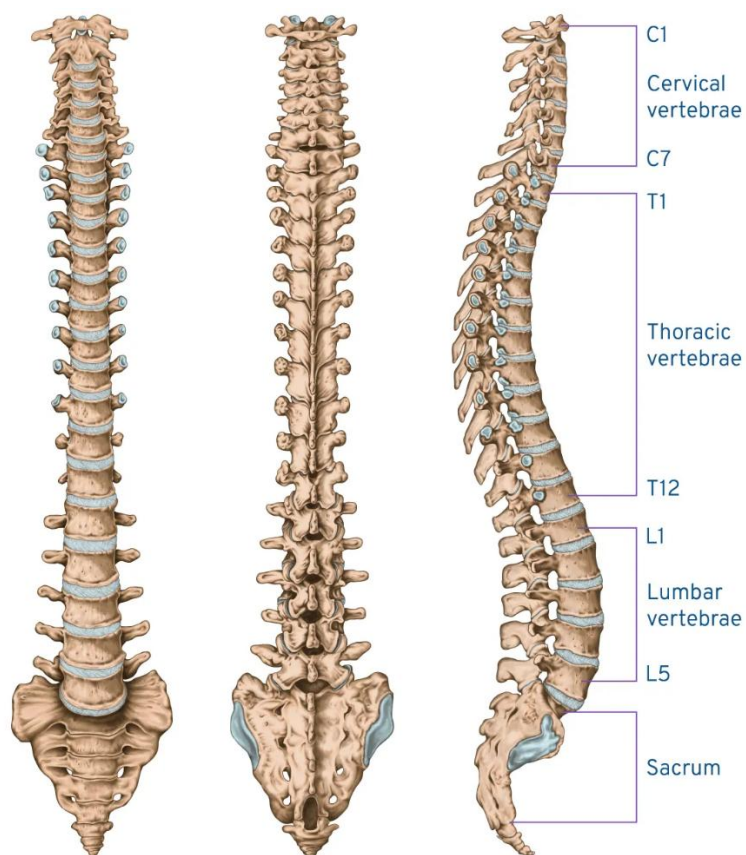

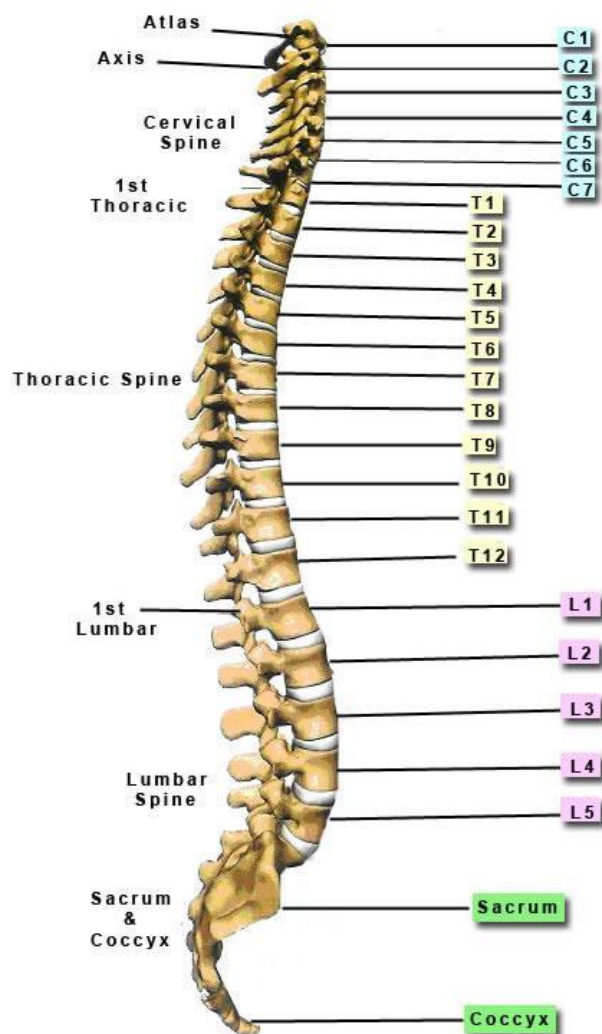

[HOME](#)