

PennHIP Report

Referring Veterinarian: Dr Jeffrey Cacia
Email: hiltonvet@gmail.com

Clinic Name: Hilton Veterinary Hospital
Clinic Address: 251 East Avenue
Hilton, NY 14468
Phone:
Fax:

Patient Information

Client: Warner, Jill
Patient Name: Kiwi
Reg. Name:
PennHIP Num: 210621
Species: Canine
Date of Birth: 18 Aug 2024
Sex: Female
Date of Study: 10 Dec 2024
Date of Report: 16 Dec 2024

Tattoo Num:
Patient ID: 13025-66
Registration Num:
Microchip Num: 956000018296279
Breed: OLD ENGLISH SHEEPDOG
Age: 16 weeks
Weight: 30 lbs/13.6 kgs
Date Submitted: 13 Dec 2024

Findings

Distraction Index (DI): Right DI = 0.44, Left DI = 0.44.
Osteoarthritis (OA): **No radiographic evidence of OA for either hip.**
Cavitation/Other Findings: No cavitation present.

Interpretation

Distraction Index (DI): The laxity ranking is based on the hip with the greater laxity (larger DI). In this case the DI used is 0.44.

OA Risk Category: The DI is between 0.31 and 0.49. This patient is at mild risk for hip OA.

Distraction Index Chart:



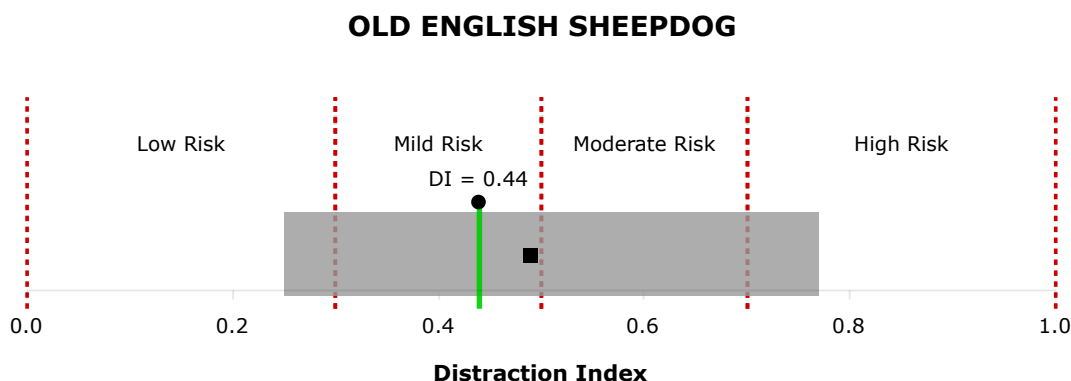

BREED STATISTICS: This interpretation is based on a cross-section of 559 canine patients of the OLD ENGLISH SHEEPDOG breed in the AIS PennHIP database. The gray strip represents the central 90% range of DIs (0.25 - 0.77) for the breed. The breed average DI is 0.49 (solid square). The patient DI is the solid circle (0.44).

SUMMARY: The degree of laxity (DI = 0.44) falls within the central 90% range of DIs for the breed. This amount of hip laxity places the hip at a mild risk to develop hip OA. **No radiographic evidence of OA for either hip.**