

PennHIP Report

Referring Veterinarian: Dr Timothy Bostley
Email: hiltonvet@gmail.com

Clinic Name: Hilton Veterinary Hospital
Clinic Address: 251 East Avenue
Hilton, NY 14468
Phone: (585) 392-2937
Fax: (585) 392-5417

Patient Information

Client: Warner, Jill
Patient Name: Betty
Reg. Name: Song Meadow's Betty Boop
PennHIP Num: 183267
Species: Canine
Date of Birth: 20 Aug 2022
Sex: Female
Date of Study: 28 Dec 2022
Date of Report: 29 Dec 2022

Tattoo Num:
Patient ID: 13025-19
Registration Num: DN72951405
Microchip Num: 956000015339892
Breed: OLD ENGLISH SHEEPDOG
Age: 18 weeks
Weight: 34.8 lbs/15.8 kgs
Date Submitted: 29 Dec 2022

Findings

Distraction Index (DI): Right DI = 0.45, the left DI was not computed.

Osteoarthritis (OA): No radiographic evidence of OA for either hip.

Cavitation/Other Findings: Cavitation was present on the left hip. Cavitation is harmless to the hip, however it can artificially and temporarily increase the distraction index. Therefore, no laxity score is provided for the left hip.

Interpretation

Distraction Index (DI): One hip cannot be used for the laxity ranking (see Findings). The opposite hip will be used in the analysis. The value of the DI is 0.45.

OA Risk Category: The DI is between 0.31 and 0.49. This patient is at mild risk for hip OA.

Distraction Index Chart:

OLD ENGLISH SHEEPDOG



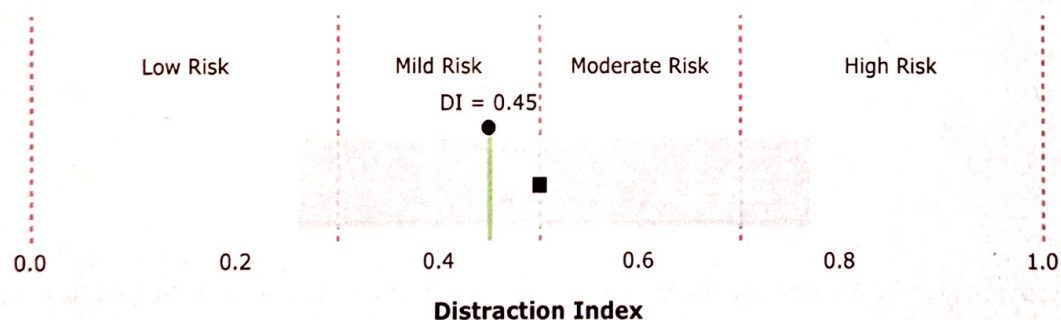

BREED STATISTICS: This interpretation is based on a cross-section of 509 canine patients of the OLD ENGLISH SHEEPDOG breed in the AIS PennHIP database. The gray strip represents the central 90% range of DIs (0.26 - 0.77) for the breed. The breed average DI is 0.50 (solid square). The patient DI is the solid circle (0.45).

SUMMARY: The degree of laxity (DI = 0.45) falls within the central 90% range of DIs for the breed. This amount of hip laxity places the hip at a mild risk to develop hip OA. No radiographic evidence of OA for either hip.