



Owner's Copy

PennHIP Report

Referring Veterinarian: Dr Timothy Bostley
Email: hiltonvet@gmail.com

Clinic Name: Hilton Veterinary Hospital
Clinic Address: 251 East Avenue
Hilton, NY 14468
Phone: (585) 392-2937
Fax: (585) 392-5417

Patient Information

Client: Warner, Jill
Patient Name: Willow
Reg. Name:
PennHIP Num: 173128
Species: Canine
Date of Birth: 25 Apr 2021
Sex: Female
Date of Study: 02 May 2022
Date of Report: 10 May 2022

Tattoo Num:
Patient ID: 13025-21
Registration Num:
Microchip Num: 956000014373243
Breed: MIXED BREED
Age: 13 months
Weight: 49 lbs/22.2 kgs
Date Submitted: 06 May 2022

Findings

Distraction Index (DI): Right DI = 0.35, Left DI = 0.38.
Osteoarthritis (OA): **No radiographic evidence of OA for either hip.**
Cavitation/Other Findings: No cavitation present.

Interpretation

Distraction Index (DI): The laxity ranking is based on the hip with the greater laxity (larger DI). In this case the DI used is 0.38.

OA Risk Category: The DI is between 0.31 and 0.49. This patient is at mild risk for hip OA.

Distraction Index Chart:



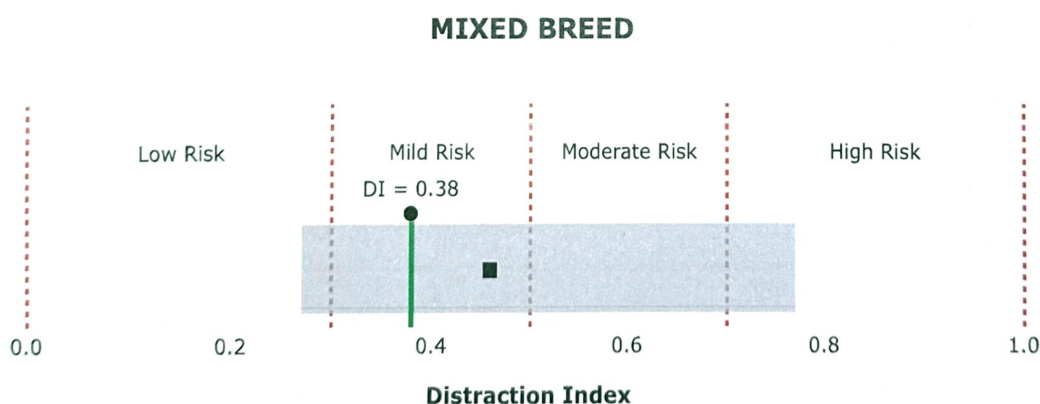

BREED STATISTICS: This interpretation is based on a cross-section of 11456 canine patients of the MIXED BREED breed in the AIS PennHIP database. The gray strip represents the central 90% range of DIs (0.27 - 0.77) for the breed. The breed average DI is 0.46 (solid square). The patient DI is the solid circle (0.38).

SUMMARY: The degree of laxity (DI = 0.38) falls within the central 90% range of DIs for the breed. This amount of hip laxity places the hip at a mild risk to develop hip OA. **No radiographic evidence of OA for either hip.**