

AMERICAN HUMANE SOCIETY

RESCUE. CARE. PROTECT.

CASE #: 26-3P2-00035

ANIMAL NAME/#: #13

SPECIES/BREED/GENDER: Equine / Appaloosa Cross / Female / Sorrel Appaloosa

DATE/TIME: 9-4-2026

LOCATION: 7688 PR 37, Lakehills, TX, 78063

PHOTOS/VIDEOS BY: Dr. D

MISC: BCS 3/9, pot belly, hernia

EQUINE EXAM FORM

CASE #: 26JP-00035 DATE: 8-4-26 TIME: _____

HORSE ID# 13

EXAMINING VETERINARIAN: Smith LOCATION: _____

BRAND/TATTOO/MICROCHIP: _____ GENDER: F COLOR: Sound apr

MARKINGS: for blanket SCARS: _____

AGE: 3-4 mo ☐ check if estimated BREED: Appy X ☐ check if estimated

BODY CONDITION SCORE (1-9): 3 WEIGHT: 300 # ☐ weight tape estimate HEIGHT: _____ h

BEHAVIOR (docile, aggressive, compulsive, manic): _____

PHYSICAL EXAMINATION NOTES:

Subjective: bright alert responsive dull depressed

Objective: T 101.2 P 80bpm R 1 Lumen hydration status

Cardiovascular: pink MM CRT <2 sec heart auscultation

Respiratory: nostrils lung auscultation 1 hantmer

Eyes: ophthalmic exam

Ears: pinna

Lymph Nodes: submandibular LN

Integument: skin multiple scar on body halcoat

Wounds

Hooves

Musculoskeletal: joints digital pulses lameness

Neurologic: mentation (bright, obtunded/lethargic, stuporous, comatose) cranial nerves

GI: Mouth/Oral exam abd. Auscultation manure

Genitourinary: external genitalia umbilical hernia urine if mare: pregnancy

Suspect

Collected: ☐ Coggins ☐ Chem ☐ CBC ☐ Fecal ☐ Estrus noticed

Other diagnostics:

Assessment:

Plan/Treatment:

ENVIRONMENT NOTES (circle condition or describe, as appropriate):

*deworm - Fenbendazole
appropriate feed*

AMERICAN HUMANE
SOCIETY RESCUE. CARE. PROTECT.

CASE #: 26-3P2-00035

ANIMAL NAME/#: #13

SPECIES/BREED/GENDER: Equine / Appaloosa Cross / Female / Saddle Appaloosa

DATE/TIME: 9-4-2026

LOCATION: 7688 PR 37, Lakehills, TX, 78063

PHOTOS/VIDEOS BY: Dr. D

MISC: BCS 3/9, pot belly, hernia



09/04/2026 17:46

State's
Exhibit:

13b

09/04/2026 17:46

State's
Exhibit: 13c





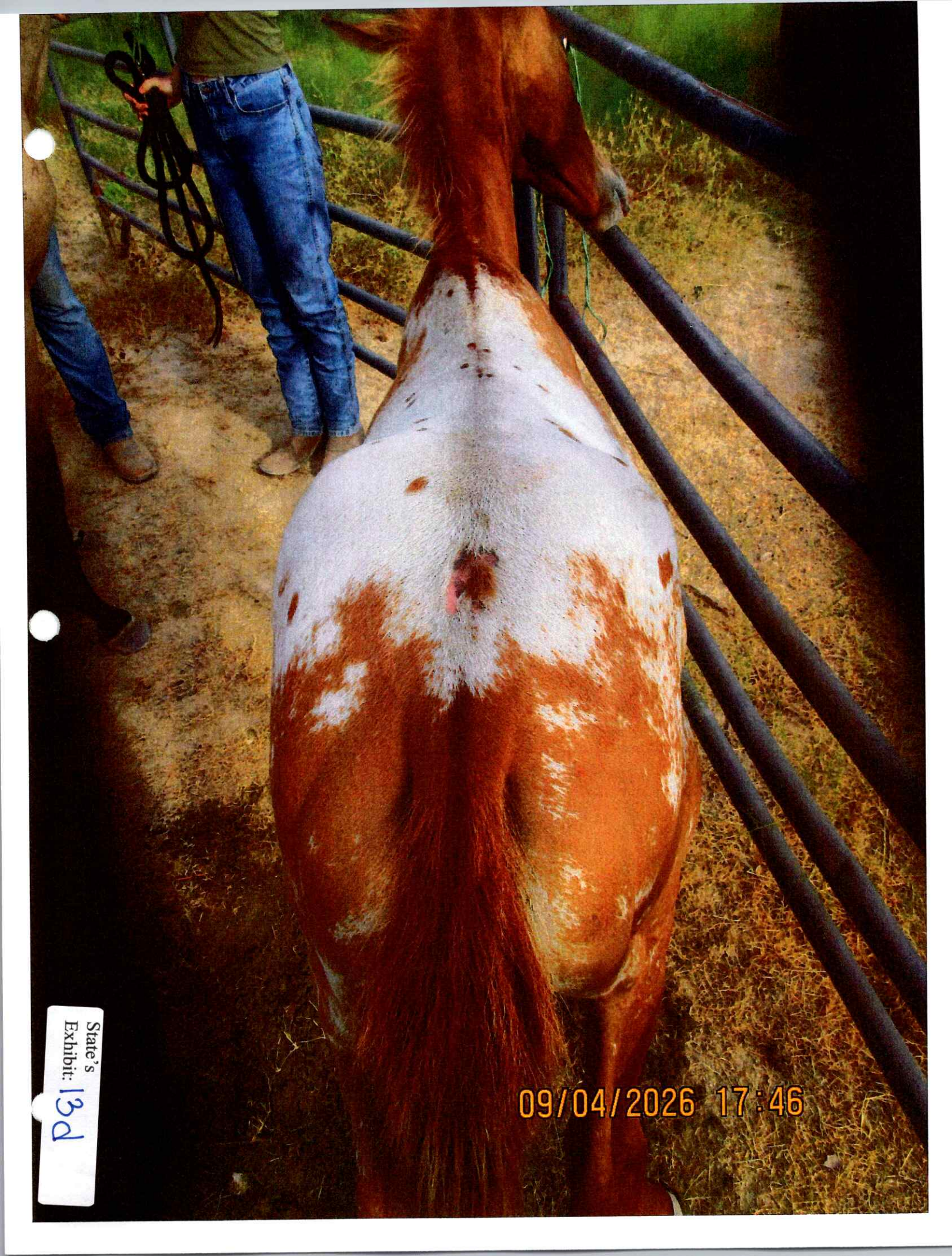

09/04/2026 17:46

State's
Exhibit: 13d

Animal ID #13: Appalossa X, 3-4 m, F, Sorrel with blanket LF/RF/LH sock (photos 2140-2144)

Mentation: BAR

BCS: 3/9

HR: 80 bpm

Resp: Increased harshness

MM: pink, moist

CRT: <2 sec

Temp: 101.2

GI: Sounds present all 4 quadrants

Skin: Multiple abrasions on body and legs

Lameness: none noted

Umbilical hernia present

Nursing on #12

Treatments: dewormed with 300# dose of Ivermectin

Recommendations:

Fecal analysis

Appropriate quality and quantity of feedstuff

Vaccinate in 4 weeks