

AMERICAN HUMANE SOCIETY

RESCUE. CARE. PROTECT.

CASE #: 26-SP2-00035

ANIMAL NAME/#: #17

SPECIES/BREED/GENDER: Equine / Quarter Horse / Female / Sorrel

DATE/TIME: 9-4-2026

LOCATION: 7688 PR 37, Lakehills, TX, 78063

PHOTOS/VIDEOS BY: Dr. D

MISC: BCS 1/9, bad teeth, rain rot, left eye - small, non-visual, infected,
needs to be removed, pot belly, multiple scars across body



State's
Exhibit:

17

EQUINE EXAM FORM

CASE #: 26-SP2-00035 DATE: 8-4-26 TIME: _____

HORSE ID# 17

EXAMINING VETERINARIAN: JMW LOCATION: _____

BRAND/TATTOO/MICROCHIP: _____ GENDER: F COLOR: sooty

MARKINGS: B1021 LH/RH/LT/RF JWH SCARS: _____

AGE: 22y ☐ check if estimated BREED: QH ☐ check if estimated

BODY CONDITION SCORE (1-9): 1 WEIGHT: 700 # ☐ weight tape estimate HEIGHT: _____ h

BEHAVIOR (docile, aggressive, compulsive, manic): docile

PHYSICAL EXAMINATION NOTES:

Subjective: bright alert responsive dull depressed quiet

Objective: T P 48 bpm R clear hydration status

Cardiovascular: pm MM CRT 2 LVL heart auscultation

Respiratory: nostrils lung auscultation

Eyes: ophthalmic exam LE eye small, non visual to be enucleated

Ears: pinna

Lymph Nodes: submandibular LN

Integument: skin hair not multiple scars on body haircoat

Wounds

Hooves long

Musculoskeletal: joints digital pulses lameness

Neurologic: mentation (bright, obtunded/lethargic, stuporous, comatose) cranial nerves

GI: Mouth/Oral exam neck dental abd. Auscultation manure

Genitourinary: external genitalia possible UTE from perineal confirmation urine If mare: pregnancy

Suspect

Collected: ☒ Coggins ☐ Chem ☐ CBC ☐ Fecal ☐ Estrus noticed

Other diagnostics:

Assessment:

Plan/Treatment:

ENVIRONMENT NOTES (circle condition or describe, as appropriate):

Soremer dental appropriate feed eye enucleation hair not
VFWRW F/R Rdu Fwmm



AMERICAN HUMANE
SOCIETY AMERICAN HUMANE SOCIETY

CASE #: 25-782-0035

ANIMAL NAME: 017

SPECIES/BREED/GENDER: Equine / Quarter Horse / Female / Sore

DATE/TIME: 7-15-2025

LOCATION: 7488 PR. ST, Lakeland, FL, 34063

PHOTOS/VIDEOS BY: Dr. D

MSC: BCS 1/4, bad teeth, rain rot, left eye - small, non-vision, infected, needs to be removed, pot-bellied, multiple scars across body

State's
Exhibit: 17h





State's

Exhibit:

17K







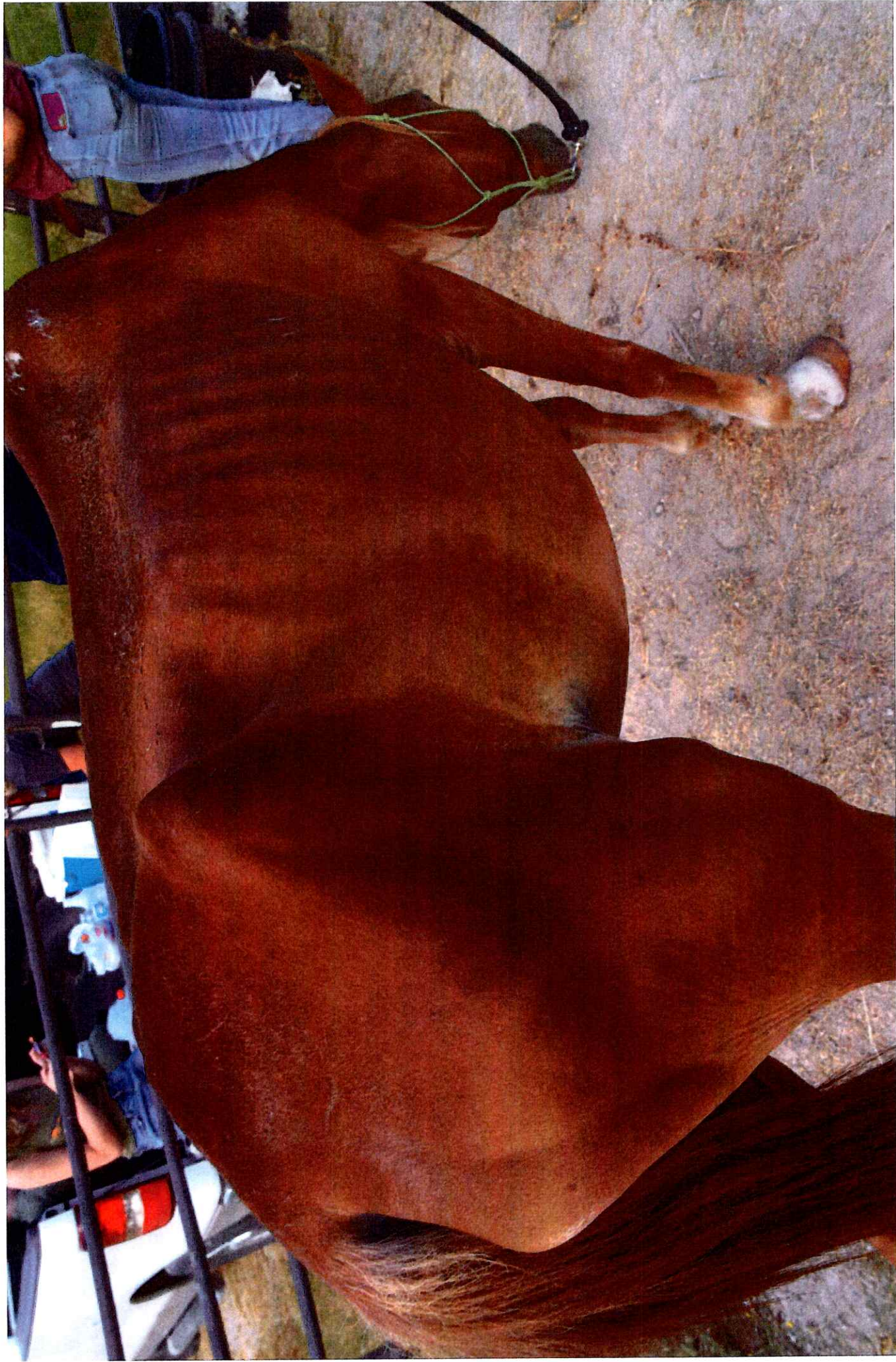

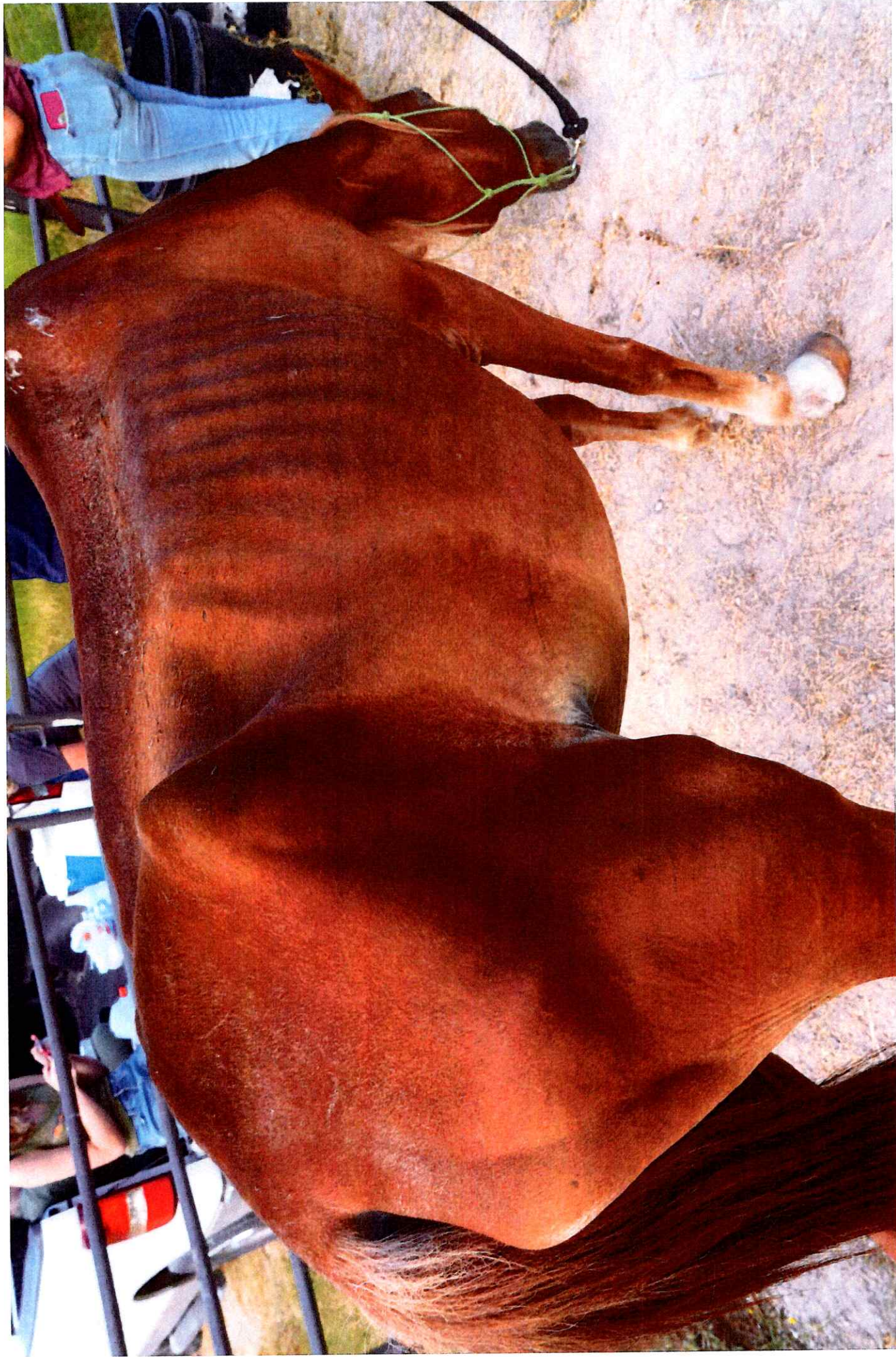

State's

Exhibit:

17p



State's
Exhibit: 179

Animal ID #17: QH, 22 yo, F, Sorrel with Blaze, LH/RH/LF/RF sock (photos 456-468)

Mentation: QAR, Docile

BCS: 1/9

HR: 48 bpm

Resp: clear

MM: pink, moist

CRT: <2 sec

GI: sounds present all 4 quadrants

Skin: rain rot, multiple scars and abrasions on body and head

Teeth: painful on external palpation of cheek

Eyes: Left eye, corneal ulcer scar and eye smaller, suspect non-visual with left eye, purulent discharge present

Hooves: long

Urinary tract: possible UTI due to perineal confirmation

Treatments: VETERA Gold, Rabies, Coggins, Dewormed with 750# dose of Ivermectin paste

Recommendations:

Fecal analysis

Enucleation of Left eye

Possible antibiotics topical and oral to treat rain rot, Oral or injectable antibiotics for suspected UTI

Farrier

Dental

Appropriate quality and quantity of feedstuff