

**AMERICAN HUMANE
SOCIETY** RESCUE. CARE. PROTECT.

CASE #: 26-JP2

ANIMAL NAME/#: 71

SPECIES/BREED/GENDER: Sulcata Tortoise

DATE/TIME: 09/04/2024 5:46pm

LOCATION: 7688 Park Road 37 Lakehills, TX 78063

PHOTOS/VIDEOS BY: Dr. T. Hadley

MISC: middle of (P) carapace scutes indented and old/healed wound,

(L) caudal carapace missing part of shell appears old/healed,

(L) ventral carapace missing part of shell appears old/healed,

Bas 4/9



State's
Exhibit:

71

AMERICAN HUMANE SOCIETY ANIMAL CARE PHOTO

CASE # 09-04-2026

ANIMAL NUMBER _____

SPECIES/RECEIVED FROM _____

DATE/TIME 09/04/2026 17:47

LOCATION 2615 30th Street SW, Loveland, CO 80532

PHOTOGRAPHED BY Dr. T. H. H. H.

NOTE: In case of animal death, carcass and associated organs, blood, and tissues should be kept in a cool, moist environment until disposed of properly.



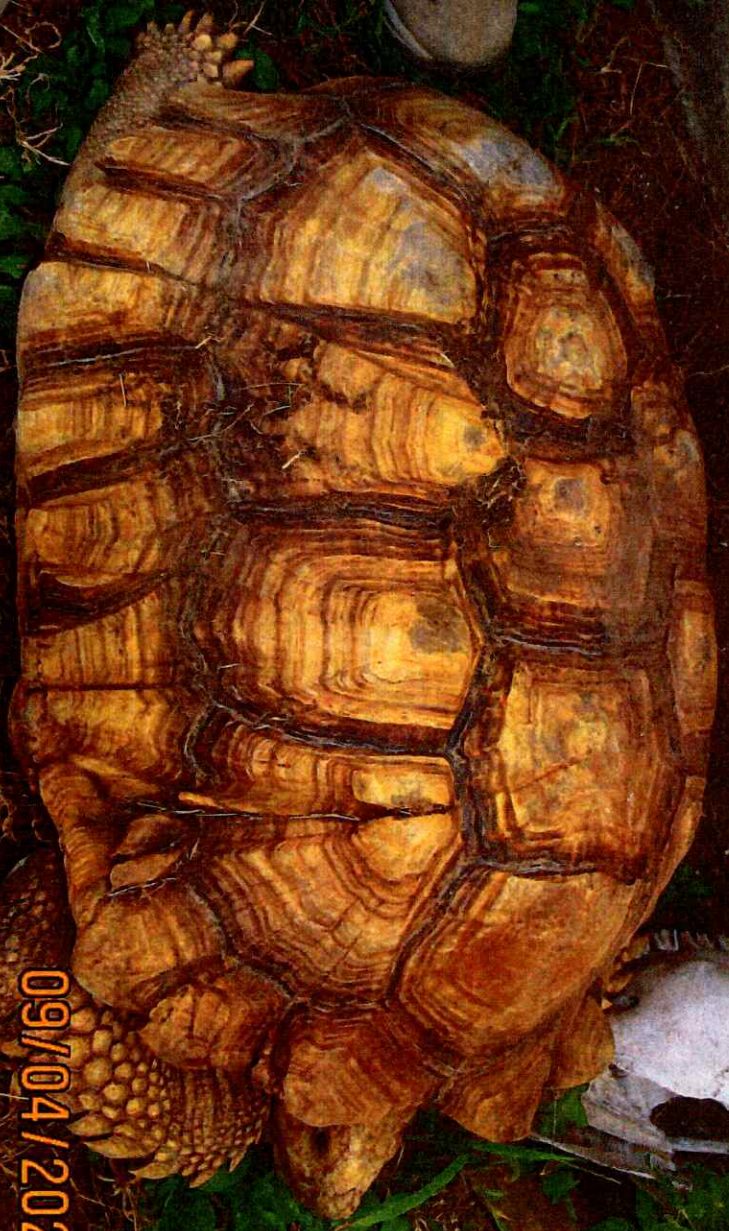

09/04/2026 17:47

State's
Exhibit: 71a

912

09/04/2026 17:48

State's
Exhibit:

71c



CASE #: 26-502

ANIMAL NAME/#: 71

SPECIES/BREED/GENDER: Galapagos Tortoise

DATE/TIME: 09/04/2026 5:46pm

LOCATION: 7688 Park Road 37 Lakehill, TX 78093

PHOTOS/VIDEOS BY: Dr. T. Hadley

MISC: Middle of @carapace scales indented and old/healed wound,

@ventral carapace missing part of shell appears old/healed,

Age ~119

09/04/2026 17:48

09/04/2026 17:48

State's
Exhibit:

718

AMERICAN SOCIETY OF MANE
CASE # 1-102
Animal Name:
Breed:
Date of Birth:
Date of Exam:
Location:
Examiner:
Examiner's License:
Examiner's Title:
Examiner's Address:
Examiner's Phone:
Examiner's Email:
Examiner's Signature:
Examiner's Title:
Examiner's Address:
Examiner's Phone:
Examiner's Email:

09/04/2026 17:48

State's
Exhibit: 71e

Animal ID: **71**, sulcata tortoise, age/sex unknown

Mentation: BAR

Body Condition Score: 4/9

Heart Rate: NA

Respiration: WNL

Mucous Membranes: WNL

Gastrointestinal: WNL

Oral Cavity: WNL

Musculoskeletal: WNL

Skin: indented scutes (healed lesion) in middle of right carapace, left caudal carapace missing part of shell-suspect old injury, left cranial carapace missing part of shell-suspect old injury

Ears: WNL

Eyes: WNL

Nares: WNL

Treatment & Testing Recommendations:

Clean water environment always

Appropriate diet for this species

Blood work (complete blood count & chemistry panel)

Whole body radiographs (x-rays)

Ultrasound coelomic cavity

Fecal ova and parasites screening test