

**General Anatomica Directions;
"Cube"**

Cranial



Caudal

*
These terms are standart when describing the "corpus".
However, anatomical directions can vary in position or
complexity depending on the specific structure or region
being described.



**Anatomical
Directions**

Partes Corporis
"Horse"

Cranial



Caudal



**Partes
Corporis**

General Anatomica Directions;

"Horse"

Cranial



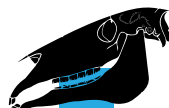

Caudal

*
These terms are standart when describing the "corpus".
However, anatomical directions can vary in position or
complexity depending on the specific structure or region
being described.



**Anatomical
Directions**

Interactive 3d model of;

Cranial



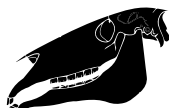

Craniolateral



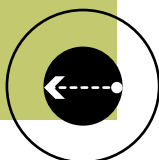

Craniomedial



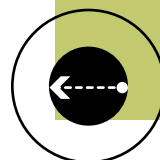

Lateral



Medial



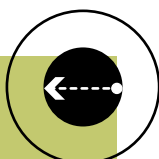

Caudolateral



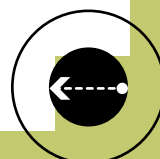

Caudomedial



Caudal



Skeleton equi

Interactive 3d model of;

Cranial



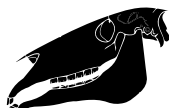

Craniolateral



Craniomedial



Lateral



Medial



Caudolateral



Caudomedial

Caudal



**Ossa membri
thoracici
(Equus Caballus)**

Interactive 3d model of;

Cranial



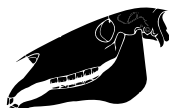

Craniolateral



Craniomedial



Lateral



Medial



Caudolateral



Caudomedial

Caudal

**Ossa membri
pelvini
(Equus Caballus)**

Interactive 3d model of;



Craniolateral



Craniomedial



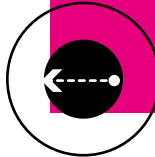

Lateral



Medial



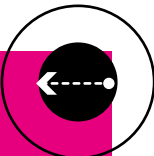

Caudolateral

Caudomedial

Vertebrae
(*Equus caballus*)

Interactive 3d model of;



Craniolateral



Craniomedial



Lateral



Medial



Caudolateral



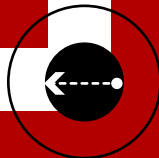

Caudomedial



Caudal



**Vertebrae
cervicales
(Equus caballus)**

Interactive 3d model of;



Craniolateral



Craniomedial



Lateral



Medial



Caudolateral

Caudomedial



**Vertebrae
thoracales
(Equus caballus)**

Interactive 3d model of;



Craniolateral



Craniomedial



Lateral



Medial



Caudolateral



Caudomedial



*Vertebrae
lumbales
(Equus caballus)*

Interactive 3d model of;

Cranial



Craniolateral



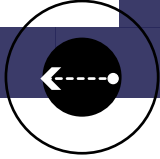

Craniomedial



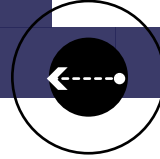

Lateral



Medial



Caudolateral



Caudomedial

Caudal



Scapula
(Equus caballus)

Interactive 3d model of;

Cranial



Craniolateral



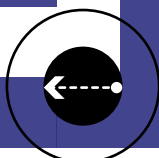

Craniomedial



Lateral



Medial



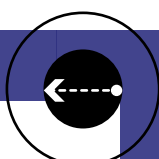

Caudolateral



Caudomedial

Caudal



Humerus
(Equus caballus)

Interactive 3d model of;

Cranial



Craniolateral



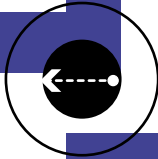

Craniomedial



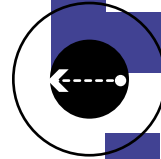

Lateral



Medial



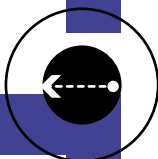

Caudolateral



Caudomedial

Caudal



Antebrachium
(Equus caballus)

Interactive 3d model of;

Dorsal

Cranial



Craniolateral

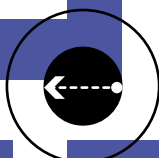

Craniomedial

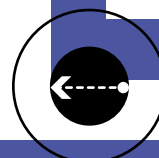

Lateral

Medial



Caudolateral



Caudomedial



Palmar

Caudal

*
In distal limbs (carpus/tarsus and beyond), the terms
"dorsal/palmar (forelimb)" and "dorsal/plantar (hindlimb)"
are used instead of "cranial/caudal".

Ossa metacarpi
II-IV
(Equus caballus)

Cranial



Craniolateral

Craniomedial

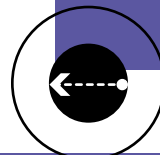

Lateral

Medial



Caudolateral



Caudomedial



Palmar
Caudal

*
In distal limbs (carpus/tarsus and beyond), the terms
"dorsal/palmar (forelimb)" and "dorsal/plantar (hindlimb)"
are used instead of "cranial/caudal".



Ossa carpi
(Equus caballus)

Interactive 3d model of;

Cranial



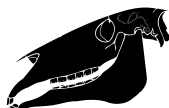

Craniolateral

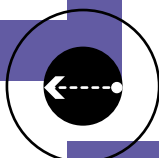

Craniomedial

Lateral

Medial



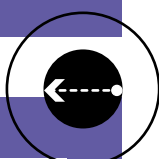

Caudolateral



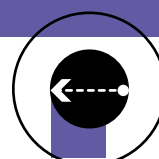

Caudomedial



Palmar
Caudal

*
In distal limbs (carpus/tarsus and beyond), the terms
"dorsal/palmar (forelimb)" and "dorsal/plantar (hindlimb)"
are used instead of "cranial/caudal".



Phalanx distalis
(Equus caballus)

Interactive 3d model of;

Cranial



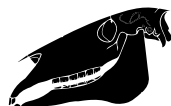

Craniolateral



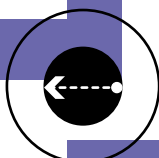

Craniomedial



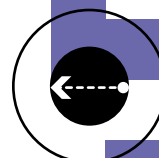

Lateral



Medial



Caudolateral



Caudomedial



Palmar
Caudal

*
In distal limbs (carpus/tarsus and beyond), the terms
"dorsal/palmar (forelimb)" and "dorsal/plantar (hindlimb)"
are used instead of "cranial/caudal".

Phalanx media
(Equus caballus)

Cranial



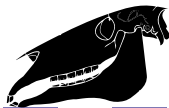

Craniolateral



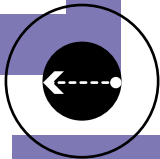

Craniomedial



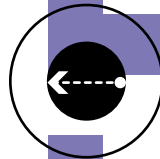

Lateral



Medial



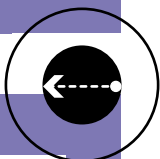

Caudolateral



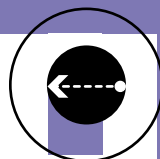

Caudomedial



Palmar
Caudal

*
In distal limbs (carpus/tarsus and beyond), the terms
"dorsal/palmar (forelimb)" and "dorsal/plantar (hindlimb)"
are used instead of "cranial/caudal".



Phalanx proximalis
(Equus caballus)

Interactive 3d model of;



Craniolateral



Craniomedial



Lateral



Medial



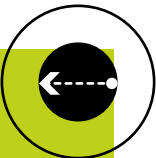

Caudolateral



Caudomedial



Caudal

Sacrum
(*Equus caballus*)

Interactive 3d model of;



Craniolateral



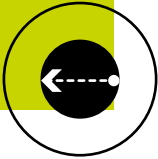

Craniomedial



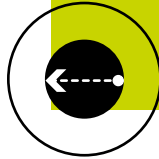

Lateral



Medial



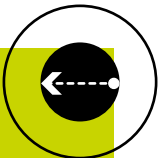

Caudolateral



Caudomedial

Caudal

Ossa oxarium
(*Equus caballus*)

Interactive 3d model of;



Craniolateral



Craniomedial



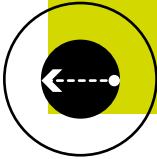

Lateral



Medial



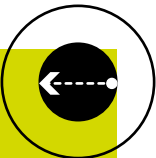

Caudolateral



Caudomedial



Caudal



Femur
(Equus caballus)



Craniolateral



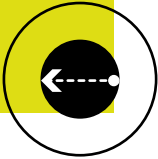

Craniomedial



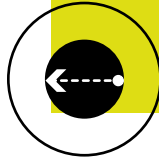

Lateral



Medial



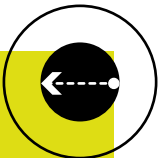

Caudolateral



Caudomedial



Patella
(*Equus caballus*)

Interactive 3d model of;

Cranial



Craniolateral



Craniomedial



Lateral



Medial



Caudolateral



Caudomedial

Caudal



**Fibula et tibia
(Equus caballus)**



Craniolateral



Craniomedial



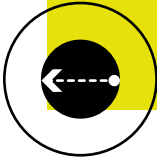

Lateral



Medial



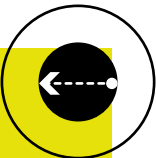

Caudolateral



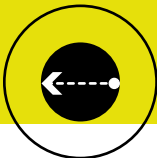

Caudomedial



Calcaneus
(*Equus caballus*)

*
In distal limbs (carpus/tarsus and beyond), the terms
"dorsal/palmar (forelimb)" and "dorsal/plantar (hindlimb)"
are used instead of "cranial/caudal".



Craniolateral



Craniomedial



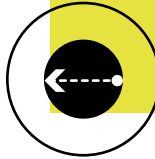

Lateral



Medial



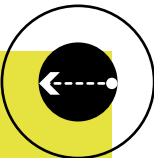

Caudolateral



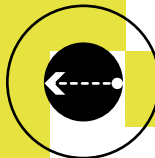

Caudomedial



*
In distal limbs (carpus/tarsus and beyond), the terms "dorsal/palmar (forelimb)" and "dorsal/plantar (hindlimb)" are used instead of "cranial/caudal".

Talus
(Equus caballus)

Interactive 3d model of;



Craniolateral



Craniomedial



Lateral



Medial



Caudolateral



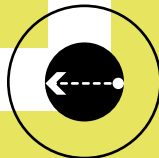

Caudomedial



*
In distal limbs (carpus/tarsus and beyond), the terms "dorsal/palmar (forelimb)" and "dorsal/plantar (hindlimb)" are used instead of "cranial/caudal".

**Os tarsi centrale
(Equus caballus)**

Interactive 3d model of;



Craniolateral



Craniomedial



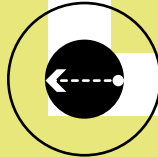

Lateral



Medial



Caudolateral



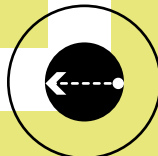

Caudomedial



*
In distal limbs (carpus/tarsus and beyond), the terms "dorsal/palmar (forelimb)" and "dorsal/plantar (hindlimb)" are used instead of "cranial/caudal".



Os tarsale tertium
(*Equus caballus*)

Interactive 3d model of;

Dorsal
Cranial



Craniolateral



Craniomedial



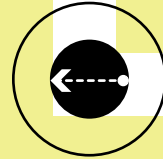

Lateral



Medial



Caudolateral



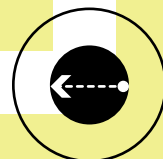

Caudomedial



Plantar
Caudal

*
In distal limbs (carpus/tarsus and beyond), the terms "dorsal/palmar (forelimb)" and "dorsal/plantar (hindlimb)" are used instead of "cranial/caudal".

**Os tarsale
primum et secundum
(Equus caballus)**

Interactive 3d model of;



Craniolateral



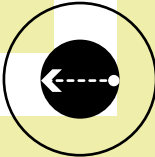

Craniomedial



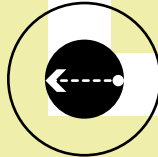

Lateral



Medial



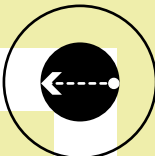

Caudolateral



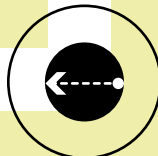

Caudomedial



*
In distal limbs (carpus/tarsus and beyond), the terms
"dorsal/palmar (forelimb)" and "dorsal/plantar (hindlimb)"
are used instead of "cranial/caudal".



Os tarsale quartum
(Equus caballus)



Craniolateral



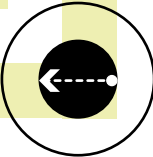

Craniomedial



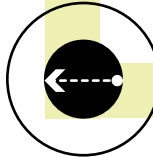

Lateral



Medial



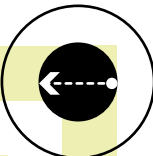

Caudolateral



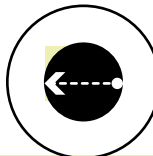

Caudomedial



*
In distal limbs (carpus/tarsus and beyond), the terms "dorsal/palmar (forelimb)" and "dorsal/plantar (hindlimb)" are used instead of "cranial/caudal".



Phalanx proximalis
(membri pelvini)
(Equus caballus)



Craniolateral



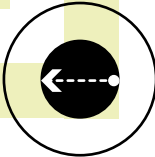

Craniomedial



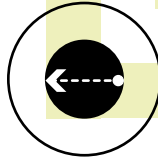

Lateral



Medial



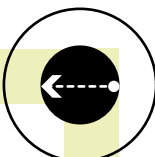

Caudolateral



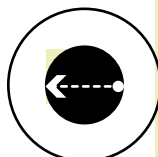

Caudomedial



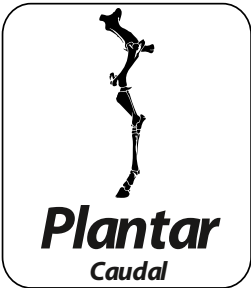

*
In distal limbs (carpus/tarsus and beyond), the terms "dorsal/palmar (forelimb)" and "dorsal/plantar (hindlimb)" are used instead of "cranial/caudal".



Phalanx media
(membri pelvini)
(*Equus caballus*)



Craniolateral



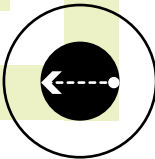

Craniomedial



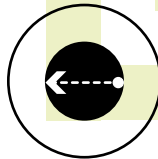

Lateral



Medial



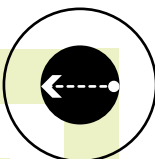

Caudolateral



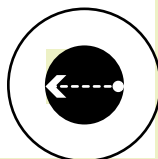

Caudomedial

*
In distal limbs (carpus/tarsus and beyond), the terms "dorsal/palmar (forelimb)" and "dorsal/plantar (hindlimb)" are used instead of "cranial/caudal".

Phalanx distalis
(membri pelvini)
(Equus caballus)

Interactive 3d model of;



Craniolateral



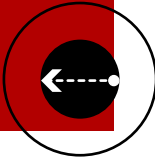

Craniomedial



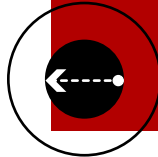

Lateral



Medial



Caudolateral

Caudomedial

Atlas
(Equus Caballus)

Interactive 3d model of;



Craniolateral



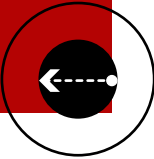

Craniomedial



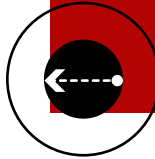

Lateral



Medial



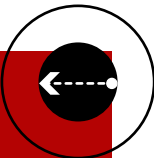

Caudolateral



Caudomedial

Axis
(*Equus caballus*)

Interactive 3d model of;



Craniolateral



Craniomedial



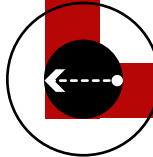

Lateral



Medial



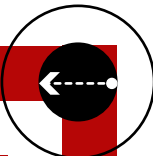

Caudolateral



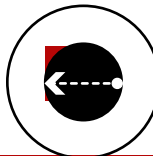

Caudomedial



Caudal



***Vertebra cervicalis
III (c3)
(Equus caballus)***

Interactive 3d model of;

Cranial



Craniolateral



Craniomedial



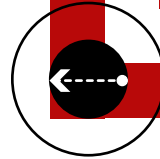

Lateral



Medial



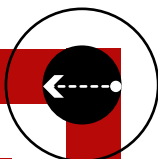

Caudolateral



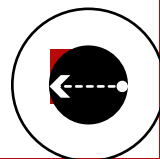

Caudomedial

Caudal

**Vertebrae cervicalis
IV (c4)
(Equus caballus)**

Interactive 3d model of;



Craniolateral



Craniomedial



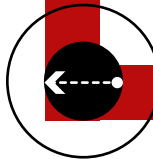

Lateral



Medial



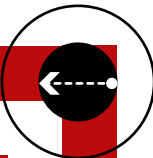

Caudolateral



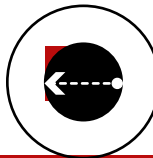

Caudomedial



**Vertebrae cervicalis
V (c5)
(Equus caballus)**

Interactive 3d model of;

Cranial



Craniolateral



Craniomedial



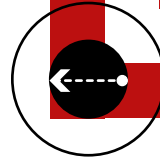

Lateral



Medial



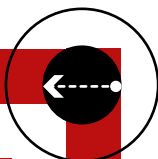

Caudolateral



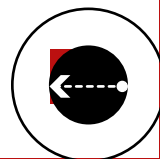

Caudomedial

Caudal



**Vertebrae cervicalis
VI (c6)
(Equus caballus)**

Interactive 3d model of;

Cranial



Craniolateral



Craniomedial



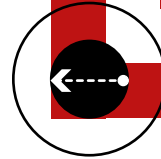

Lateral



Medial



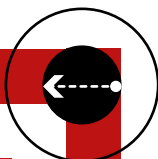

Caudolateral



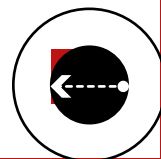

Caudomedial

Caudal



**Vertebrae cervicalis
VII (c7)
(Equus caballus)**

Interactive 3d model of;

Cranial



Craniolateral



Craniomedial



Lateral



Medial



Caudolateral



Caudomedial

Caudal

**Vertebrae
thoracica I (t1)
(Equus caballus)**

Interactive 3d model of;



Craniolateral



Craniomedial



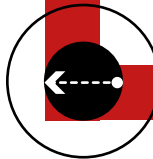

Lateral



Medial



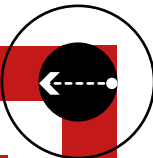

Caudolateral



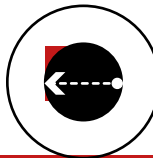

Caudomedial



Caudal

**Vertebrae
Thoracica II (t2)
(Equus Caballus)**

Interactive 3d model of;



Craniolateral



Craniomedial



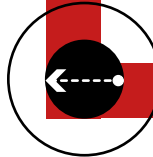

Lateral



Medial



Caudolateral



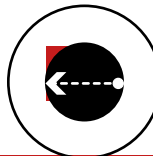

Caudomedial



Caudal



**Vertebrae
thoracica III (t3)
(Equus caballus)**

Interactive 3d model of;

Cranial



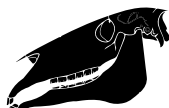

Craniolateral



Craniomedial



Lateral



Medial



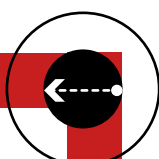

Caudolateral



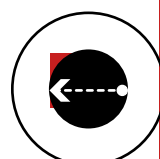

Caudomedial

Caudal



**Vertebrae
thoracica IV (t4)
(Equus caballus)**

Interactive 3d model of;

Cranial



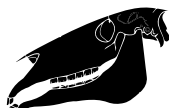

Craniolateral



Craniomedial



Lateral



Medial



Caudolateral



Caudomedial

Caudal



**Vertebrae
thoracica V (t5)
(Equus caballus)**

Interactive 3d model of;

Cranial



Craniolateral



Craniomedial



Lateral



Medial



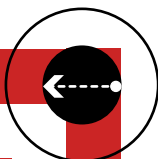

Caudolateral



Caudomedial

Caudal



**Vertebrae
thoracica VI (t6)
(Equus caballus)**

Interactive 3d model of;

Cranial



Craniolateral



Craniomedial



Lateral



Medial



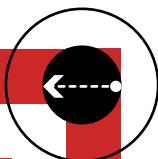

Caudolateral



Caudomedial

Caudal

**Vertebrae
thoracica VII (t7)
(Equus caballus)**

Interactive 3d model of;



Craniolateral



Craniomedial



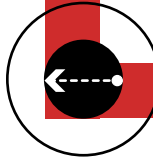

Lateral



Medial



Caudolateral



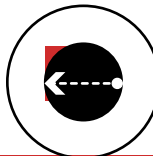

Caudomedial



Caudal



**Vertebrae
thoracica VIII (t8)
(Equus caballus)**

Interactive 3d model of;

Cranial



Craniolateral



Craniomedial



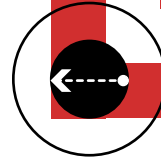

Lateral



Medial



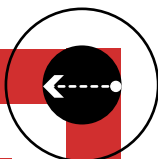

Caudolateral



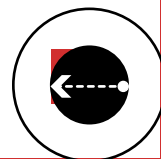

Caudomedial

Caudal

**Vertebrae
thoracica IX (t9)
(Equus caballus)**

Interactive 3d model of;



Craniolateral



Craniomedial



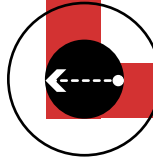

Lateral



Medial



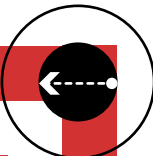

Caudolateral



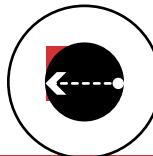

Caudomedial



Caudal



**Vertebrae
thoracica X (t10)
(Equus caballus)**

Interactive 3d model of;

Cranial



Craniolateral



Craniomedial



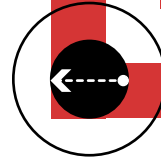

Lateral



Medial



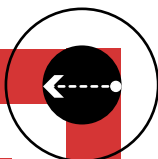

Caudolateral



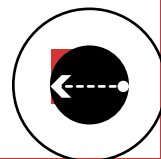

Caudomedial

Caudal



**Vertebrae
thoracica XI (t11)
(Equus caballus)**

Interactive 3d model of;

Cranial



Craniolateral



Craniomedial



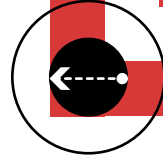

Lateral



Medial



Caudolateral



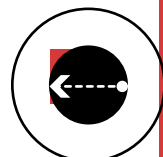

Caudomedial

Caudal



**Vertebrae
thoracica XII (t12)
(Equus caballus)**

Interactive 3d model of;

Cranial



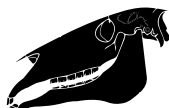

Craniolateral



Craniomedial



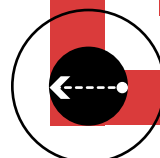

Lateral



Medial



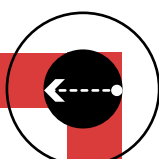

Caudolateral



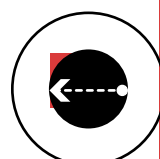

Caudomedial

Caudal



**Vertebrae
thoracica XIII (t13)
(Equus caballus)**

Interactive 3d model of;

Cranial



Craniolateral



Craniomedial



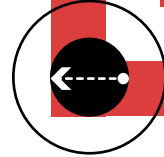

Lateral



Medial



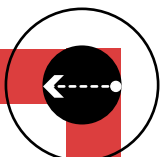

Caudolateral



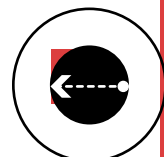

Caudomedial

Caudal



**Vertebrae
thoracica XIV (t14)
(Equus caballus)**

Interactive 3d model of;

Cranial



Craniolateral



Craniomedial



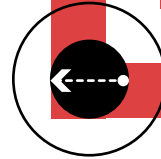

Lateral



Medial



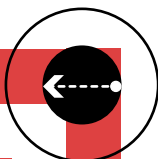

Caudolateral



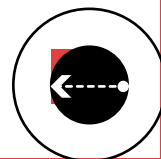

Caudomedial

Caudal



**Vertebrae
thoracica XV (t15)
(Equus caballus)**

Interactive 3d model of;

Cranial



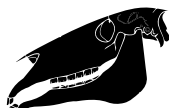

Craniolateral



Craniomedial



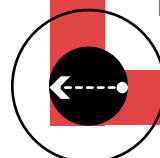

Lateral



Medial



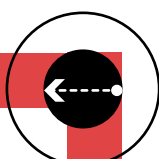

Caudolateral



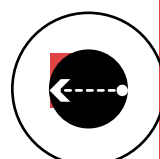

Caudomedial

Caudal



**Vertebrae
thoracica XVI (t16)
(Equus caballus)**

Interactive 3d model of;

Cranial



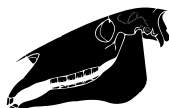

Craniolateral



Craniomedial



Lateral



Medial



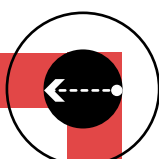

Caudolateral



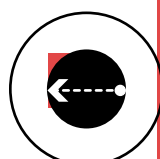

Caudomedial

Caudal

**Vertebrae
thoracica XVII (t17)
(Equus caballus)**

Interactive 3d model of;



Craniolateral



Craniomedial



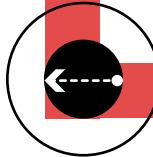

Lateral



Medial



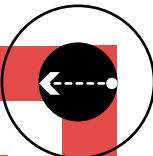

Caudolateral



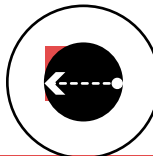

Caudomedial

Caudal



**Vertebrae
thoracica XVIII (t18)
(Equus caballus)**

Interactive 3d model of;



Craniolateral



Craniomedial



Lateral



Medial



Caudolateral



Caudomedial

Caudal

**Vertebrae
lumbales I (l1)
(Equus caballus)**

Interactive 3d model of;



*Cranio***lateral**



*Cranio***medial**



Lateral



Medial



Caudolateral



Caudomedial



Caudal

**Vertebrae
lumbales II (l2)**
(Equus caballus)

Interactive 3d model of;



Craniolateral



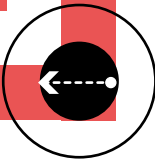

Craniomedial



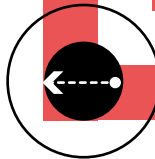

Lateral



Medial



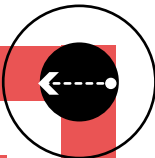

Caudolateral



Caudomedial

Caudal

**Vertebrae
lumbales III (I3)
(Equus caballus)**

Interactive 3d model of;



Craniolateral



Craniomedial



Lateral



Medial



Caudolateral



Caudomedial

Caudal

**Vertebrae
lumbales IV (l4)
(Equus caballus)**

Interactive 3d model of;



Craniolateral



Craniomedial



Lateral



Medial



Caudolateral



Caudomedial

Caudal

**Vertebrae
lumbales V (l5)
(Equus caballus)**

Interactive 3d model of;



*Cranio**lateral***



*Cranio**medial***



Lateral



Medial



*Caudo**lateral***



*Caudo**medial***



Caudal



**Vertebrae
lumbales VI (l6)
(Equus caballus)**

Interactive 3d model of;

Rostral



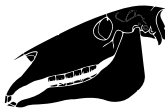

Craniolateral



Craniomedial



Lateral



Medial



Caudolateral



Caudomedial

Caudal



Cranium
(*Equus caballus*)

Interactive 3d model of;

Cranial



Craniolateral



Craniomedial



Lateral



Medial



Caudolateral



Caudomedial

Caudal



Ossa hyoidea
(*Equus caballus*)

Interactive 3d model of;

Rostral



Craniolateral



Craniomedial



Lateral



Medial



Caudolateral



Caudomedial

Caudal

Mandibula
(*Equus caballus*)

Interactive 3d model of;



*Cranio**lateral***



*Cranio**medial***



Lateral



Medial



Caudolateral



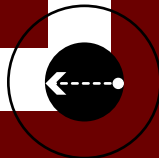

Caudomedial

Caudal

*Costae l
dexter
(Equus caballus)*

Interactive 3d model of;



Craniolateral



Craniomedial



Lateral



Medial



Caudolateral



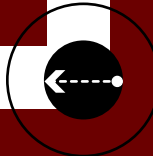

Caudomedial

Caudal

**Costae IX
dexter
(Equus caballus)**

Interactive 3d model of;



Craniolateral



Craniomedial



Lateral



Medial



Caudolateral



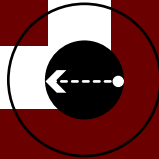

Caudomedial



Caudal

**Costae XVIII
dexter
(Equus caballus)**

Cranial



Craniolateral



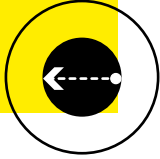

Craniomedial



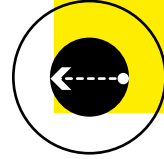

Lateral



Medial



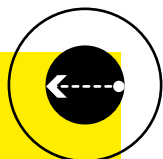

Caudolateral



Caudomedial



Caudal

*
In distal limbs (carpus/tarsus and beyond), the terms
"dorsal/palmar (forelimb)" and "dorsal/plantar (hindlimb)"
are used instead of "cranial/caudal".



Ossa tarsi
(*Equus caballus*)



Craniolateral



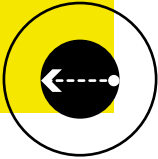

Craniomedial



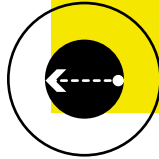

Lateral



Medial



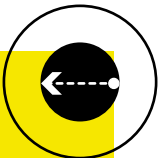

Caudolateral



Caudomedial



*
In distal limbs (carpus/tarsus and beyond), the terms "dorsal/palmar (forelimb)" and "dorsal/plantar (hindlimb)" are used instead of "cranial/caudal".



Os metatarsale
(Equus caballus)