

	Complications for Different Approaches	
	Presente <mark>r Name: Lawrence E. Tabon</mark> e	
	As previously disclosed, these are the companies with which I have a financial or other relationship(s):	
	Company Name(s) Nature of Relationship(s)	
	None N/A	
₩		

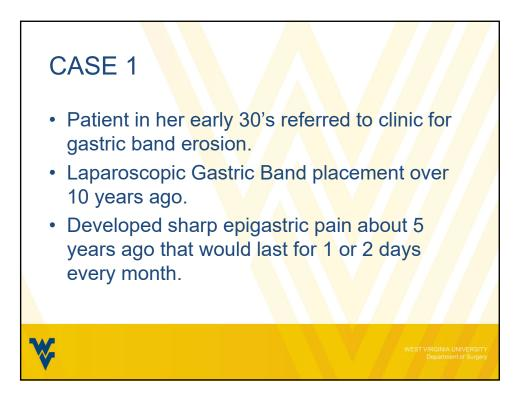

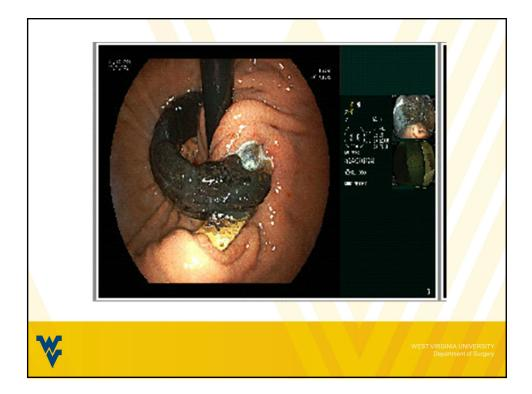

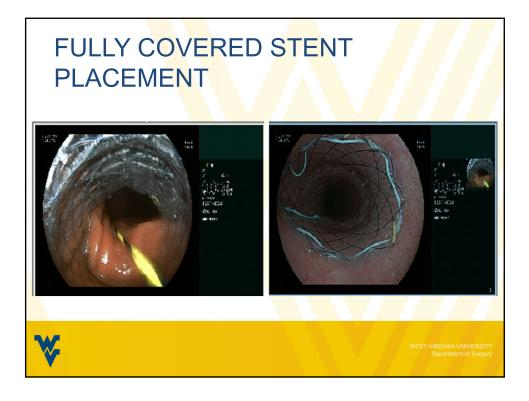

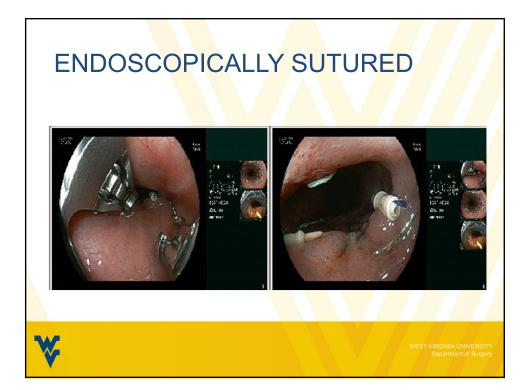

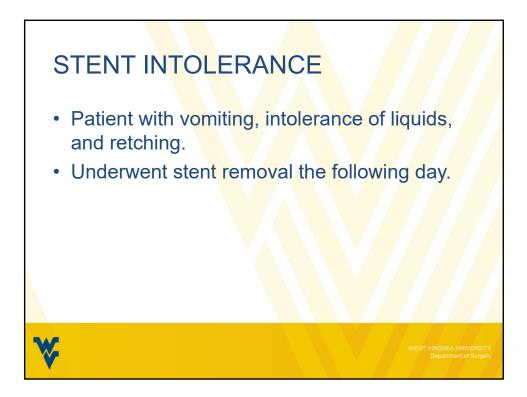

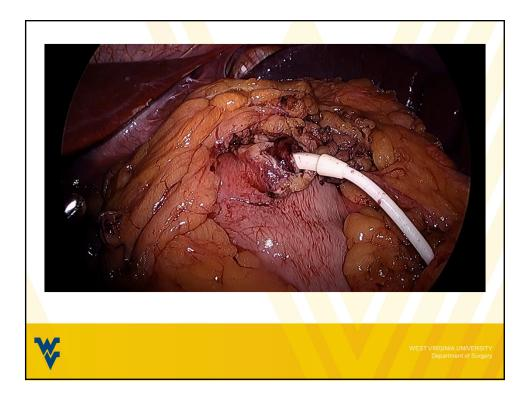

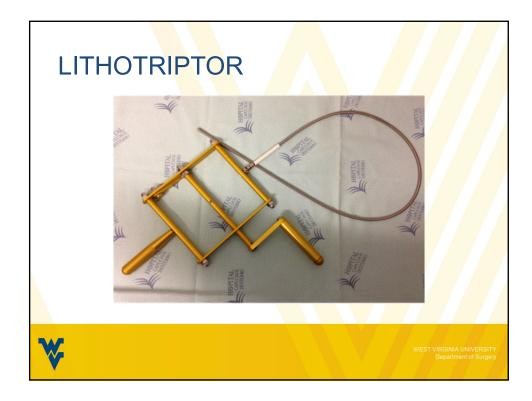

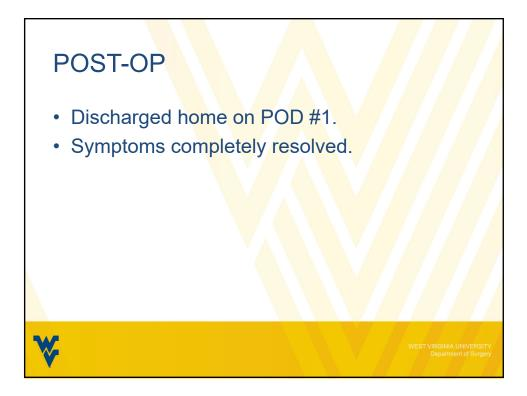

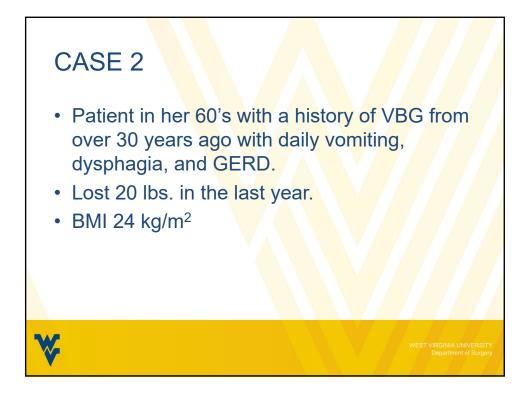

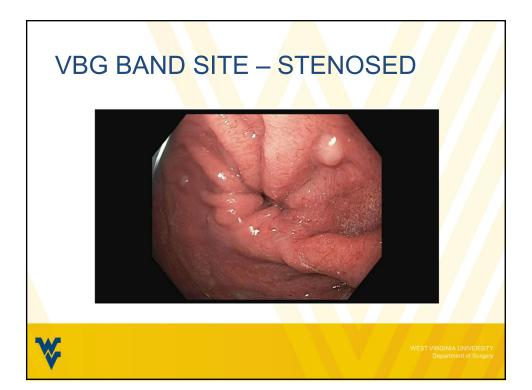

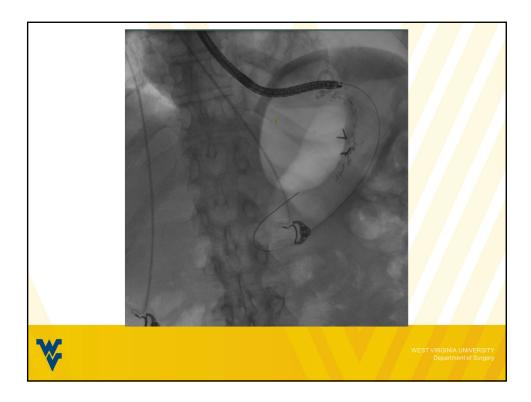

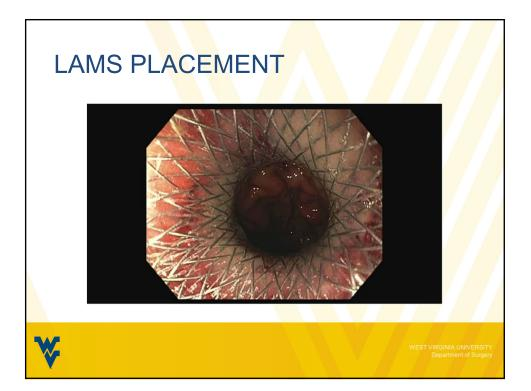

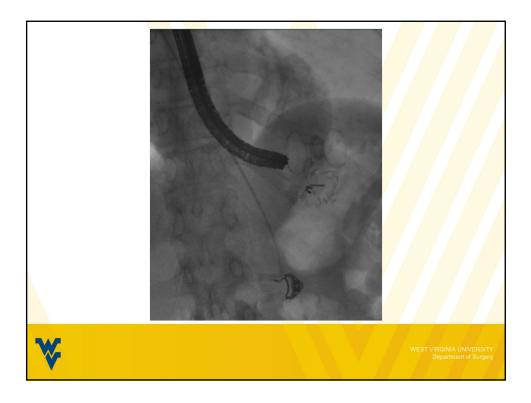





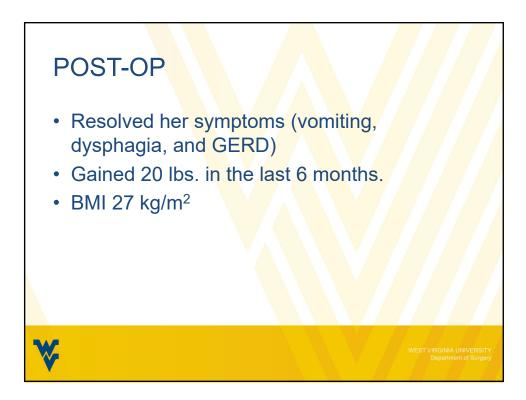

CASE 3

- Patient in his 60's with history of VBG over 30 years ago with progressive dysphagia to liquids and solids.
- Referred to clinic after having undergone several endoscopic dilations with no relief of symptoms.





























