

# Carole Prentice

## Astaxanthin

# About the condition

---

This condition first developed 10 years ago, when i had some liquid nitrogen treatment on a “bump” on my leg. Somehow it activated an immune reaction. Thereafter it became an itchy condition which was exacerbated with scratching. It grew from one bump to half my leg on the right leg and a wet wound on the left leg.

I tried everything including cortisone, creams, natural remedies and still it persisted.

# About the condition

---

I have been taking Astaxanthin for the past 6 months and the results speak for themselves.

Other than the pigmentation loss which i haven't researched the reason, the condition has improved 99% in the following ways.

1. The itching is gone which is such a relief as it was debilitating to live with.

# About the condition

— — —

2. The one area on the left left which was a weeping sepsis wound is completely dry and healed.

I have had other benefits from the Astaxanthian viz.

1. Clearer skin

2. Overall feeling of well-being.

**BEFORE** Right Leg

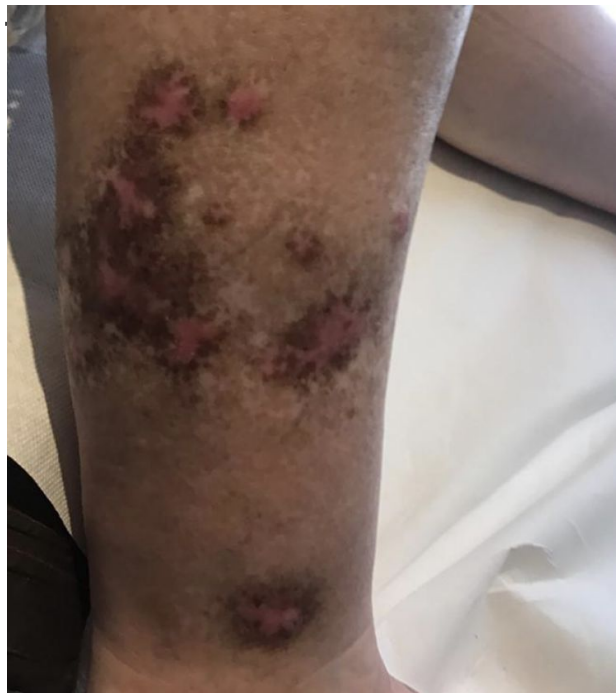

**AFTER**



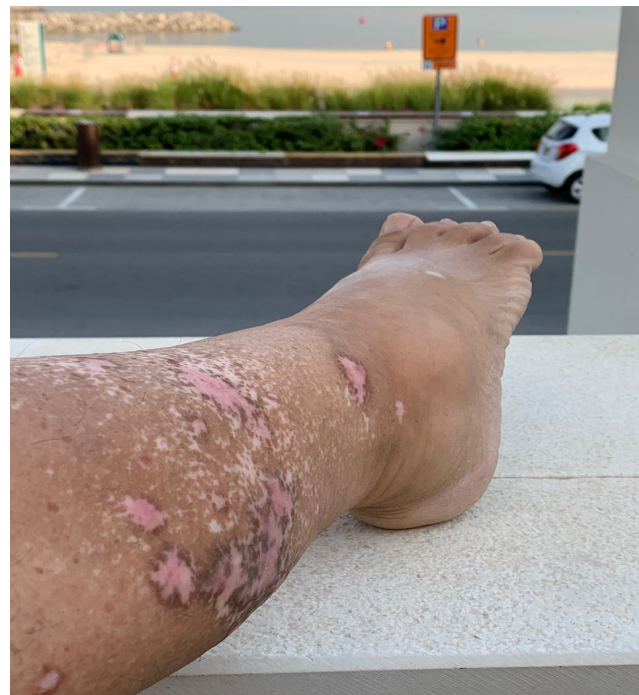

**BEFORE**

**Left leg**



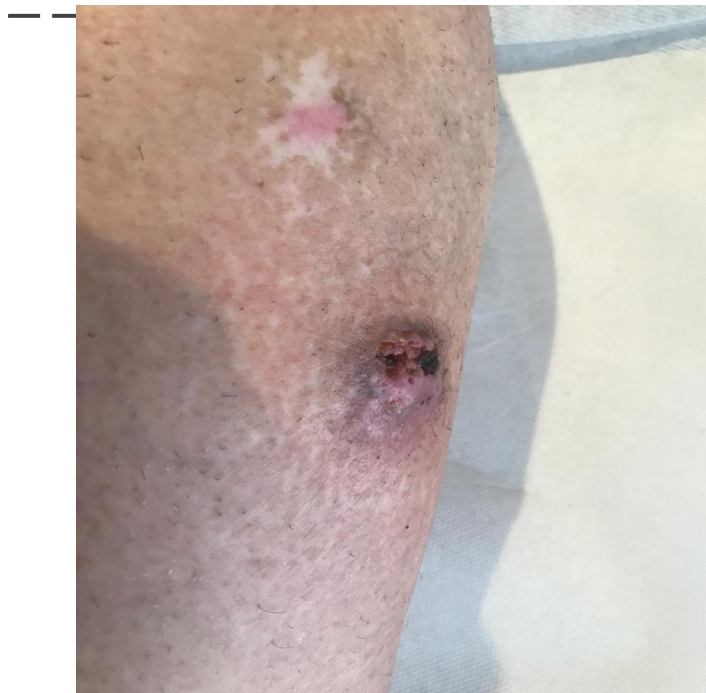

**AFTER**

