



DDS: \_\_\_\_\_ Patient: \_\_\_\_\_ Surgeon \_\_\_\_\_

Surgery date: \_\_\_\_\_

AOX records needed for Stage 0:

1. Radiographs ☐
2. Photos: (all with teeth closed & eyes open looking at the camera)



normal smile ☐



super big smile ☐



retracted smile ☐

3. VDO ☐
4. IO scans: (at the new VDO if we are opening the bite)

Upper ☐

lower ☐

bite ☐



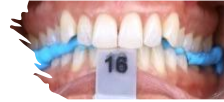

5. Type of Prosthetic Planned:

FP1 ☐



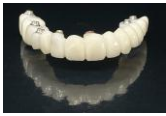

FP2 ☐



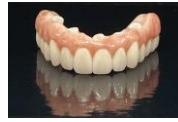

FP3 ☐



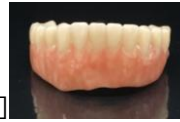

6. Alignment Strategy:

Bone screw ☐

Teeth ☐

Denture ☐

Implant ☐

7. Lab Slip ☐



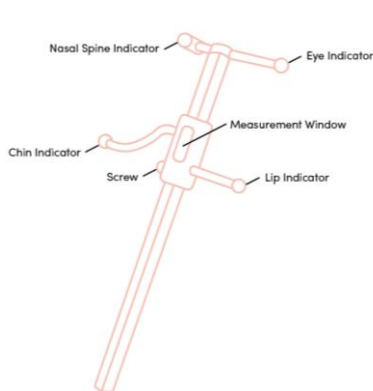

eye to corner of mouth with teeth together # \_\_\_\_\_

under nose to under chin with teeth together # \_\_\_\_\_

