

Cerebral venous sinus thrombosis

 Anticoagulation — is the Rx of choice and successful in most cases.

• Catheter directed heparin infusion or pharmacomechanical thrombolysis if anticoagulation fails.

INDICATIONS:

- Presentation in coma.
- Clinical deterioration despite full anticoagulation.

Response after 48 hours of catheter directed thrombolysis

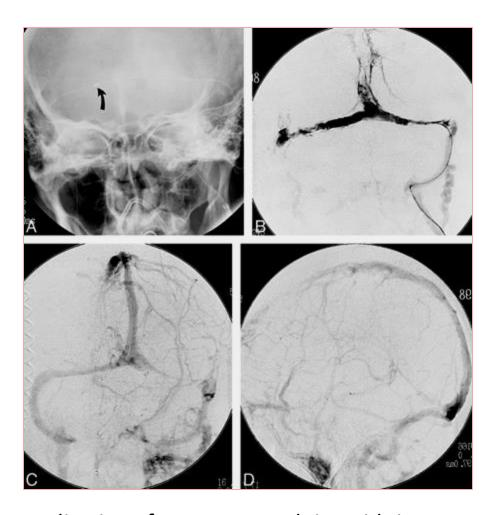

Recanalization of transverse and sigmoid sinus post thrombolysis and mechanical thrombectomy