



TAPPE'S EQUINE DENTISTRY

#614 Apr 7, 2025

979-251-2440

Tappesequinedental@yahoo.com



IAED CERTIFIED, LICENSED BY THE TEXAS BOARD OF VETERINARY MEDICINE

CLIENT Bailey Knepper
EMAIL bailey.knepper@gmail.com
ADDRESS 8113 ST HWY 75 S, HUNTSVILLE TX 77340
MOB 1-330-243-5233
TEL

VET
PRACTICE
TIME SEDATION AMOUNT
Detomedine .6 ml

HORSE Lady Mae
BREED American Paint Horse (APHA) AGE 4 YEAR 2021
HORSE NOTES COLOUR Sorrel/wht HEIGHT

SEDATION NOTES CONDITION SCORE N/A

Clinical Notes

Last Treatment
N/A



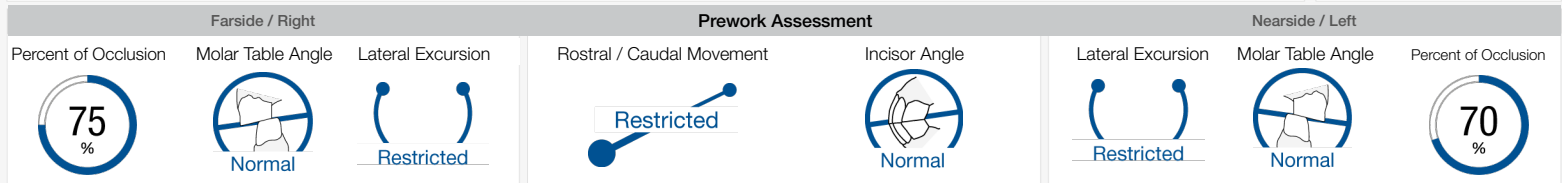

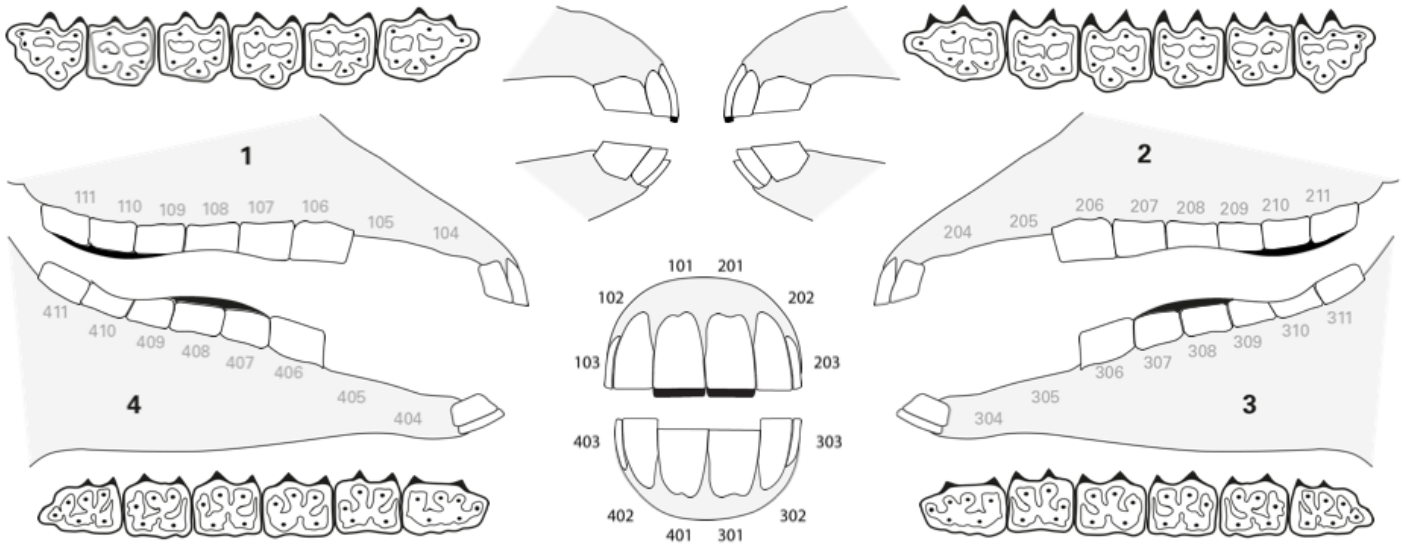

Incisors
Buried
Realignment

Canines
None

Wolf Teeth
None

Premolars & Molars
Sharp Points
ETR/ATR
Wave
Protuberant

Other
Dental 1

NOTES

ATTACHMENTS

Appointment Due