



TAPPE'S EQUINE DENTISTRY

#613 Apr 7, 2025

979-251-2440

Tappesequinedental@yahoo.com



IAED CERTIFIED, LICENSED BY THE TEXAS BOARD OF VETERINARY MEDICINE

CLIENT Bailey Knepper
EMAIL bailey.knepper@gmail.com
ADDRESS 8113 ST HWY 75 S, HUNTSVILLE TX 77340

MOB 1-330-243-5233

TEL

VET

PRACTICE

TIME SEDATION
Detomidine

AMOUNT
.6 ml

HORSE Jax

SEX Gelding

BREED

AGE 8

YEAR 2017

HORSE NOTES

COLOUR Sorrel

HEIGHT

SEDATION NOTES CONDITION SCORE N/A

Clinical Notes

Last Treatment
N/A

Farside / Right

Prewrite Assessment

Nearside / Left

Percent of Occlusion

Molar Table Angle

Lateral Excursion

Rostral / Caudal Movement

Incisor Angle

Lateral Excursion

Molar Table Angle

Percent of Occlusion



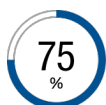

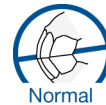

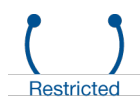

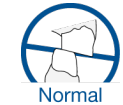

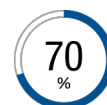

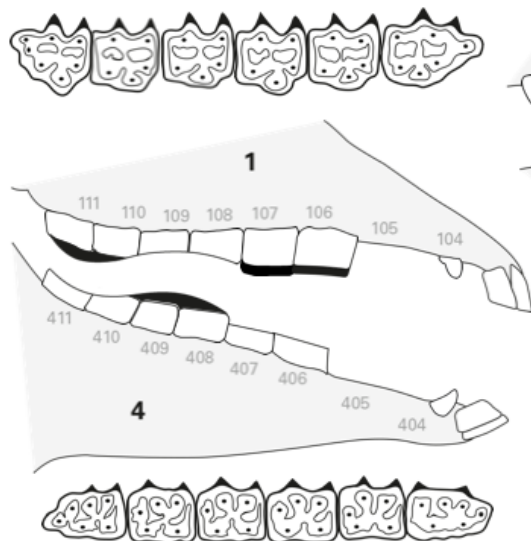

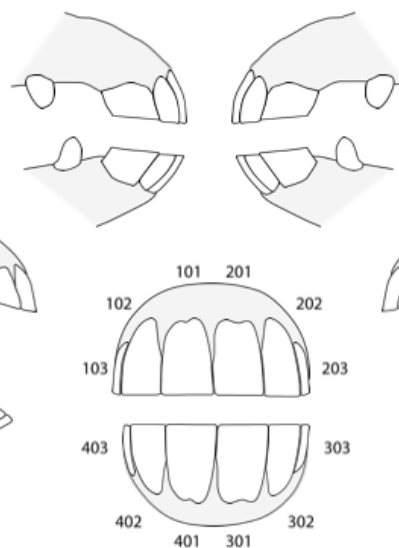

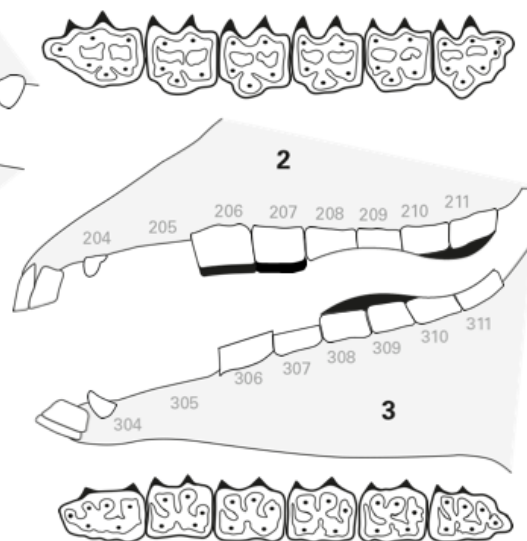

Farside / Right

Postwork Assessment

Nearside / Left

Percent of Occlusion

Molar Table Angle

Lateral Excursion

Rostral / Caudal Movement

Incisor Angle

Lateral Excursion

Molar Table Angle

Percent of Occlusion



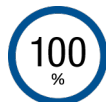

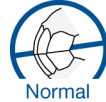

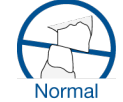

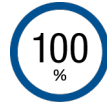

Incisors

Burred
Realignment

Other
Dental 1

Canines

Buff
Remove Tartar

Wolf Teeth

None

Premolars & Molars

Sharp Points
Hooks
Ramps
ETR/ATR
Wave
Protuberant

NOTES

ATTACHMENTS

Appointment Due