Ureteric Colic and Homoeopathy

© Dr. Rajneesh Kumar Sharma
M.D. (Homoeopathy)
Homoeo Cure & Research Centre P. Ltd.
NH 74, Moradabad Road, Kashipur (Uttaranchal)
INDIA, Pin- 244713
Ph. 05947- 260327, 9897618594
drrajneeshhom@hotmail.com, drrajneeshhom@yahoo.co.in



DEFINITION

Ureteric colic is a pain due to the passage of a stone through the ureter.

CLINICAL PICTURE

Ureteric colic starts suddenly with pain in the loin. The pain radiates from the affected ureter to the front of the abdomen and down to the groin. Occasionally it can also radiate into the testicle in a man and to the labia in a woman.

The degree of pain is very severe. The patient becomes very restless and uncomfortable and may want to lick the room. Typically each episode may last for half to one hour. It is often spasmodic and tends to come and go with an hour or two between attacks. The pain is caused by the stone passing down the ureter or due to its trial to pass down.

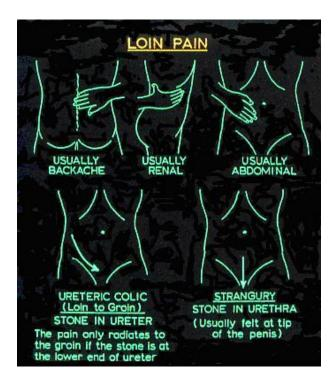

The pain is so intense that the patient may have nausea and vomiting. There may be a rise in temperature if there is an associated urinary tract infection. The stone lodged in the very lowest part of the ureter may cause marked urgency to pass urine. Anatomically, the last 02 cms of ureter are in the bladder wall. The irritation produced by the stone in the bladder wall causes the urgency to urinate.

CLINICAL EXAMINATION

Abdominal examination may be unremarkable. There may be no tenderness except the severe pain. Tenderness is elicited in the presence of infection along with raised temperature.

DIFFERENTIAL DIAGNOSIS

Ureteric stones may be misdiagnosed with the following:

- Pyelonephritis
- Abdominal aortic aneurysm
- Appendicitis
- Biliary colic
- Peritonitis
- Diverticulitis
- Salpingitis
- Torted ovarian cyst
- Ectopic pregnancy
- Herpes zoster

LABORATORY INVESTIGATIONS

BLOOD TESTS

- Complete blood count. White blood cells in the blood are raised in infection.
- Serum calcium.
- Urea and creatinine to assess renal function.

URINE TESTS

- Haematuria. The vast majority of stones have microscopic haematuria.
- MSU (mid stream specimen of urine) may detect infection.

RADIOLOGY

- KUB (Kidney Ureter and Bladder plain x ray). 90% of stones are radio-opaque and can be seen on x ray.
- IVU (IntraVenous Urogram) may show stones and any obstruction.
- Spiral CT is the most accurate method of detecting stones.
- Retrograde ureterography may be performed in doubtful cases.
- Ultrasound is not routinely used to diagnose stones. It is however used to visualize stone during ESWL (EXTRACORPOREAL SHOCK WAVE LITHOTRIPSY).

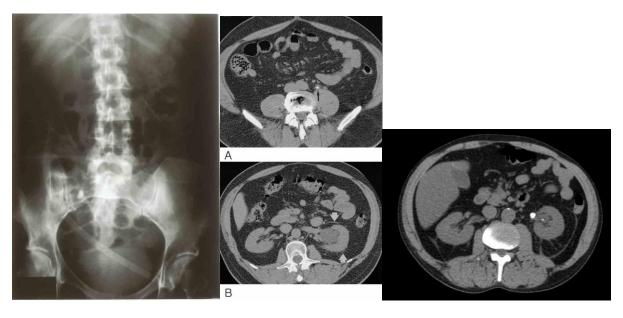

Right lower ureteric stone

Mid ureteric stone

Left Ureterovesical junction stone

STONE EXAMINATION

Any recovered stone should be analyzed biochemically. The stones may be-

Calcium oxalate stones- 80% of stones, dark brown, radio-opaque and show on an x ray.



Oxalate stone

Calcium/magnesium phosphate stones-10% of all stones, radio-opaque and light brown in colour.



Phosphate stone

Struvite stones- formed from infections.

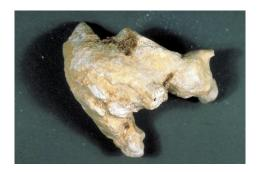

Struvite stone

Uric acid stones- up to 10% of all stones, radiolucent and do not show on an x ray.



Urate stone

Uric acid stone

Cystine stones- rare, radio-opaque.

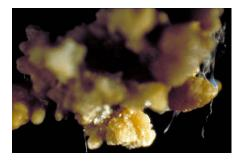

Cystine stone

FURTHER INVESTIGATIONS

- Raised serum calcium (hypercalcaemia) needs further investigations. Primary hyperparathyroidism is one cause
- A raised serum uric acid is treated accordingly.
- 24 hour urine collections to measure output of calcium urate or Cystine.

HOMOEOPATHIC TREATMENT

- Top ten Homoeopathic Remedies for Ureteric Colic-
- berb. > canth. > bell. > oci. > ter. > pareir. > apis > arg-n. > lyc. > coc-c.

REPERTORY OF URETERIC COMPLAINTS

- BURNING, pain extending, to ureters, along bell. cedr. pin-s. ter.
- BURNING, pain ureters bell. cedr. pin-s. ter.
- Calculus ureters med.
- COLIC, kidney, pain bleeding, with, of ureters, provoked by passage of stones canth. Pareir.
- COLIC, kidney, pain radiates, from left to groin, following course of ureter berb. Pareir.
- COLIC, kidney, pain right right ureter to bladder LYC. sars.
- CONSTRICTING, pain extending, to down, ureters to penis, pressure on glans amel., at times pain goes
 upward canth.
- CONTRACTING, pain down, ureters, to penis CANTH.
- CONTRACTION ureters, extending to penis, pressure amel. CANTH.
- CONTRACTION, muscles and tendons parts, of, supplied with involuntary muscles, as intestines, ureters, etc., with intense pain Tab.
- CRAMPING, pain ureters nit-ac. polyg-h.
- CUTTING, pain ureters aesc. Apis Arg-n. Arn. Ars. aspar. BELL. Benz-ac. BERB. cann-s. Canth. CARB-AN. chlol. coc-c. colch. con. Dios. equis-h. erig. eup-pur. indg. kali-ar. Kali-c. Lach. LYC. Med. nat-s. Nux-m. Nux-v. Oci. Op. PAREIR. Phos. psor. SARS. senec. sep. sil. Tab. VERAT. zinc-p. zinc.
- CUTTING, pain, bladder ureters bell. berb. carb-an. lyc. pareir. polyg-h. Sars. sep. ter. verat.
- DRAGGING, pain, extending to bladder dragging, ureters, like labor pain with urging to urinate Cham.
- DRAWING, pain ureters astac. berb. calad. cham. coc-c. Nat-m. sulph. thuj.
- Gravel ureter hedeo.
- HEAT Ureters; in cedr.
- INFLAMMATION Ureters arn. Canth. ter.
- INFLAMMATION ureters, urethritis arn. CANTH. ter.
- INFLAMMATION, kidneys ureters, acute acon. arn. Ars. aur. Bell. Benz-ac. berb. bry. Cann-s. Canth. chim. chin. chin. chin. s. Cop. Cupr-ar. epig. Ferr. hecla hep. juni-c. kali-bi. Merc-c. nit-ac. ol-sant. pareir. Puls. Rhus-t. sep. sil. stigm. sulph. ter. thuj. Tritic. Uva Verat-v.
- IRRITATION Ureters spirae.
- LABOR-like, pains, along ureters, dragging, with frequent urging to urinate Cham.
- LANCINATING, pain acute, prolonged, extending from left ureter into bladder coc-c.
- PAIN burning extending along ureters cedr. pin-s.
- PAIN burning extending ureters, along cedr. pin-s.
- PAIN burning ureters cedr. pin-s. ter.
- PAIN constricting extending ureters, down to penis, pressure on glans amel., at times pain goes upward canth.
- PAIN constricting extending, bladder, to ureters, down to penis, pressure on glans amel., at times pain goes upward canth.
- PAIN constricting, extending down ureters to penis, pressure on glans amel., at times pain goes upward canth.
- PAIN contracting down ureters to penis CANTH.
- PAIN contracting ureters, down to penis CANTH.
- PAIN cramping ureters nit-ac. polyg-h.
- PAIN cutting ureters aesc. Apis Arg-n. Arn. Ars. aspar. BELL. Benz-ac. BERB. cann-s. Canth. CARB-AN. chlol. coc-c. colch. con. Dios. equis-h. erig. eup-pur. indg. kali-ar. Kali-c. Lach. LYC. Med. nat-s. Nux-m. Nux-v. Oci. Op. PAREIR. Phos. psor. SARS. senec. sep. sil. Tab. VERAT. zinc-phic. zinc.
- PAIN cutting ureters aesc. Apis Arg-n. Arn. Ars. aspar. BELL. Benz-ac. BERB. cann-s. Canth. CARB-AN. chlol. coc-c. colch. con. Dios. equis-h. erig. eup-pur. indg. kali-ar. Kali-c. Lach. LYC. Med. nat-s. Nux-m. Nux-v. Oci. Op. PAREIR. Phos. psor. SARS. senec. sep. sil. Tab. VERAT. zinc.
- PAIN dragging labor pain, like, ureters, with urging to urinate CHAM.
- PAIN dragging ureters, like labor pain with urging to urinate Cham.

- PAIN drawing ureters berb. cham. Nat-m. sulph. thuj.
- PAIN extending ureters, along bell. BERB. canth. cedr. IPOM-P. pareir. pin-s. ter.
- PAIN General region of extending to ureters berb. canth. chel. oci. phyt.
- PAIN General ureters arg-n. coc-c. ozone scroph-n.
- PAIN piercing ureters, with urging to urinate nat-s.
- PAIN piercing in both ureters, with urging to urinate nat-s.
- PAIN region of extending to ureters berb. canth. chel. oci. phyt.
- PAIN region of extending to ureters canth. chel. oci. phyt.
- PAIN region of right extending to ureters canth.
- PAIN sore, bruised ureters apis berb. oci.
- PAIN sore, tender ureters apis berb. oci.
- PAIN stitching, stinging, sticking extending to ureters, down apis arg-n. bell. BERB. calad. Chel. coc-c. cupr-act. KALI-BI. Lach. LYC. pareir. tab. ter.
- PAIN stitching, stinging, sticking ureters carl. cere-b.
- PAIN tearing ureters, extending downward, touch, motion and inspiration agg. arg-n. bell.
- PAIN ureters aesc. agar. aloe apis arg-n. bell. benz-ac. berb. bov. calad. cann-i. cann-s. canth. carl. cedr. cere-b. clem. coc-c. con. dios. epig. hedeo. indg. ipom-p. kali-c. lith-c. lyc. nat-m. nat-s. nit-ac. nux-v. oci. ozone pareir. polyg-h. sars. scroph-n. tab. tarent. thuj. zinc-phic.
- PAIN, kidneys left, in paroxysms of pain running along ureter and in back, with Ipom-p.
- PAIN, kidneys region, of kidneys extending, to ureters berb. canth. chel. oci. phyt.
- PAIN, kidneys ureters Aesc. agar. aloe Apis arg-n. benz-ac. Berb. bor-ac. calad. calc. cann-i. cann-s.
 Canth. Chel. chinin-s. clem. coc-c. con. Dios. epig. equis-h. gal-ac. Hedeo. hydrang. indg. Ipom-p. kali-c. lith-c. LYC. mel-c-s. merc. Nux-v. Oci. ozone Pareir. phyt. pic-ac. Sars. scroph-n. sep. tab. tarent. Ter. urt-u. uva
- partial heat in ureters cedr.
- Passing ureters, calculus were med.
- PIERCING, pain, in both ureters, with urging to urinate Berb. nat-s.
- RESTLESS sensation ureters phyt.
- SHARP, pain downward, apparently through ureters Lach.
- SHARP, pain extending, to ureters, down apis arg-n. bell. BERB. calad. Chel. coc-c. cupr-act. KALI-BI.
 Lach. LYC. pareir. tab. ter.
- SHARP, pain extending, to ureters, down, worse touch or motion, deep inspiration arg-n.
- SHOOTING, pain ureters, from below upward, in left down left ureter berb. pareir.
- SHOOTING, pain ureters, from below upward, in left aesc.
- SORE, pain ureters apis berb. oci.
- SORE, pain, tender ureters apis berb. oci.
- Squeezing ureter op.
- STINGING, pain ureters, in left calad.
- Stone impacted in left ureter cere-b.
- Stone passing ureters med.
- TEARING, pain ureters, extending downwards, touch, motion and inspiration agg. arg-n. bell.
- TUMORS Ureters Anil.
- Ureter calculus cere-b.
- Ureter pinching scroph-n.
- Ureters apis Bell. Berb. canth. carb-an. Lyc. oci. par. polyg-h. SARS. sep. ter. verat.
- Ureters boiling cedr.
- Ureters calculus med.
- URGING, ureters, night, when bladder is empty cund.

REFERENCES



- Encyclopedia Homoeopathica
- Chapter 97. Urologic Stone Disease Tintinalli's Emergency Medicine
- Renal & Ureteral Stones Smith's General Urology > Chapter 16. Urinary Stone Disease
- Ureteral Stone CURRENT Diagnosis & Treatment: Surgery, 13e > Chapter 38. Urology > Calculi
- Urolithiasis Schwartz's Principles of Surgery > Chapter 40. Urology > Upper Urinary Tract Obstruction
- Calcifications and Opacities CURRENT Diagnosis & Treatment Emergency Medicine, 7e > Chapter 15.
 Abdominal Pain > Further Evaluation of the Patient with Abdominal Pain > Radiologic Examination > Interpretation
- Ureteral Stones Smith's General Urology > Chapter 8. Percutaneous Endourology & Ureterorenoscopy > Ureterorenoscopy
- Ureteral Stones CURRENT Medical Dx & Tx > Chapter 23. Urologic Disorders > Genitourinary Tract Infections > Urinary Stone Disease > Surgical Treatment
- Ureteral Stones Smith's General Urology > Chapter 27. Neuropathic Bladder Disorders > Abnormal Vesical Function > Complications of Neuropathic Bladder > Calculus
- Fig. 40-10. Hydronephrosis and ureteral calculus. A. Left... Schwartz's Principles of Surgery > Chapter 40. Urology > Upper Urinary Tract Obstruction
- 8-6. What is the most likely diagnosis in Case 8-6 (Figure 8-12)? Basic Radiology, 2e > Chapter 8. Plain Film of the Abdomen > Exercises 8-2. Pelvic Calcifications

- 9-8. What is the most likely diagnosis for the patient in Case 9-8 (Figure 9-25)? Basic Radiology, 2e > Chapter 9. Radiology of the Urinary Tract > Exercise 9-3. Stone Disease
- Balloon dilators can be used to ease passage of ureteroscopes (rigid or flexible; see Chapter 8)... Smith's General Urology > Chapter 10. Retrograde Instrumentation of the Urinary Tract > Ureteral Catheterization
- Figure 11–7.. Changes in bladder, ureters, and kidneys caused by obstruction. A:... Smith's General Urology > Chapter 11. Urinary Obstruction & Stasis > Clinical Findings > X-Ray Findings (Figure 11–7)
- Figure 6–25.. Sonography with comparative study. Film from IVP (left) and... Smith's General Urology > Chapter 6. Radiology of the Urinary Tract > Sonography
- Ureteral calculi are always a consideration in patients with hematuria. About 50% of urinary... Basic Radiology, 2e > Chapter 8. Plain Film of the Abdomen > Exercises 8-2. Pelvic Calcifications > Discussion
- Figure 65-1. Plate A is a plain x-ray showing a large, right ureteral stone (red arrow) somewhat... The Color Atlas of Family Medicine > Chapter 65. Kidney Stones > Patient Story
- Figure 66-2. Large irregular calcification (arrow) representing ureterolithiasis in the left side... The Color Atlas of Family Medicine > Chapter 66. Hydronephrosis > Diagnosis > Imaging