



Open Dental
Community

Clinical case overview

President of the Open Dental Community in Spain

Dr. Antonio Rey Gil

THE SPACE FREE OF STEREOTYPES

opdeco.org

Summary

Partial edentulation, bone type II

Combined rehabilitation on teeth and implants

Treatment technique

MIDI – Minimal invasive dental implantology on upper jaw

Implants used

Compressive & Basal implants Open dental system ROOTT

Primary stability control - Periotest

Final prosthesis - zirconium

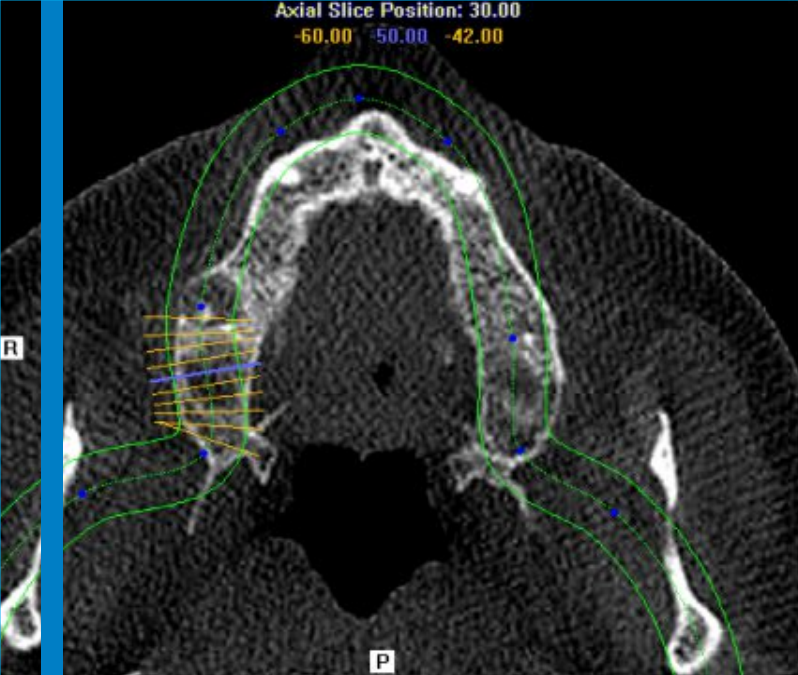

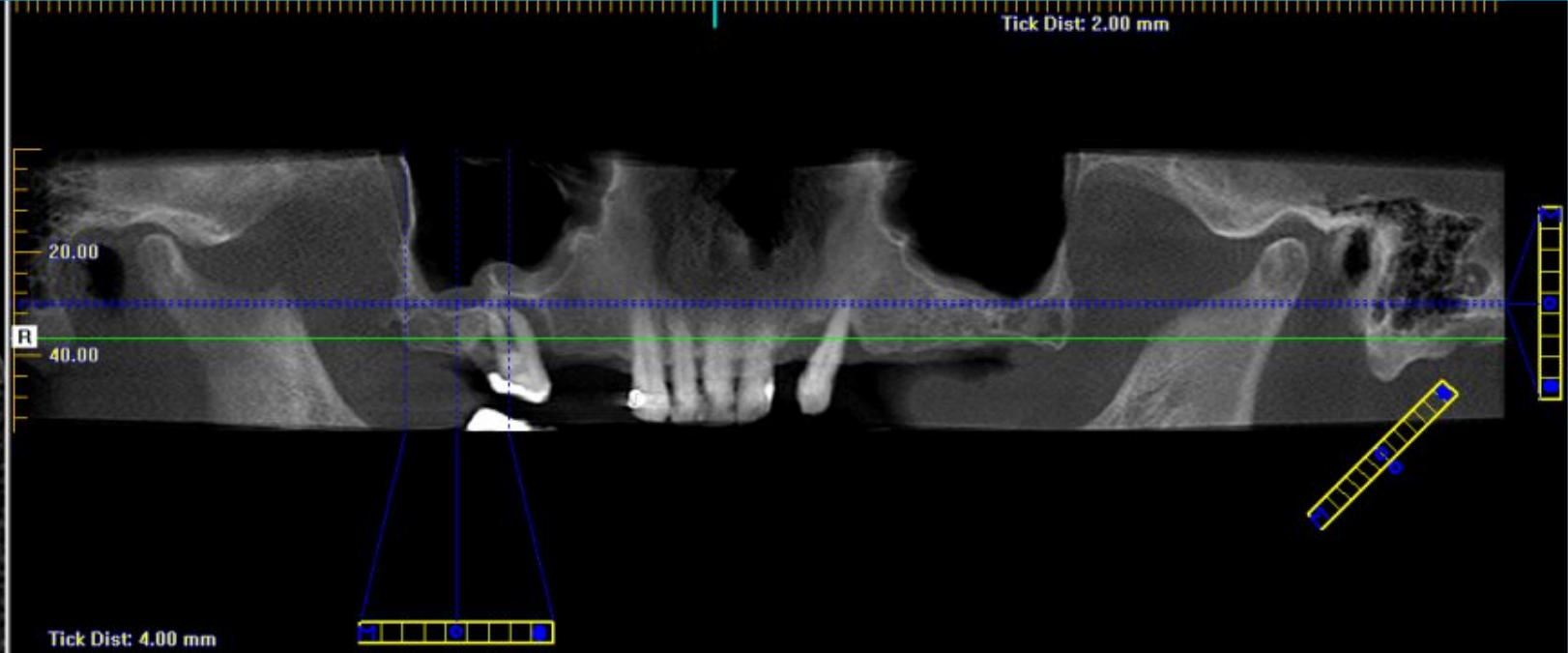

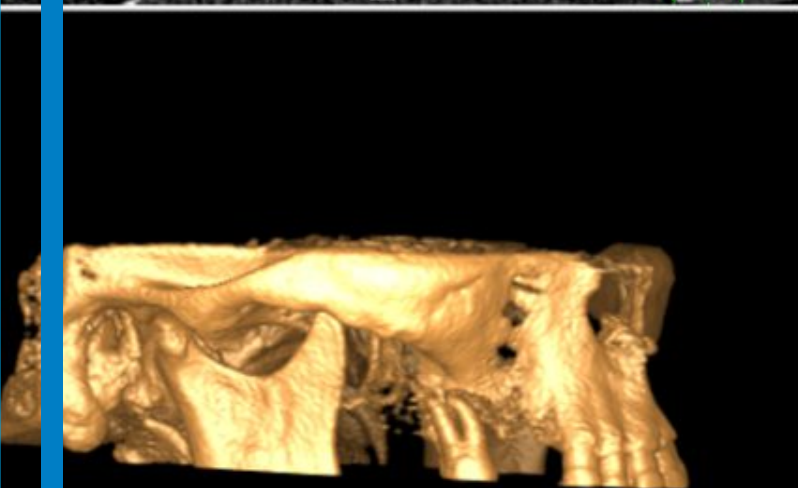

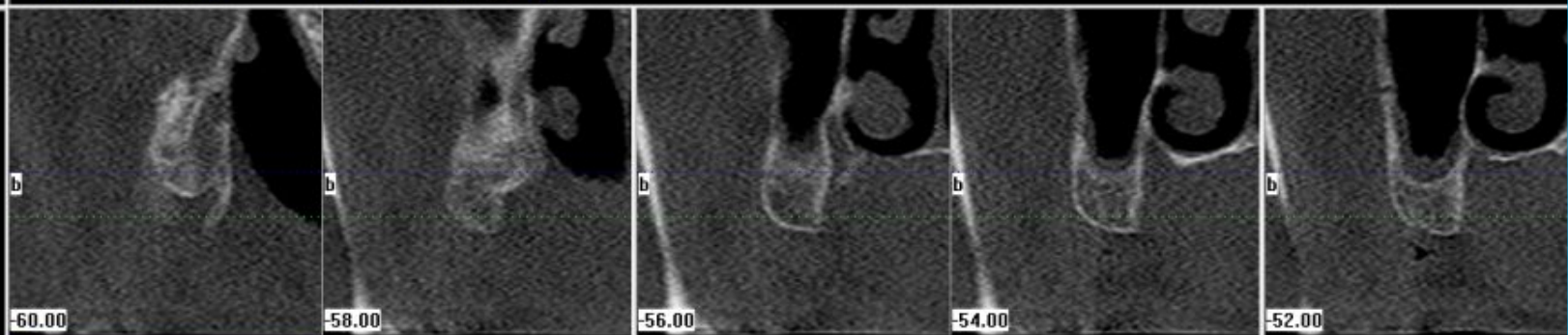

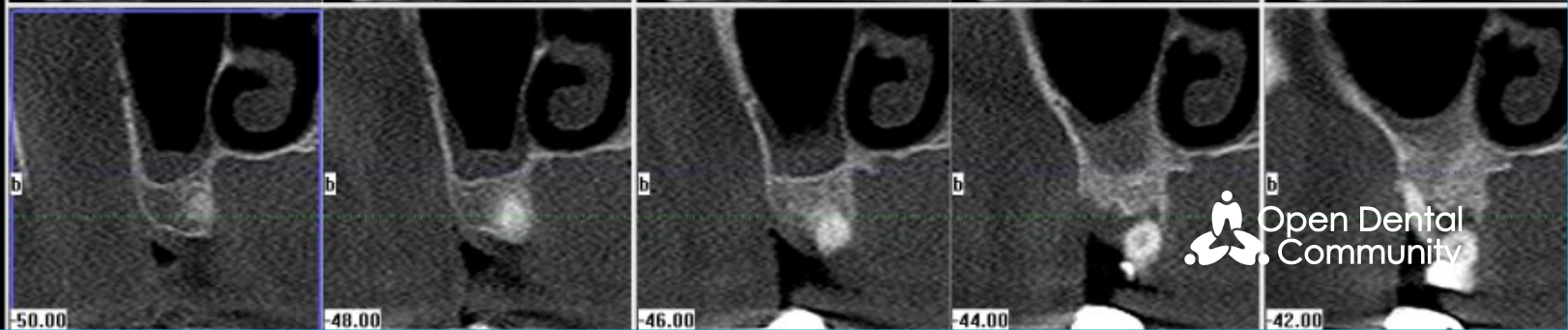

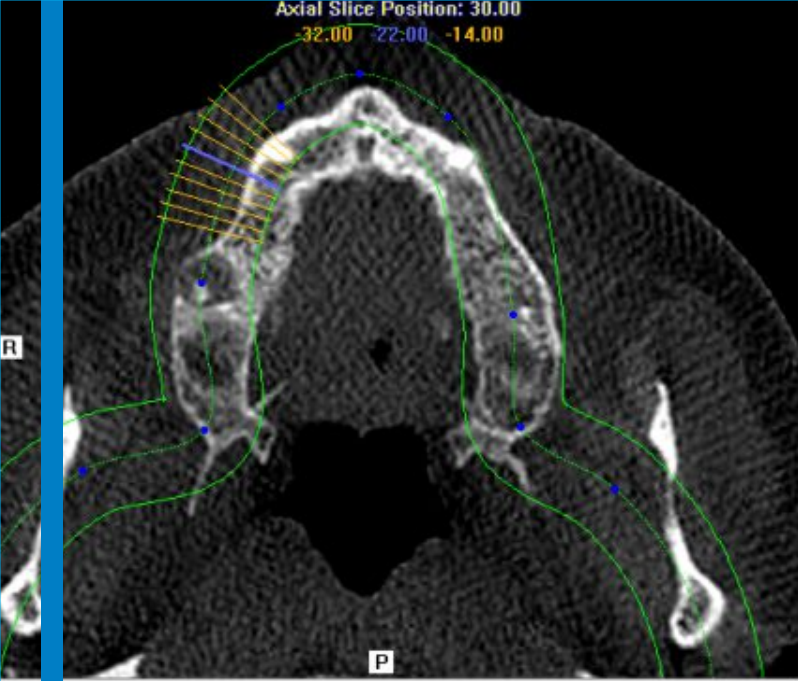

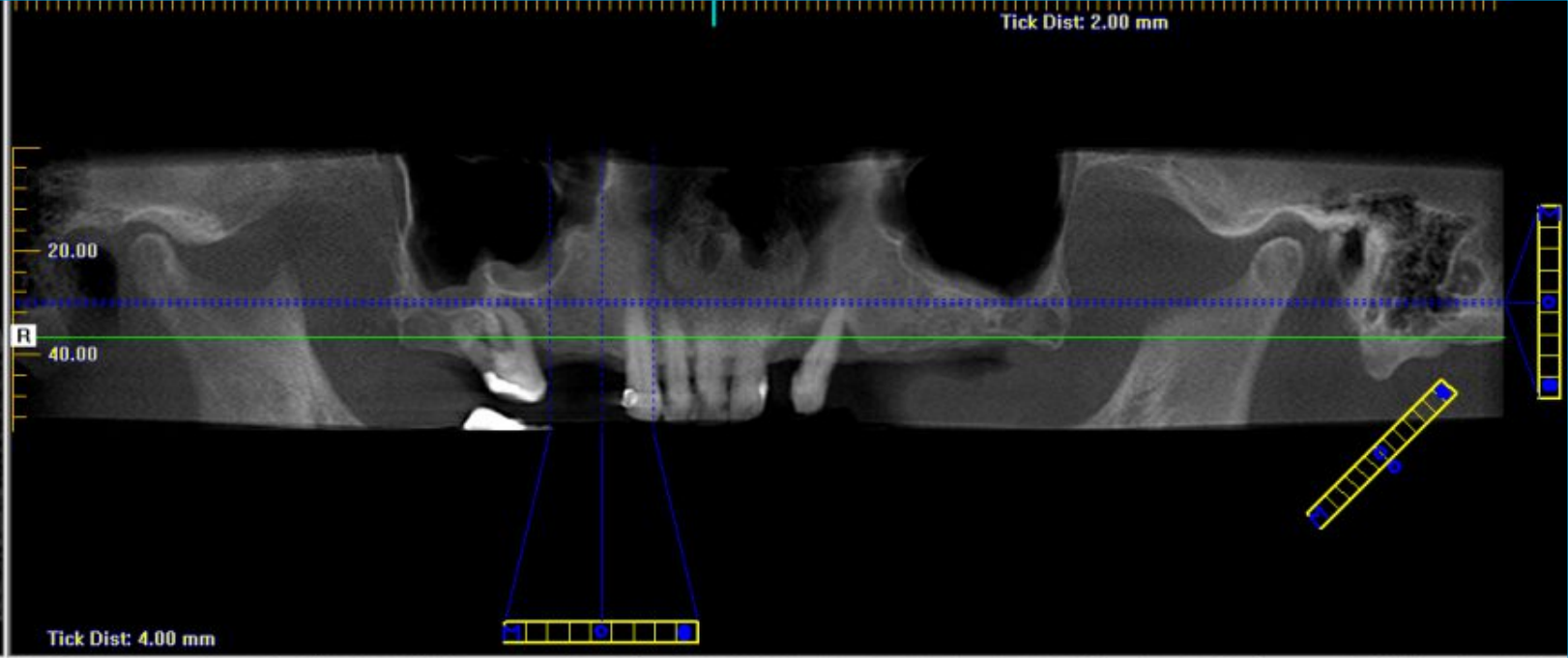

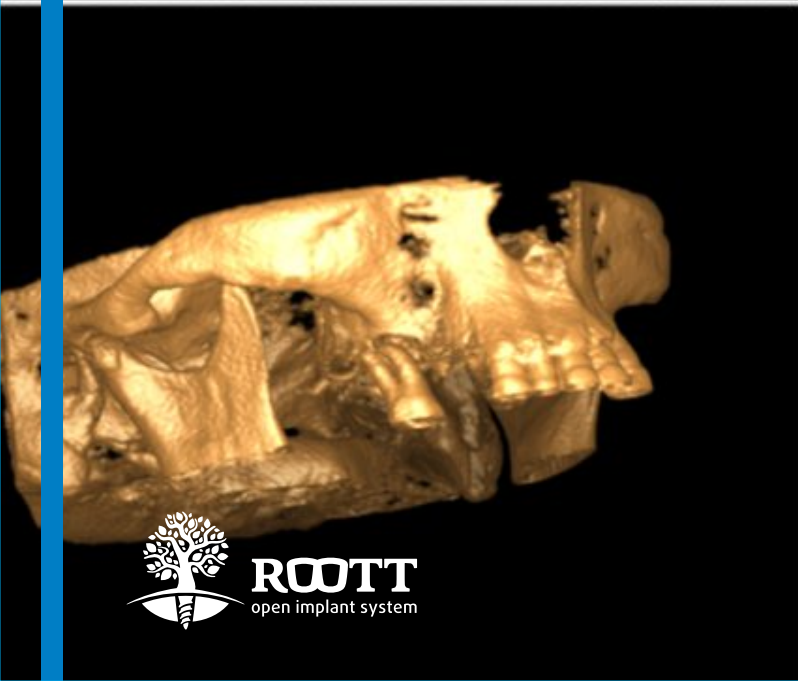

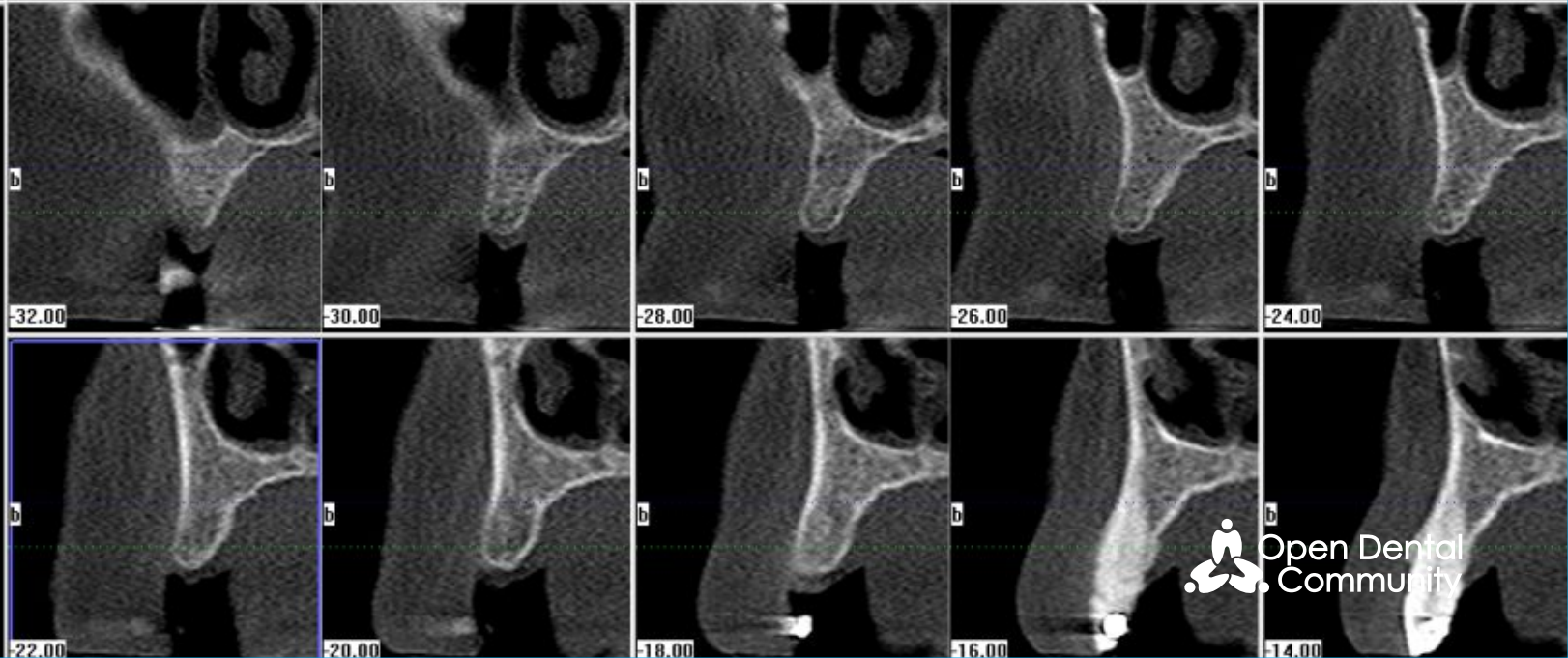

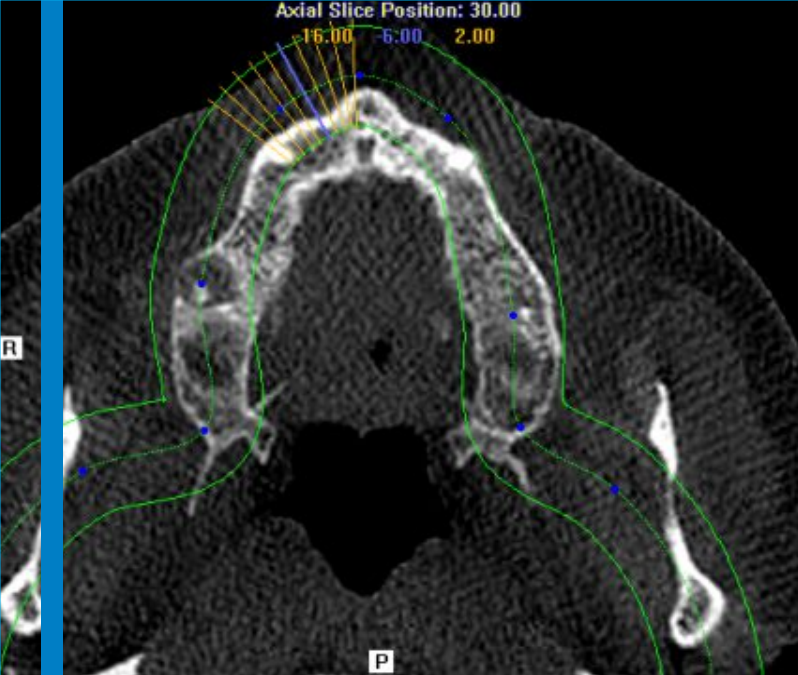

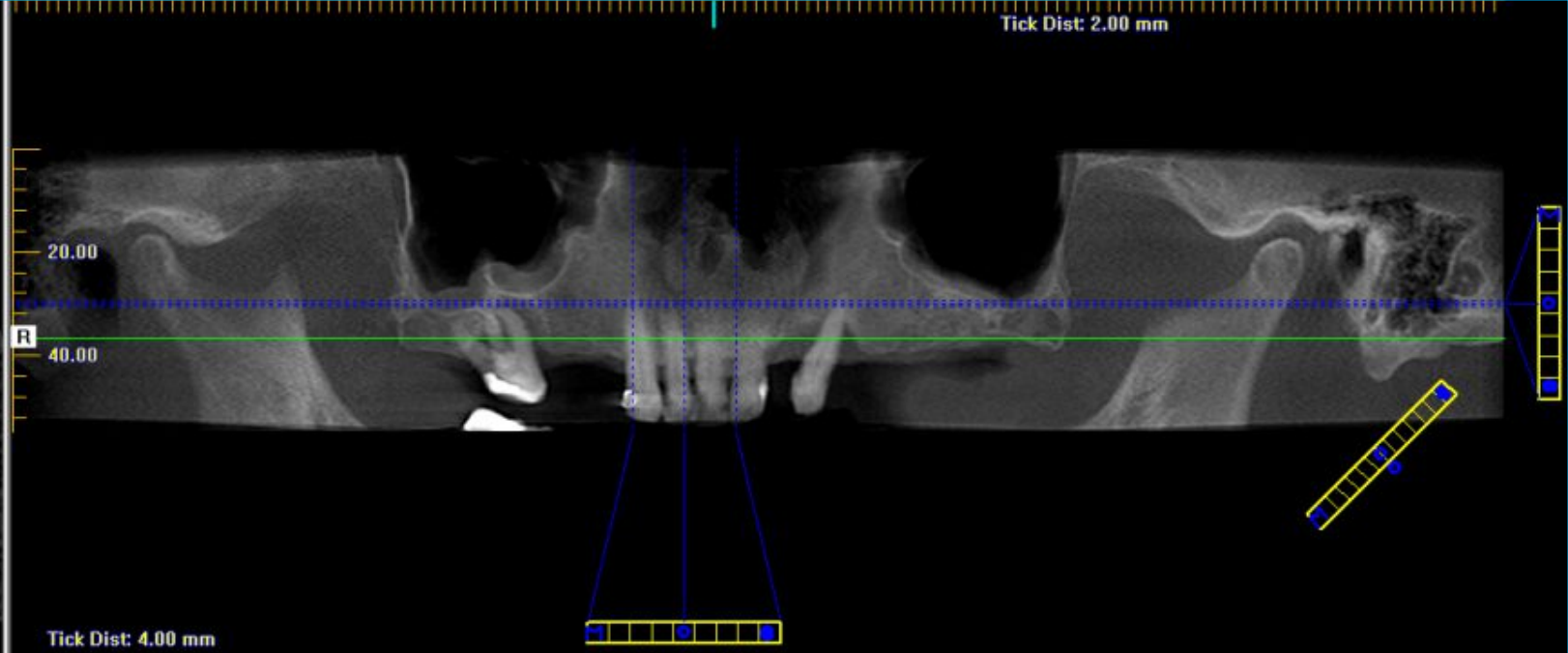

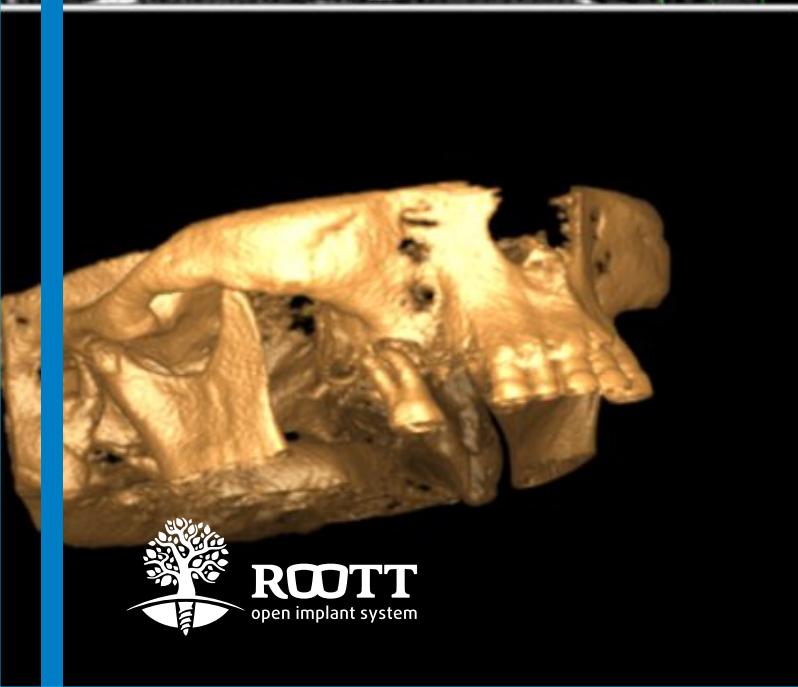

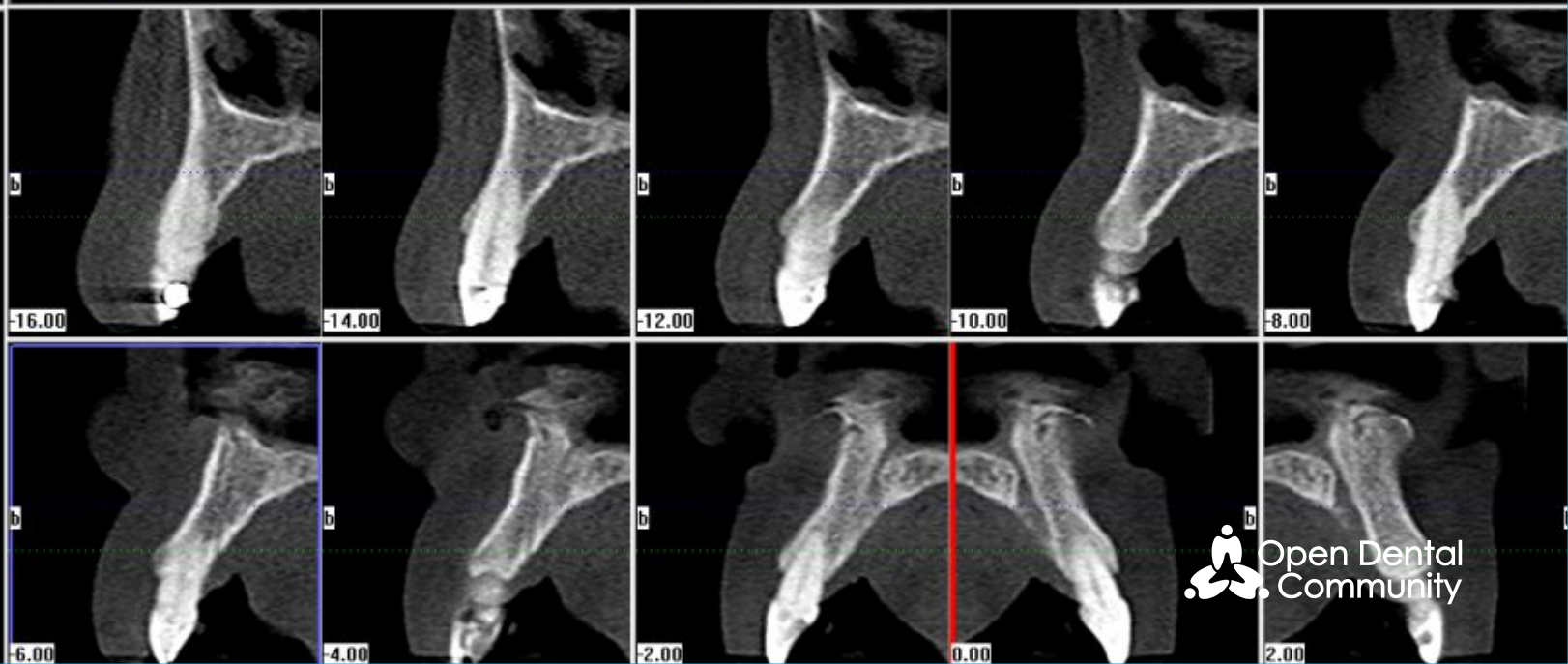

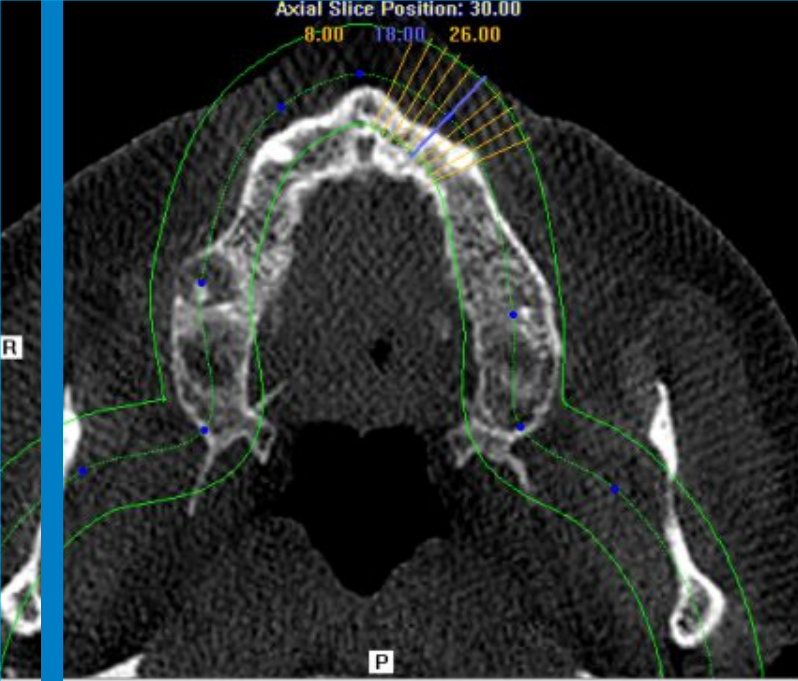

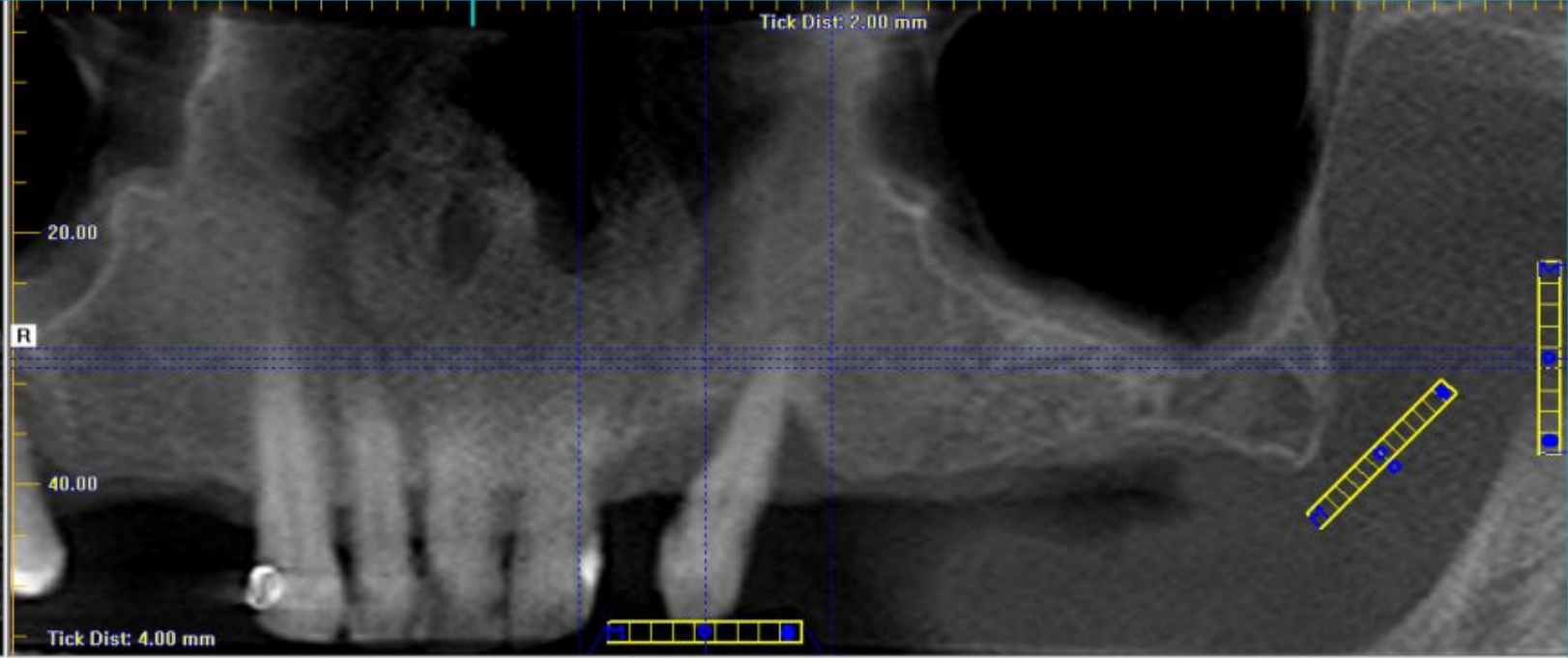



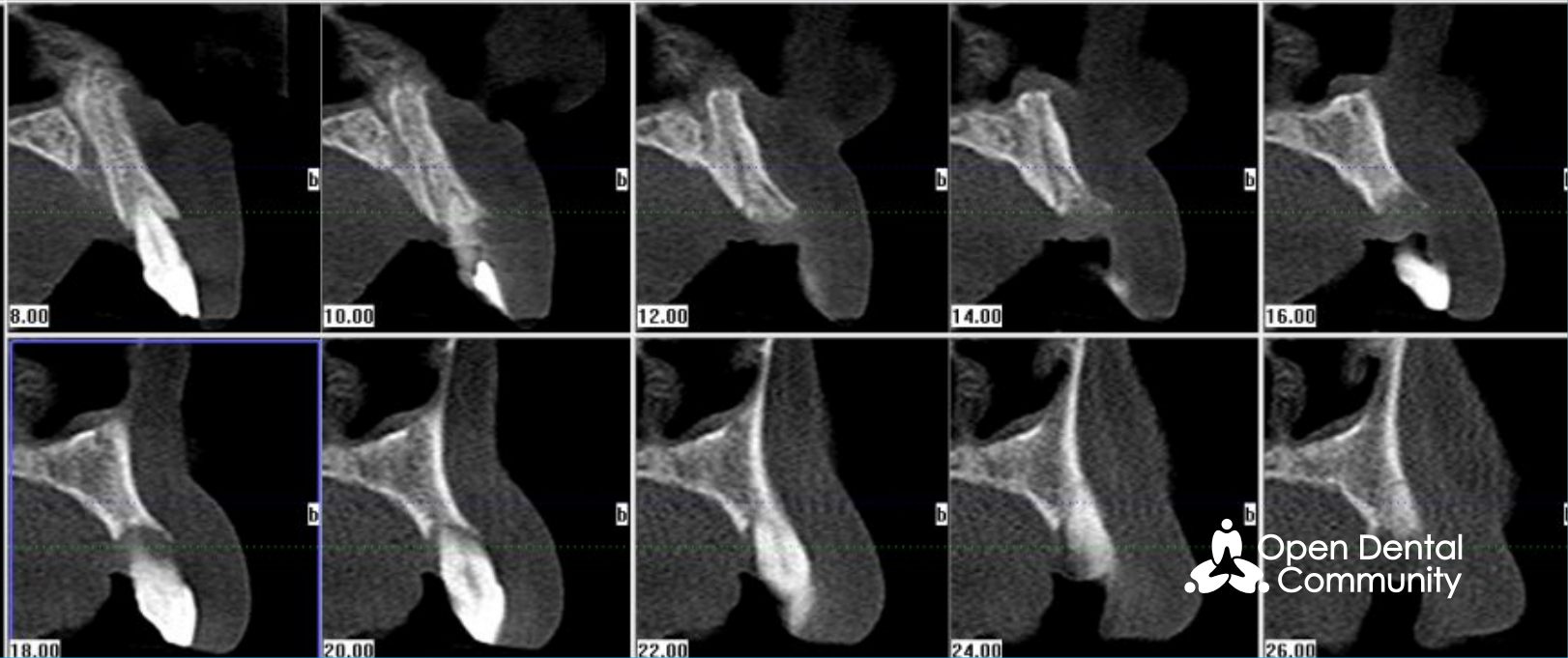

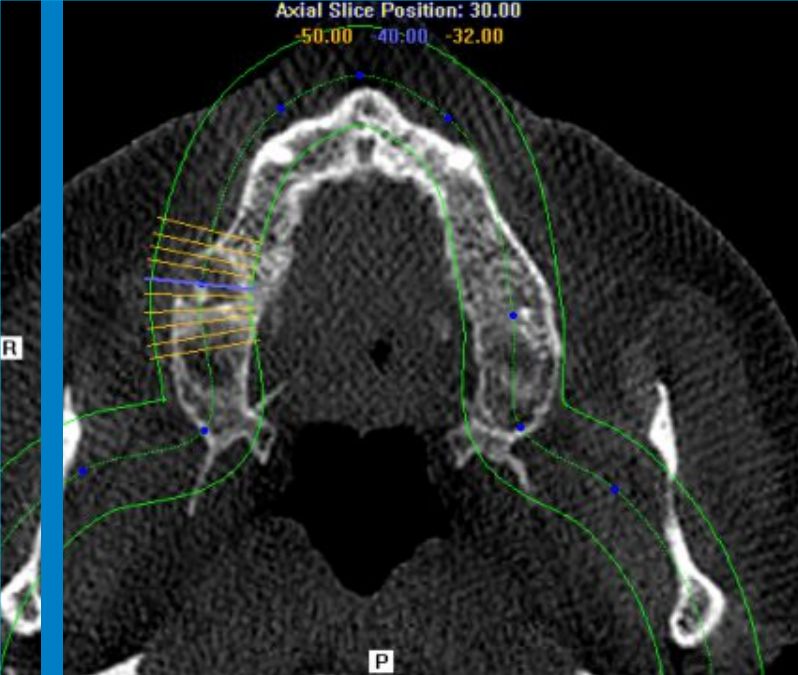

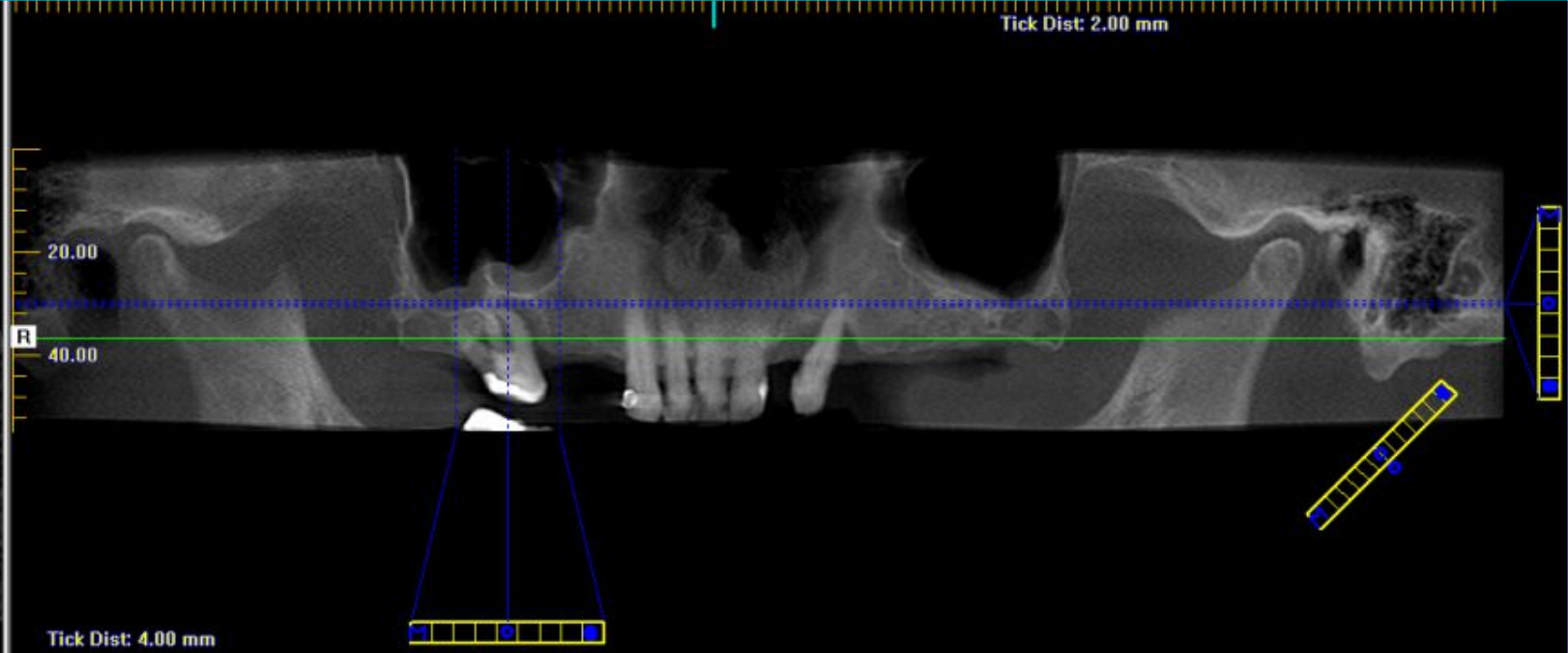

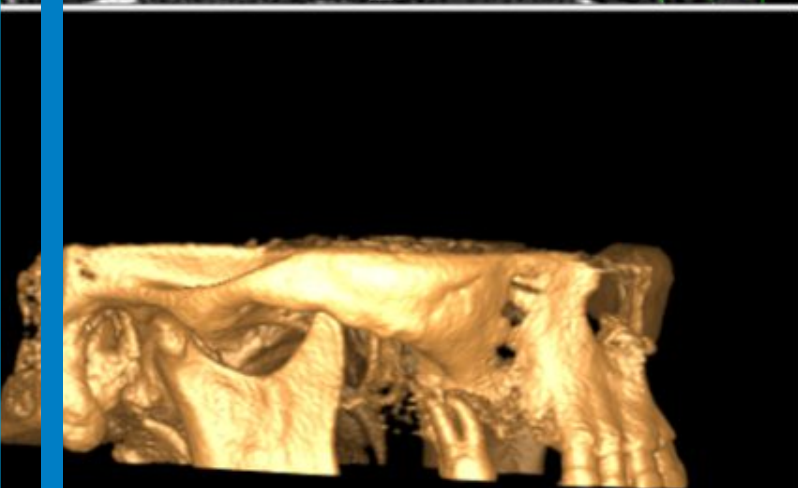

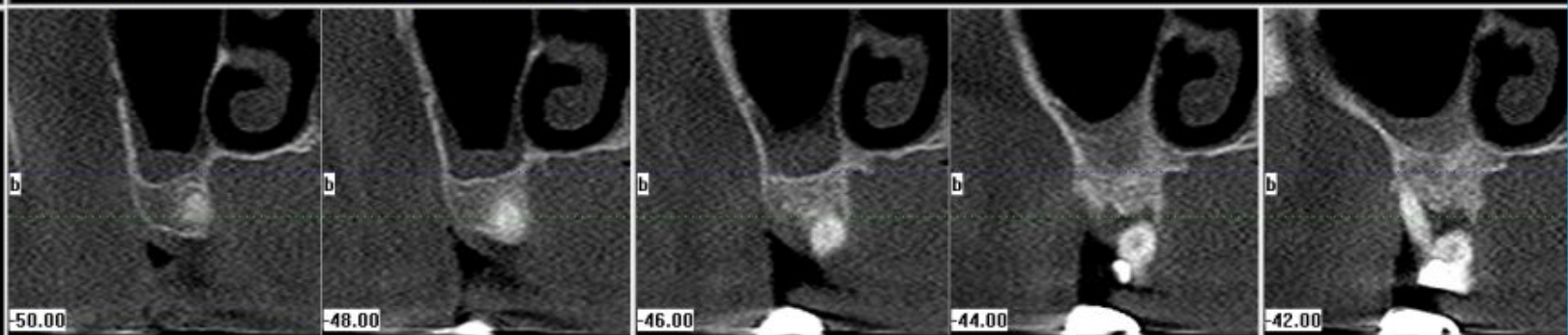

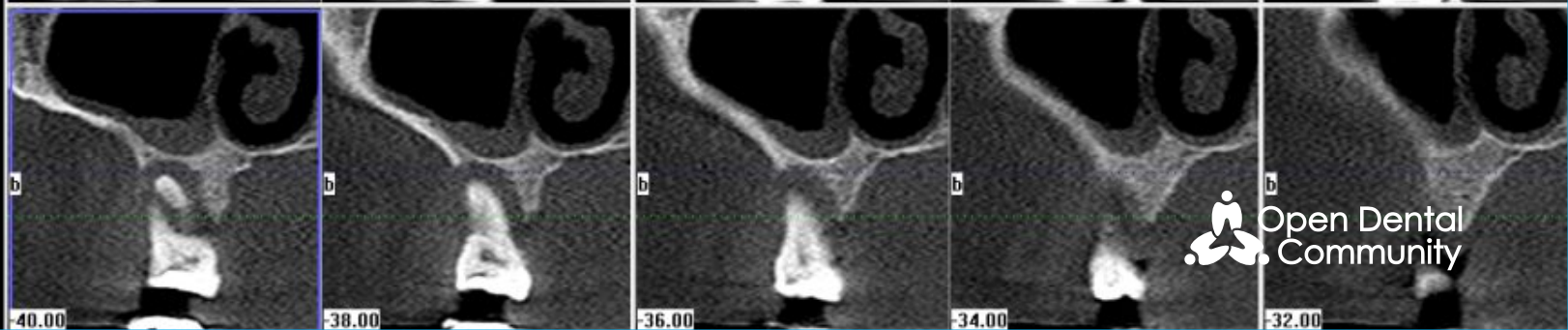

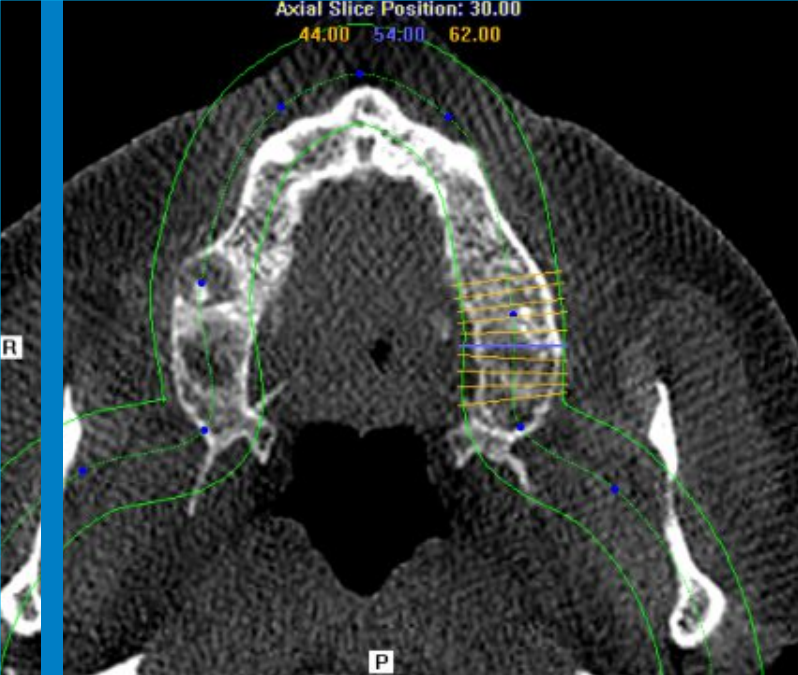

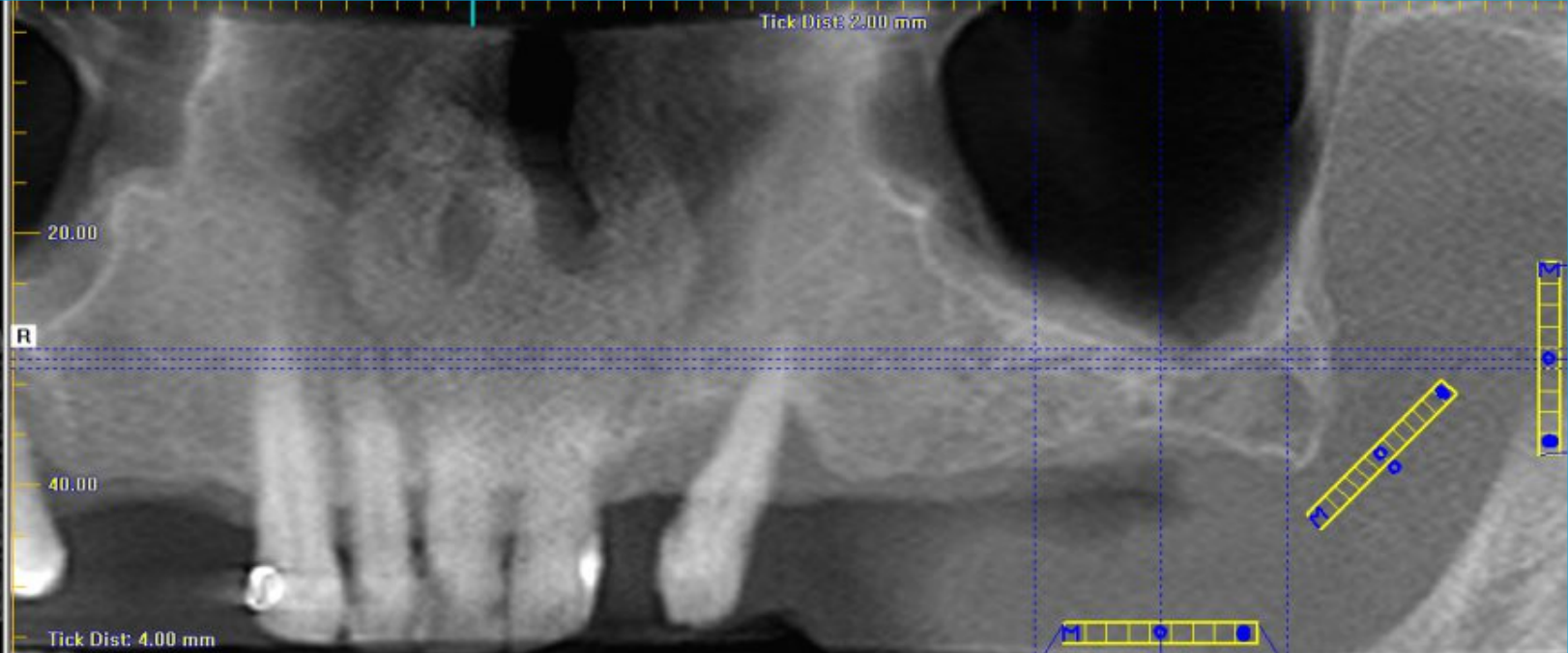

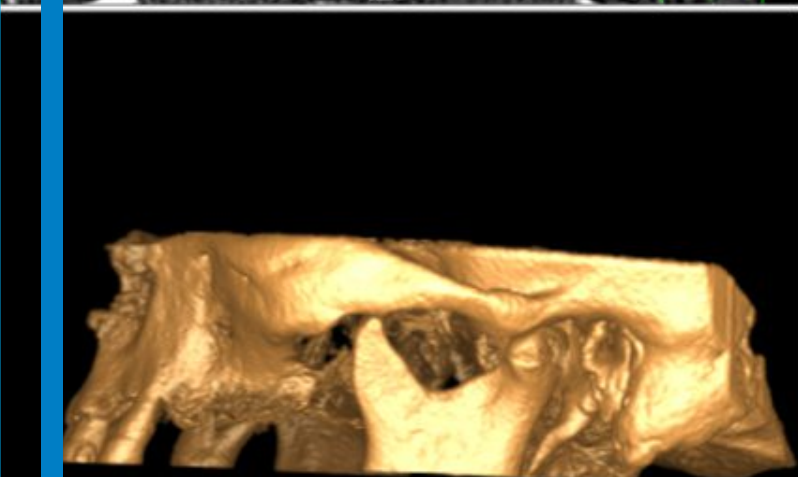

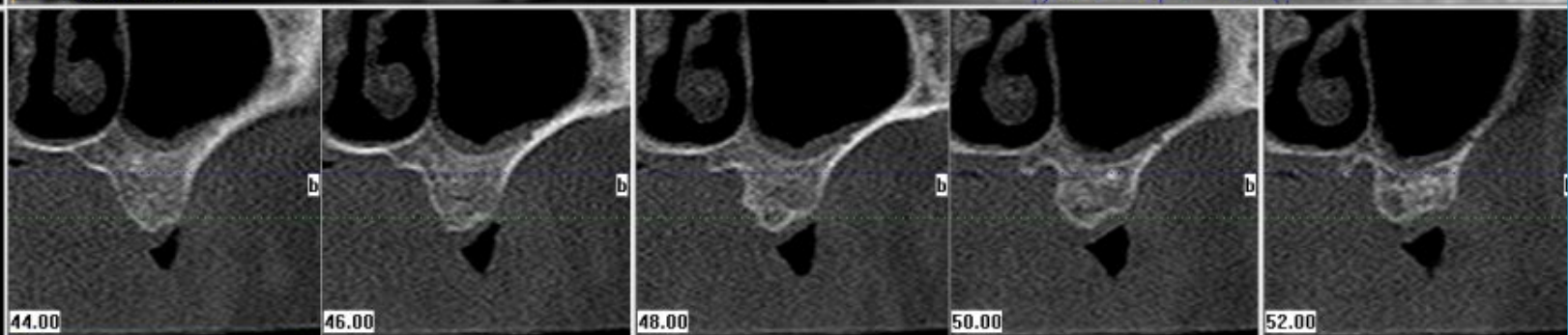

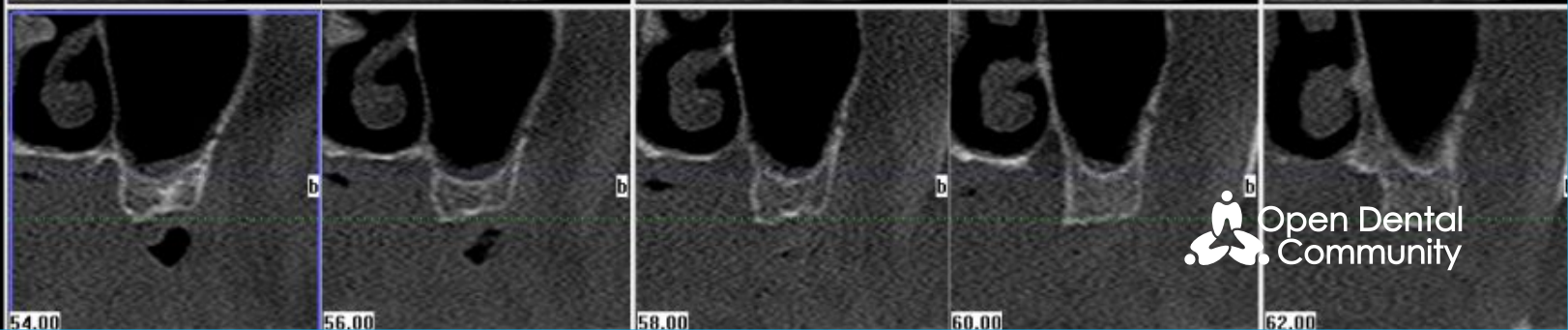

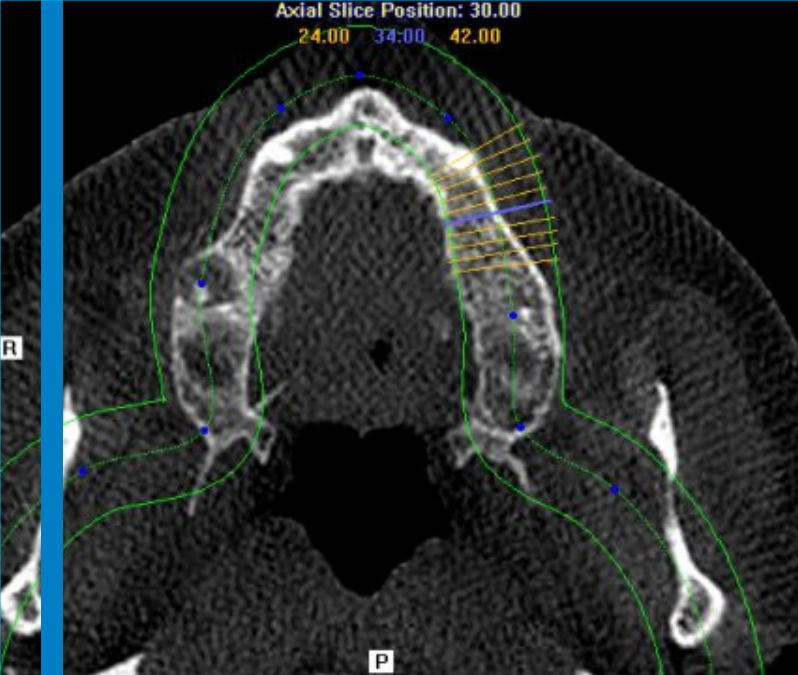

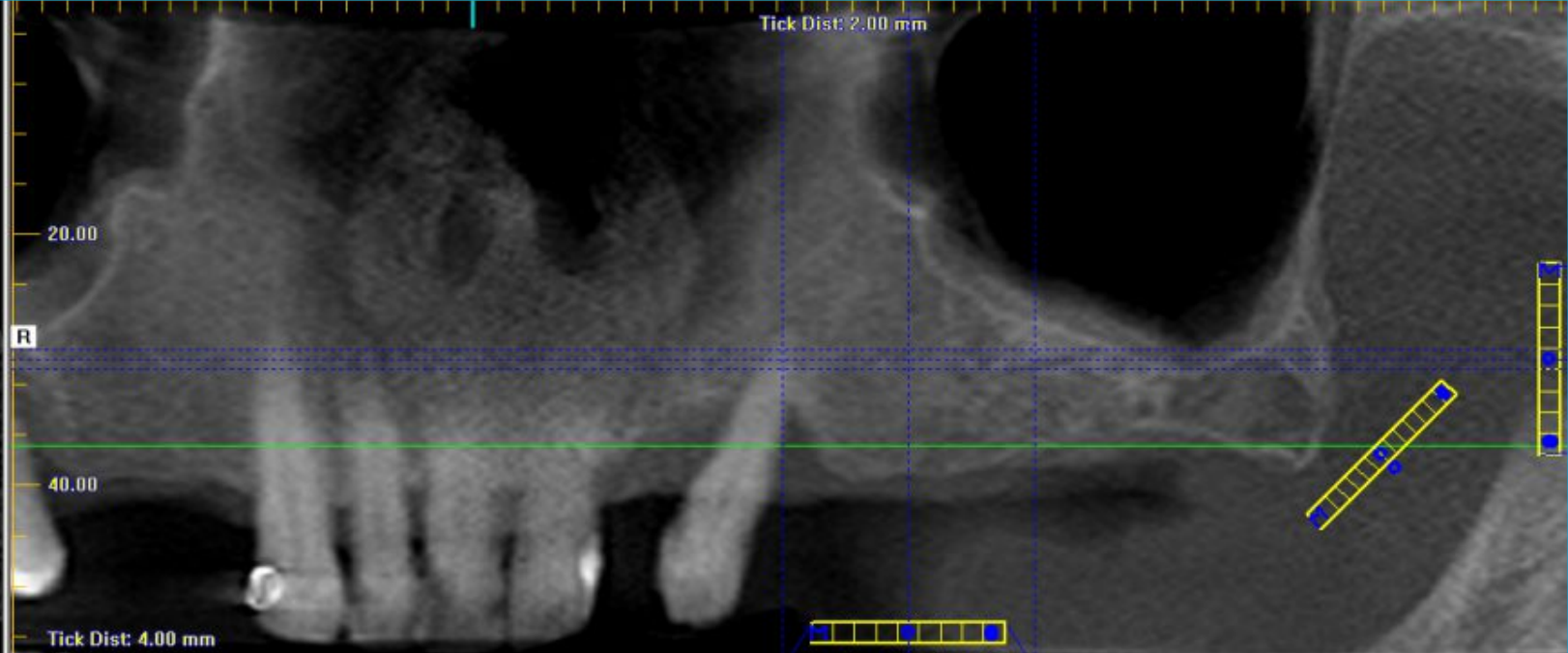

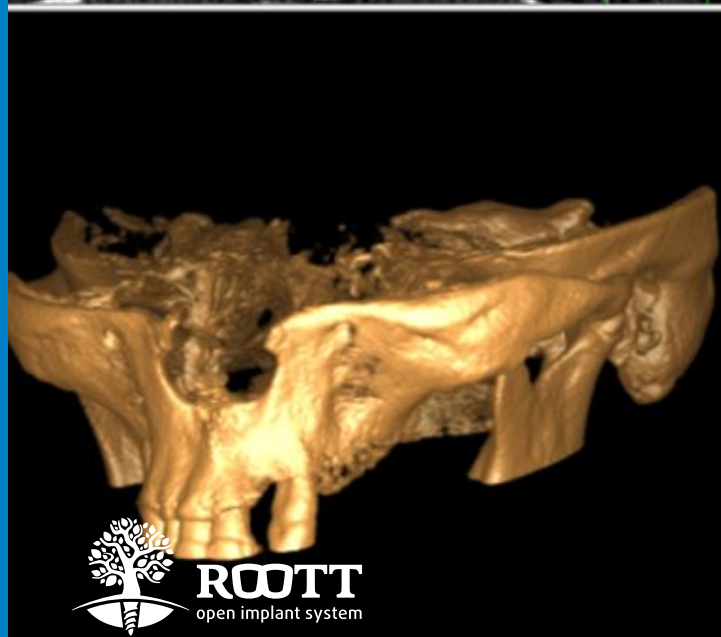

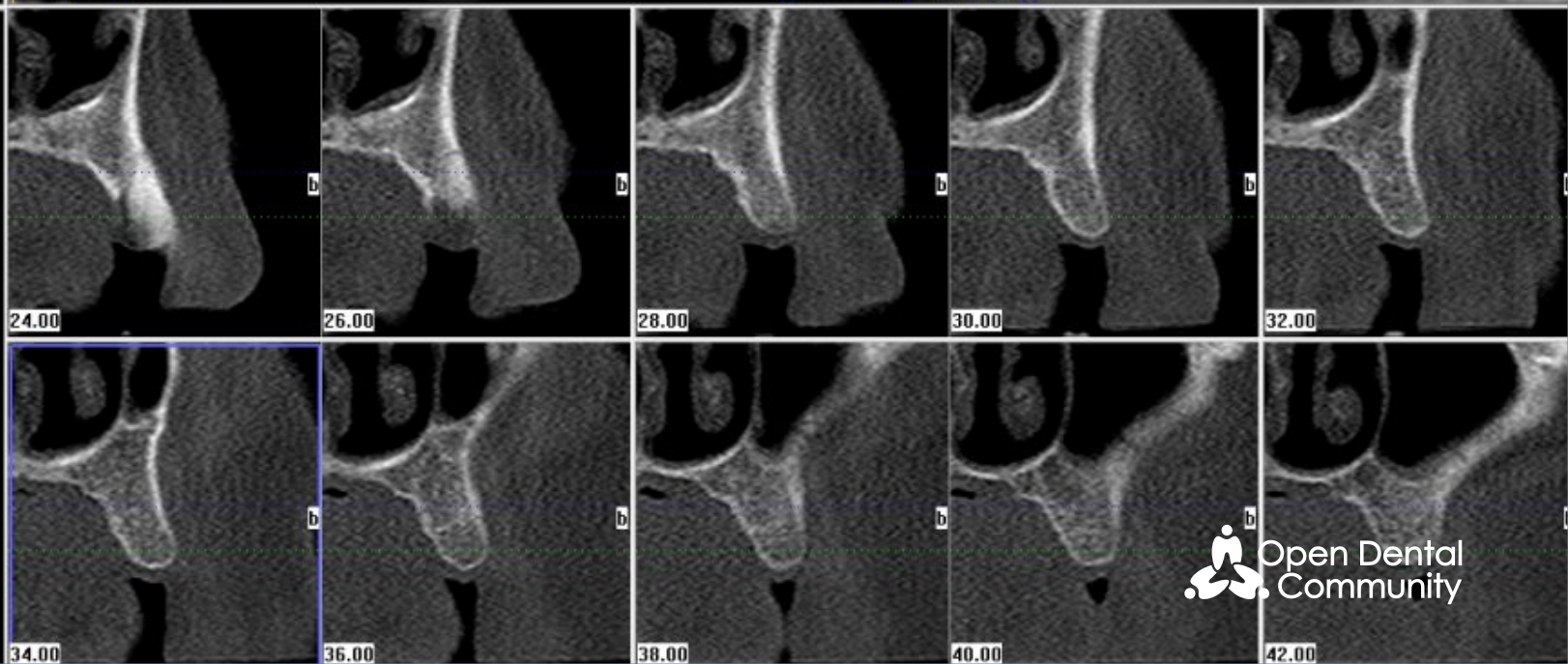

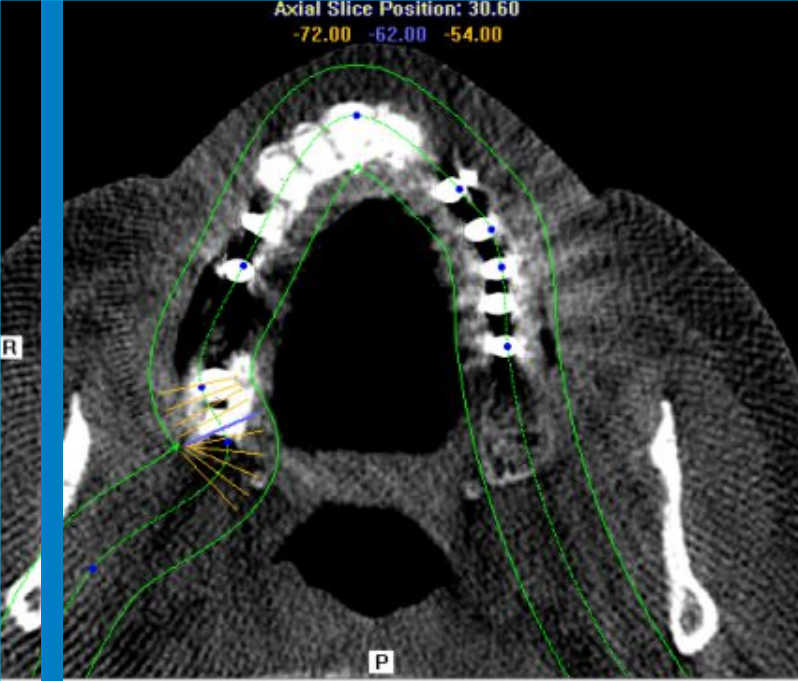

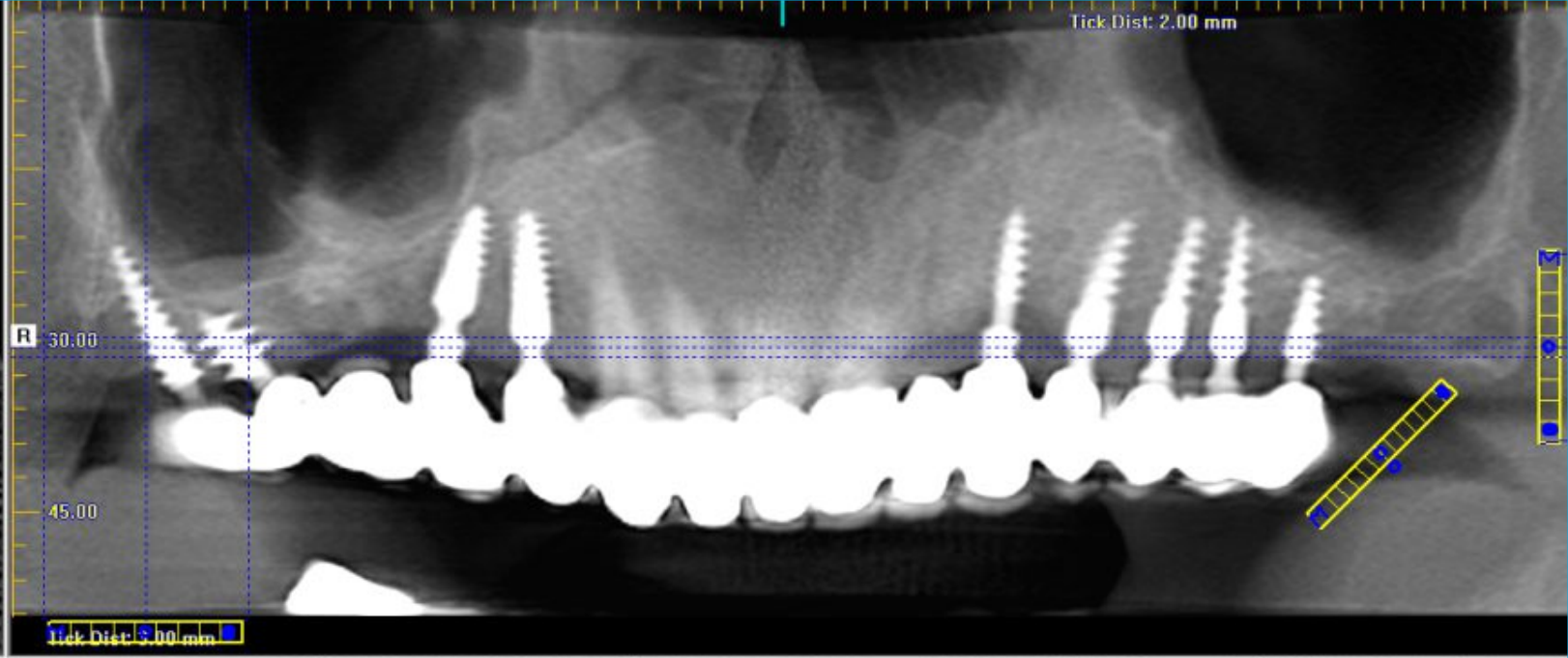

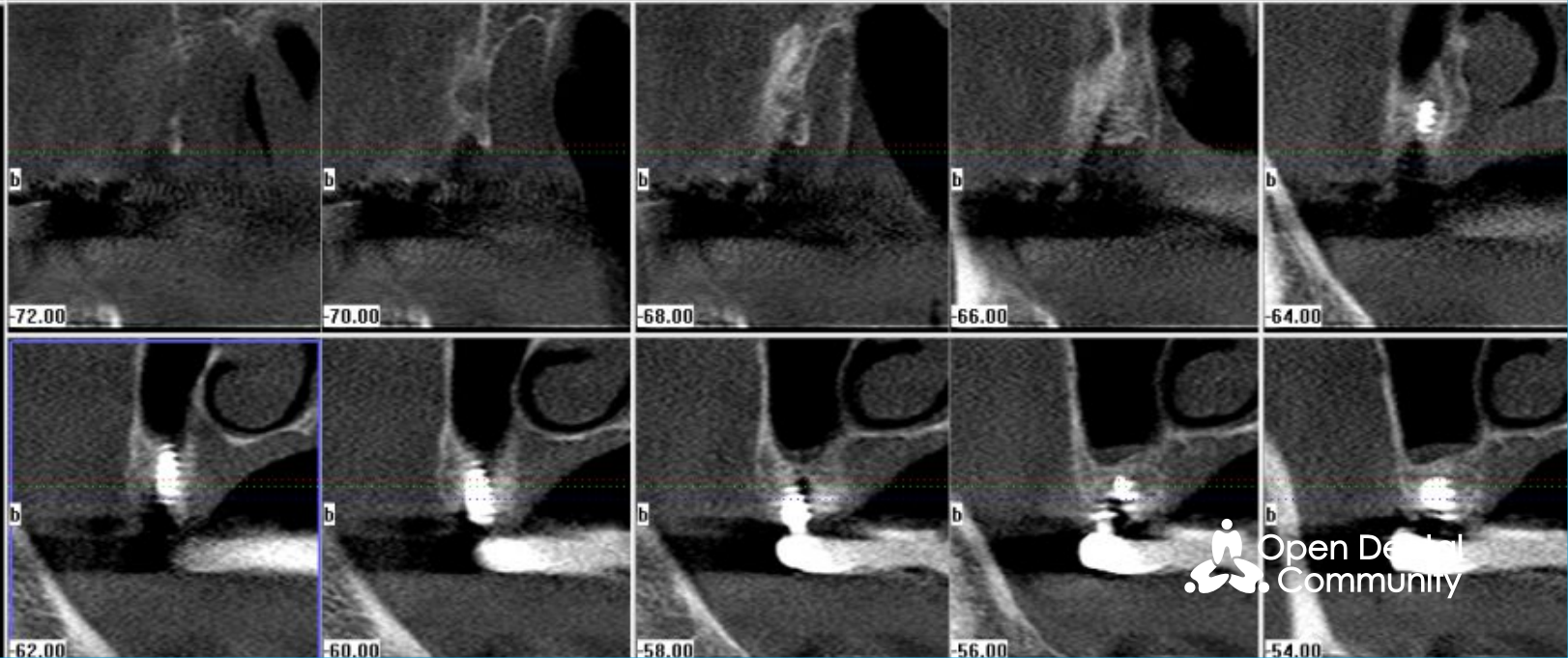

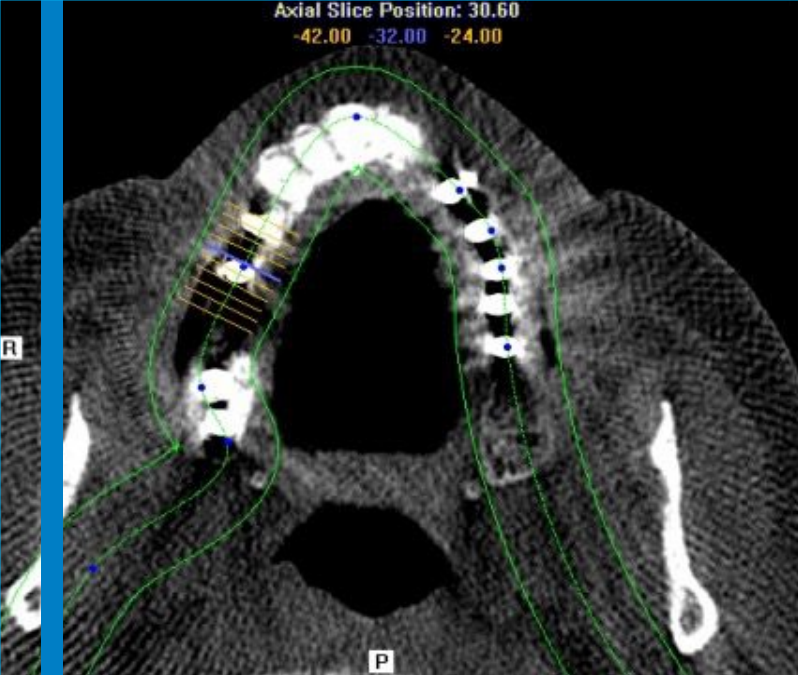

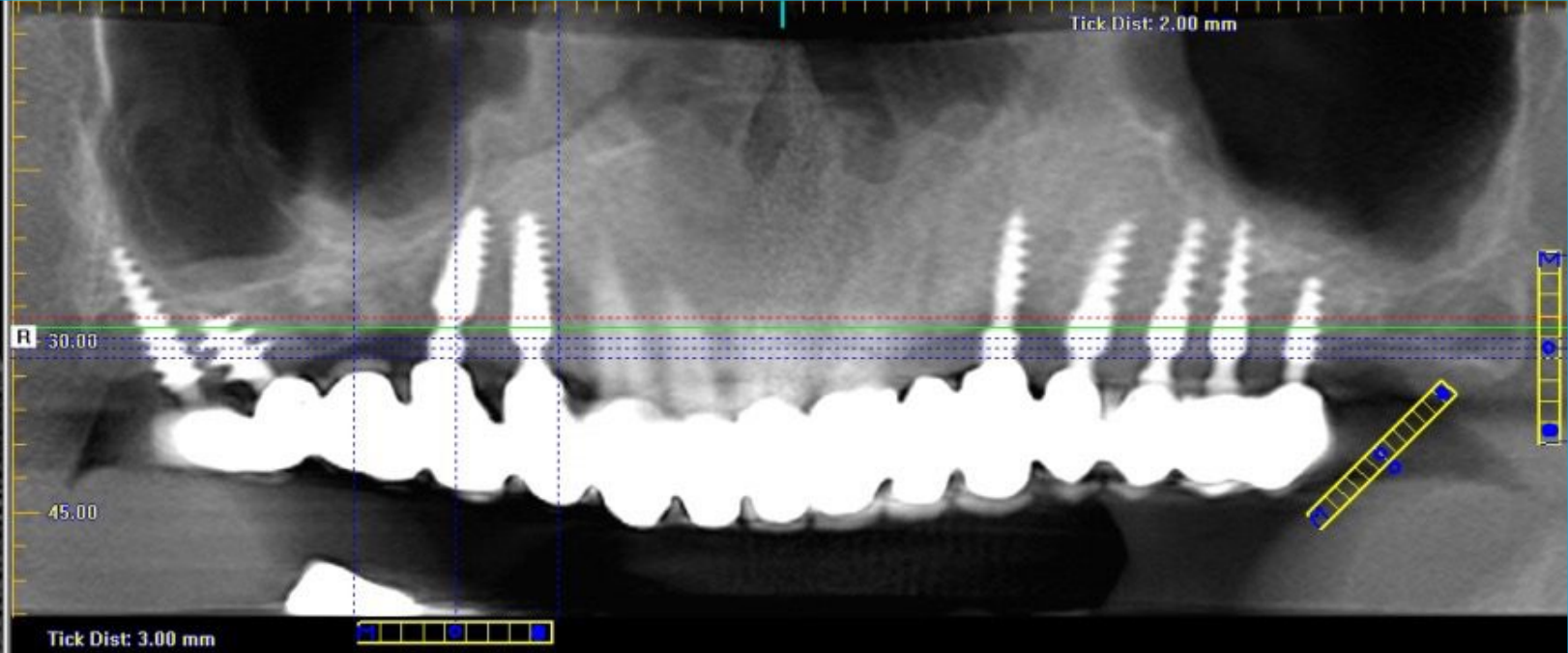

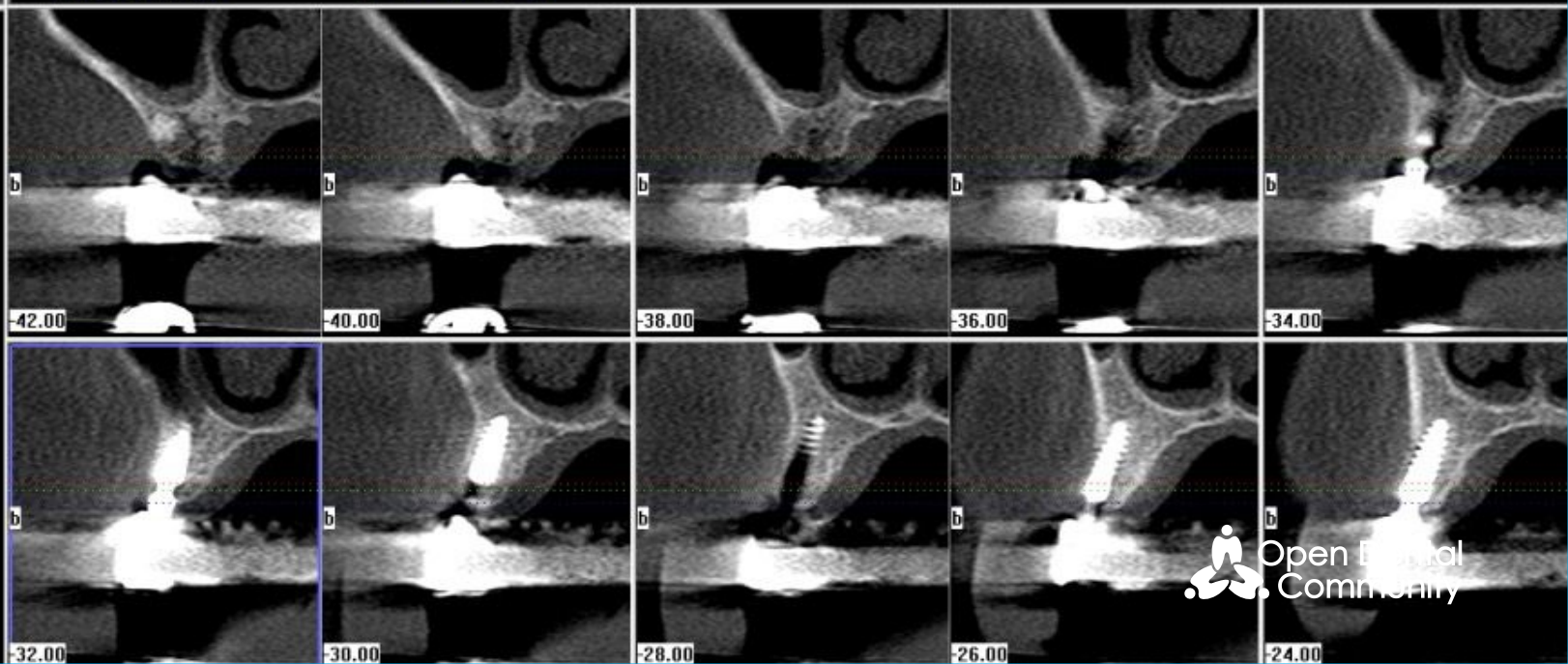

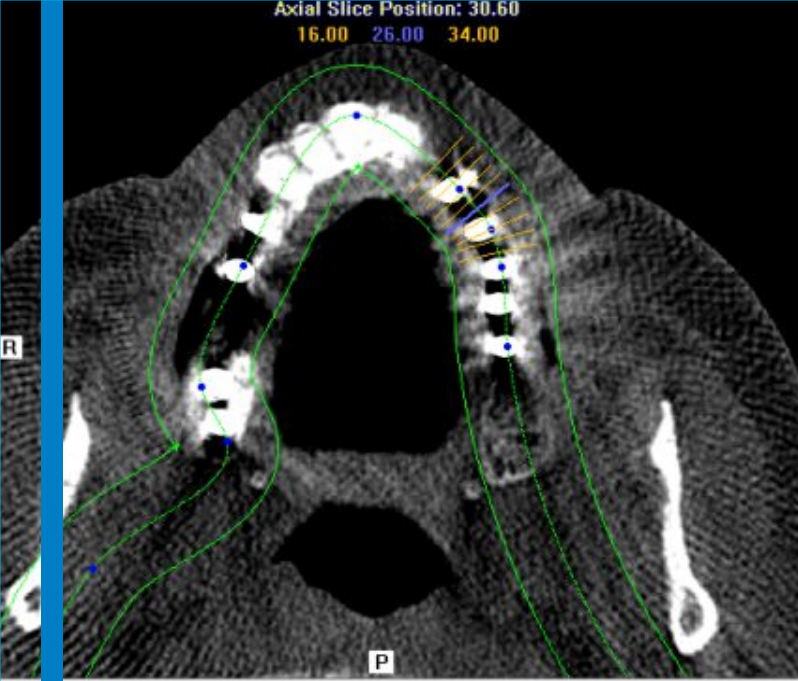

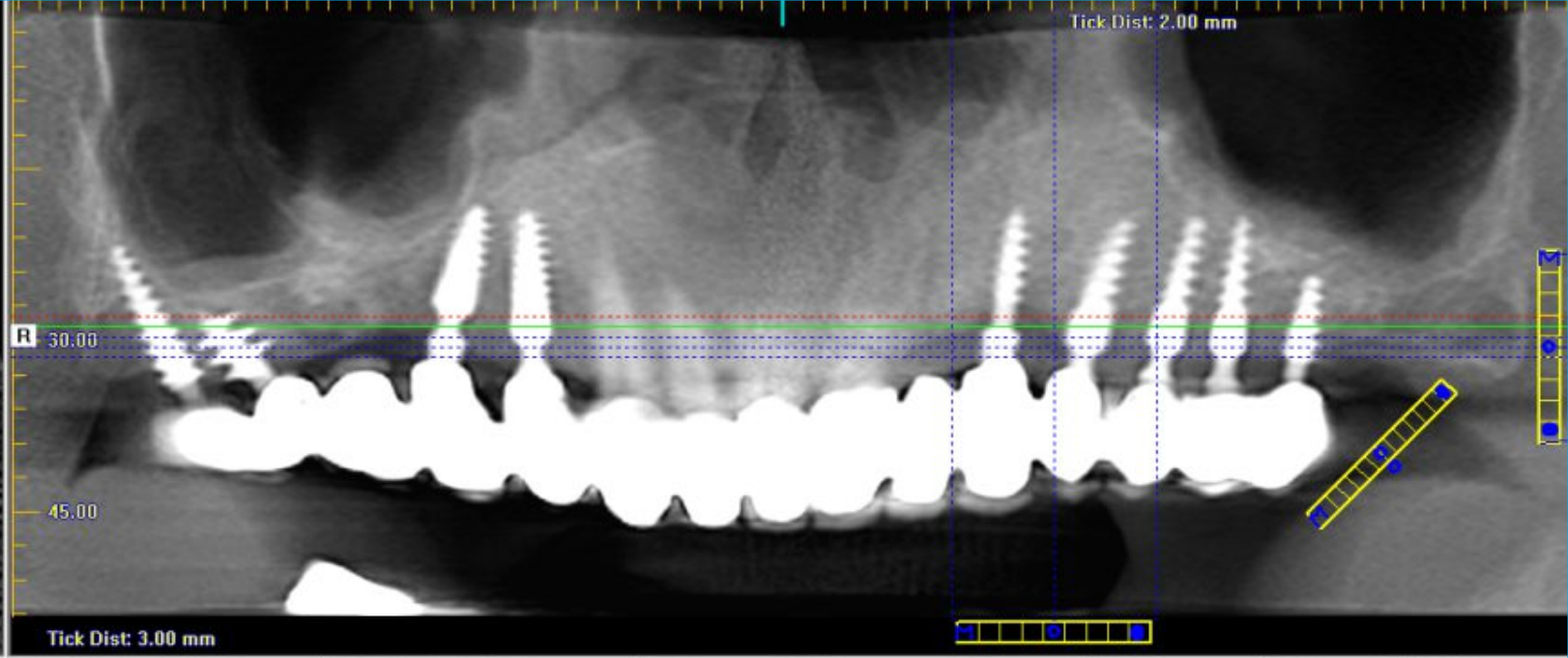



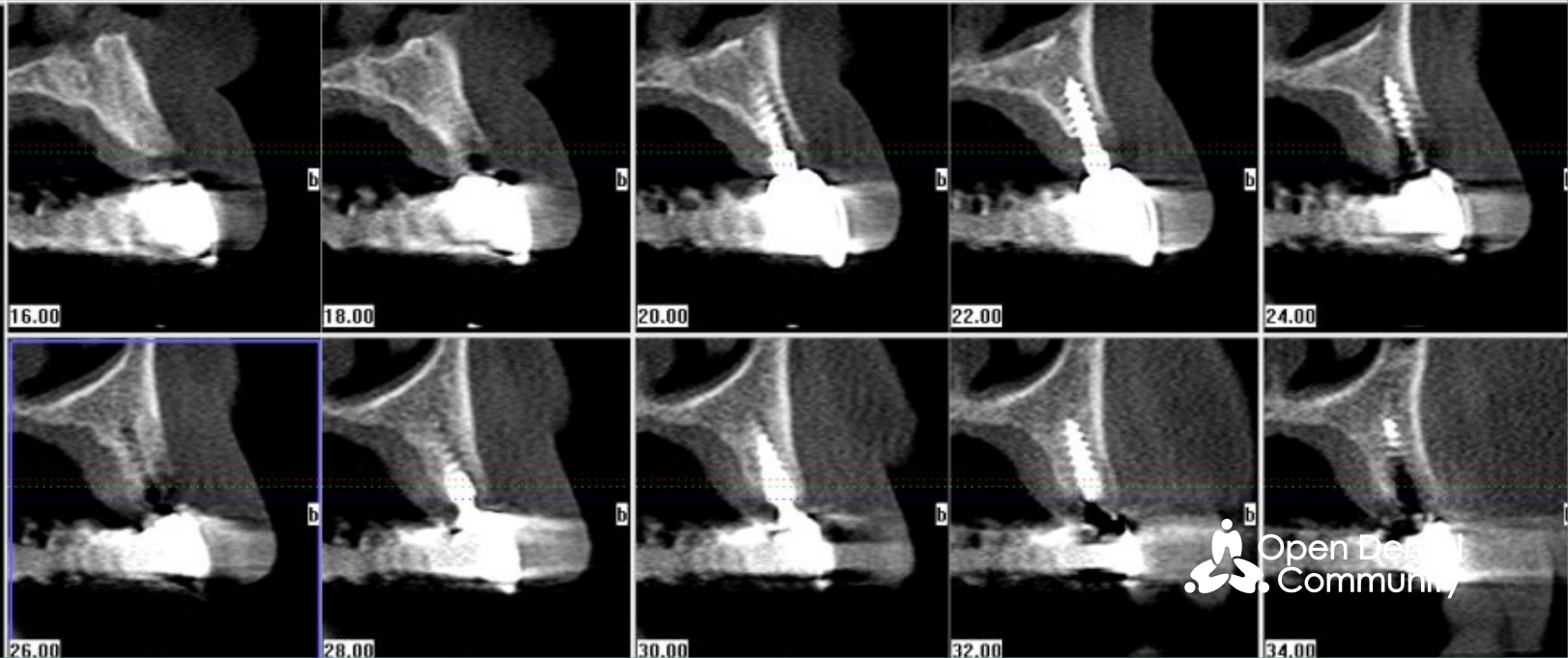

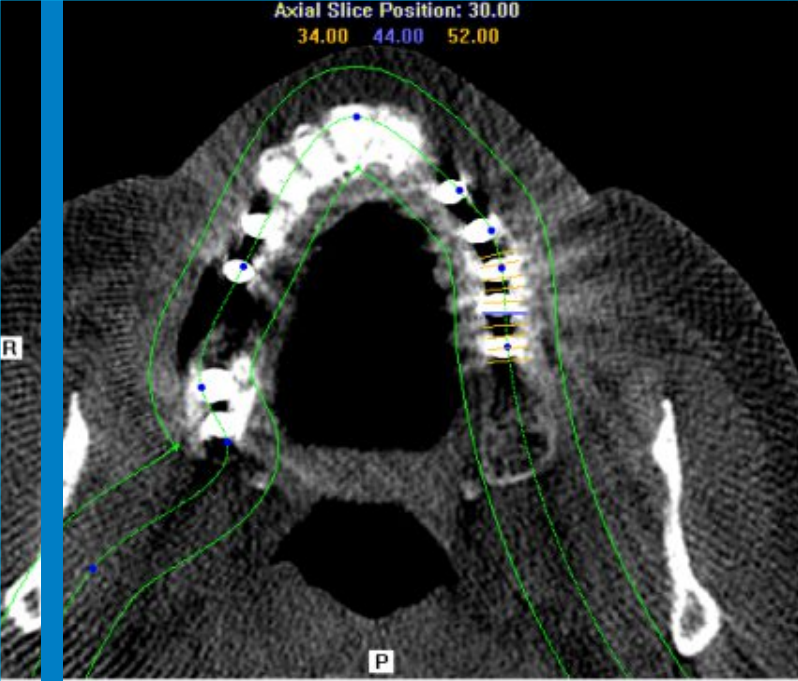

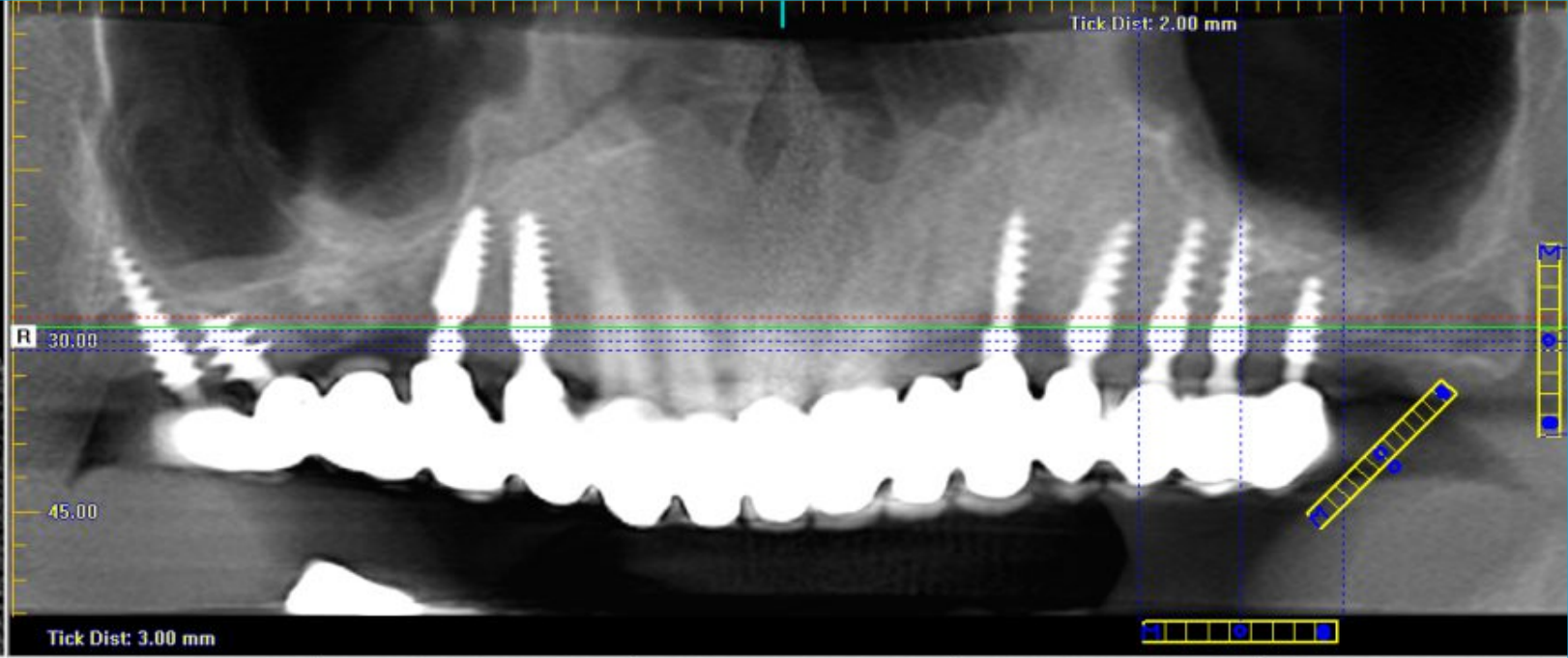

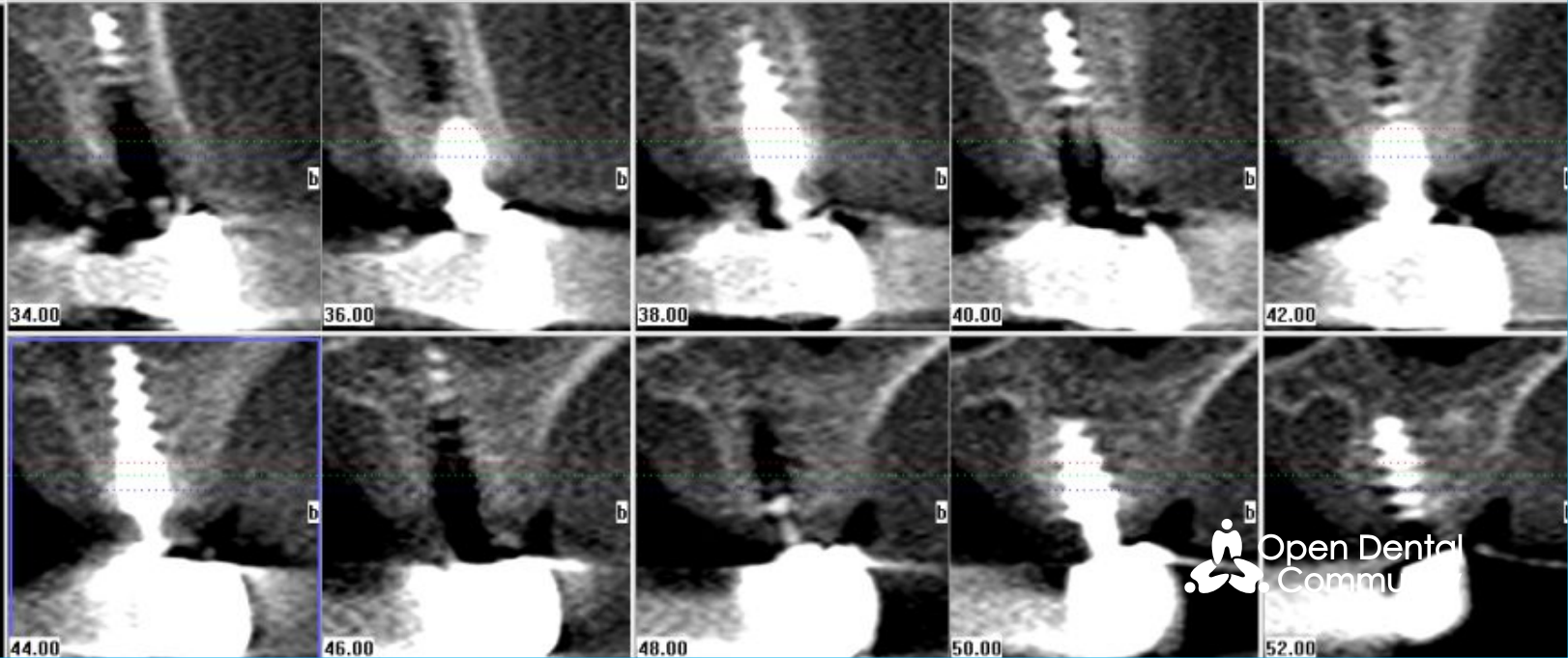

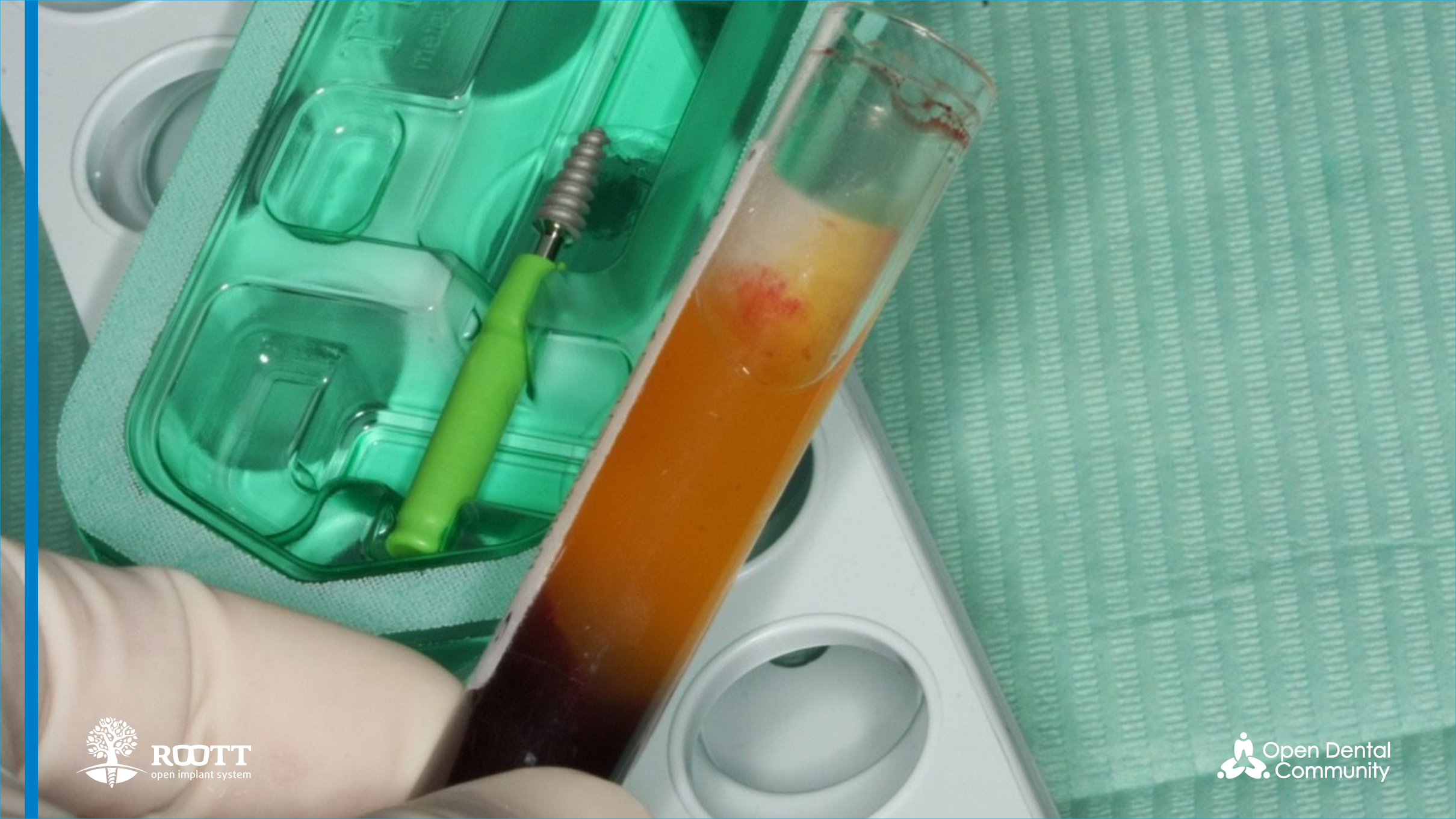

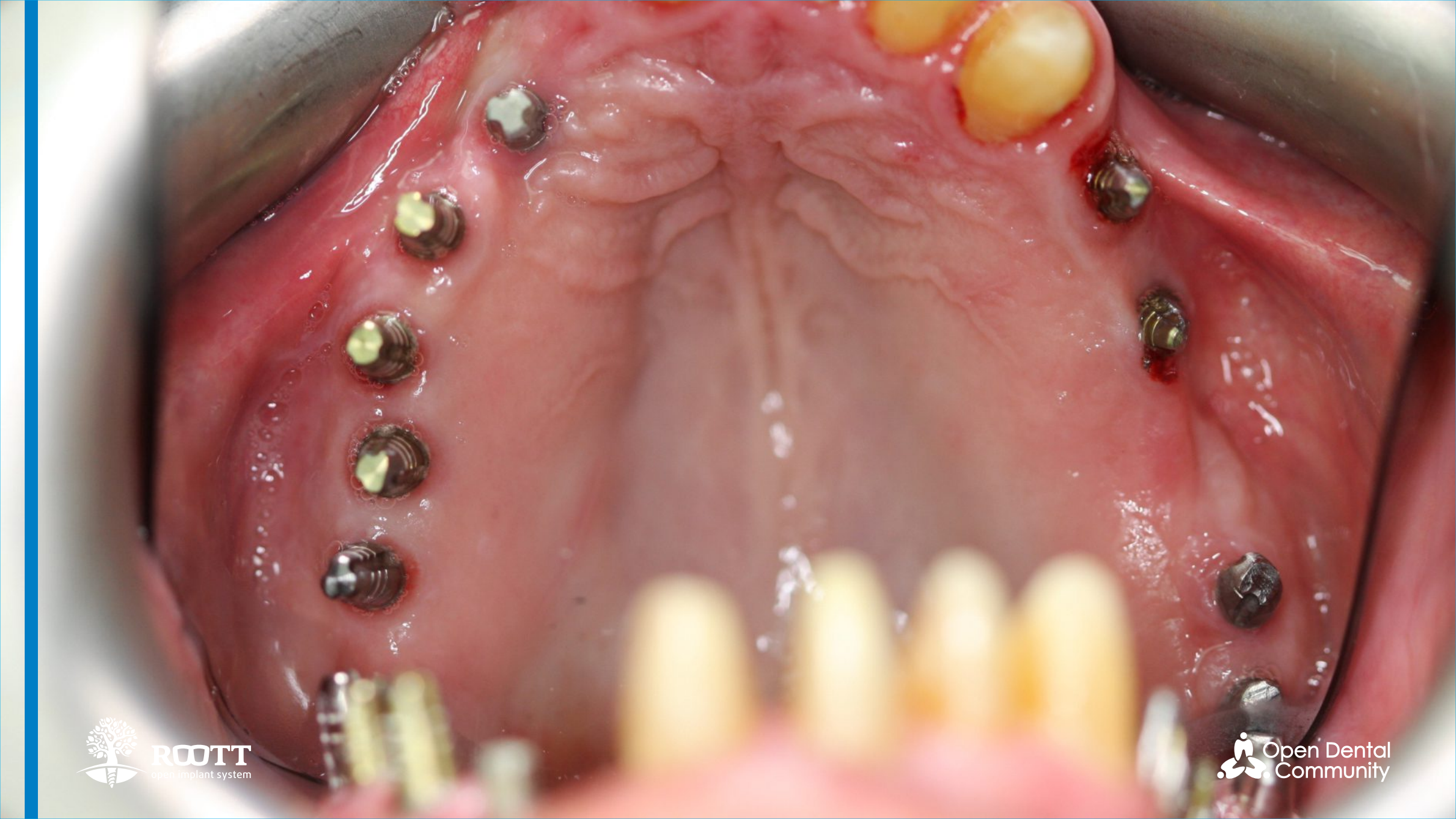

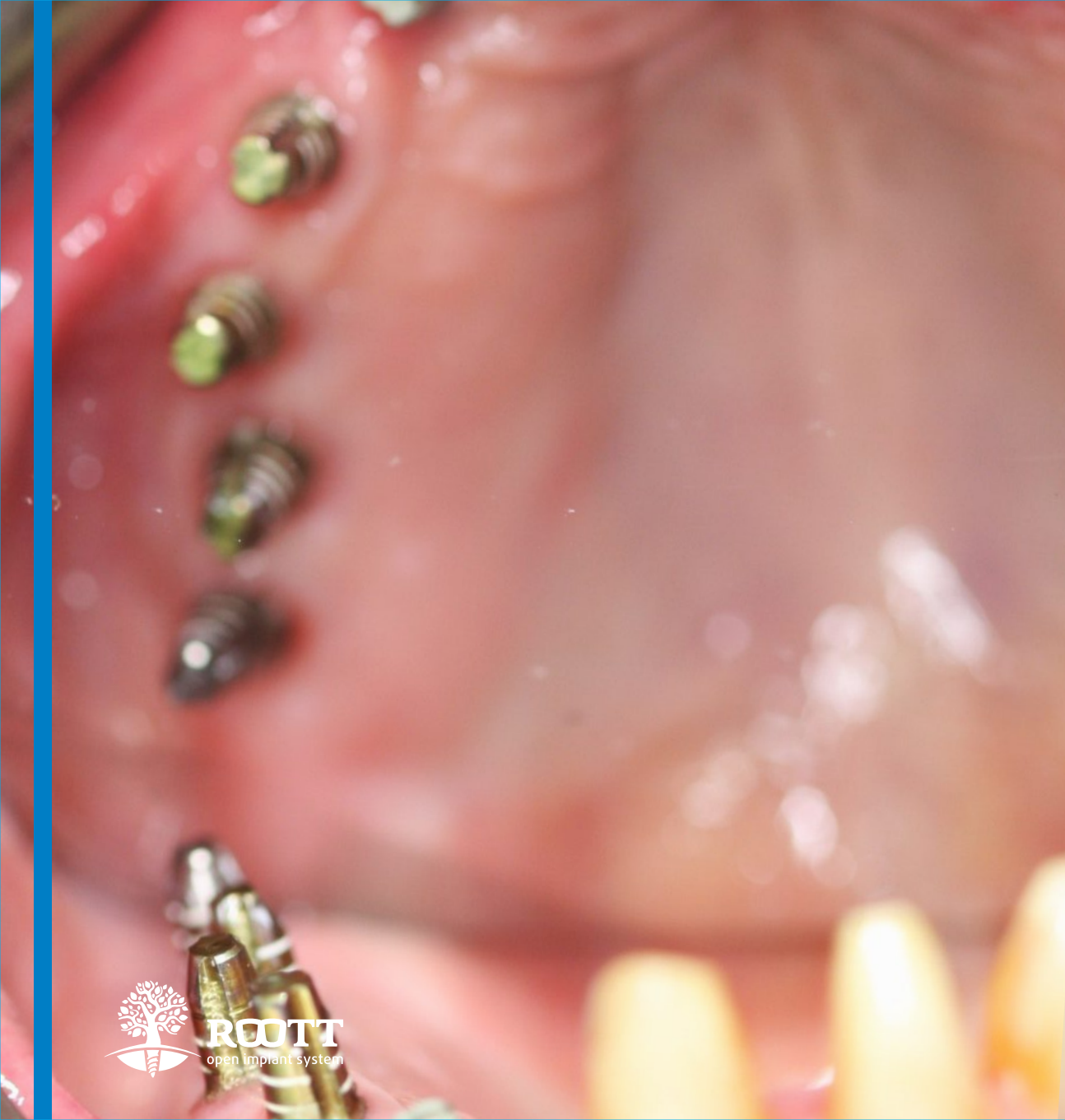

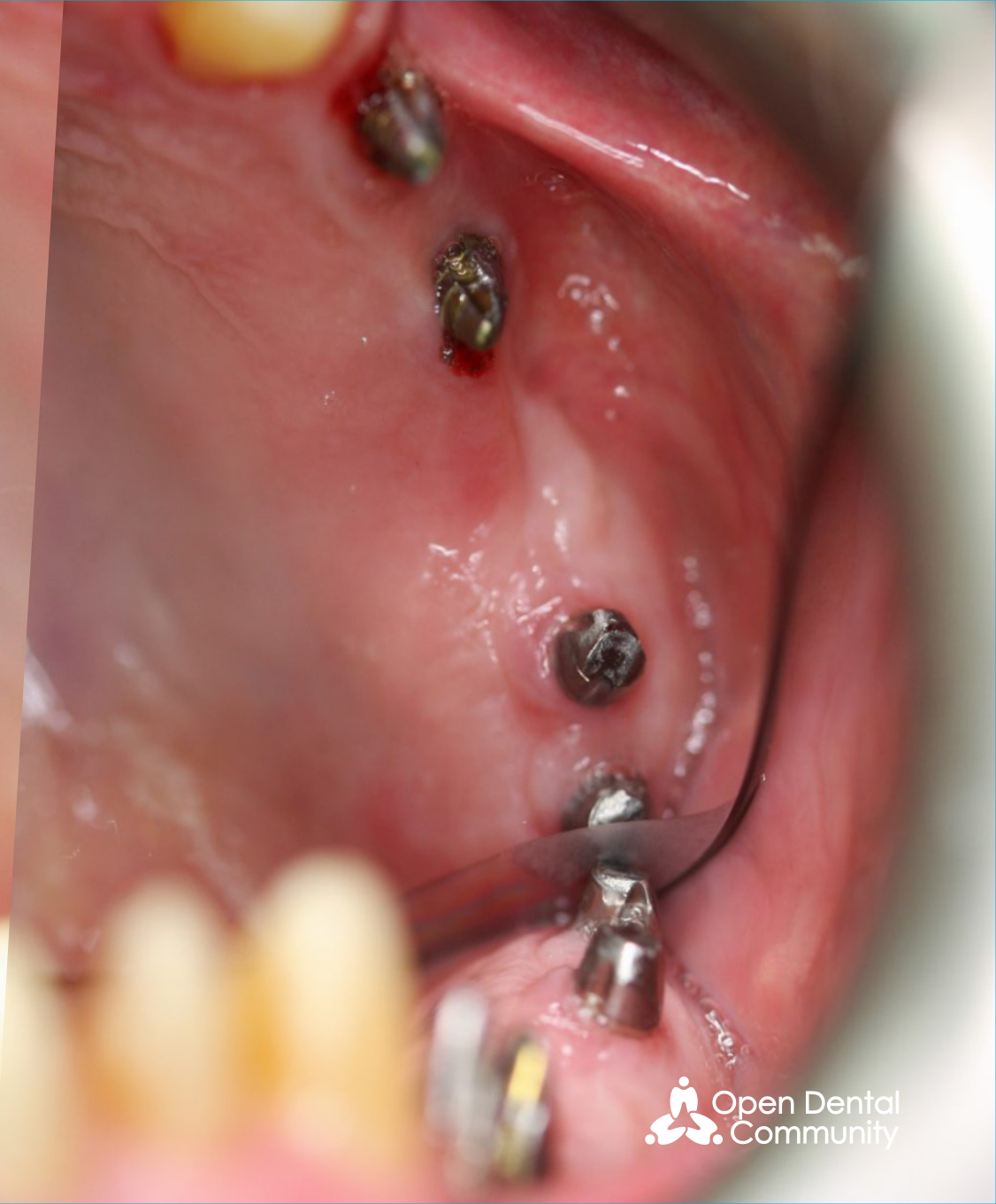

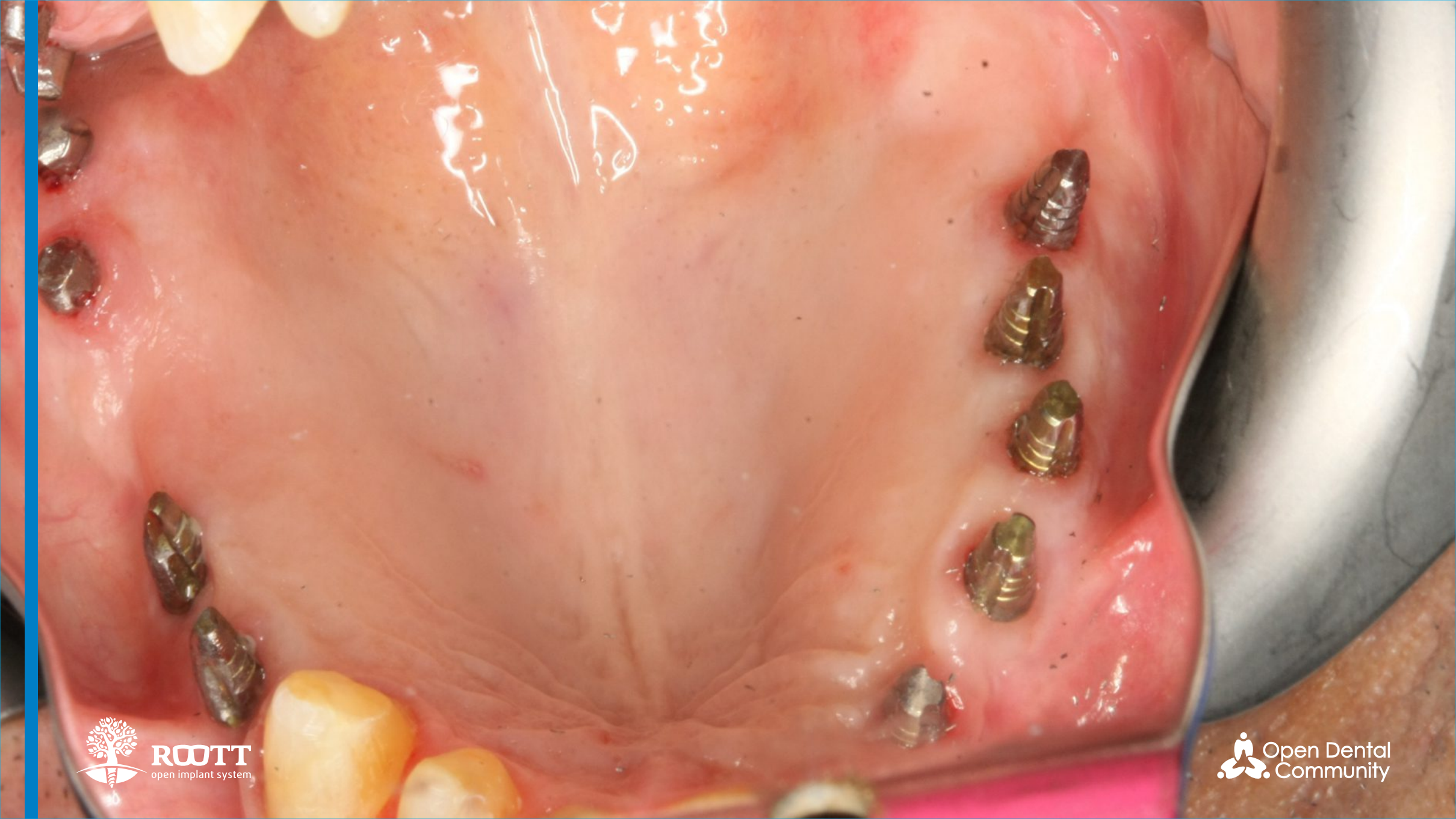

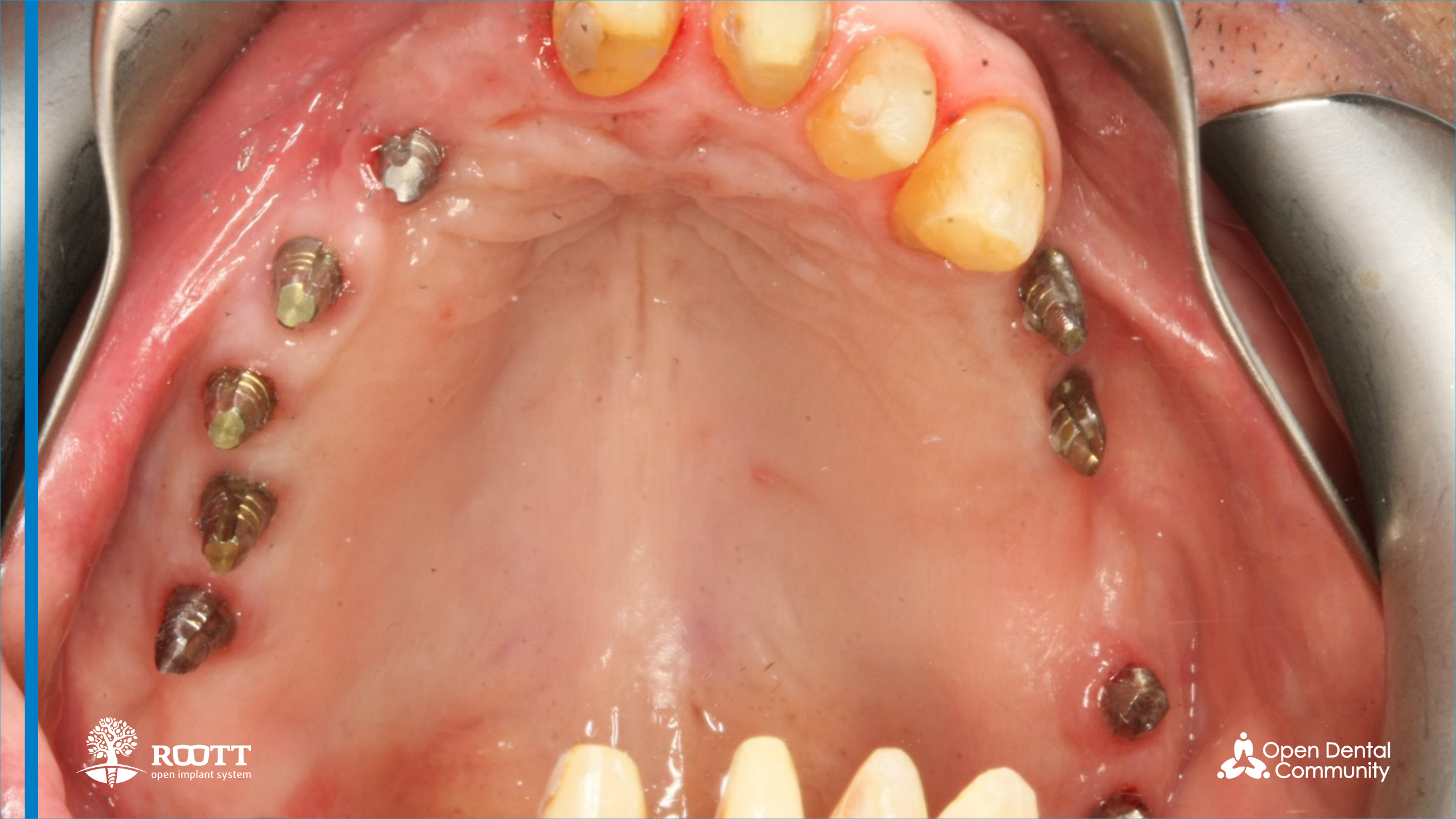

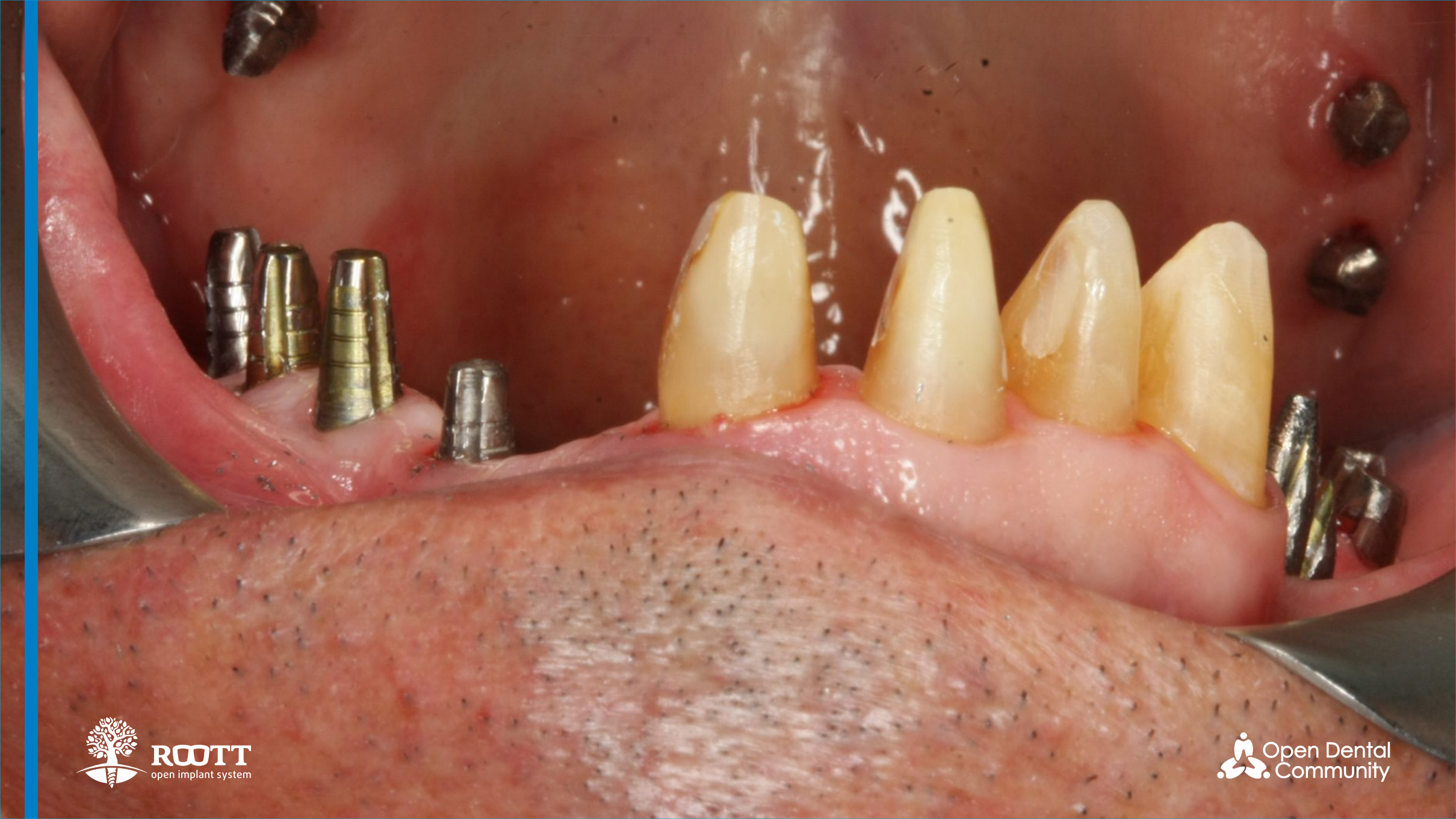

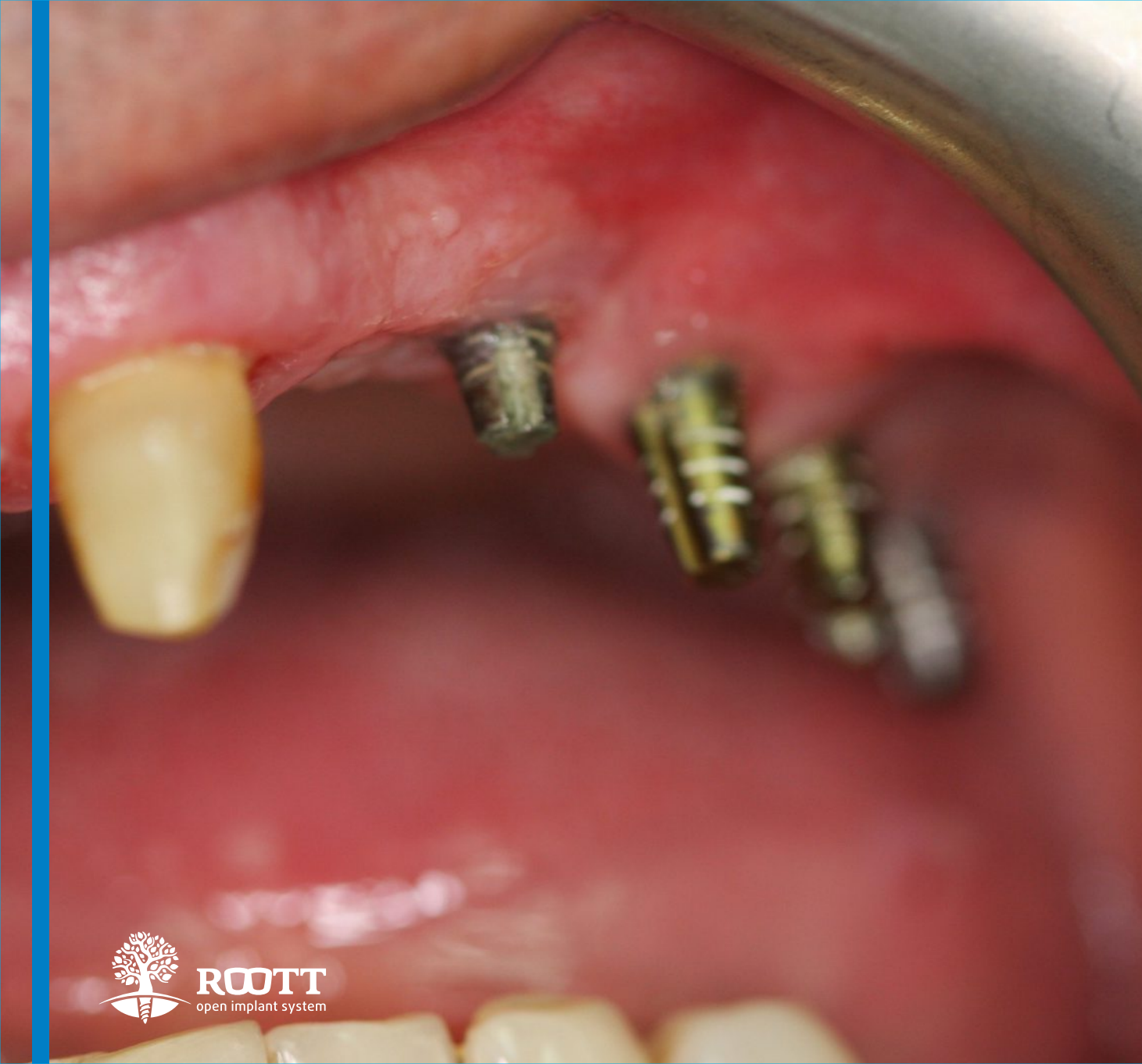

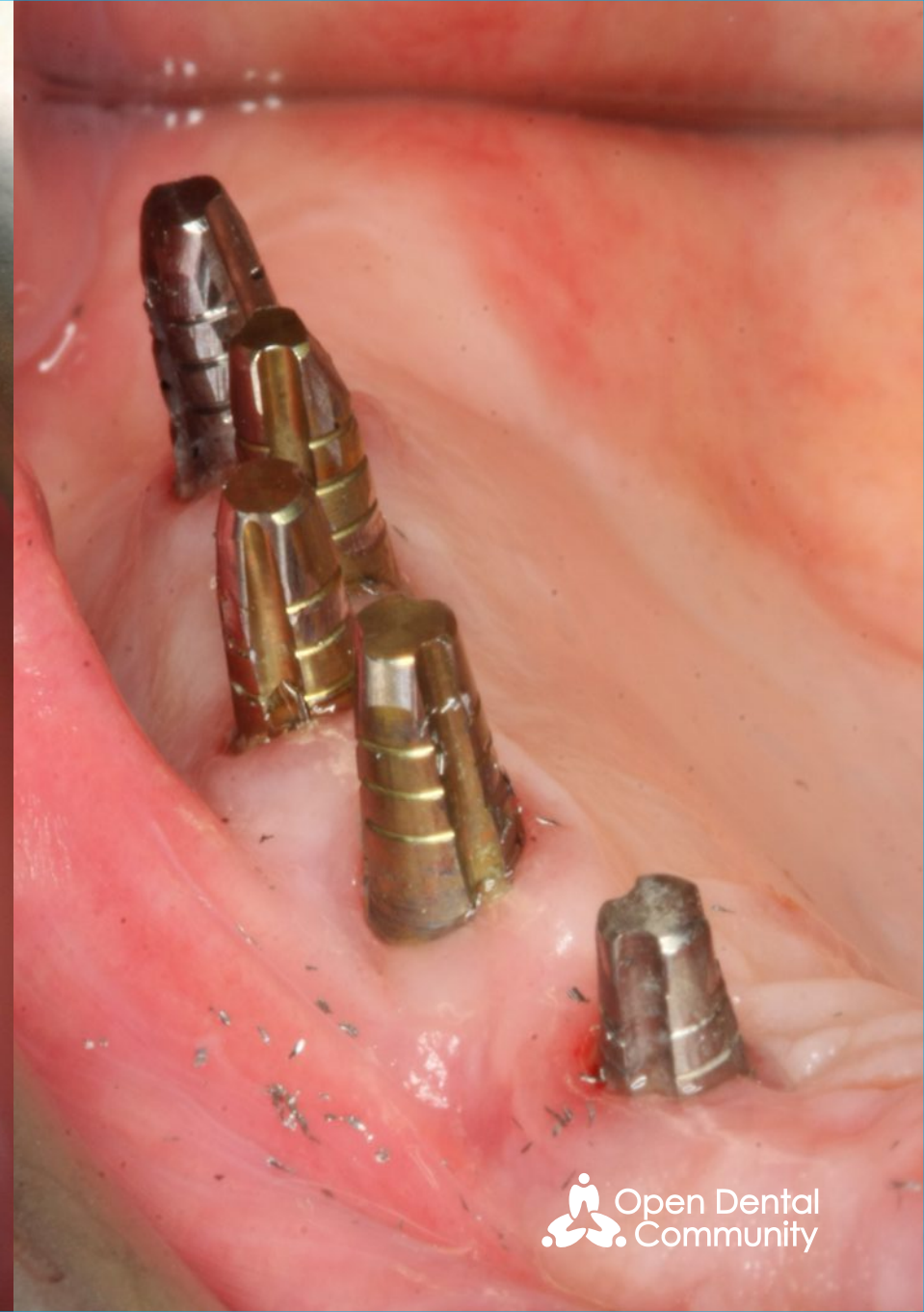

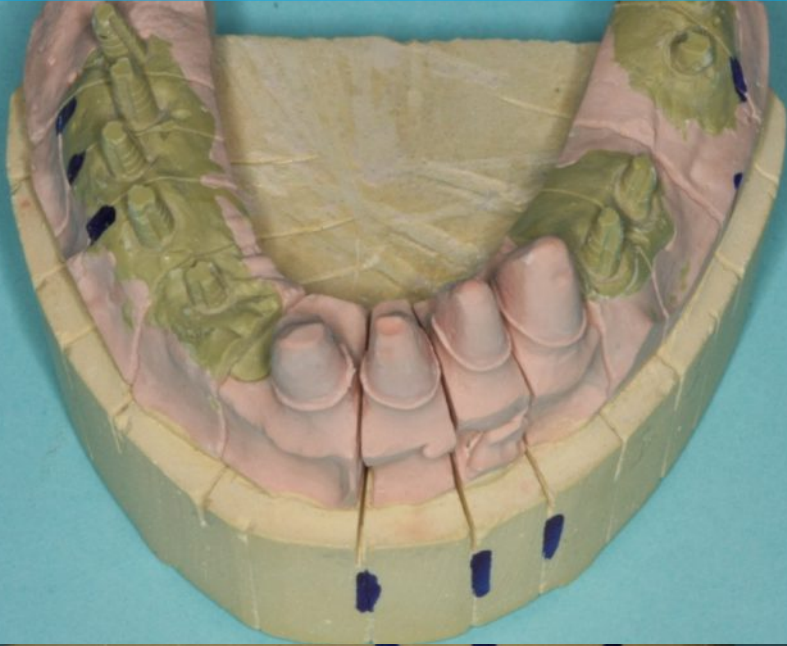

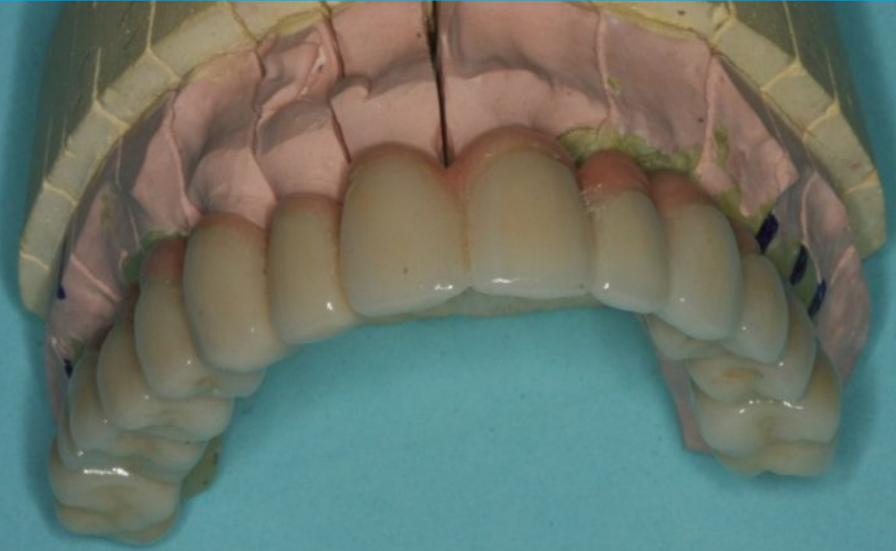

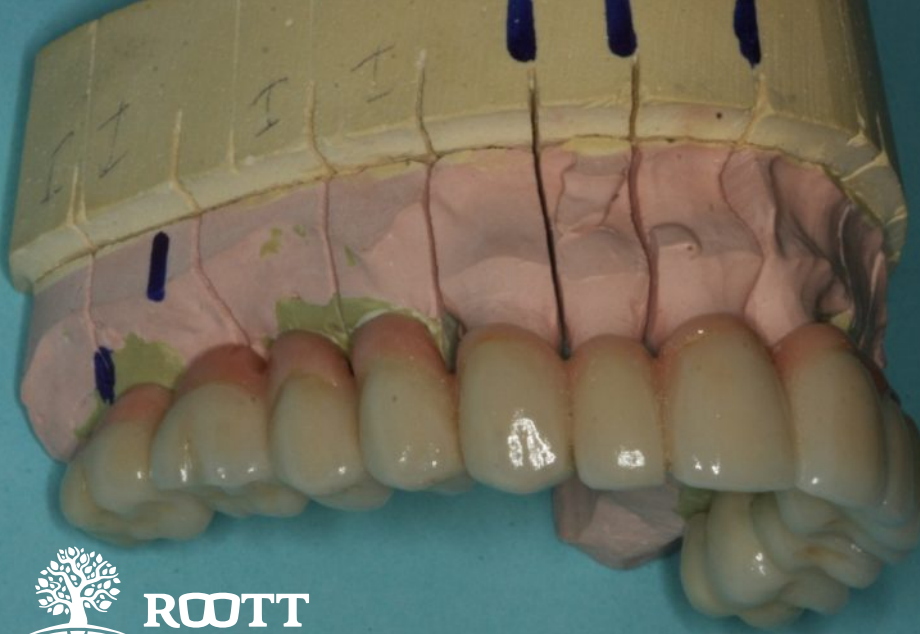

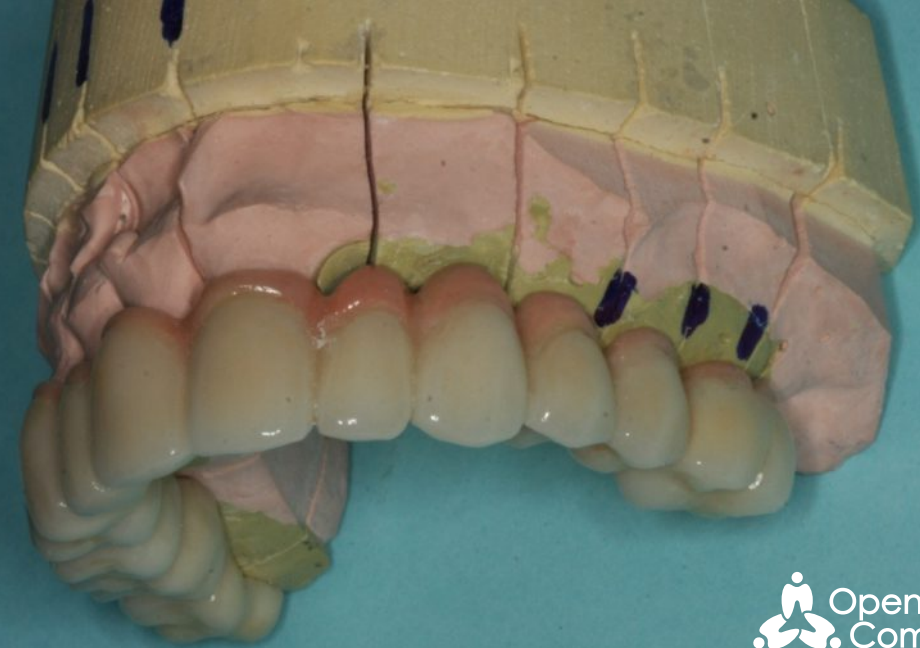

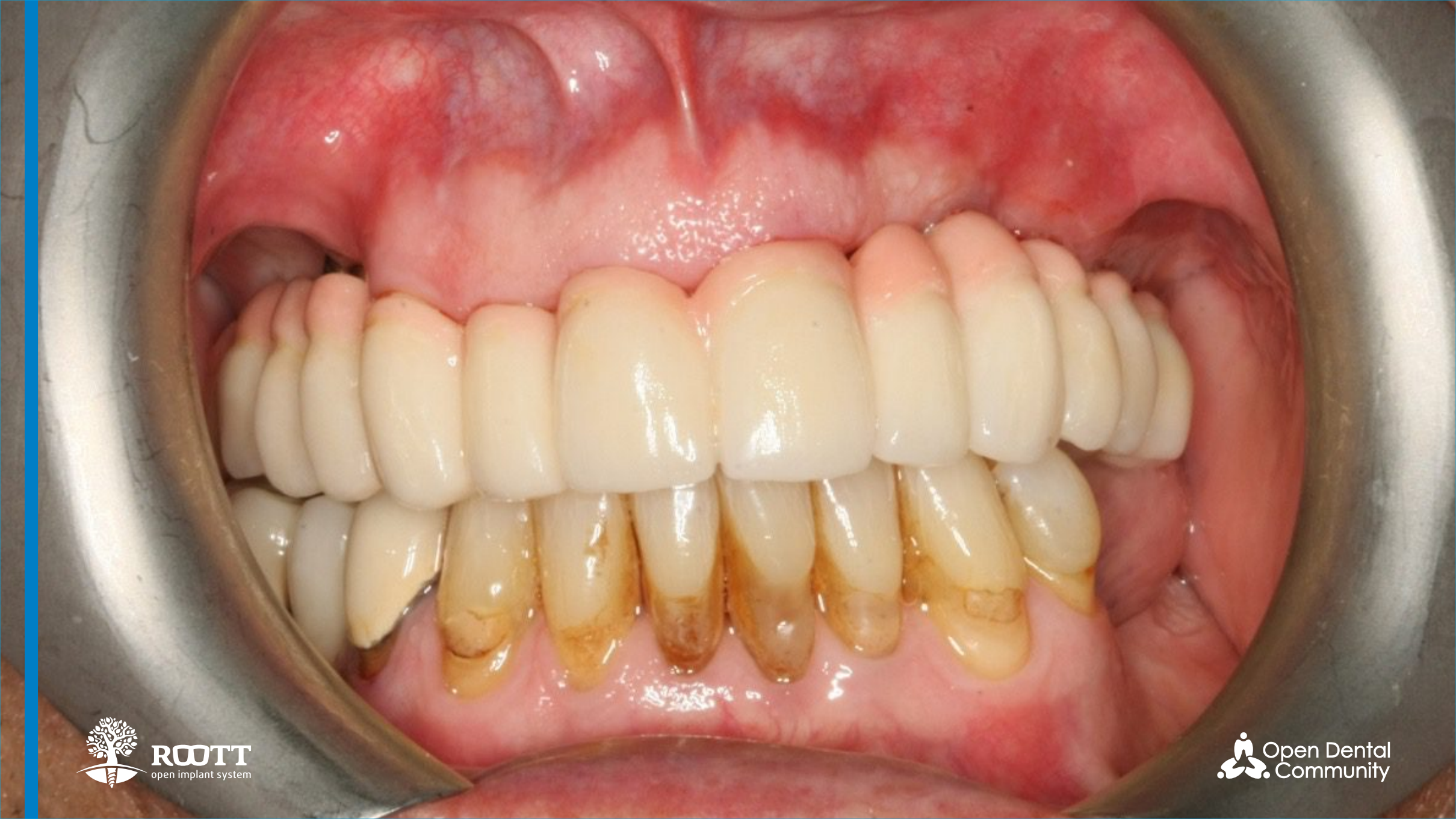

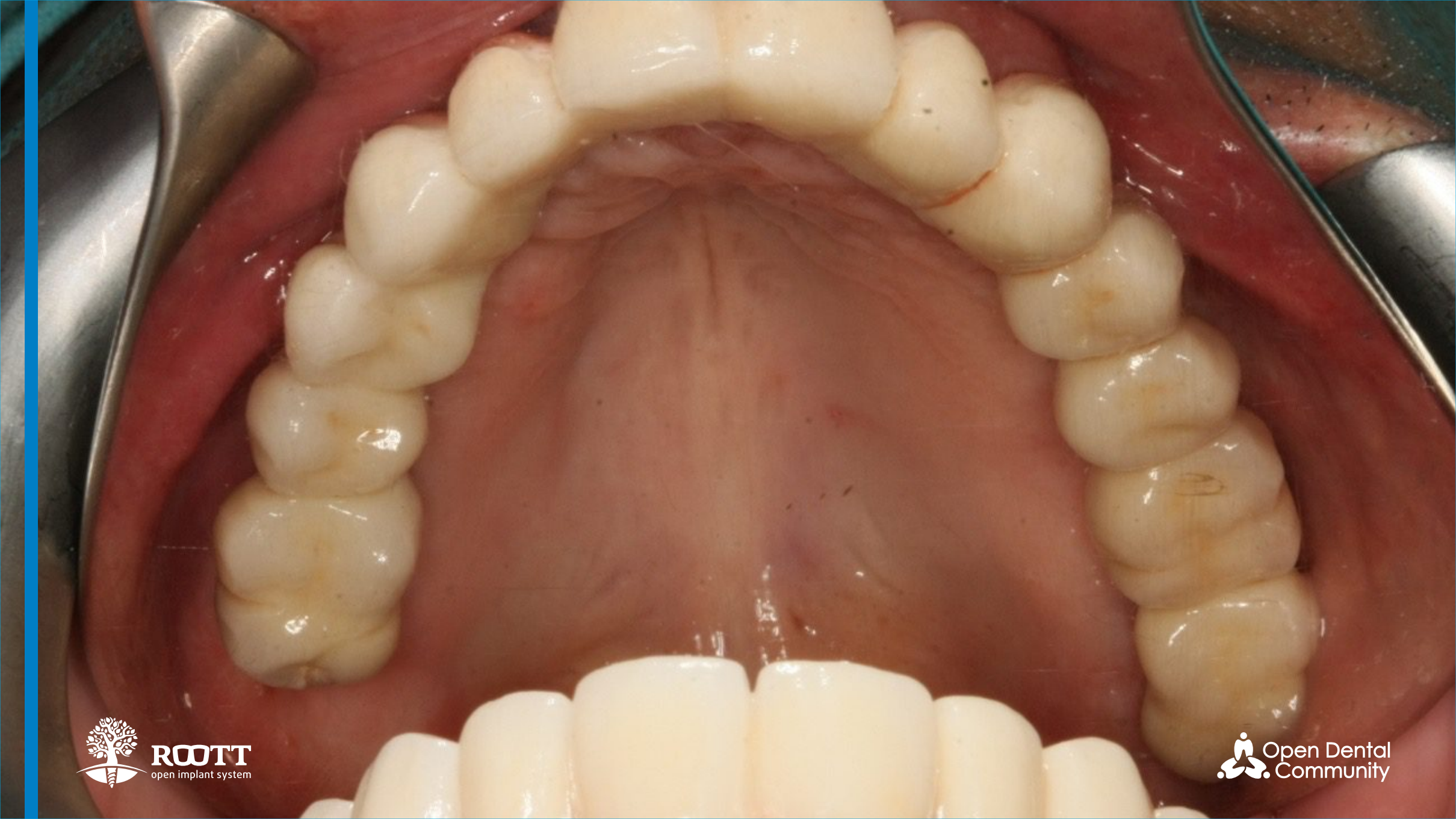

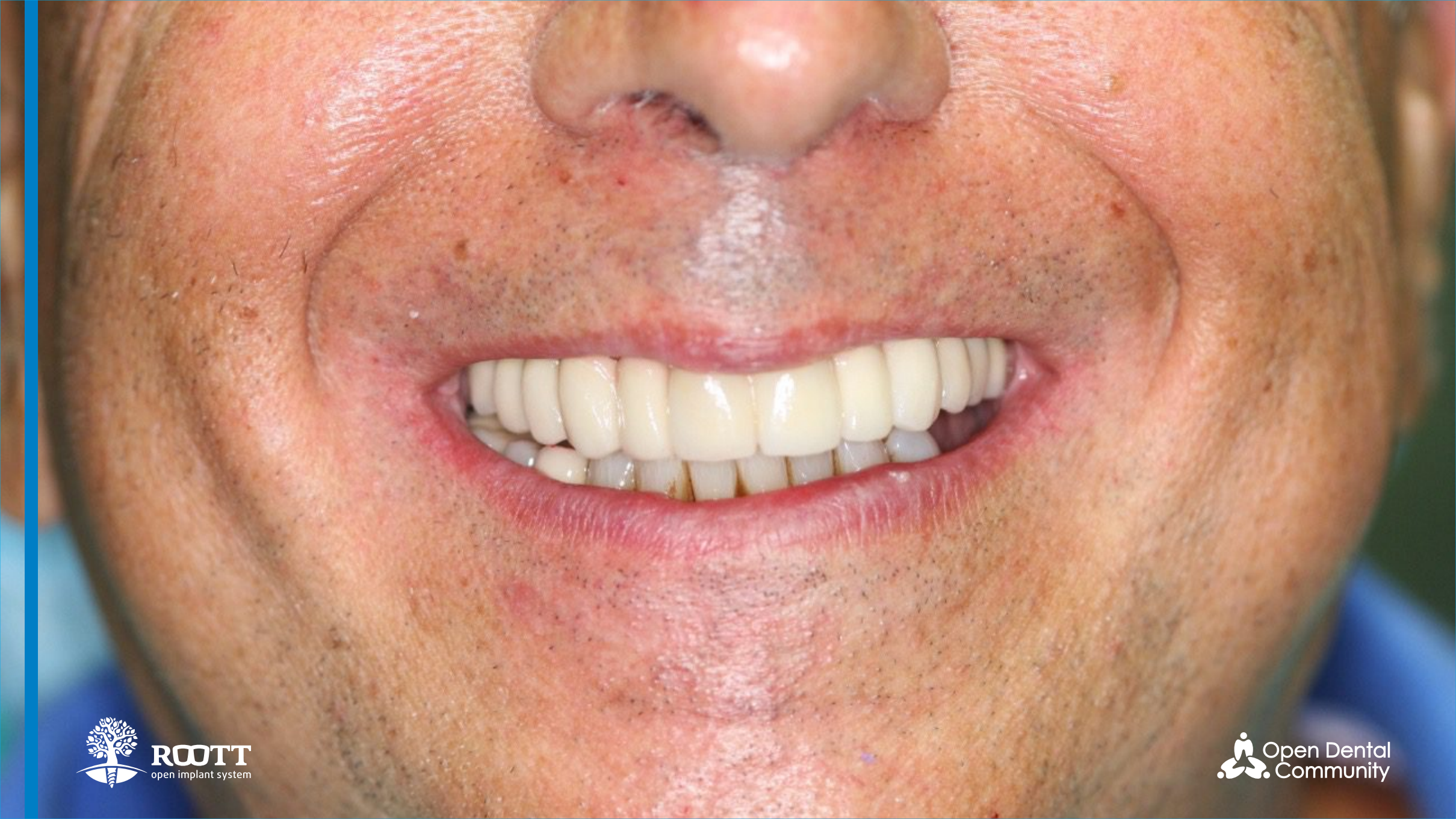

Open Dental
Community

Thank You

President of the Open Dental Community in Spain

Dr. Antonio Rey Gil

THE SPACE FREE OF STEREOTYPES

opdeco.org